Perineum I





ANU
MEDICAL
SCHOOL
PROGRAM

ILOs

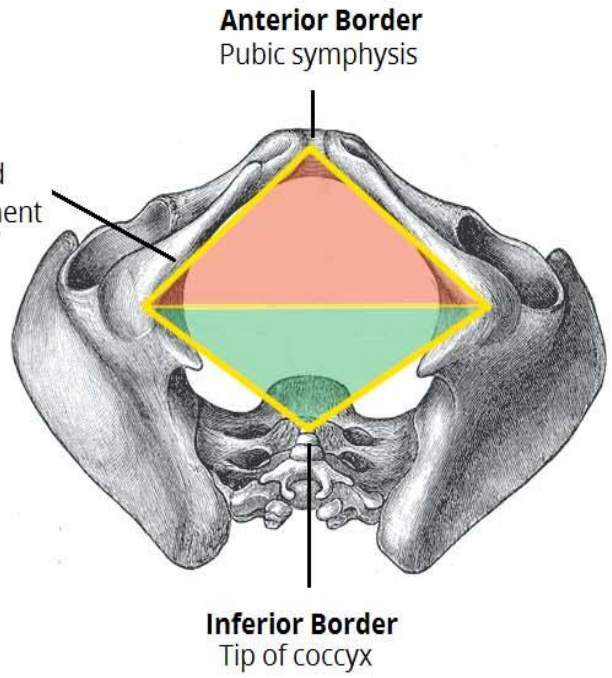
1- Identify the boundaries and divisions of the perineum.
2- Describe the fascial layers of the perineum.
3- Mention boundaries and contents of superficial and deep perineal pouches.
4- Locate the perineal membrane and the structures piercing it.

ALEXANDRIA NATIONAL UNIVERSITY
ANU MEDICAL SCHOOL PROGRAM

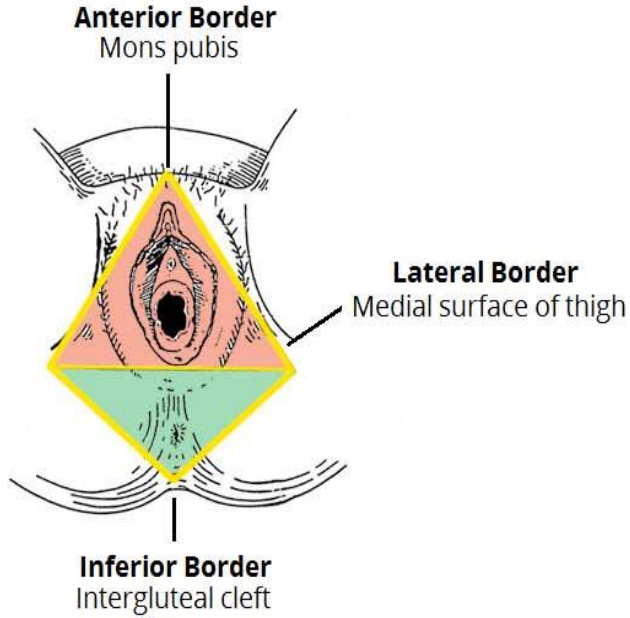
Perineum

- It is the lowermost part of the trunk that includes the structures that occupy the pelvic outlet.

Anatomical Borders:



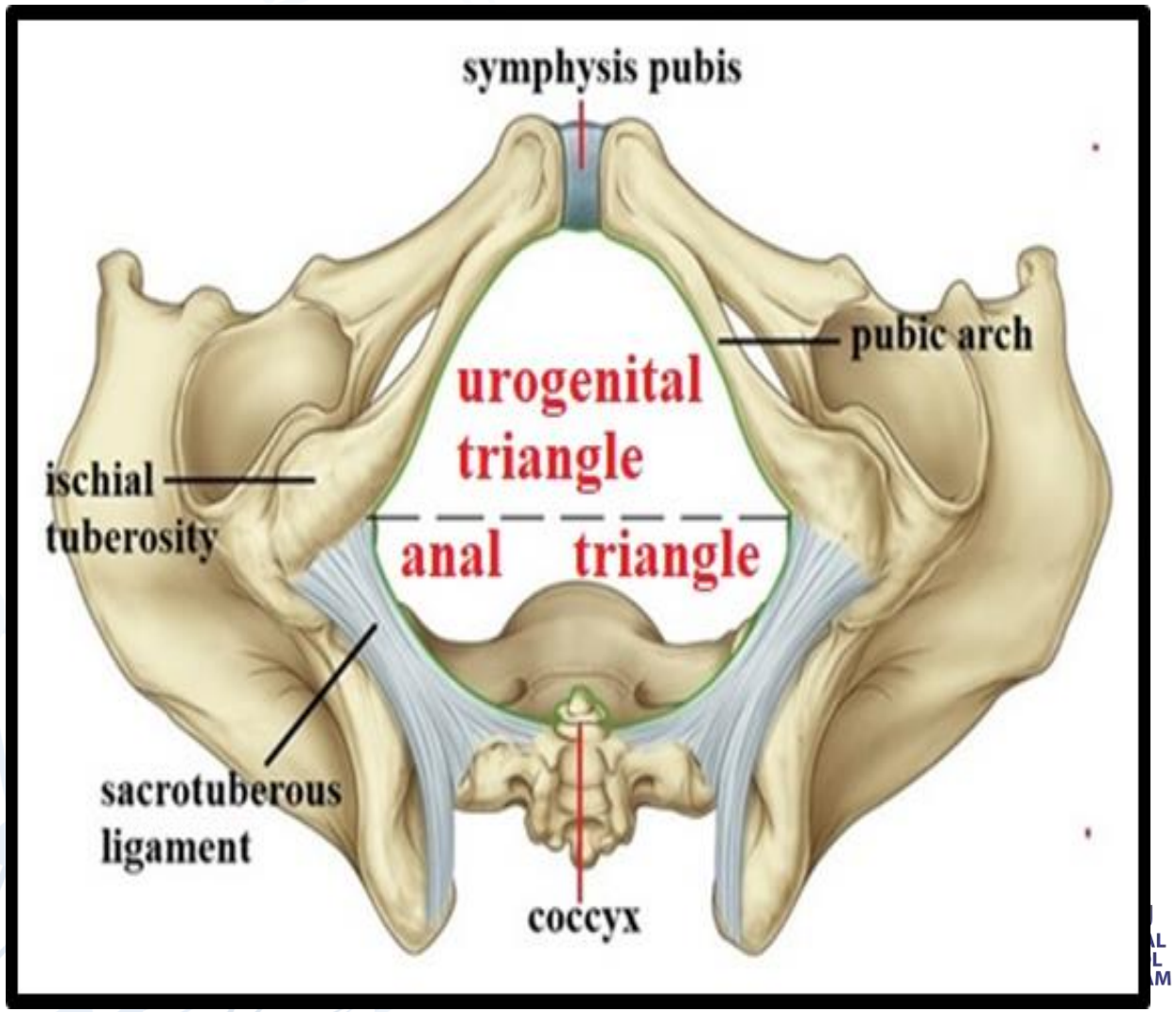
Surface Borders:



ANU MEDICAL SCHOOL PROGRAM

Boundaries of perineum

- It is a diamond-shaped area bounded by :
- **Anterior:** lower border of symphysis pubis.
- **Lateral:** pubic arch, ischial tuberosities and sacrotuberous ligaments.
- **Posterior:** tip of the coccyx.



- A transverse line joining the anterior ends of the ischial tuberosities divides the diamond-shaped perineum into two triangles.

1. The anal triangle.
2. The urogenital triangle.

