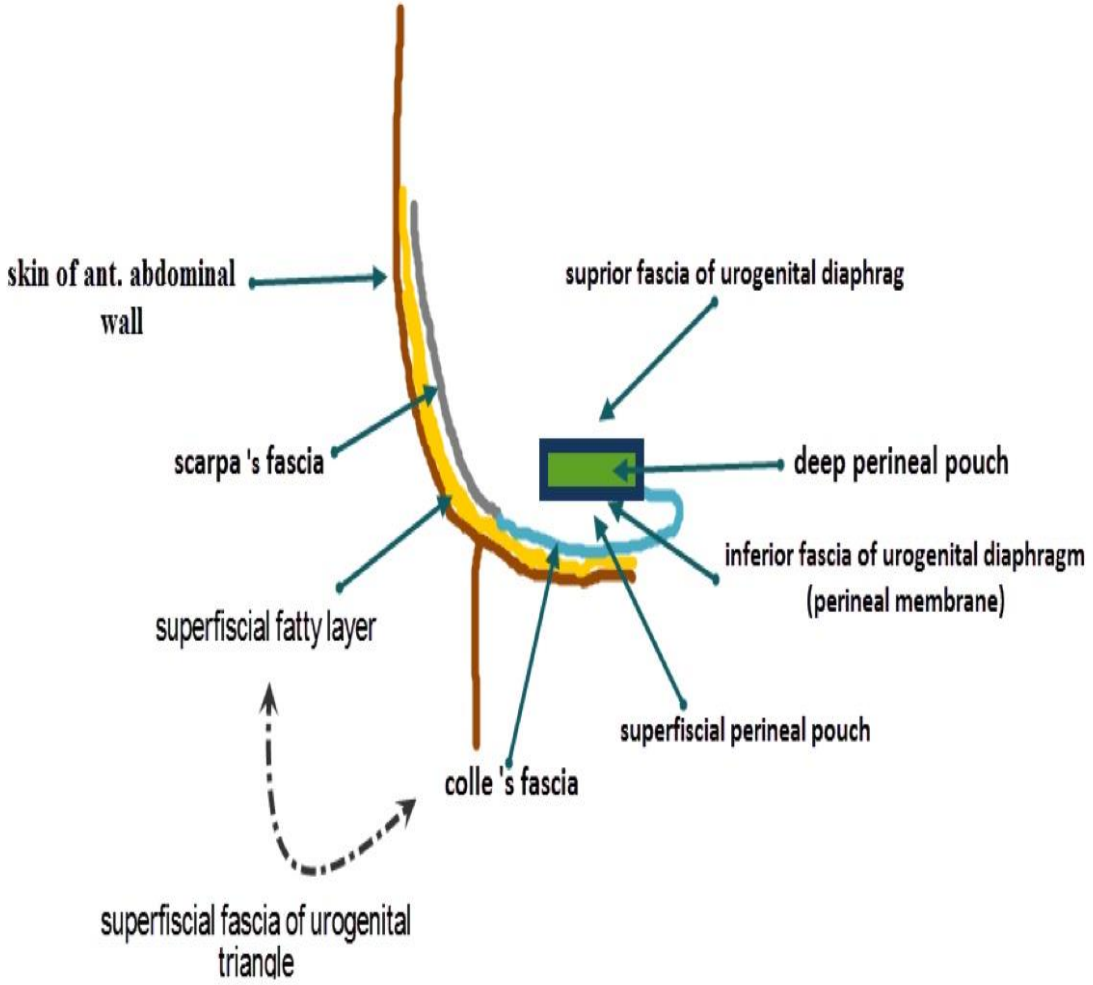
Superficial perineal pouch Boundaries

- **Superior:** perineal membrane.
- **Inferior:** Colle's fascia.
- **Lateral:** pubic arch.
- **Posterior:** it is closed by fusion of Colle's fascia and perineal membrane.
- **Anteriorly:** it is open and continuous with the space deep to the membranous fascia of the anterior abdominal wall.



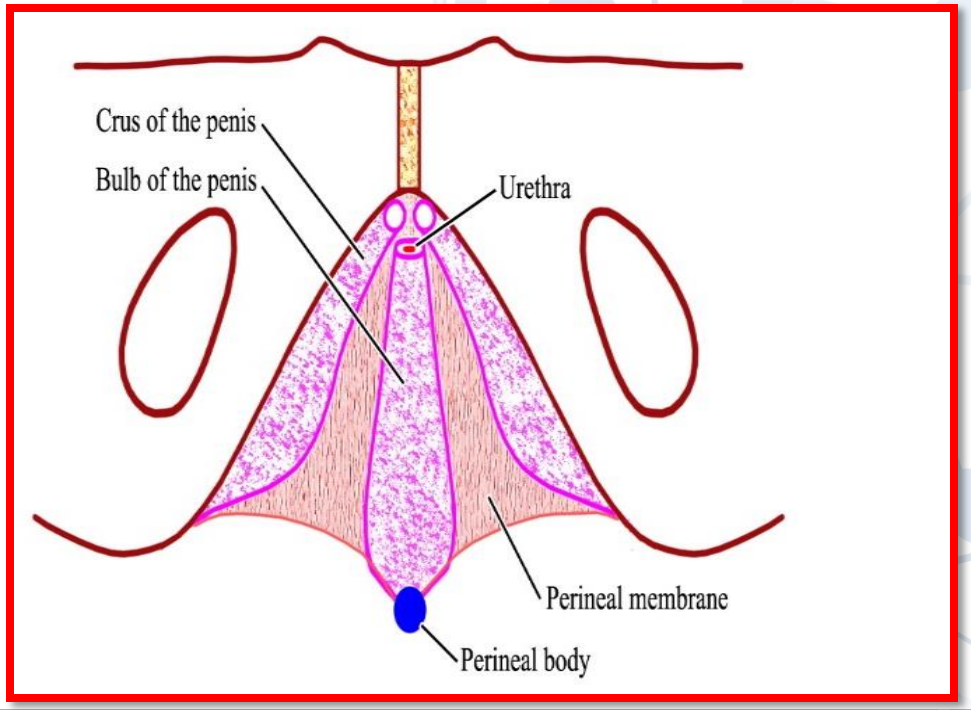
Superficial perineal pouch

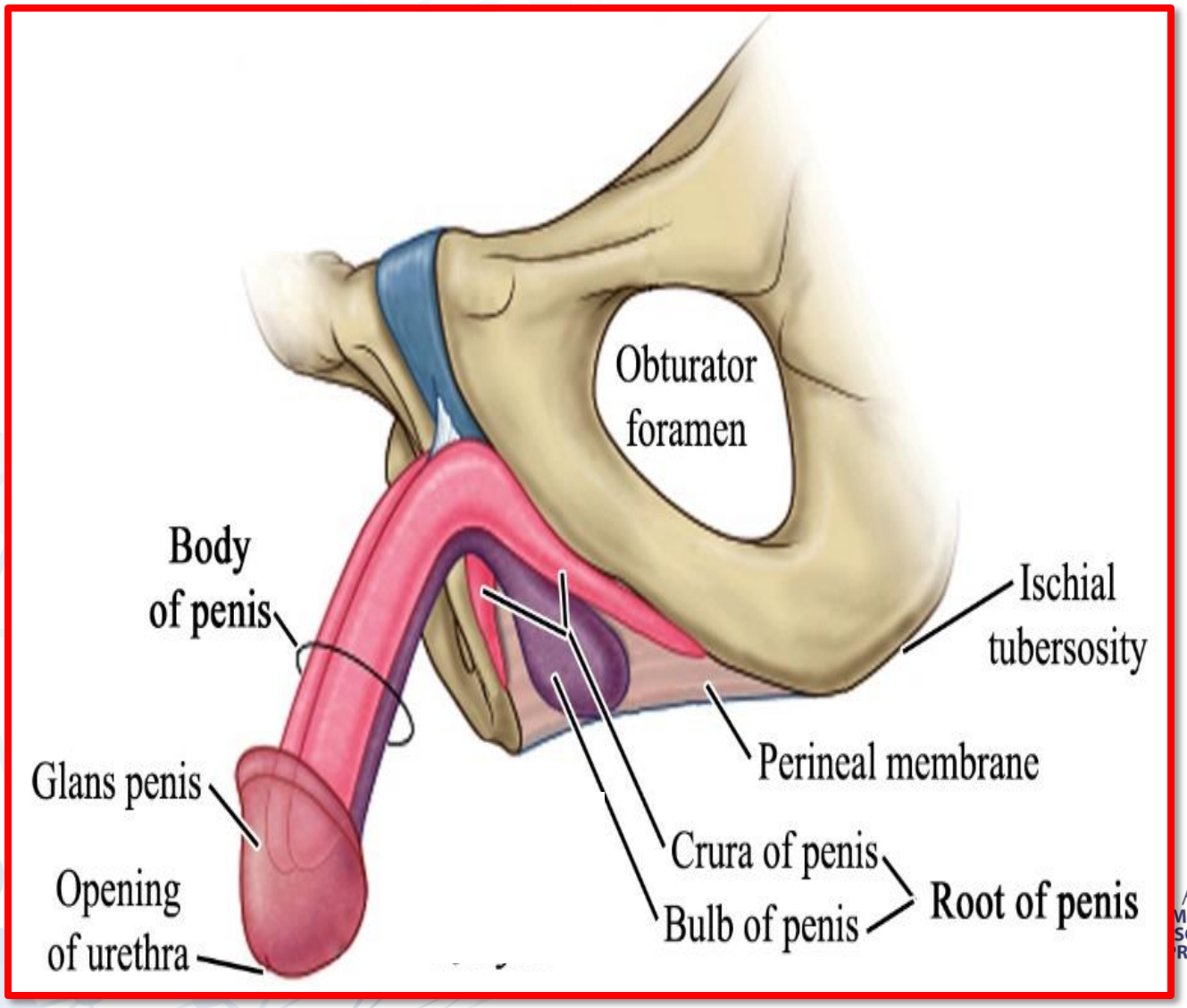
Contents in male:

1-Root of penis

Bulb of penis

Crura of penis





ANU MEDICAL SCHOOL PROGRAM

Superficial perineal pouch
Contents in males

2- Muscles: 3 pairs of muscles:

a. Superficial transverse perineal.

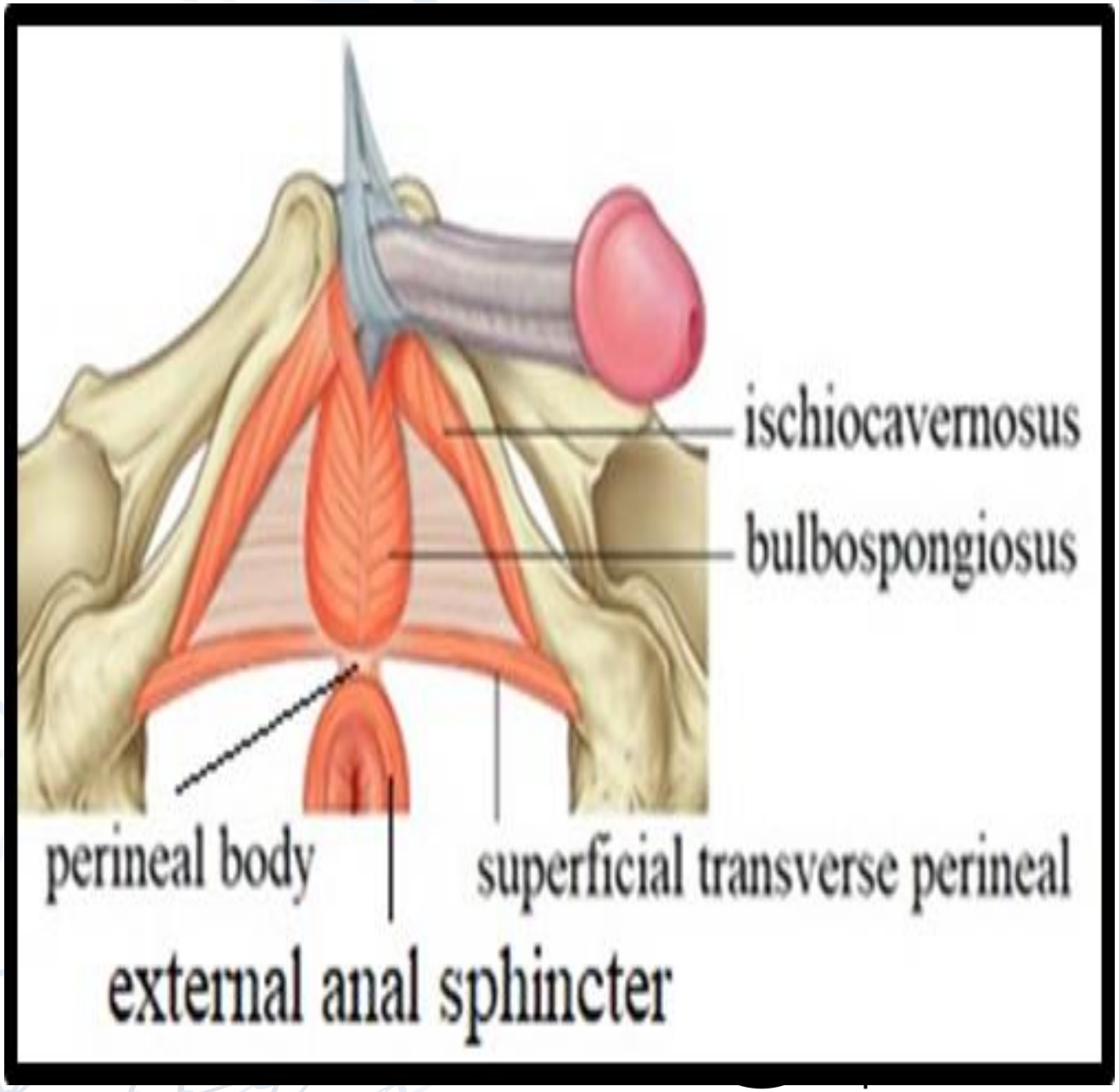
b. Ischiocavernosus that cover the crura.

c. Bulbospongiosus that covers the bulb.

3- Arteries: deep artery and dorsal artery of penis, scrotal arteries.

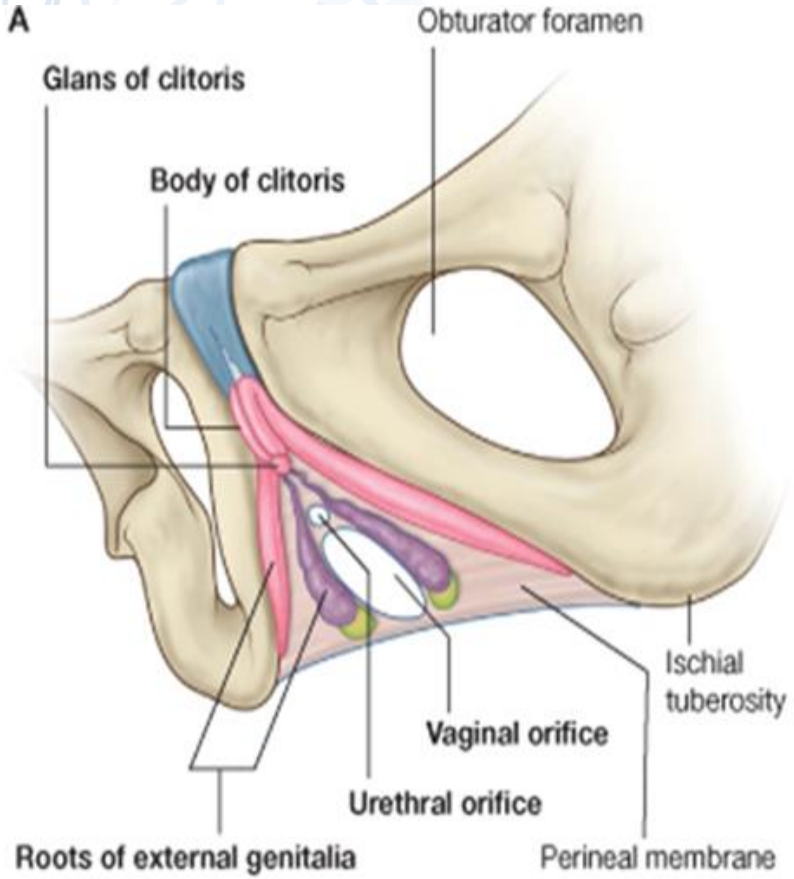
4- Nerves: dorsal nerve of the penis and scrotal nerves.

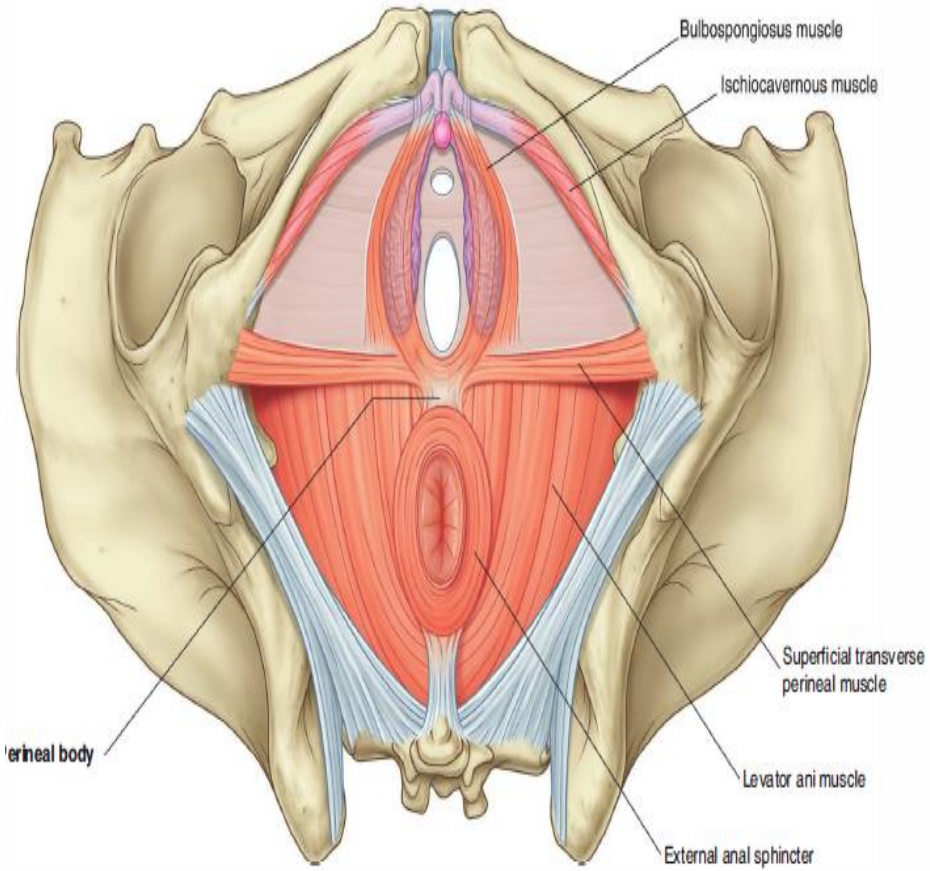
5- Veins: deep dorsal vein of the penis.



Superficial perineal pouch
Contents in Female:

1- Root of clitoris: (2 bulbs of vestibule and 2 crura of clitoris).





Superficial perineal pouch
Contents in females

2- Muscles: 3 pairs of muscles :

a. Superficial transverse perineal.

b. Ischiocavernosus that cover the crura.

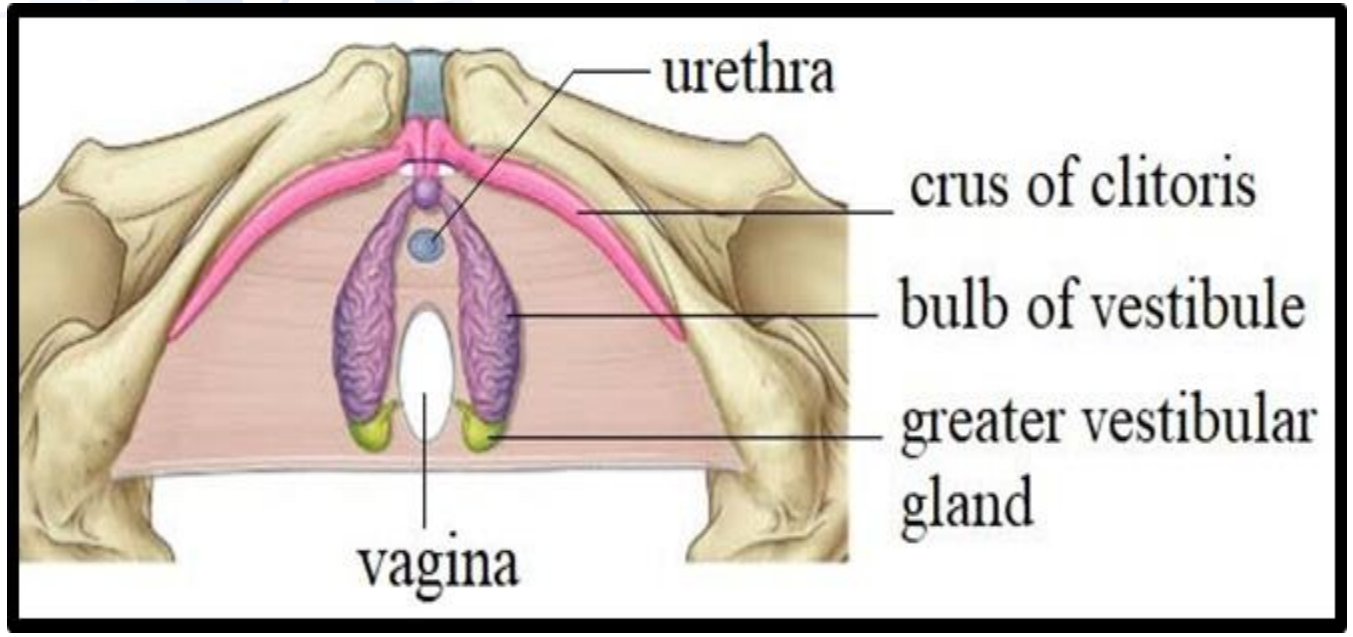
c. Bulbospongiosus that cover the bulbs.

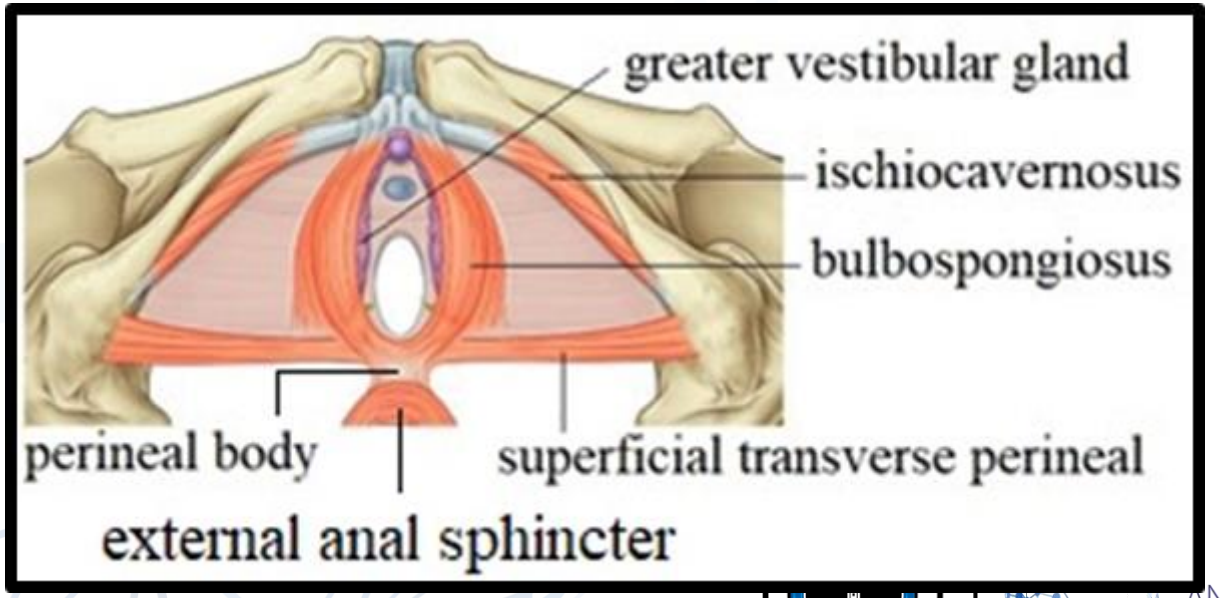
3- Arteries: deep artery and dorsal artery of clitoris, labial arteries.

4- Nerves: dorsal nerve of clitoris and labial nerves.

5- Veins: deep dorsal vein of clitoris.

6- Greater vestibular glands: deep to the bulb on each side, their ducts open in the vestibule of the vagina lateral to the vaginal opening.





ANU MEDICAL SCHOOL PROGRAM