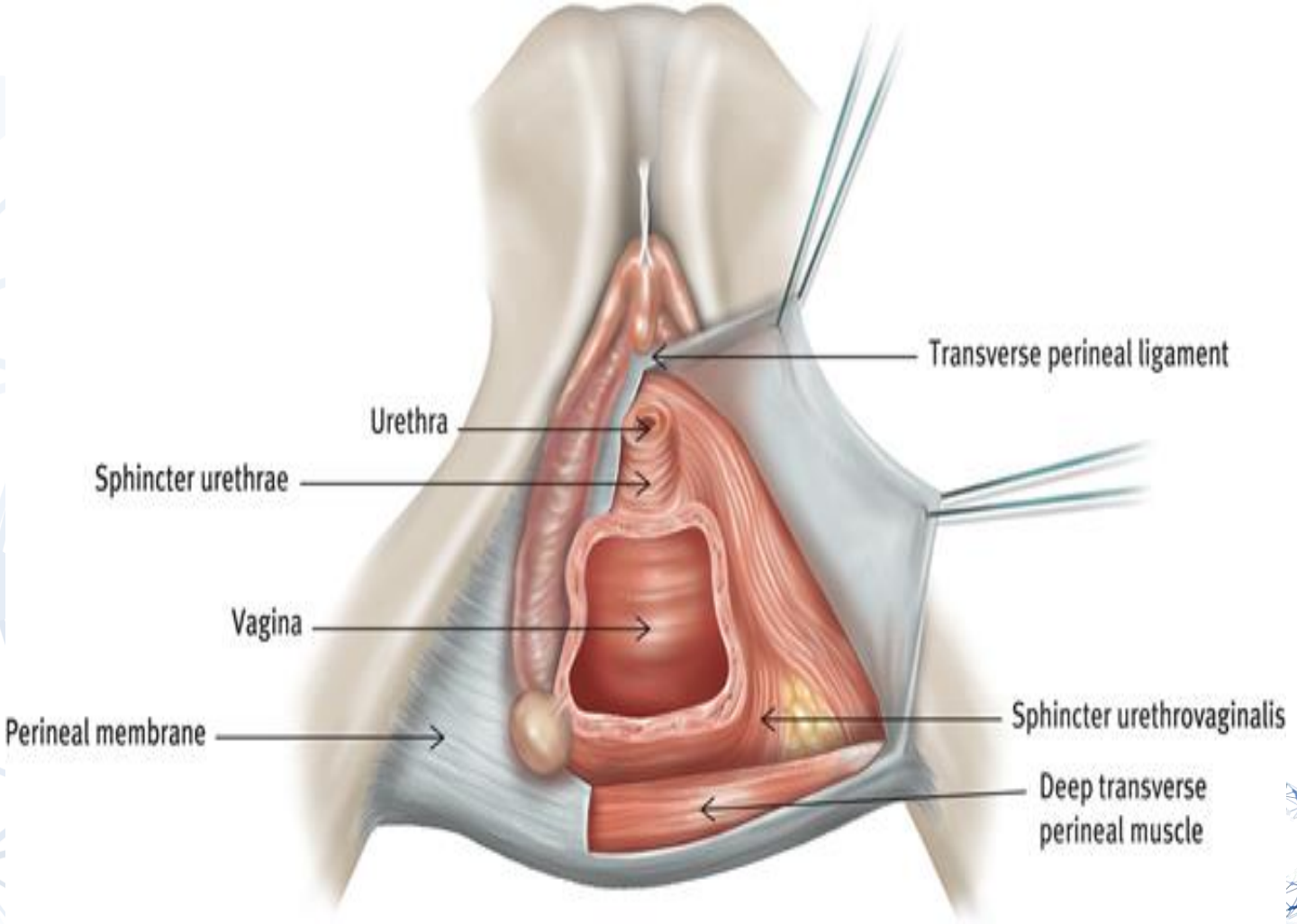
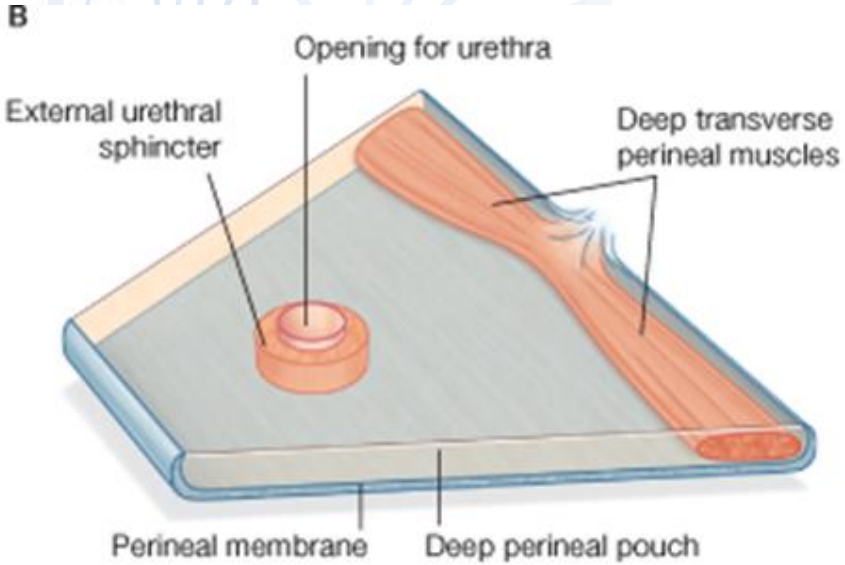
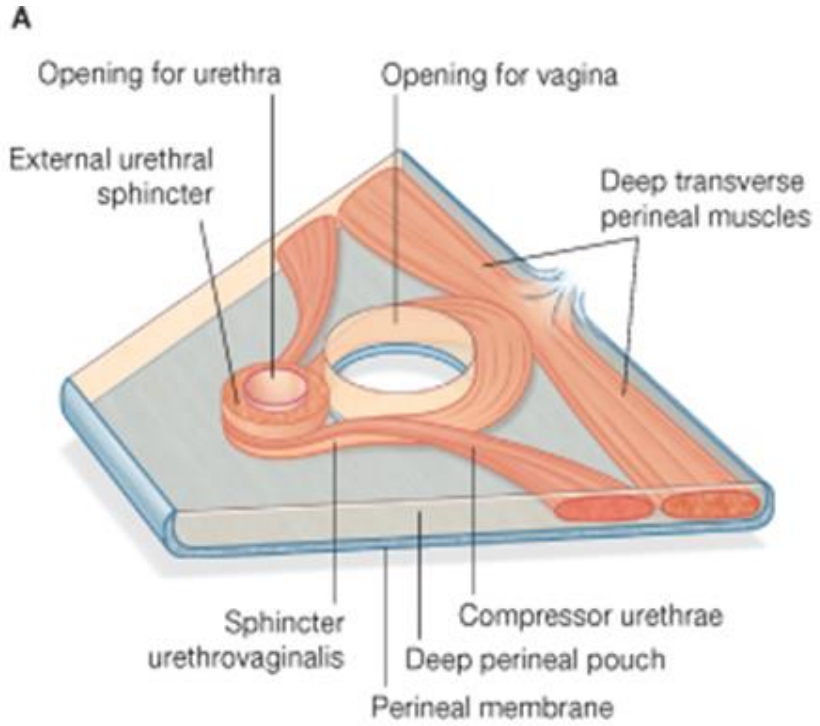
Deep perineal pouch



ANU MEDICAL SCHOOL PROGRAM

Deep perineal pouch





Drake et al: Gray's Anatomy for Students - www.studentc

ANU MEDICAL SCHOOL PROGRAM

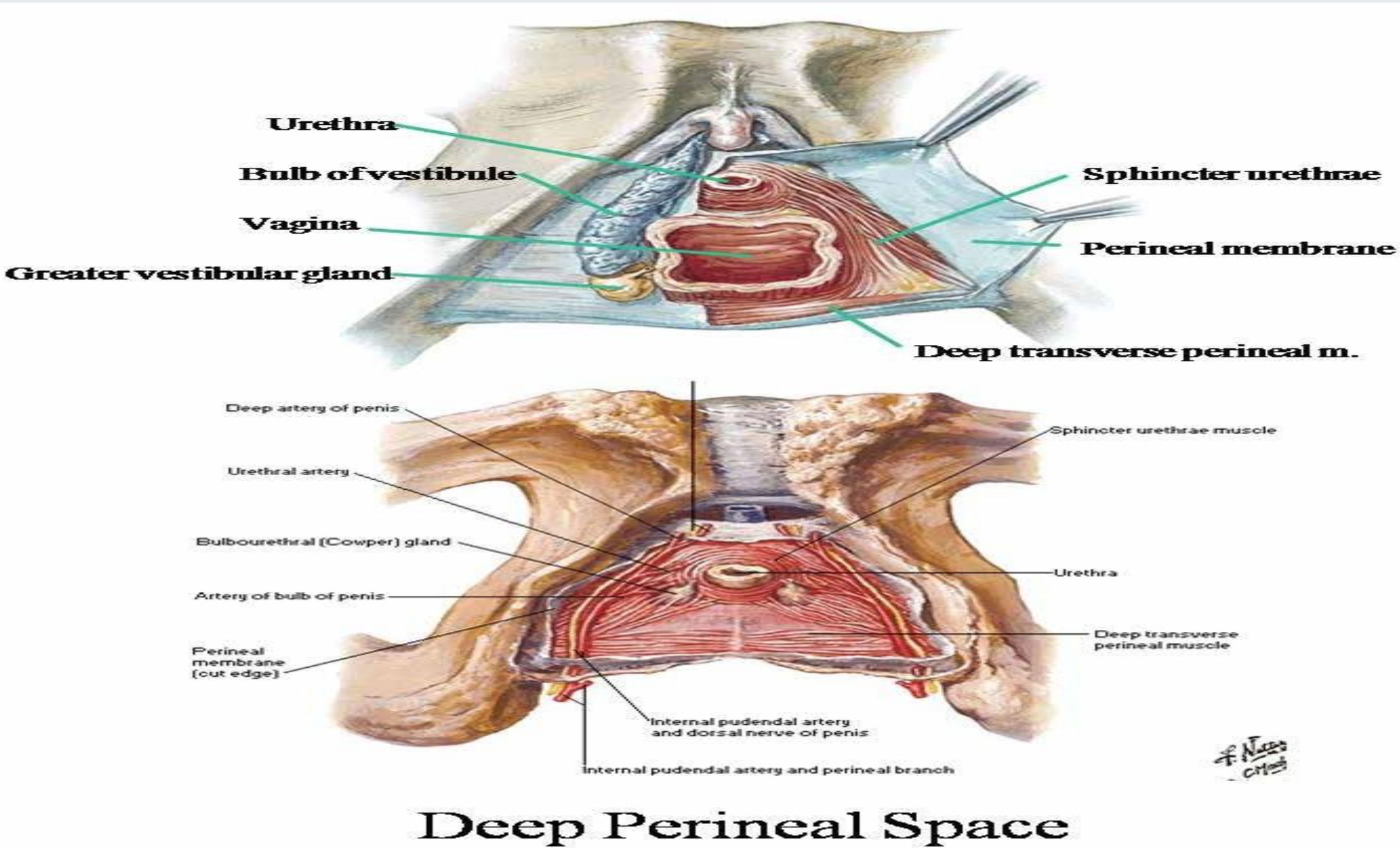
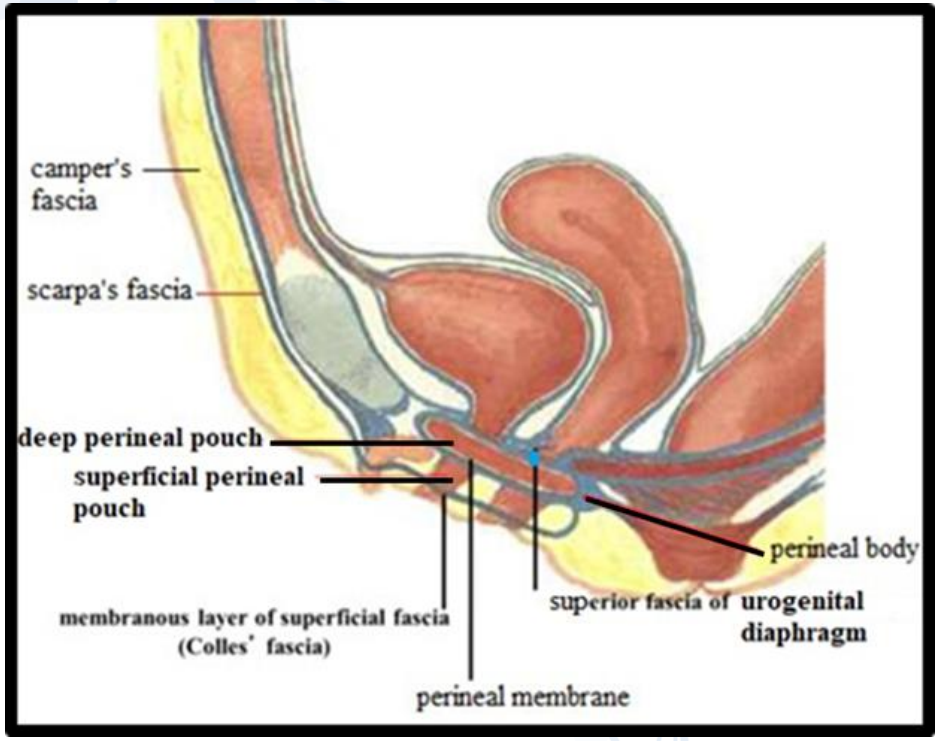


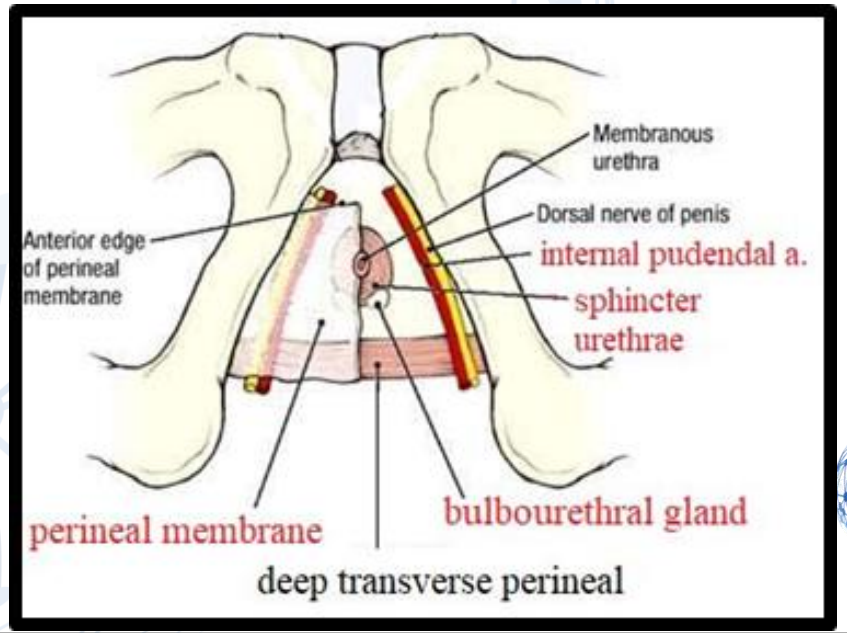
Fig. 35: photograph for the perineum showing the deep perineal pouch.

Deep perineal pouch Boundaries

It is a completely closed space.

1. Superior: Superior fascia of urogenital diaphragm.
2. Inferior: Perineal membrane.
3. Lateral: Roof and floor are fused with pubic arch.
4. Posterior: It is closed by fusion of the roof and floor.
5. Anteriorly: It is closed by fusion of the roof and floor.





ANU MEDICAL SCHOOL PROGRAM

Deep perineal pouch
Contents in males

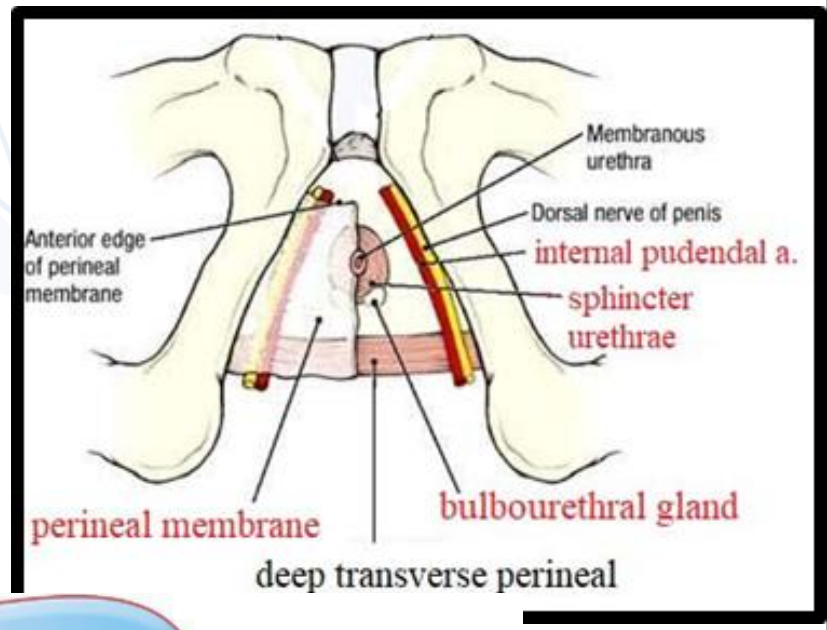
1- Membranous urethra.

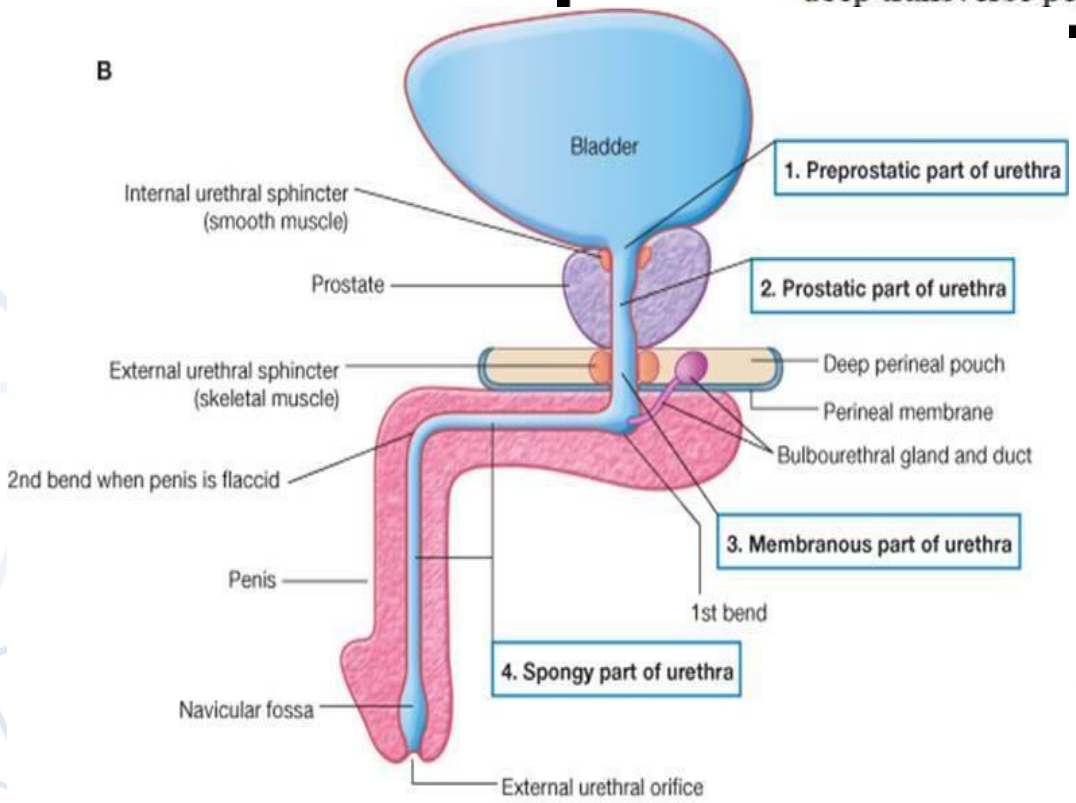
2- Bulbourethral glands.

3- Muscles: deep transverse perineal and sphincter urethrae around the urethra.

4- Arteries: internal pudendal arteries and arteries of the bulb.

5- Nerves: dorsal nerve of the penis.





ANU MEDICAL SCHOOL PROGRAM

Deep perineal pouch
Contents in females

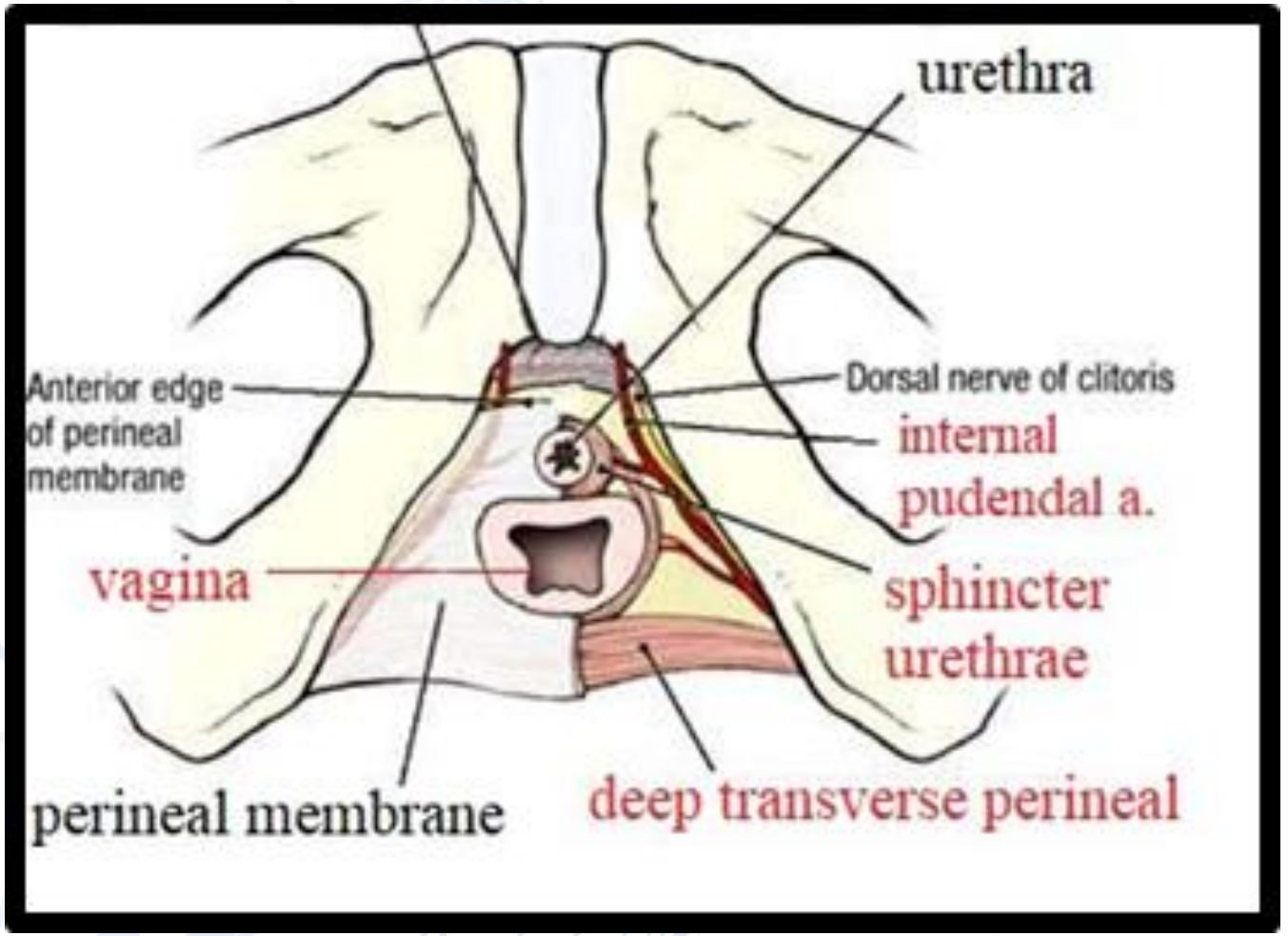
1- Urethra.

2- Vagina.

3- Muscles: deep transverse perineal and sphincter urethrae around the urethra and vagina.

4- Arteries: internal pudendal arteries and arteries of the bulb.

5- Nerves: dorsal nerve of clitoris.



ANU MEDICAL SCHOOL PROGRAM