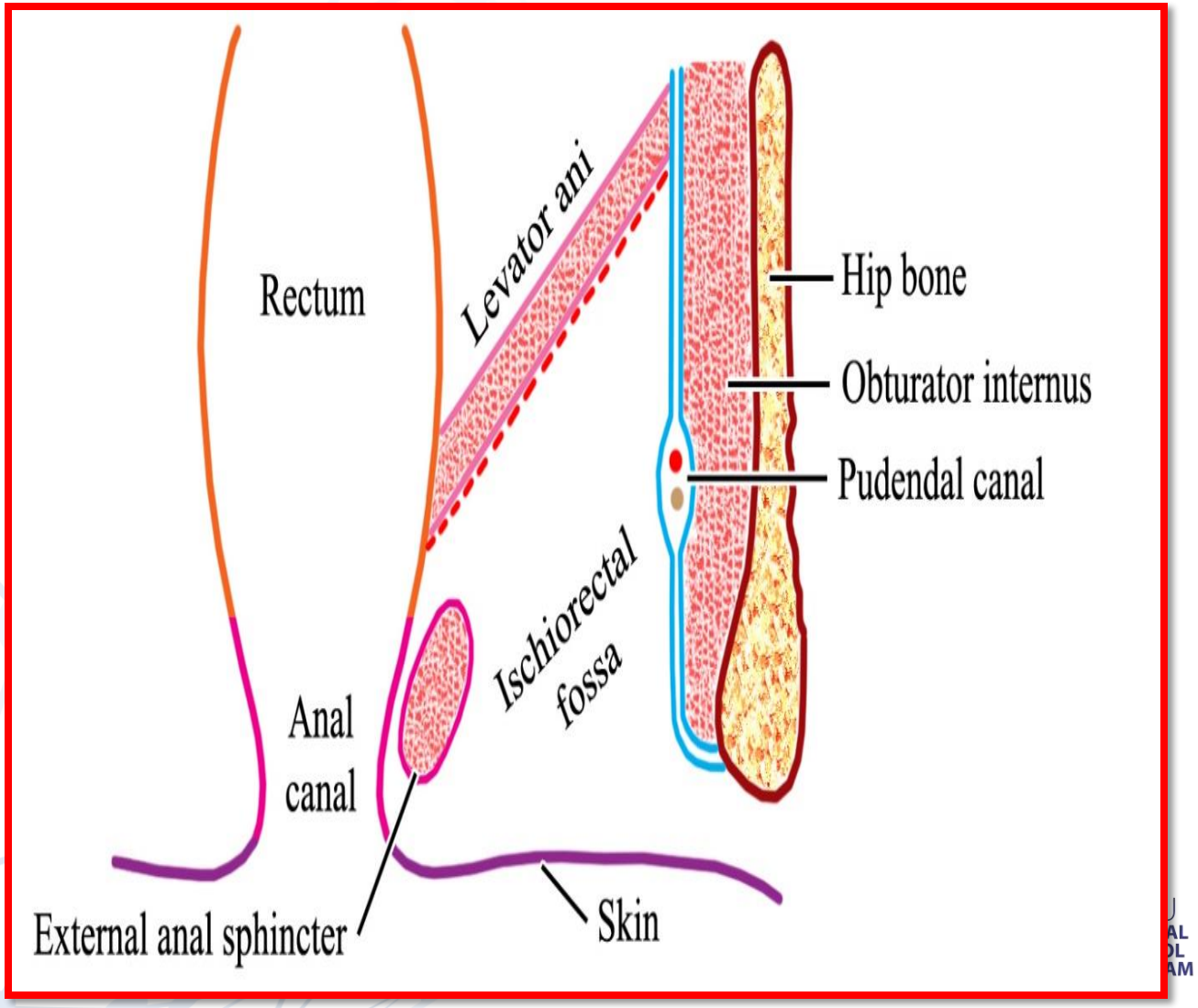
The Pudendal canal

It is splitting of the obturator fascia on the medial side of the ischial tuberosity (lateral wall of ischiorectal fossa).

Contents:

1- Internal pudendal artery.

2- Pudendal nerve.



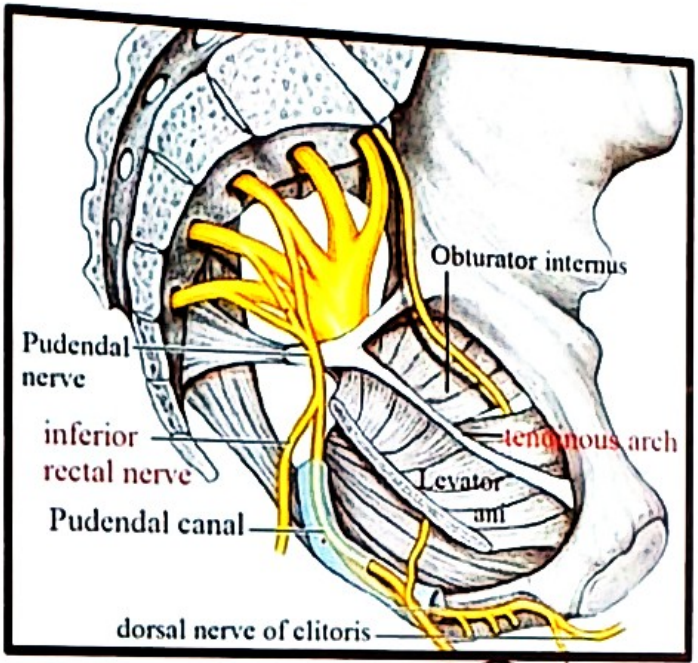
The Pudendal canal

It is splitting of the obturator fascia on the medial side of the ischial tuberosity (lateral wall of ischiorectal fossa).

Contents:

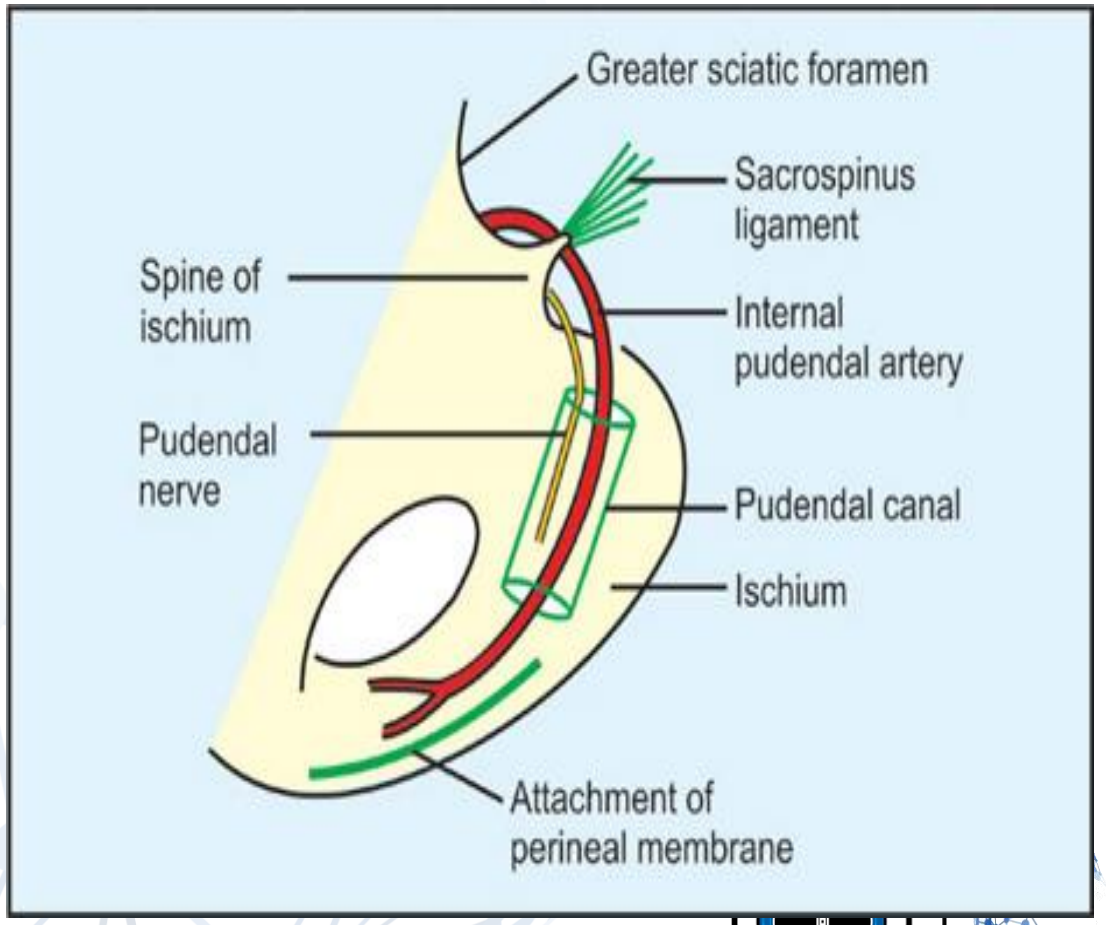
1- Internal pudendal artery.

2- Pudendal nerve.

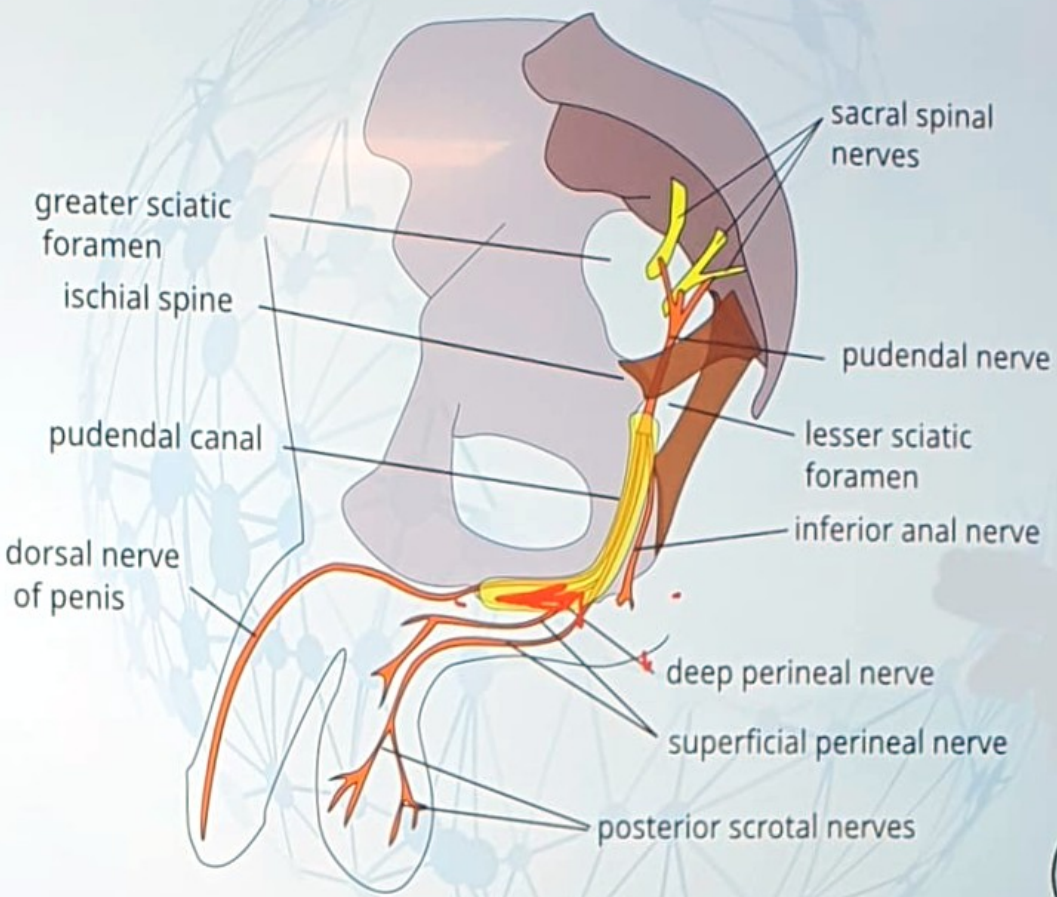


The Pudendal canal

- Lesser sciatic foramen
- Deep perineal pouch



ANU MEDICAL SCHOOL PROGRAM



ANU MEDICAL SCHOOL PROGRAM