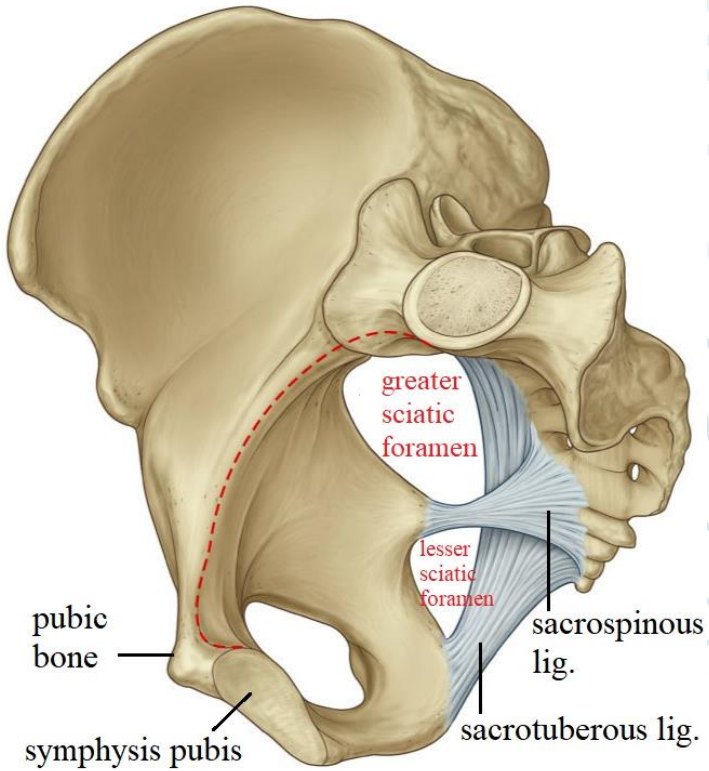
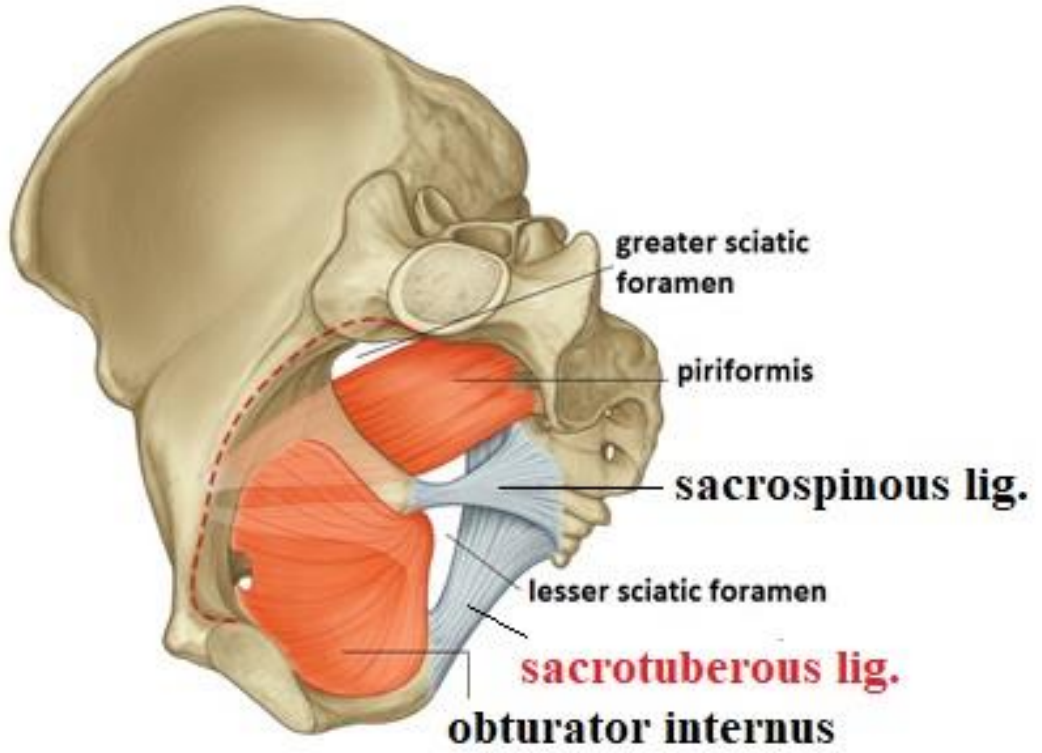
Pelvic walls & pelvic floor

Prof. Dr. Abdelghany Hassan Abdelghany
Professor of Anatomy and Embryology
Faculty of Medicine, Alexandria University

Pelvic walls

- **Anterior wall :** is formed by the pubic bones and symphysis pubis. It is considered as the antero-inferior wall in the anatomical position.
- **Posterior wall :** it is formed by sacrum and coccyx together with the piriformis muscles and the sacrotuberous and sacrospinous ligaments.





Pelvic walls

- **Lateral wall :** is formed by the obturator internus muscle and the obturator fascia.

- the obturator membrane closes the obturator foramen leaving the obturator canal.

- the inner aspect of the obturator membrane is covered by the obturator internus muscle and the covering obturator fascia.

