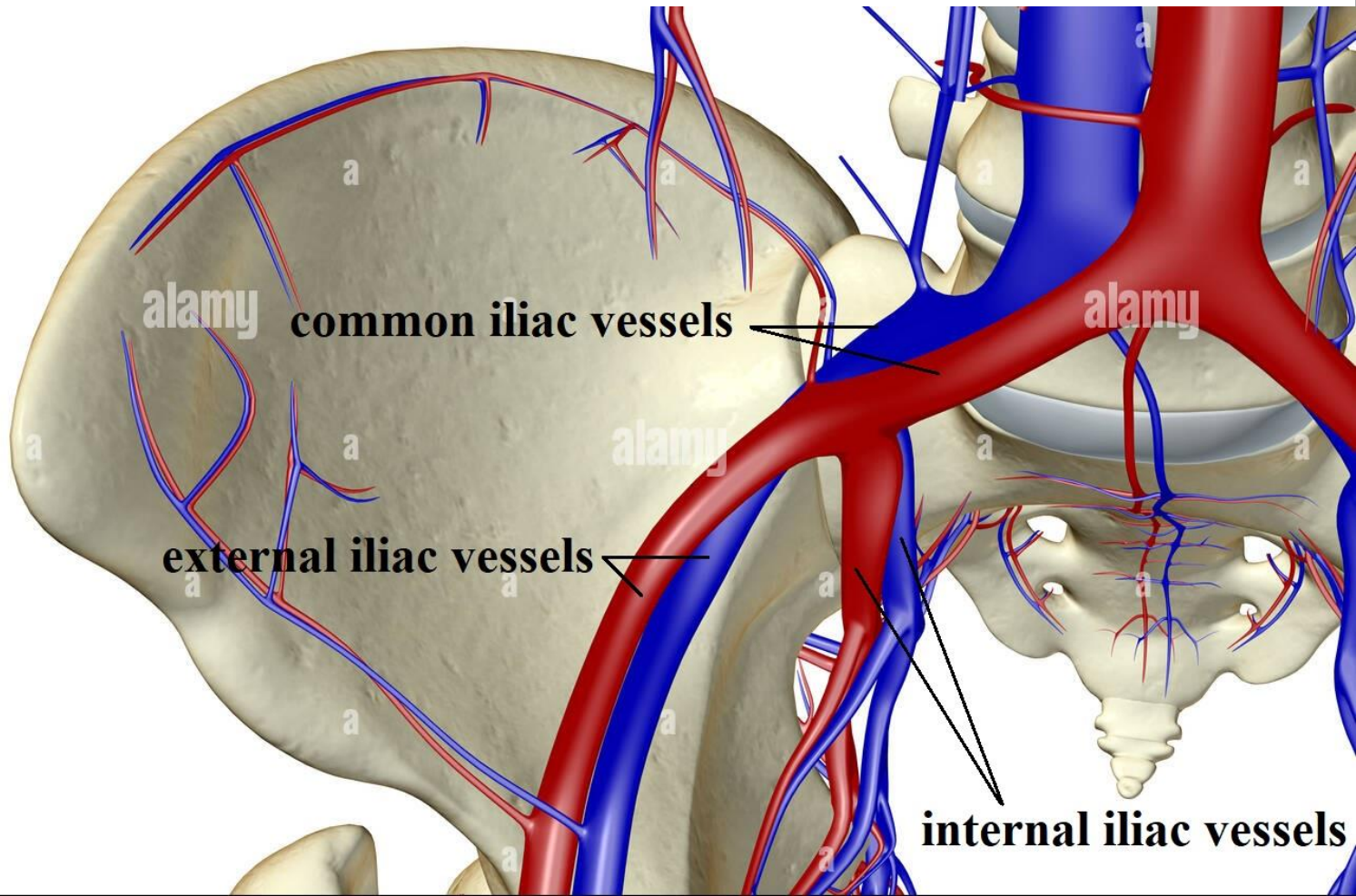
# Internal iliac vein

- Origin : It is formed at the upper border of the greater sciatic notch.

- Termination : it joins the external iliac vein to form the common iliac vein.



# Internal iliac vein

- **Tributaries :**

1- Obturator vein.

2- Lateral sacral veins.

3- Internal pudendal vein.

4- Superior gluteal vein.

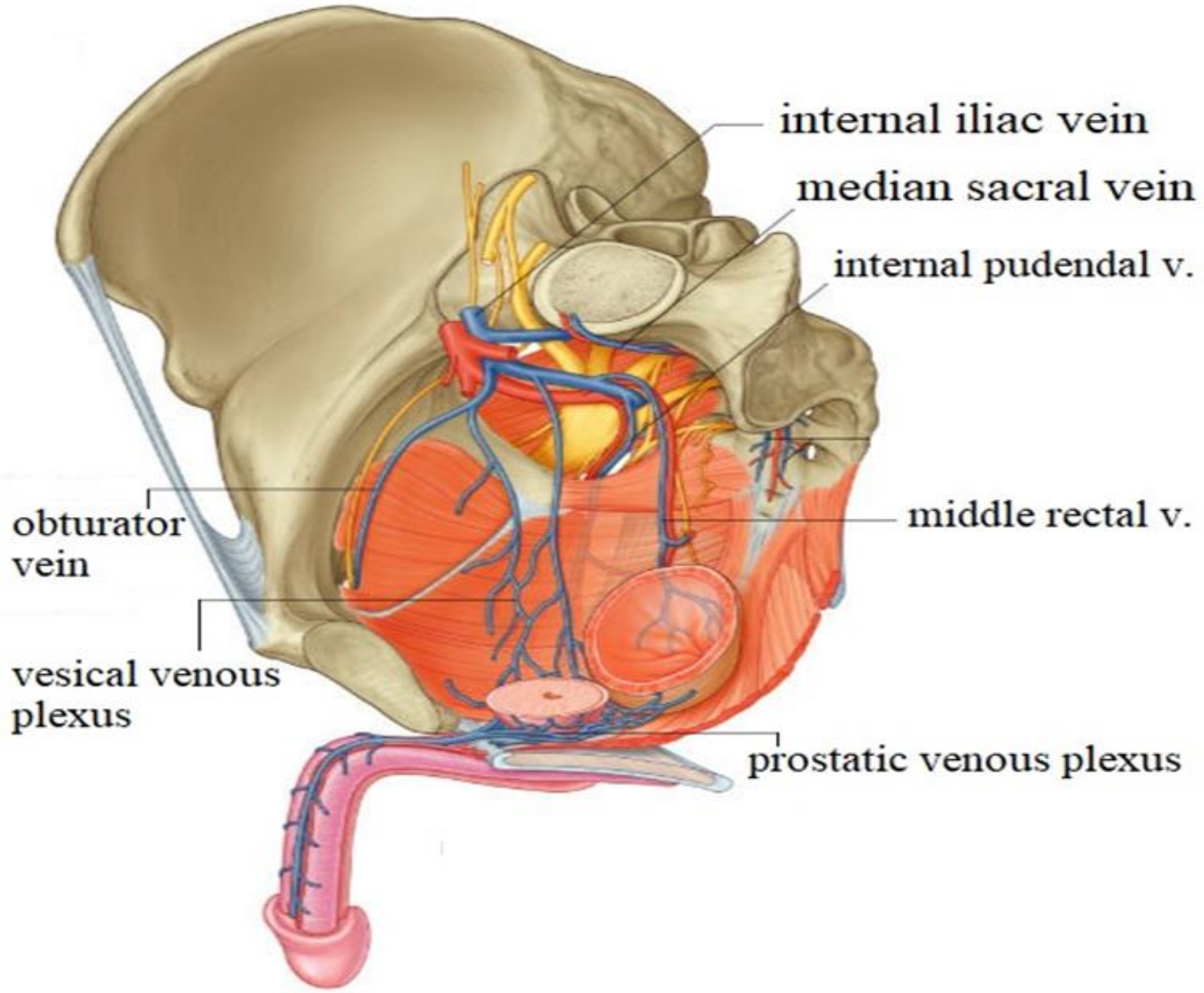
5- Inferior gluteal vein.

6- Vesical vein arising from the vesical venous plexus.

7- Uterine vein arising from the uterine venous plexus.

8- Vaginal vein arising from the vaginal venous plexus.

9- Middle rectal vein.



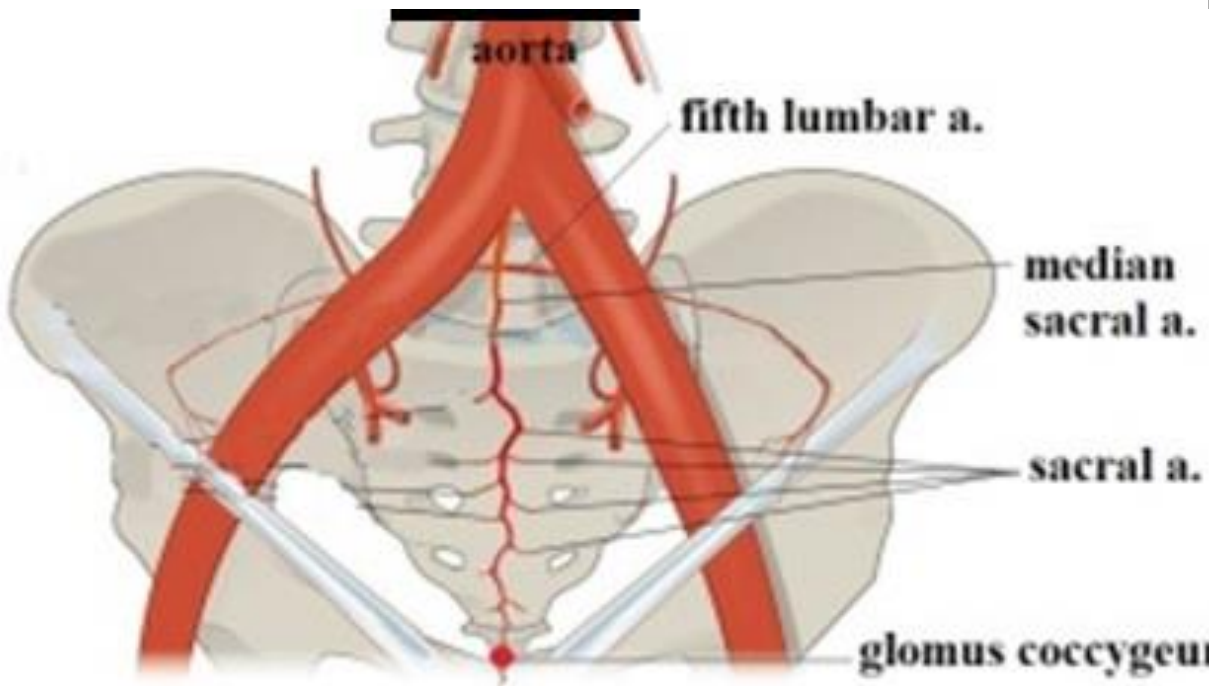
# Median sacral artery

- Origin : at the termination of the abdominal aorta at L4.
- Course : It passes in front of L5, sacrum and coccyx.
- Termination : in front of the coccyx where it forms a swelling called the glomus coccygeum.
- Branches :

1- 5th pair of lumbar arteries.

2- Sacral branches.

3- Rectal branches.




ANU MEDICAL SCHOOL PROGRAM