Internal iliac artery

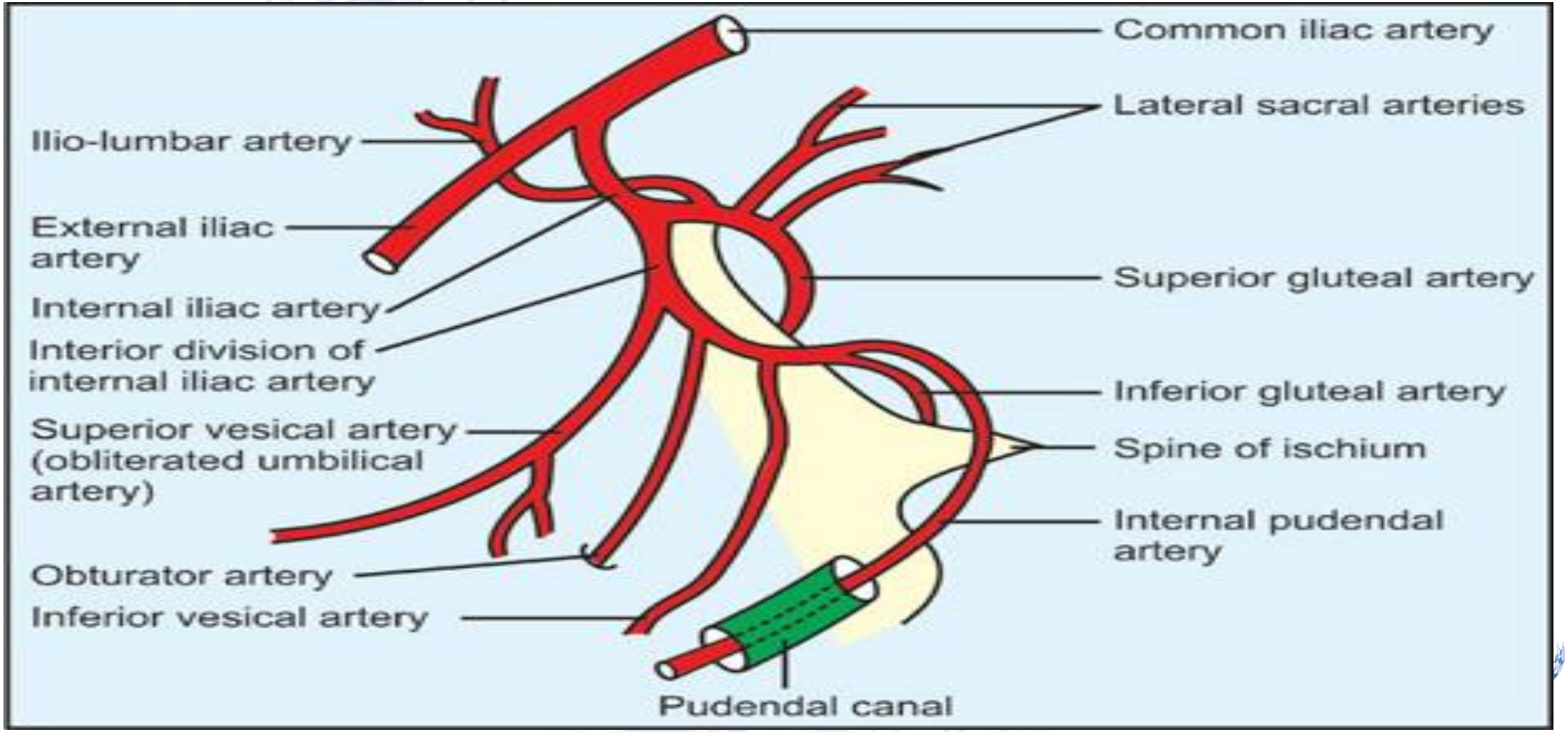
Origin: It is the smaller one of the 2 terminal branches of the common iliac artery.

Course: - It begins at the level of lumbosacral angle

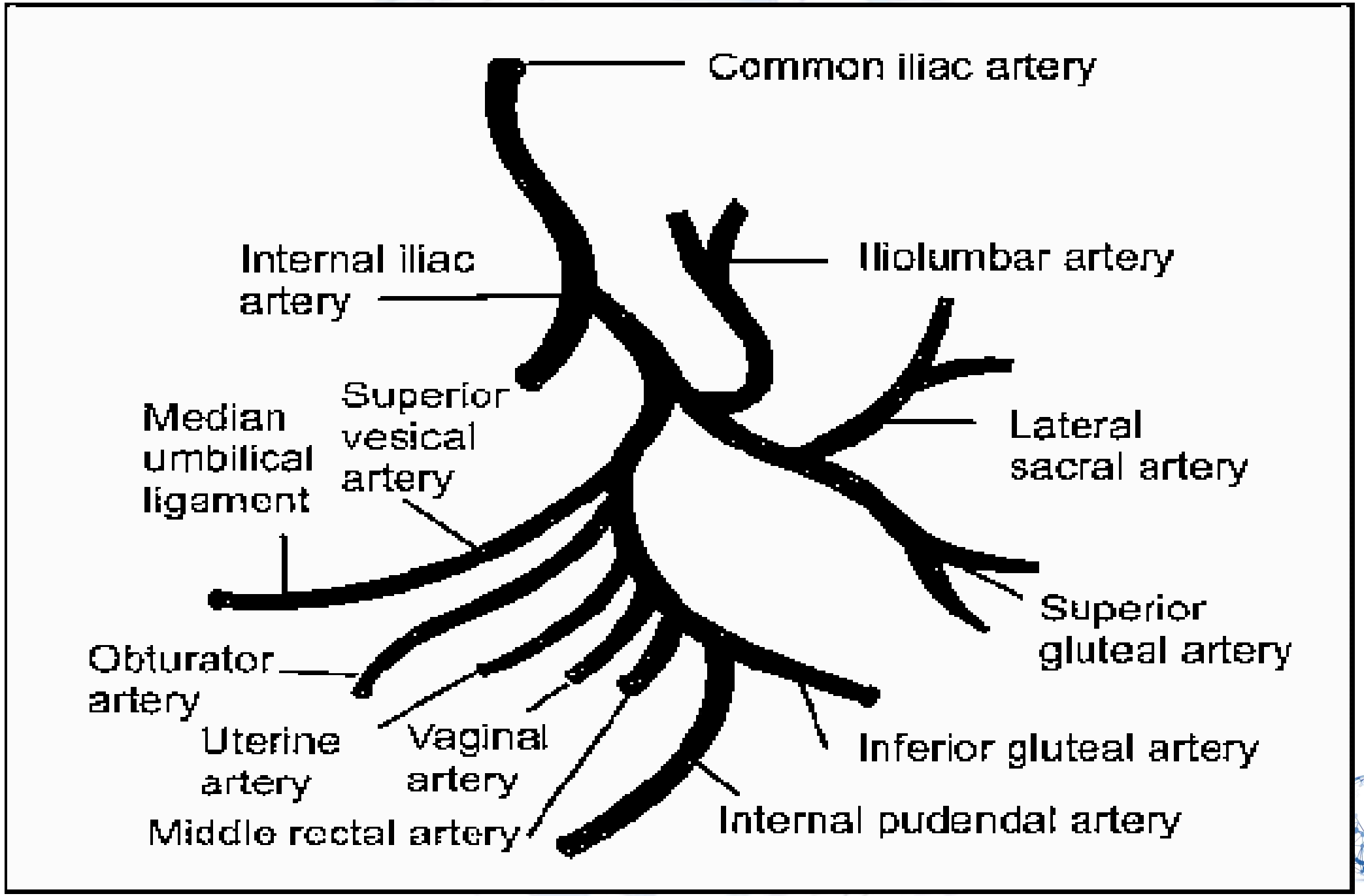
Ends by division into anterior and posterior division near the upper border of greater sciatic foramina.

MEDICAL SCHOOL PROGRAM

Branches of the posterior division

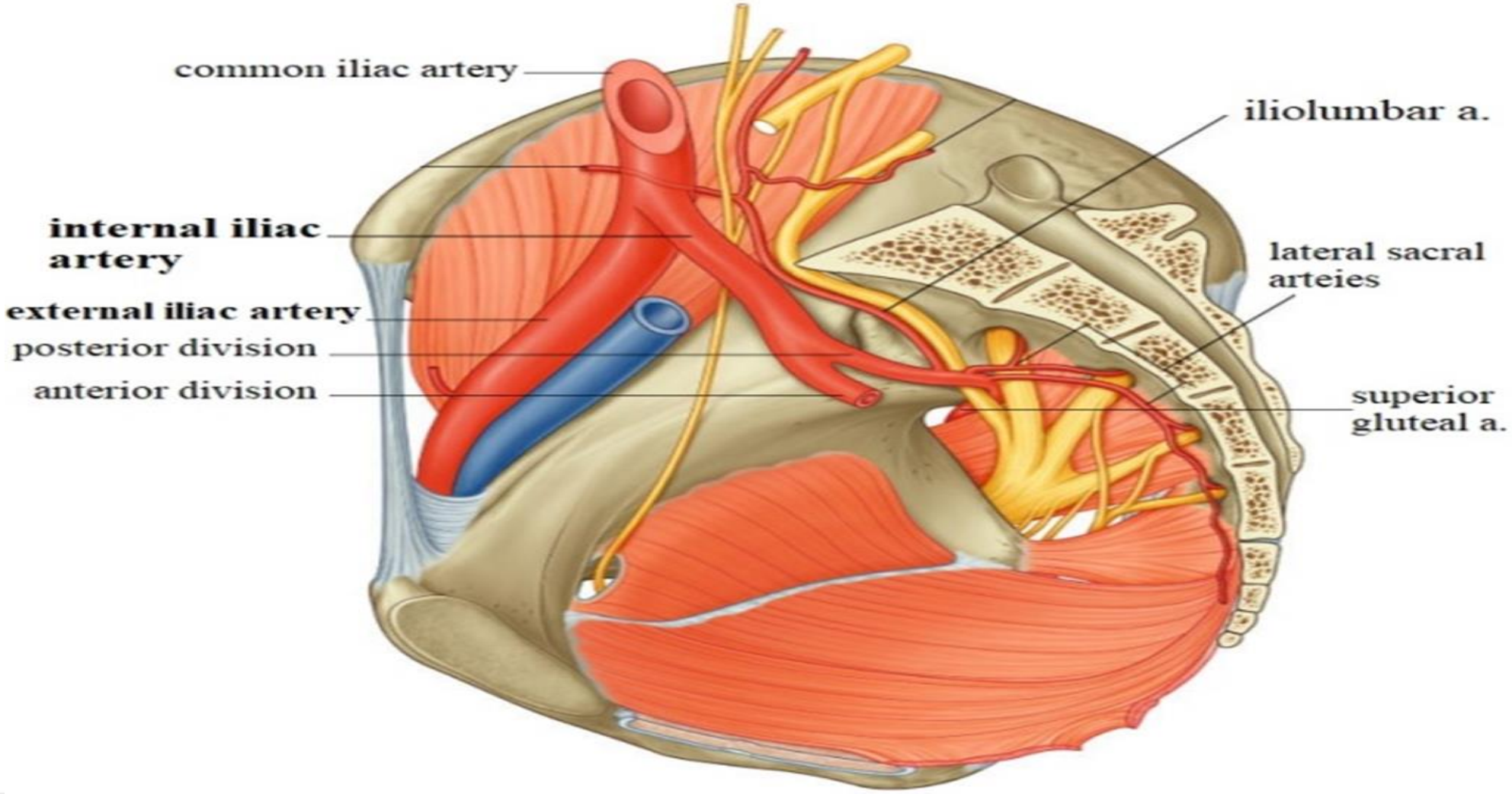


ANU MEDICAL SCHOOL PROGRAM



ANU MEDICAL SCHOOL PROGRAM

Branches of the posterior division



ANU MEDICAL SCHOOL PROGRAM

Branches of the posterior division

1. Ilio-lumbar artery.
2. Two lateral sacral arteries.
3. Superior gluteal artery.

ANU MEDICAL SCHOOL PROGRAM

Branches of the anterior division

Parietal branches

Visceral branches

ALEXANDRIA NATIONAL UNIVERSITY
ANU MEDICAL SCHOOL PROGRAM