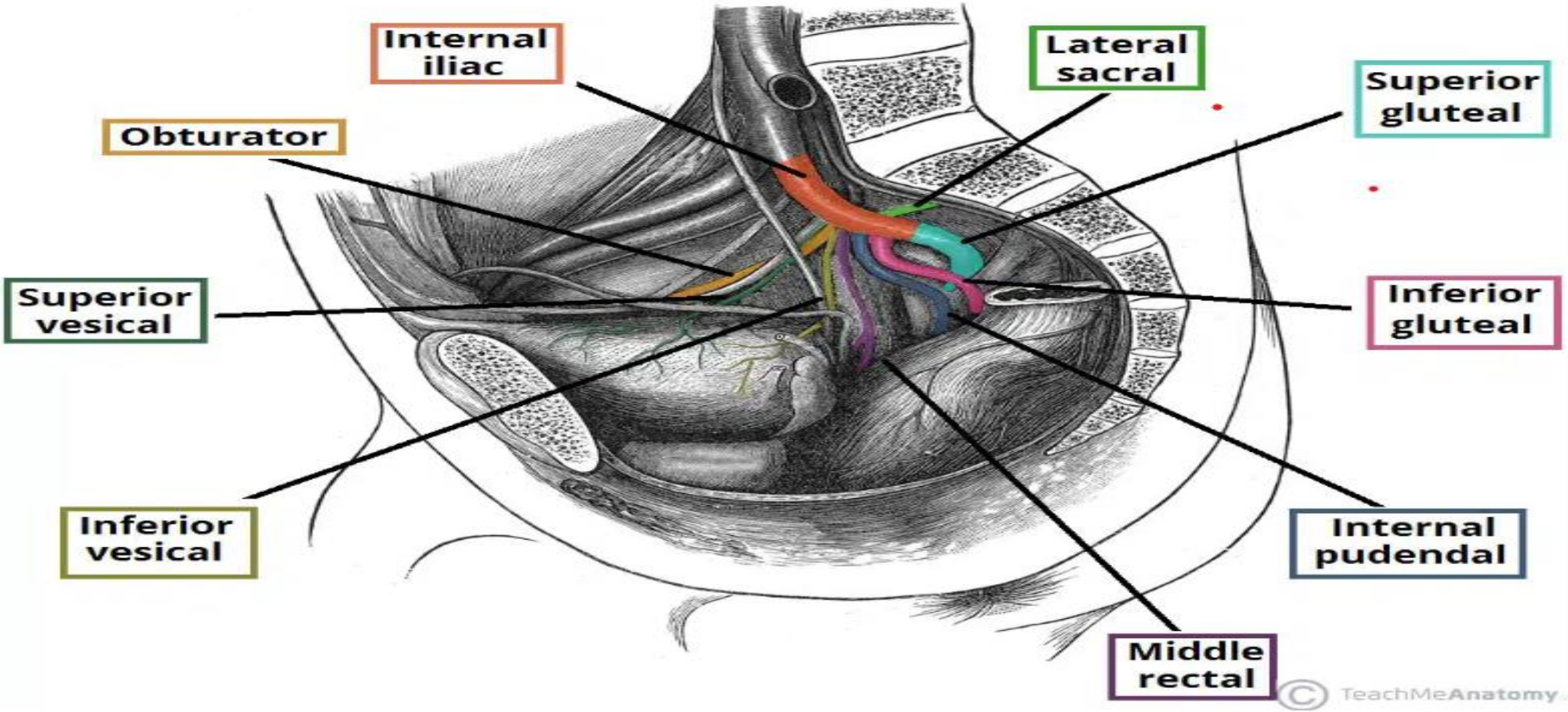
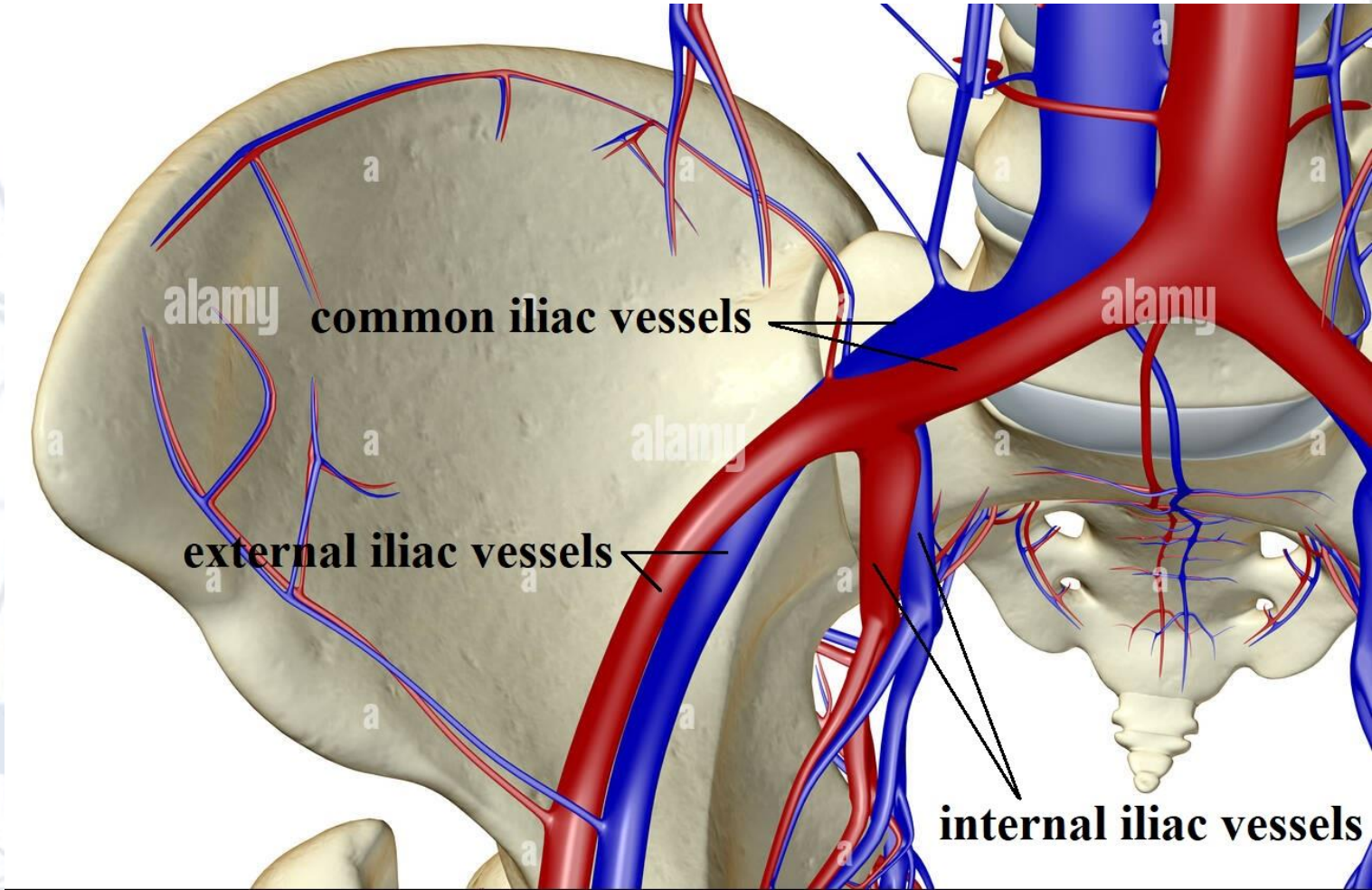
Summary


Internal iliac
Lateral sacral
Superior gluteal
Obturator
Superior vesical
Inferior gluteal
Inferior vesical
Internal pudendal
Middle rectal
© TeachMeAnatomy

Internal iliac vein

- Origin : It is formed at the upper border of the greater sciatic notch.

- Termination : it joins the external iliac vein to form the common iliac vein.



Internal iliac vein

- **Tributaries :**

1- Obturator vein.

2- Lateral sacral veins.

3- Internal pudendal vein.

4- Superior gluteal vein.

5- Inferior gluteal vein.

6- Vesical vein arising from the vesical venous plexus.

7- Uterine vein arising from the uterine venous plexus.

8- Vaginal vein arising from the vaginal venous plexus.

9- Middle rectal vein.

