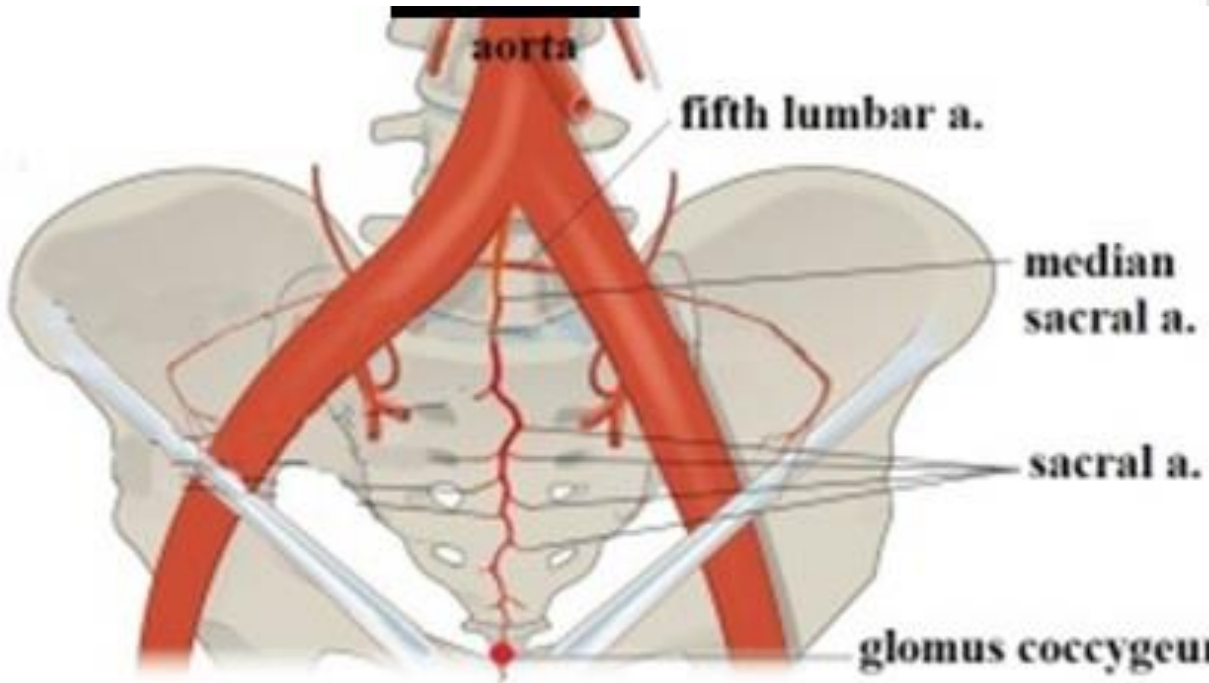
Median sacral artery

- Origin : at the termination of the abdominal aorta at L4.
- Course : It passes in front of L5, sacrum and coccyx.
- Termination : in front of the coccyx where it forms a swelling called the glomus coccygeum.
- Branches :

1- 5th pair of lumbar arteries.

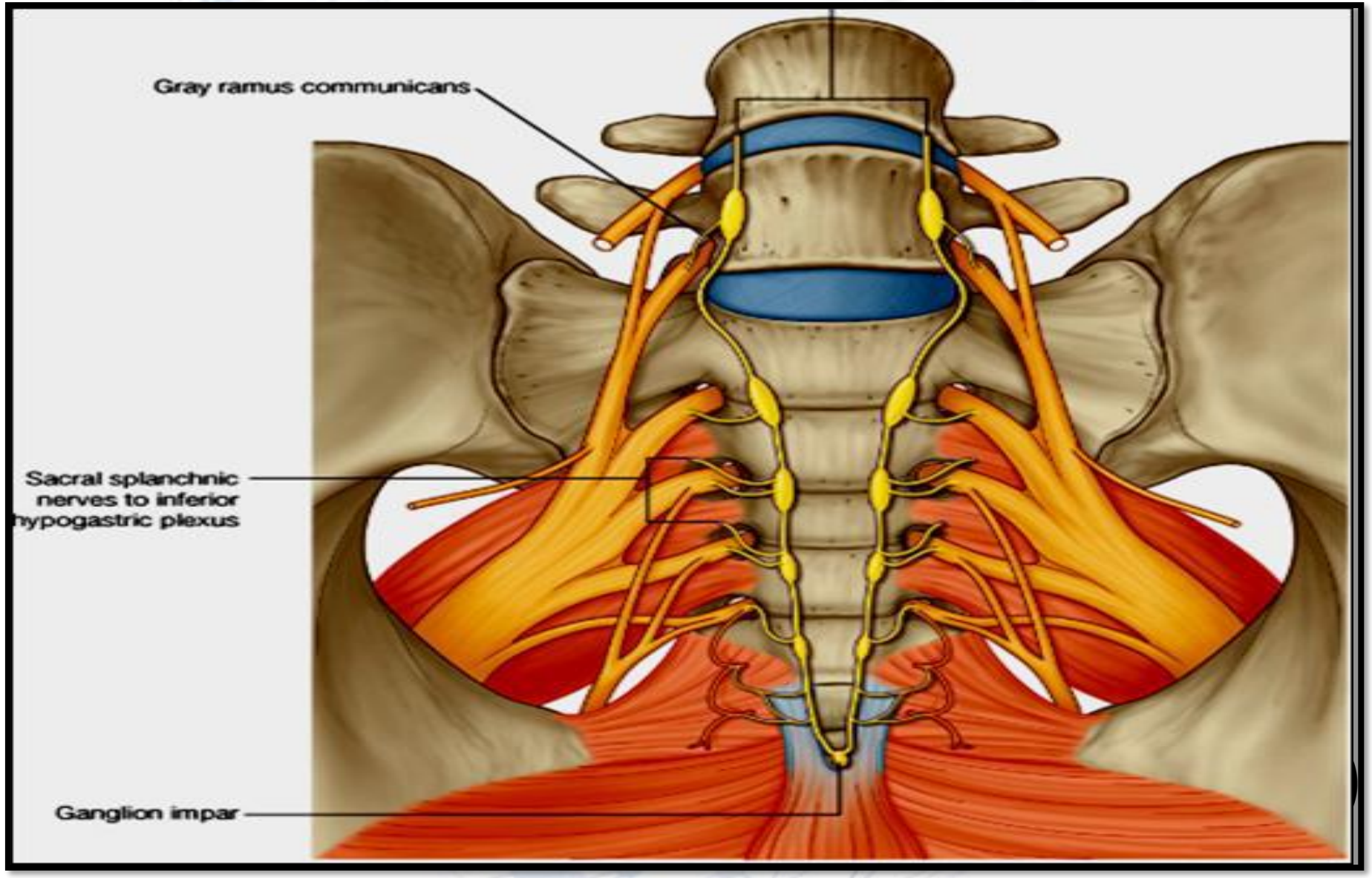
2- Sacral branches.

3- Rectal branches.

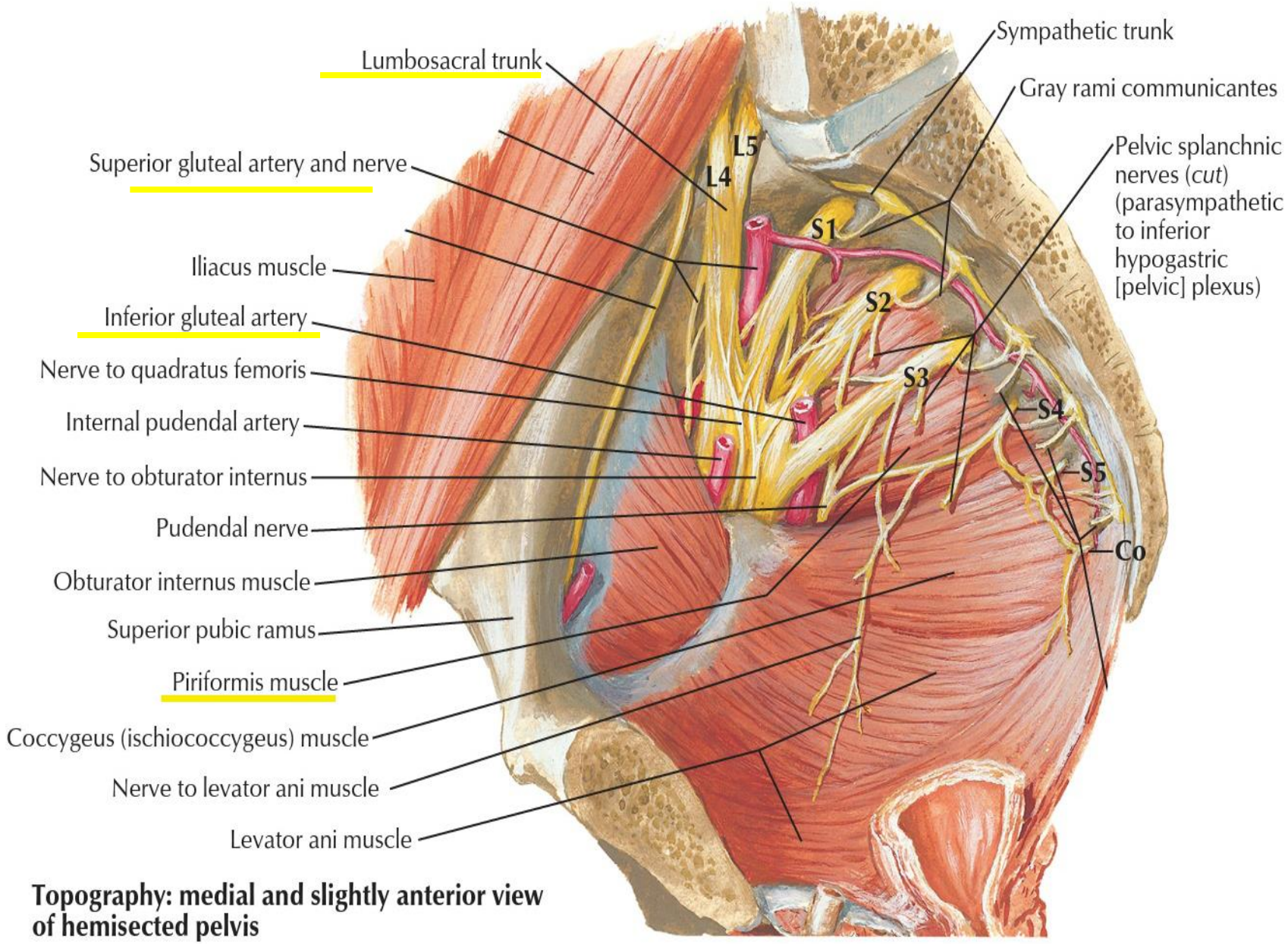


ANU MEDICAL SCHOOL PROGRAM

Sacral plexus



ANU MEDICAL SCHOOL PROGRAM



Topography: medial and slightly anterior view of hemisected pelvis

ANU MEDICAL SCHOOL PROGRAM