Uterus

N.B. if the angle of flexion is more than 170°, the position is called retroflexed. - if the angle of version is more than 90°, the position is called retroverted.

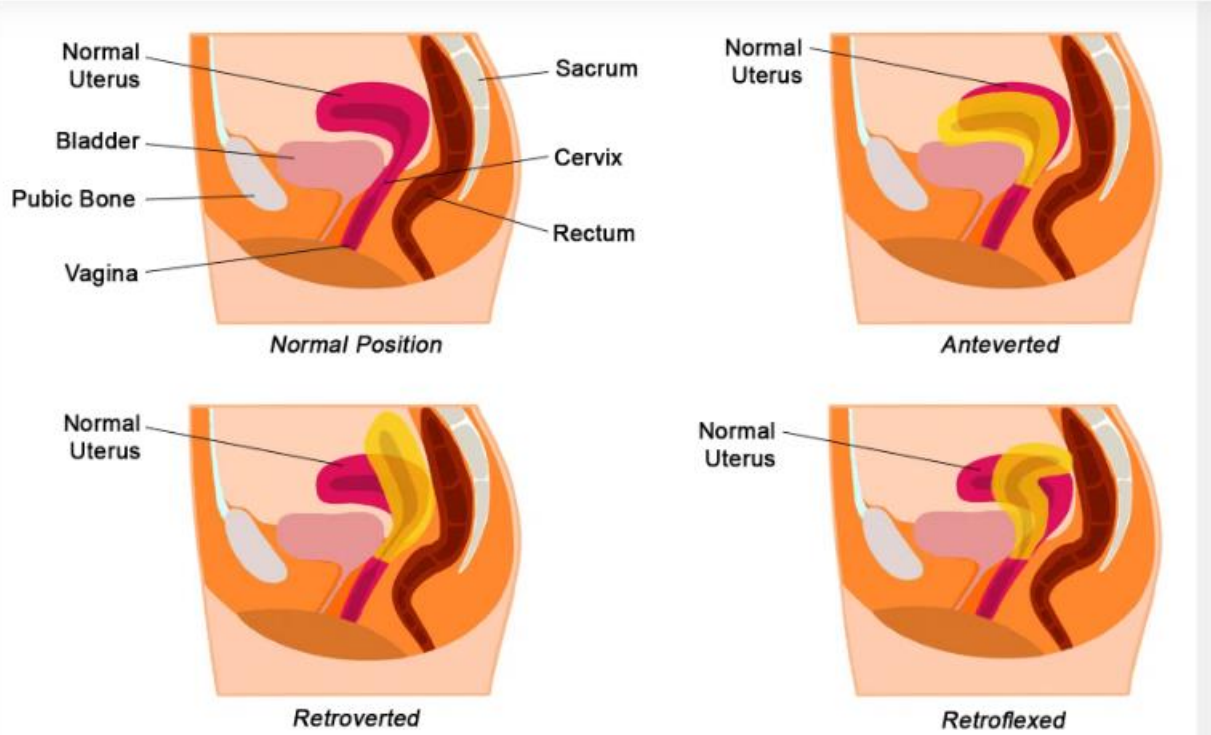


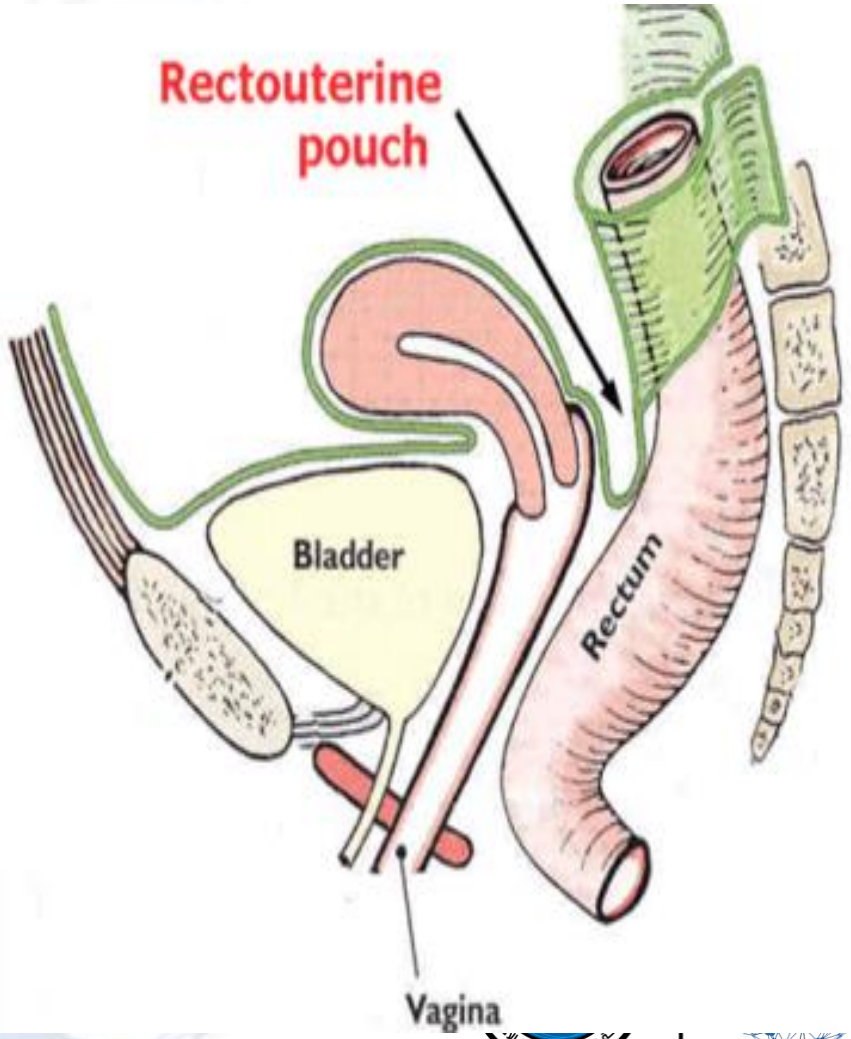
Fig 4

The normal, anteverted, retroverted and retroflexed positions of the uterus.

Relations of the uterus

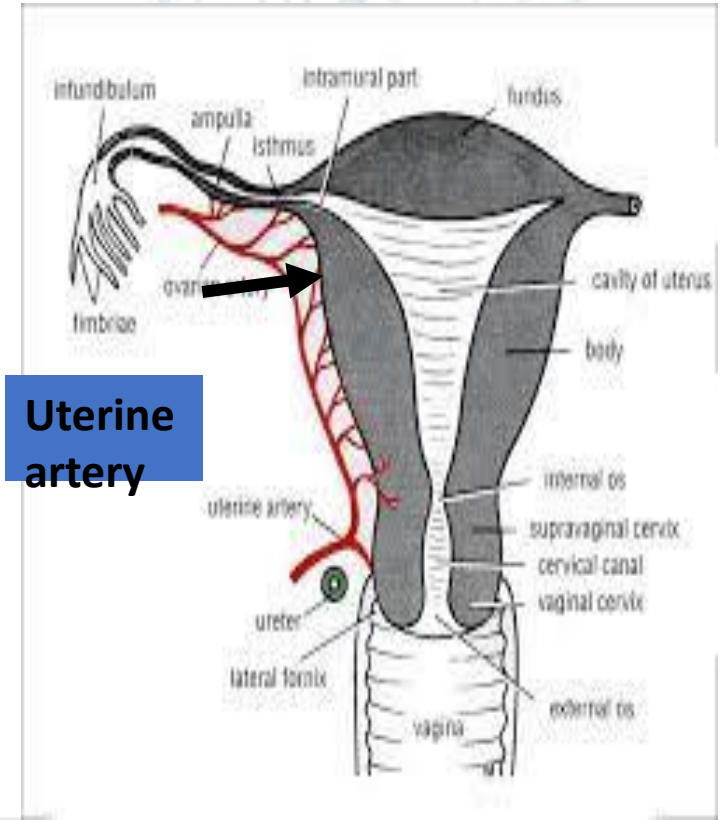
1- Upper surface: small intestine and sigmoid colon.

2- Lower surface: urinary bladder, utero-vesical pouch containing small intestine.

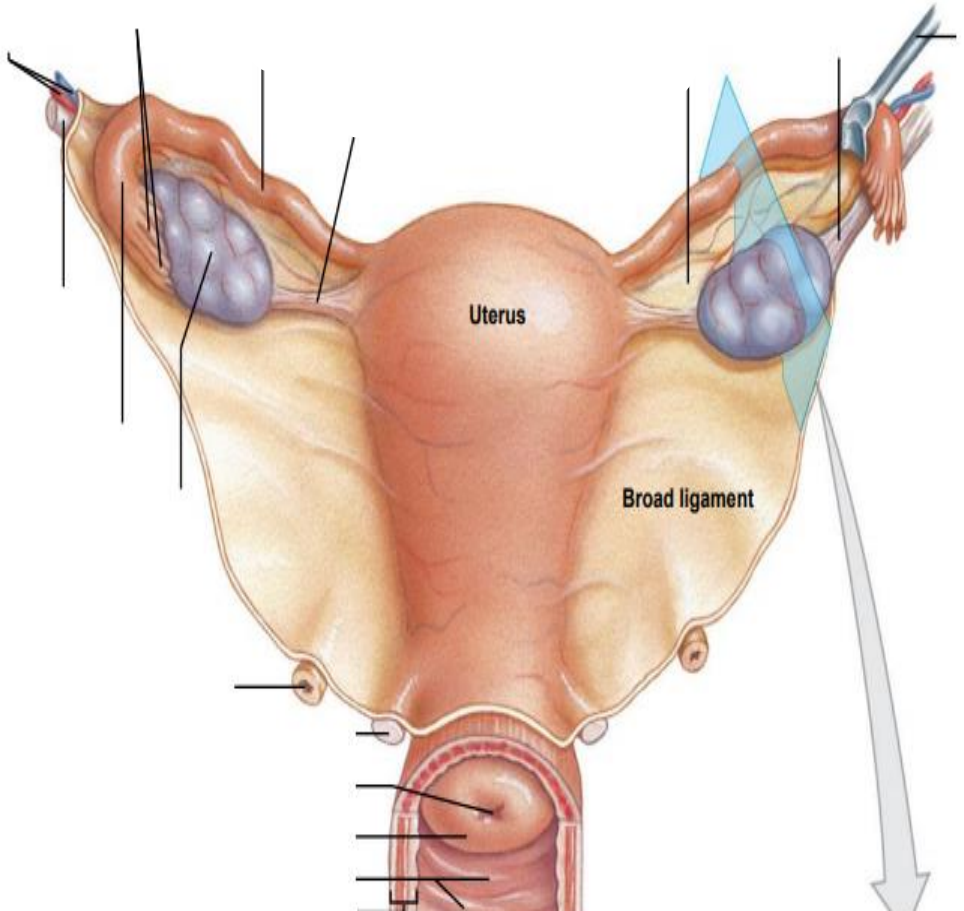


Relations of the uterus

3- Laterally : broad ligament and uterine artery.



Uterine artery



ANU MEDICAL SCHOOL PROGRAM