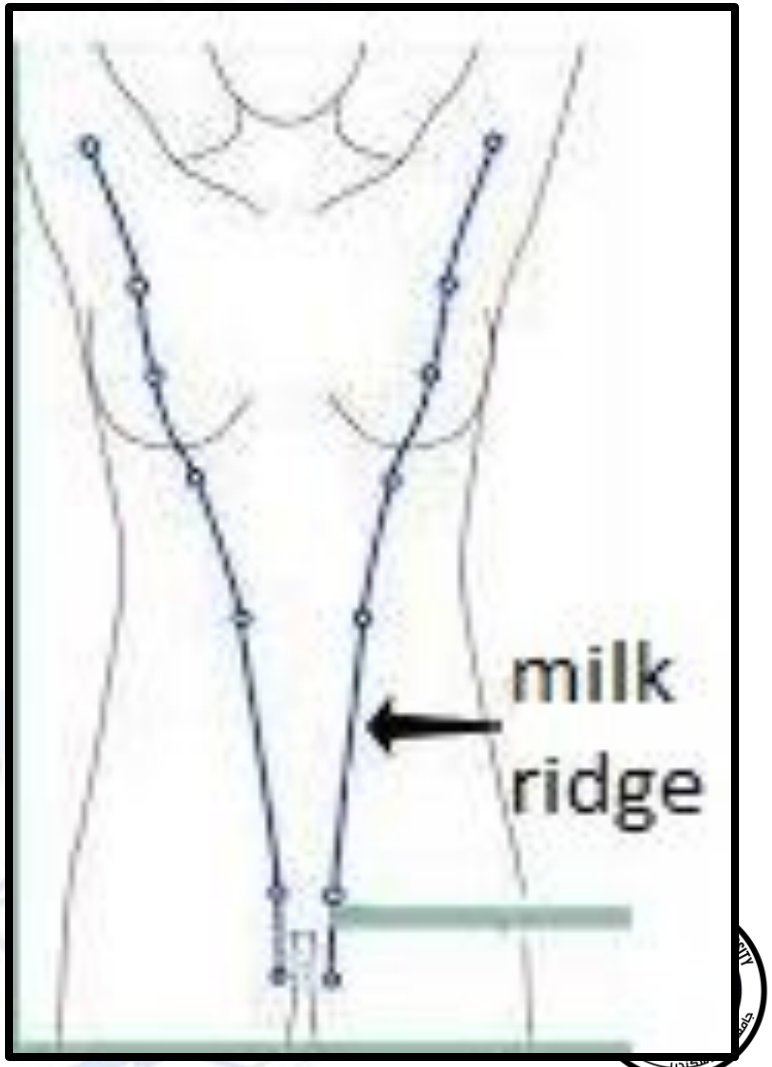
# Development of the mammary glands

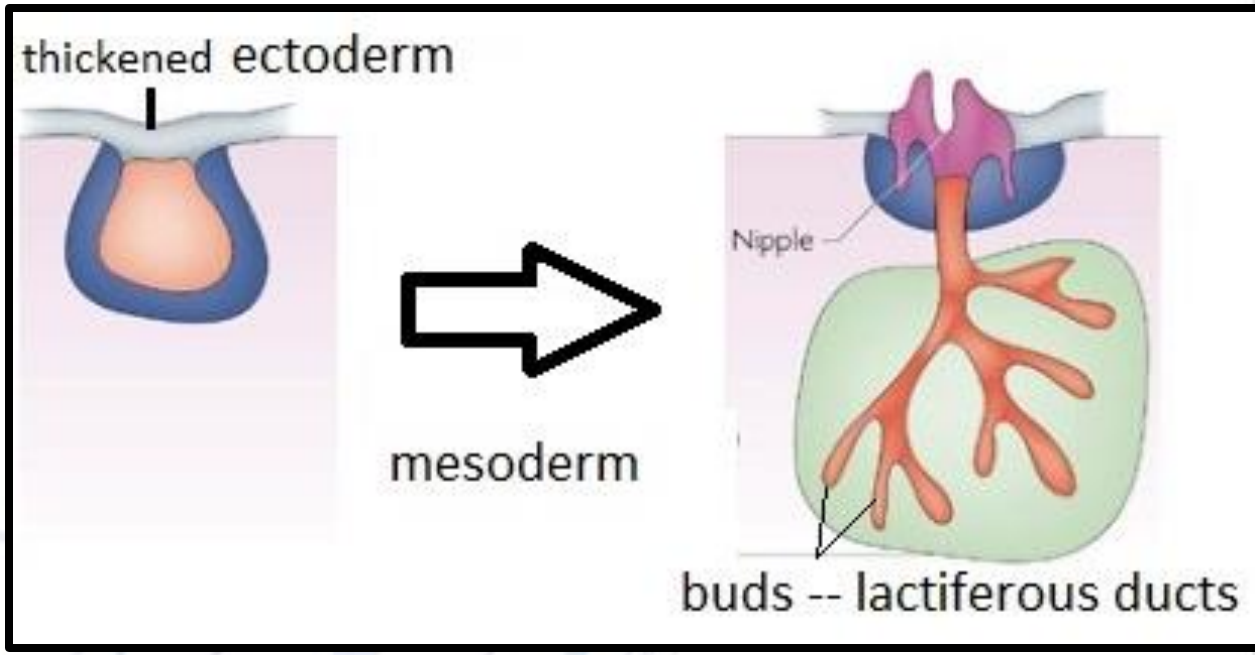
The milk ridge develops on each side as a thickening of the ectoderm extending from the axilla till the inguinal region.




ANU MEDICAL SCHOOL PROGRAM

# Development of the mammary glands

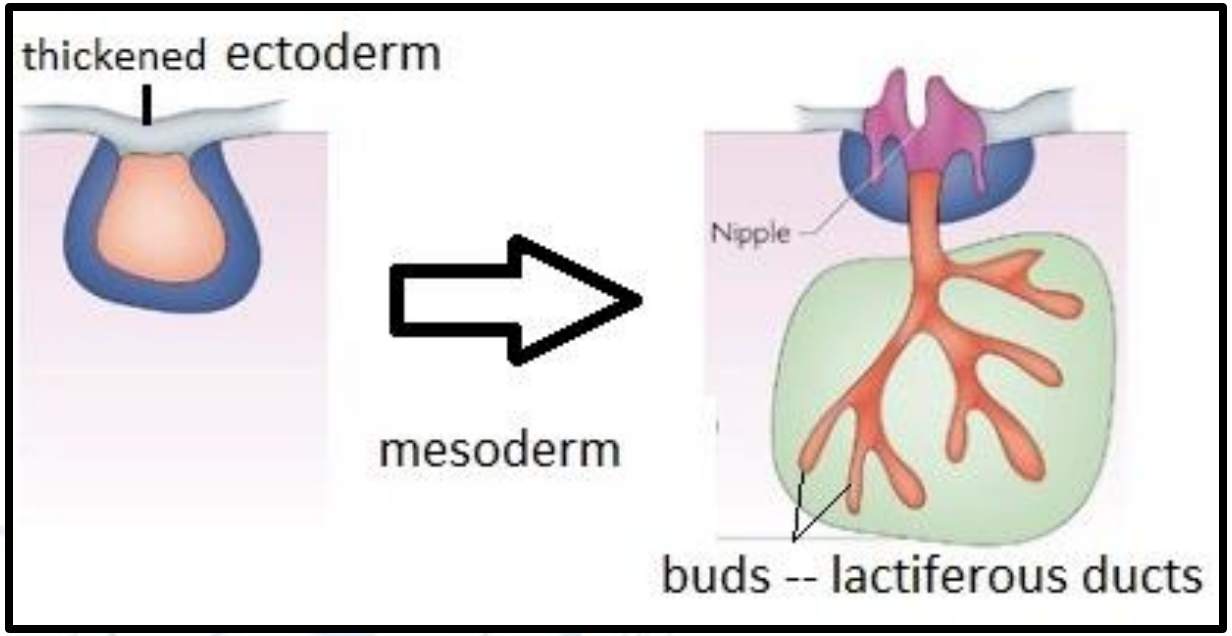
- In mammals, several mammary glands are formed along this ridge.
- In humans, the milk ridge disappears except at the pectoral region where a thickened depressed area persists that sends 15-20 buds that give smaller branches into the underlying mesoderm.
- Canalization of these buds occurs and lactiferous ducts are forms.
- Branches of the ducts form smaller ducts and alveoli of the mammary gland.
- Lactiferous ducts open in the depressed area which will be the future nipple.




ANU MEDICAL SCHOOL PROGRAM

# Development of the mammary glands

- The area around the nipple becomes dark forming the areola.
- In the neonates, the nipple is depressed but soon after birth, they become elevated due to proliferation of the underlying mesoderm.
- The fat of the mammary gland develops from the mesoderm.
- The mammary gland develops the same in both sexes, but in females development of the duct system and deposition of fat is due to the female sex hormones.




ALEXANDRIA NATIONAL UNIVERSITY

ANU MEDICAL SCHOOL PROGRAM