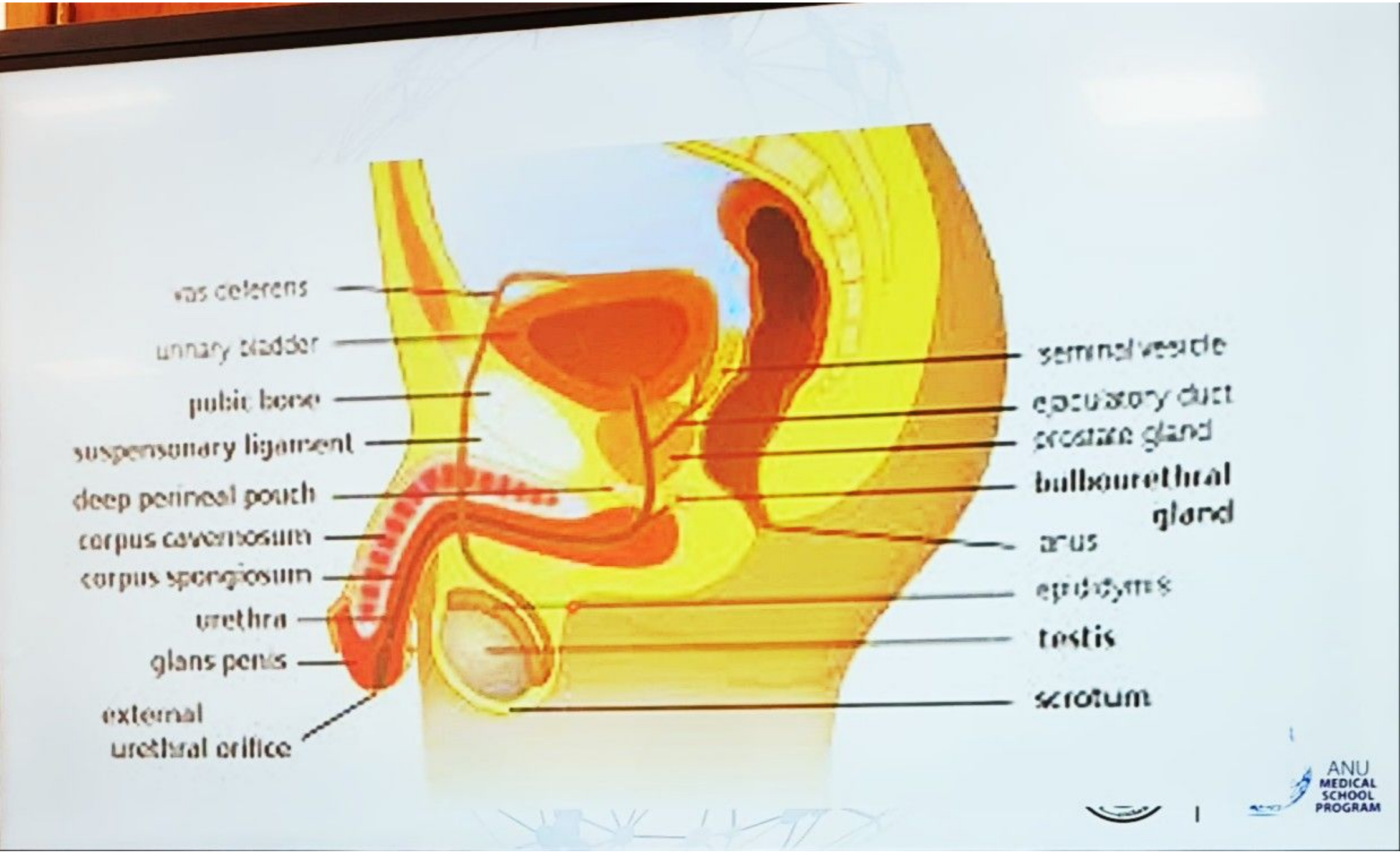
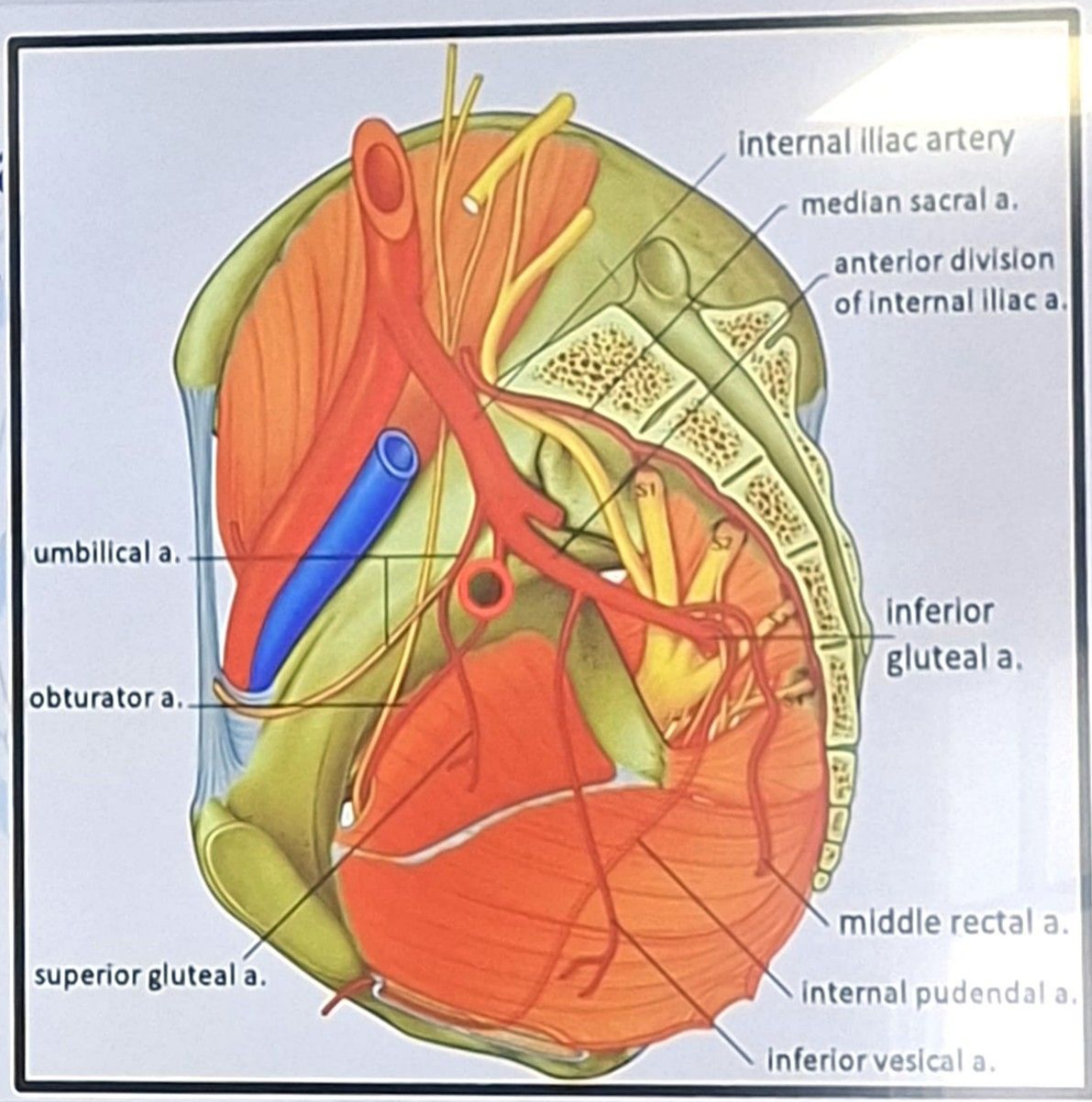


ANU MEDICAL SCHOOL PROGRAM

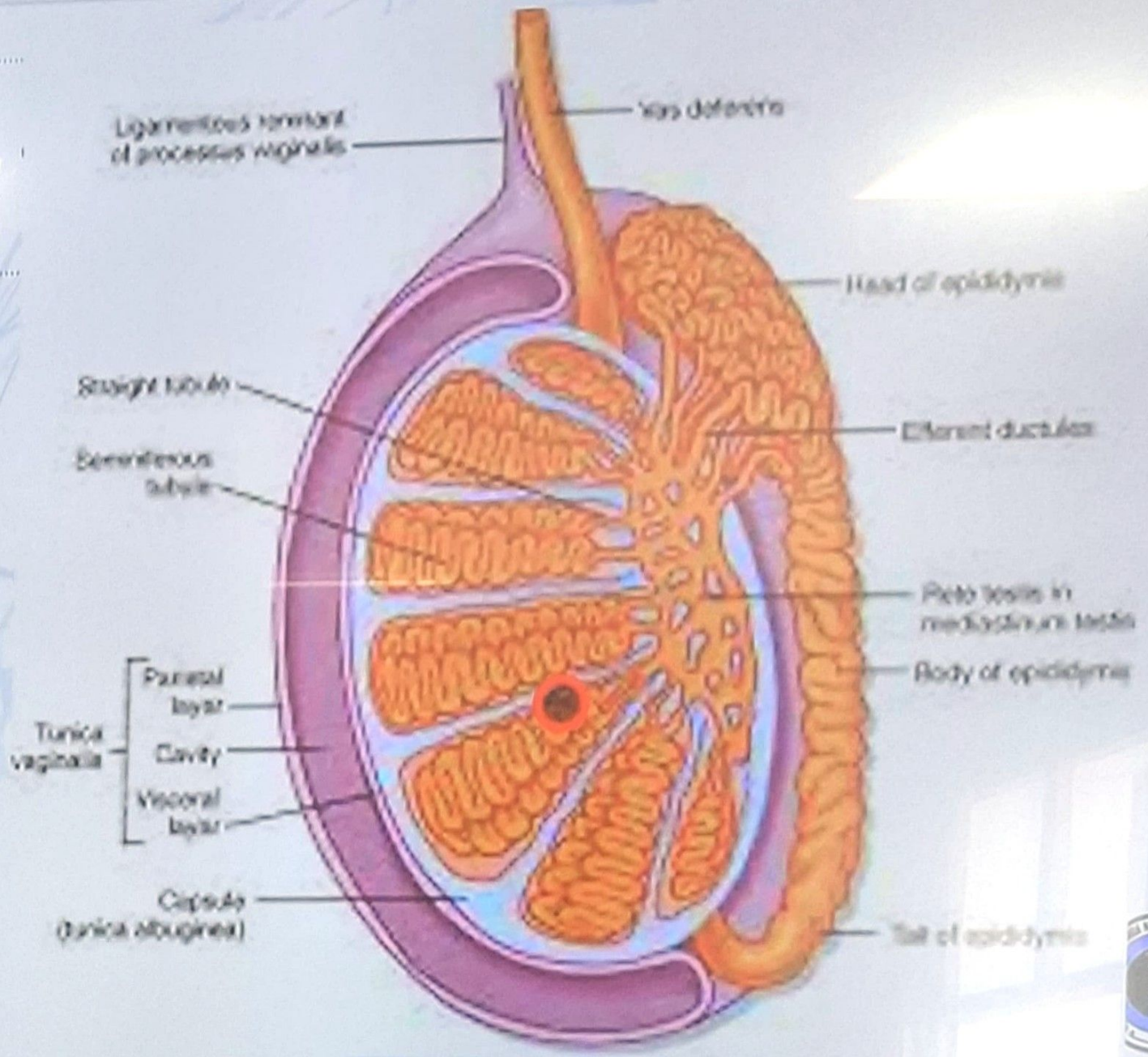
Double ta



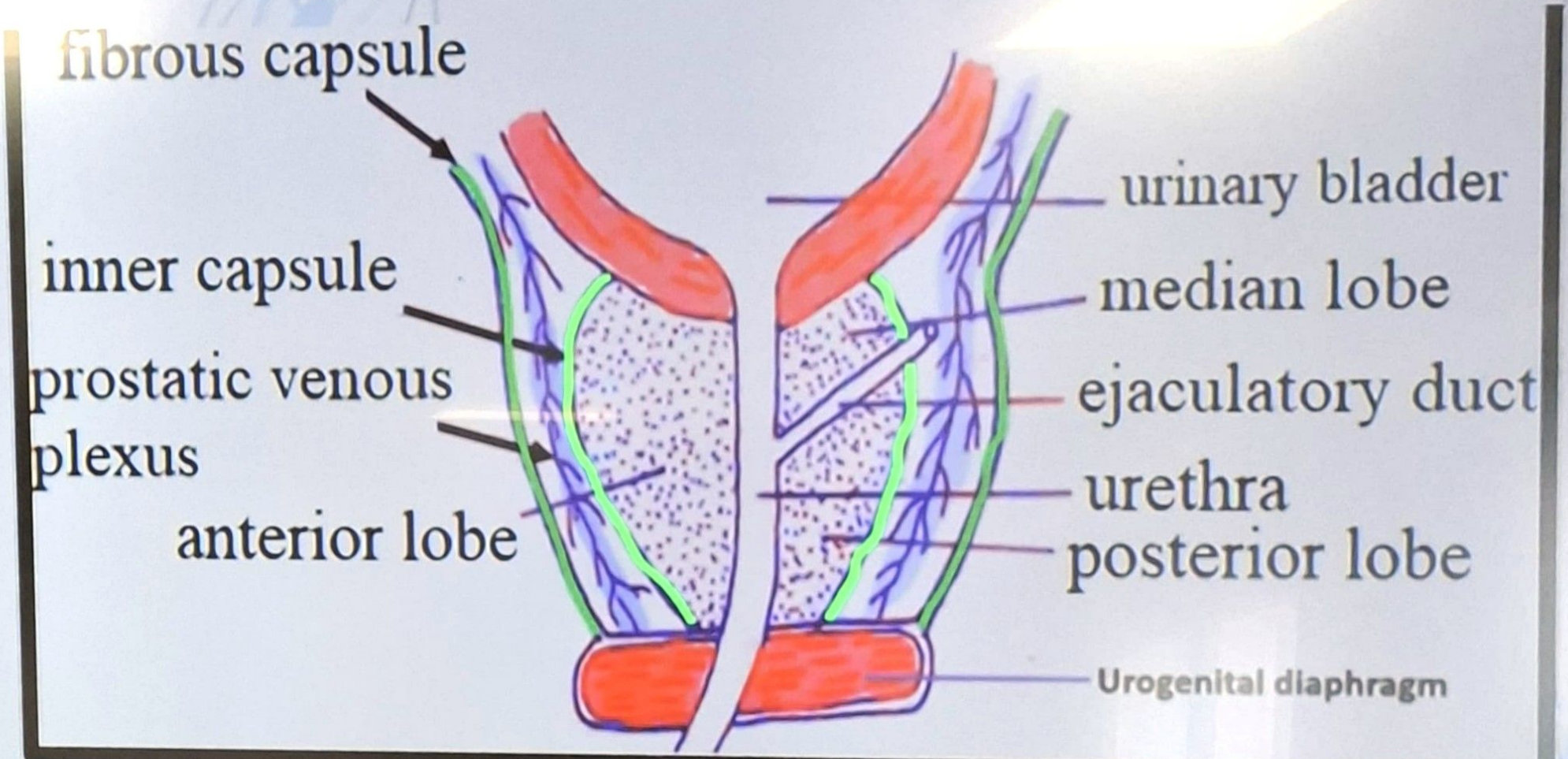
ANU MEDICAL SCHOOL PROGRAM

Notes Comments

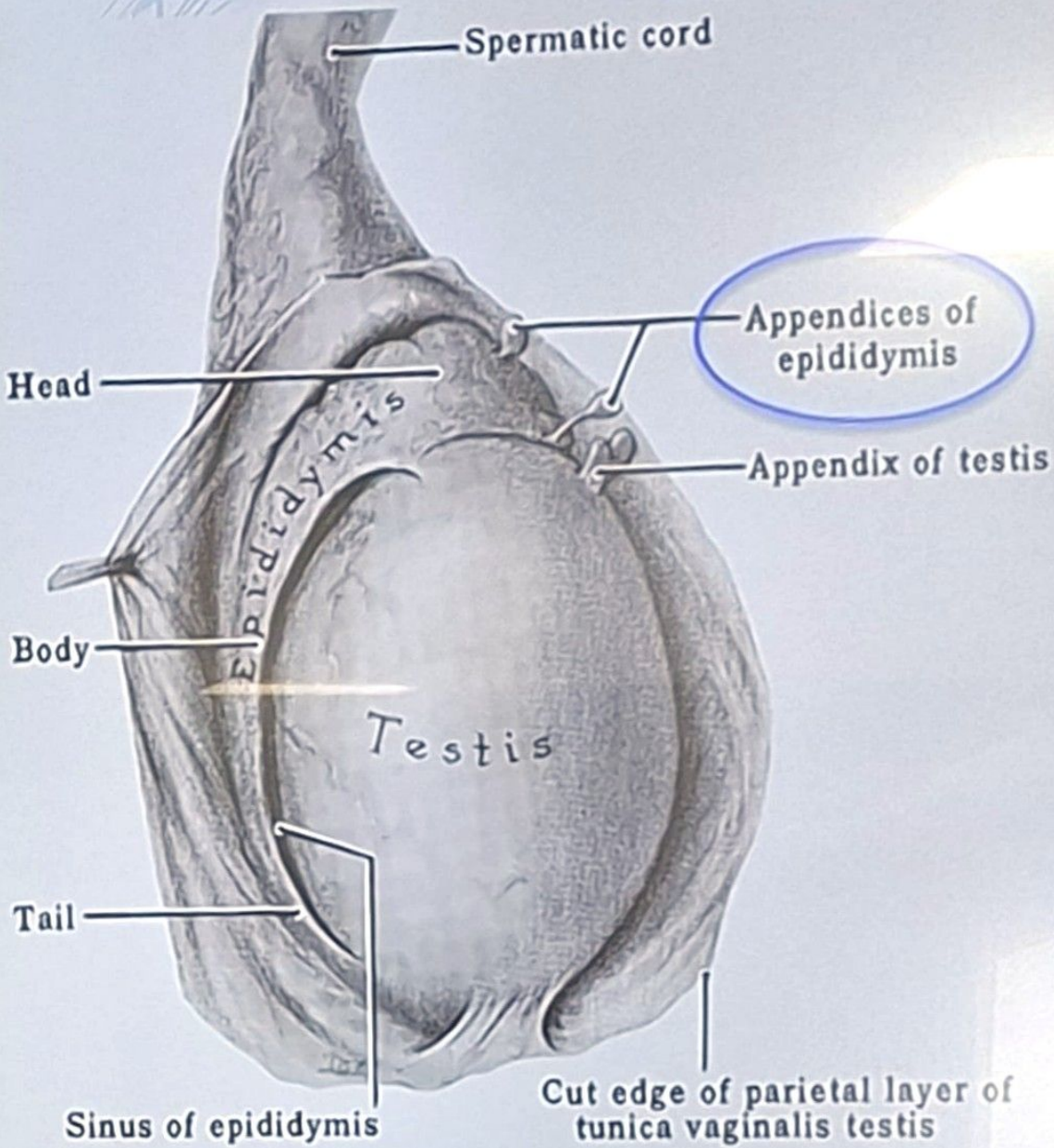
uble


Ligamentous remnant of processus vaginalis
Vas deferens
Head of epididymis
Straight tubule
Efferent ductules
Seminiferous tubule
Rete testis in mediastinum testis
Body of epididymis
Parietal layer
Tunica vaginalis
Cavity
Visceral layer
Capsule (tunica albuginea)
Tail of epididymis

Double tap to add title



ANU MEDICAL SCHOOL PROGRAM


Spermatic cord
Appendices of epididymis
Head
Epididymis
Appendix of testis
Body
Testis
Tail
Sinus of epididymis
Cut edge of parietal layer of tunica vaginalis testis