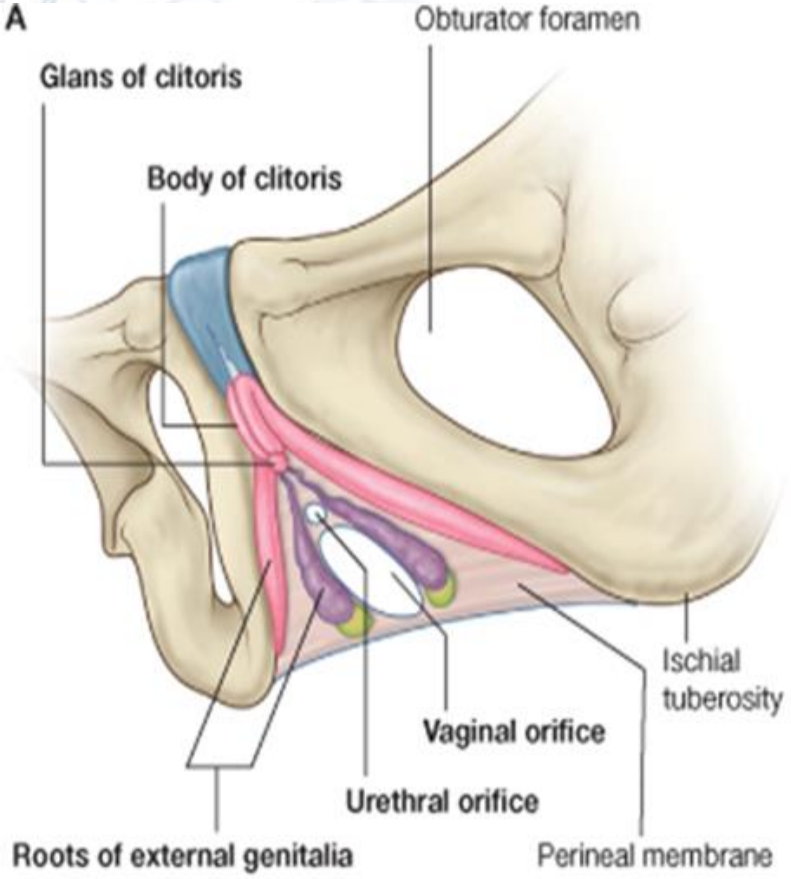
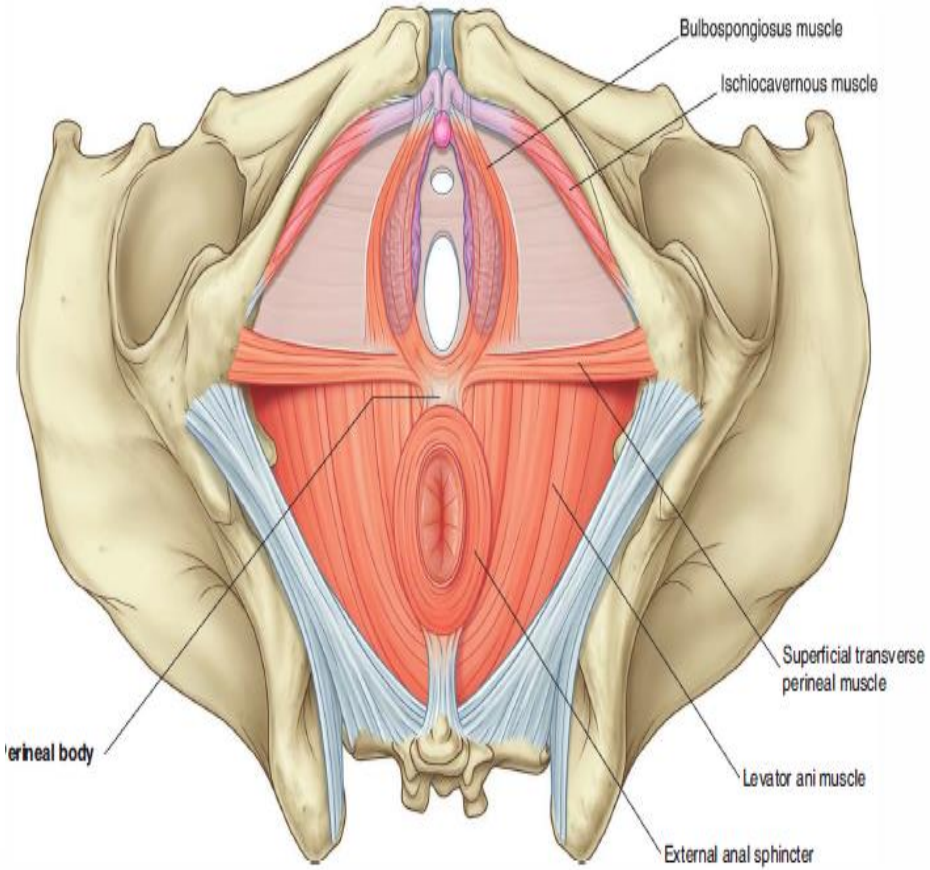
# Superficial perineal pouch
# Contents in Female:

1- Root of clitoris: ( 2 bulbs of vestibule and 2 crura of clitoris).



# Superficial perineal pouch
# Contents in females

2- Muscles: 3 pairs of muscles :

a. Superficial transverse perineal.

b. Ischiocavernosus that cover the crura.

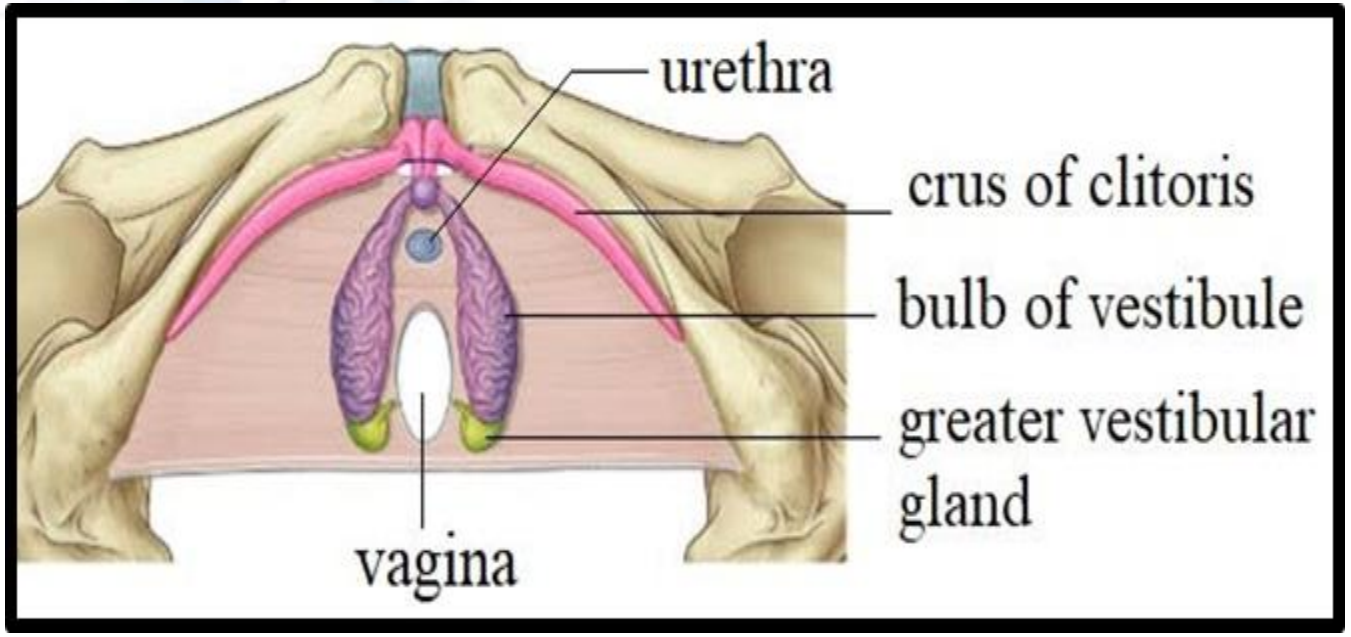
c. Bulbospongiosus that cover the bulbs.

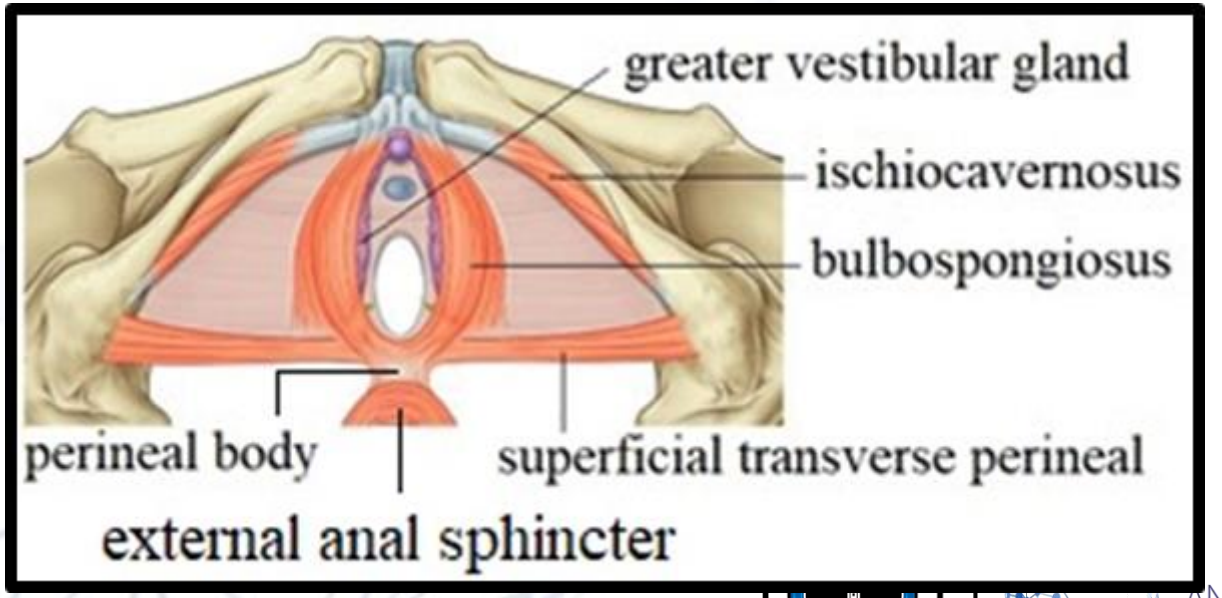
3- Arteries: deep artery and dorsal artery of clitoris, labial arteries.

4- Nerves: dorsal nerve of clitoris and labial nerves.

5- Veins: deep dorsal vein of clitoris.

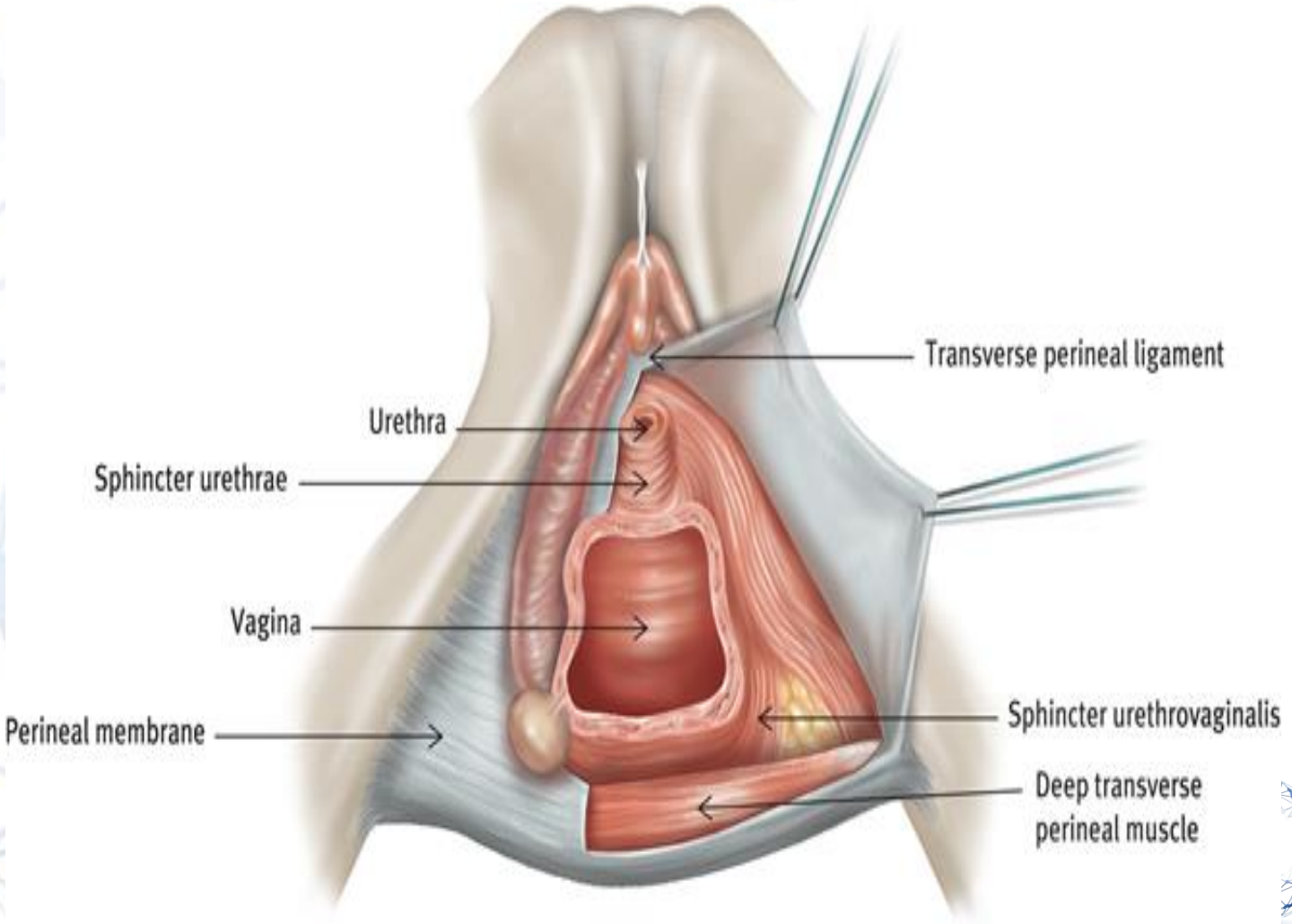
6- Greater vestibular glands: deep to the bulb on each side, their ducts open in the vestibule of the vagina lateral to the vaginal opening.



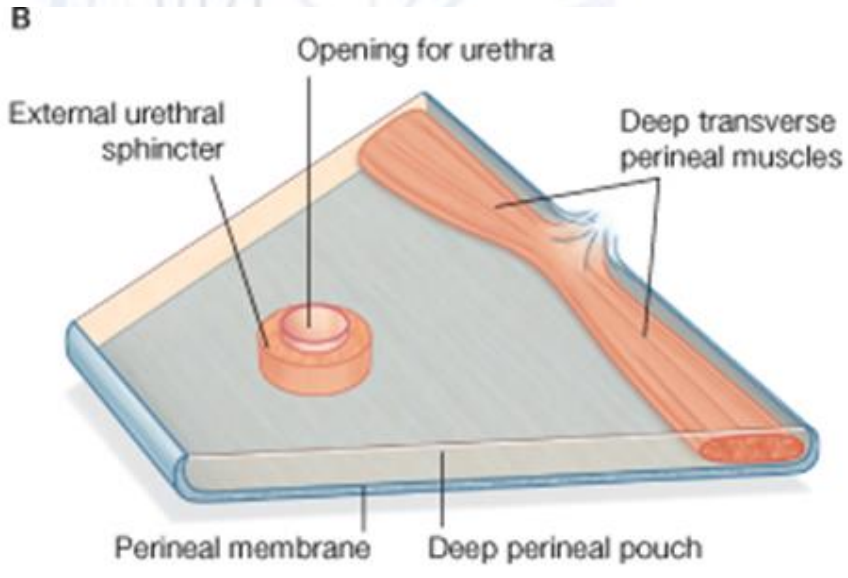

ANU MEDICAL SCHOOL PROGRAM

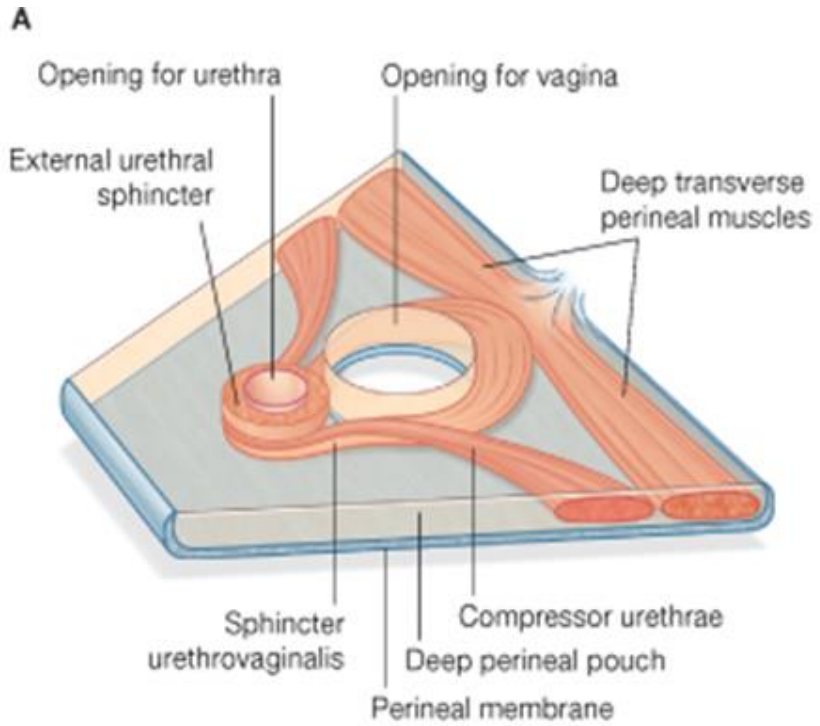
# Deep perineal pouch




ANU MEDICAL SCHOOL PROGRAM

# Deep perineal pouch




Drake et al: Gray's Anatomy for Students - www.studentc

ANU MEDICAL SCHOOL PROGRAM

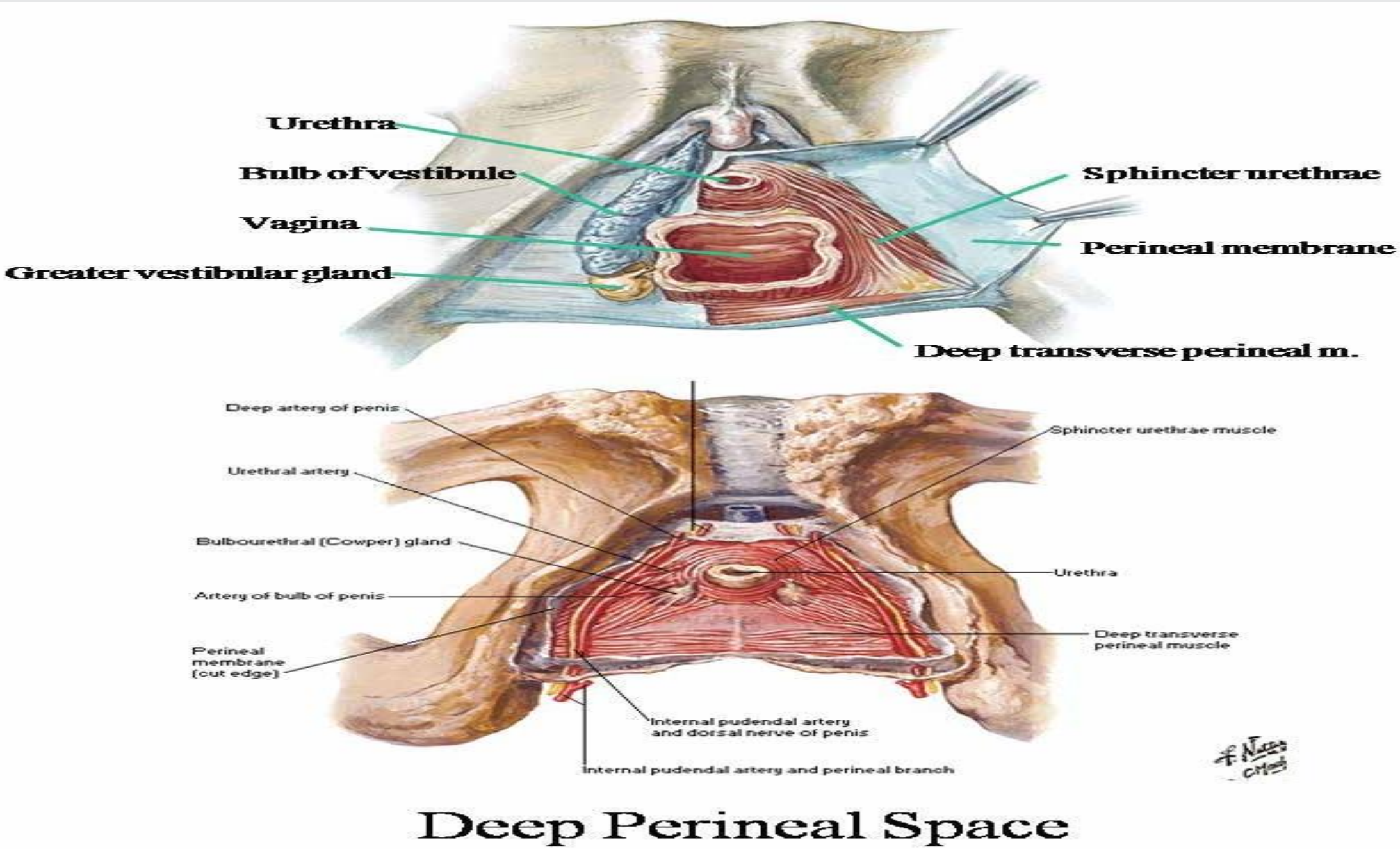



*Fig. 35: photograph for the perineum showing the deep perineal pouch.*