Perineum II

Prof. Wafaa Abdel Rahman
Prof. of Anatomy and Embryology

ALEXANDRIA NATIONAL UNIVERSITY
ALEXANDRIA
جامعة الإسكندرية الأهلية
ANU
MEDICAL
SCHOOL
PROGRAM

ILOs

1- Identify the boundaries and contents of the recto-anal triangle.

2- Illustrate the internal pudendal vessels and its distribution.

3- Identify the pudendal nerve and its distribution.

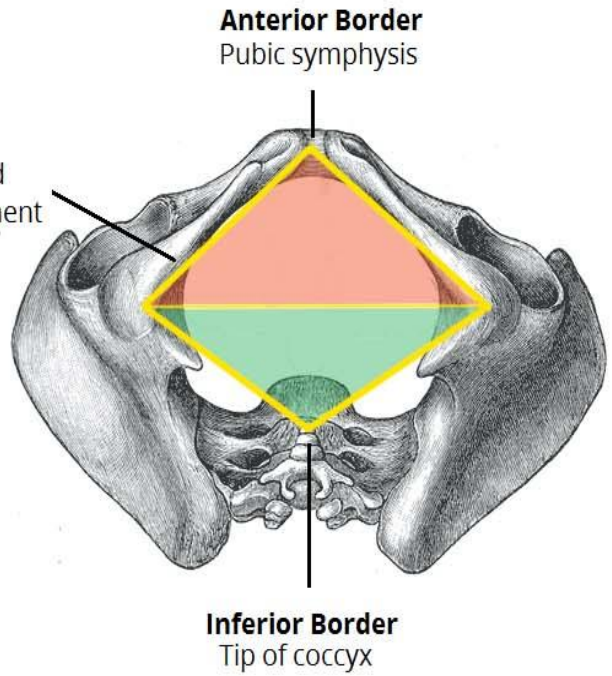
4- Appraise the clinical importance of the perineal body.

ALEXANDRIA NATIONAL UNIVERSITY
ANU MEDICAL SCHOOL PROGRAM

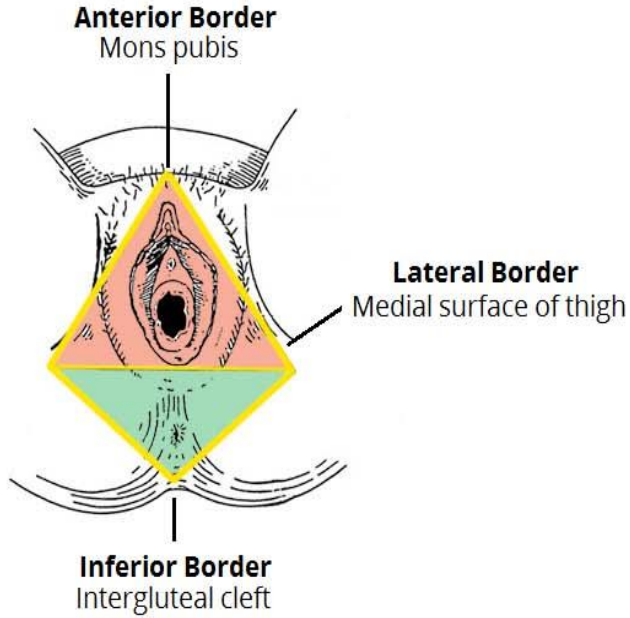
Perineum

- It is the lowermost part of the trunk that includes the structures that occupy the pelvic outlet.

Anatomical Borders:



Surface Borders:



ANU MEDICAL SCHOOL PROGRAM

- A transverse line joining the anterior ends of the ischial tuberosities divides the diamond-shaped perineum into two triangles.

1. The anal triangle.
2. The urogenital triangle.

