Recto-anal triangle

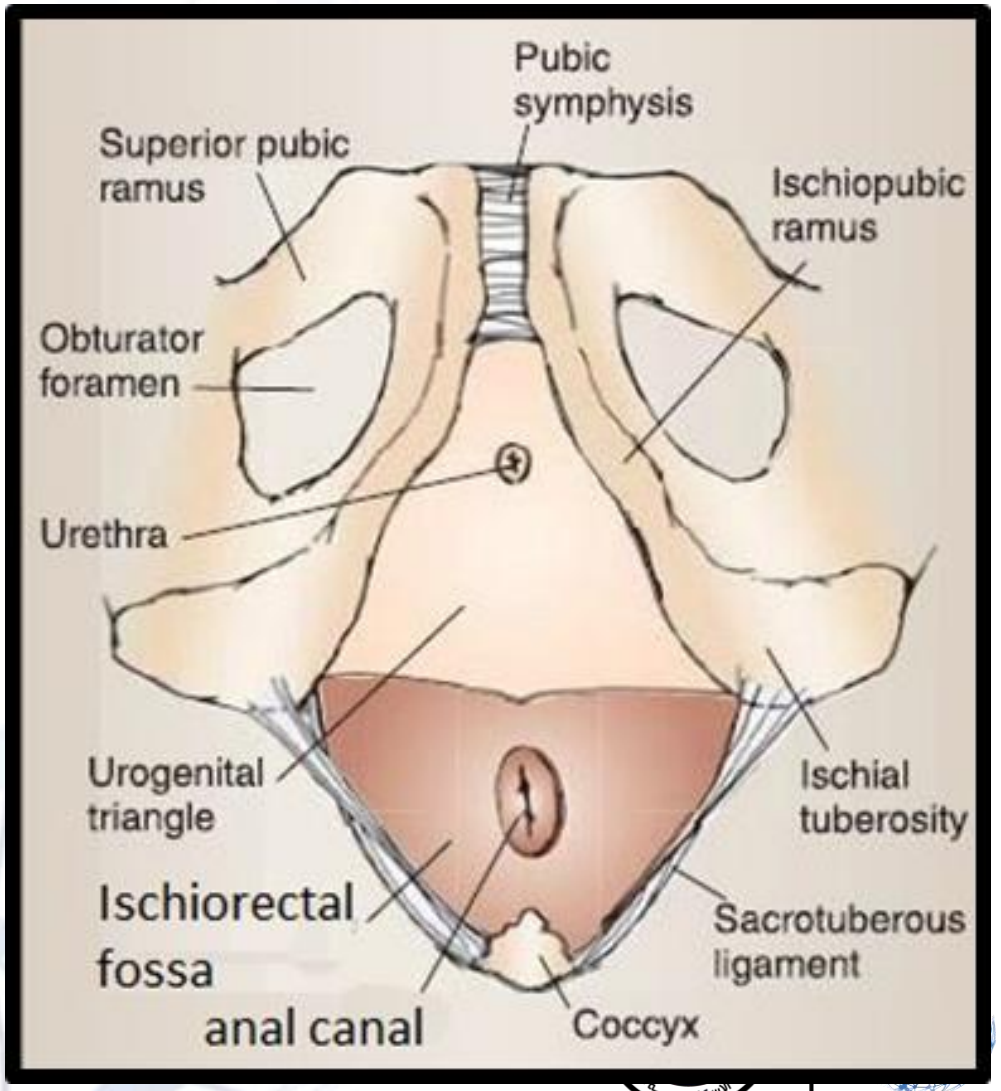
Boundaries :

1. Anterior : imaginary line between the ischial tuberosities.
2. Lateral : sacrotuberous ligaments.
3. Posterior : tip of the coccyx.

Contents :

1- Lower part of anal canal.

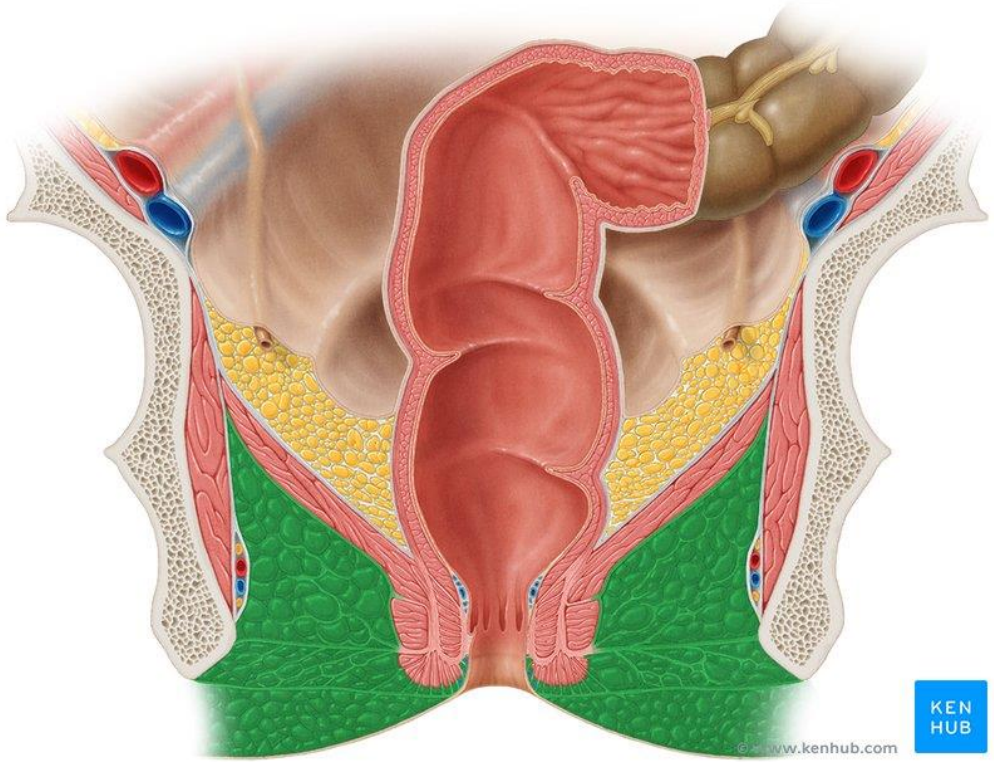
2- Ischiorectal fossa on each side.



ANU MEDICAL SCHOOL PROGRAM

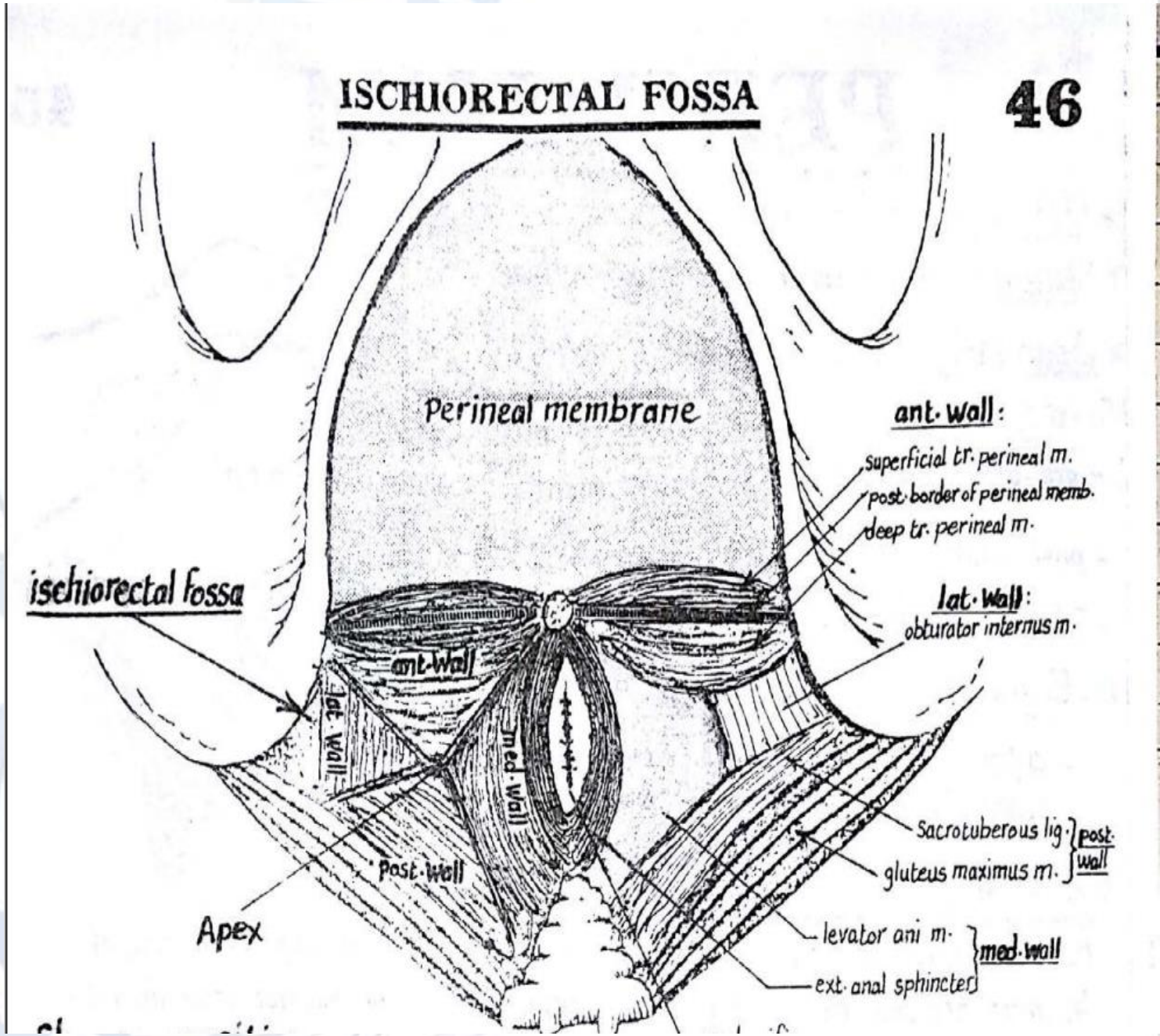
Ischiorectal fossa

- It is a wedge-shaped space on each side of the anal canal.



ALEXANDRIA NATIONAL UNIVERSITY
ANU MEDICAL SCHOOL PROGRAM

Ischiorectal fossa

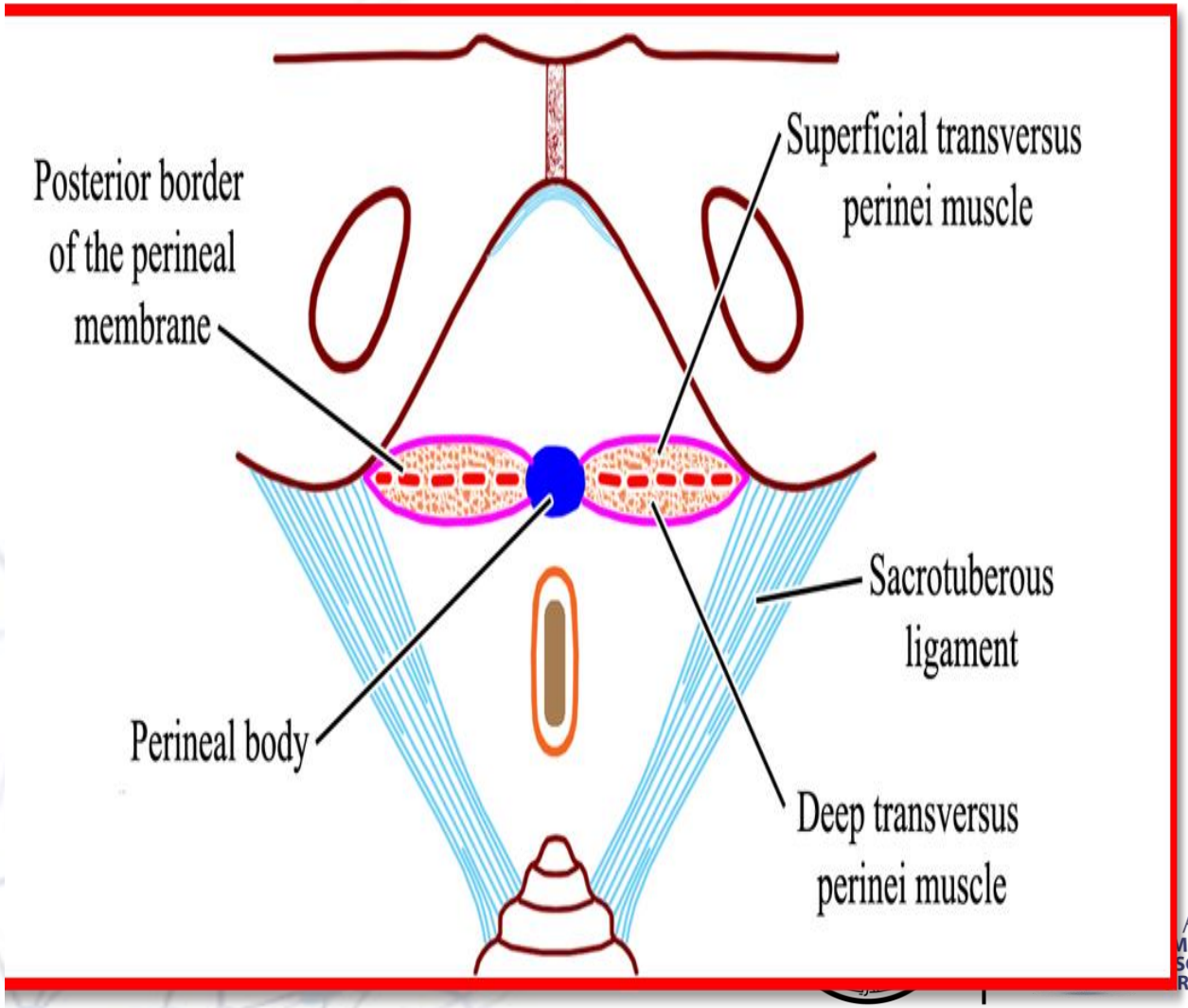


Ischiorectal fossa

Boundaries :

1- Anterior : posterior border of perineal membrane and superficial and deep transverse perineal muscles.

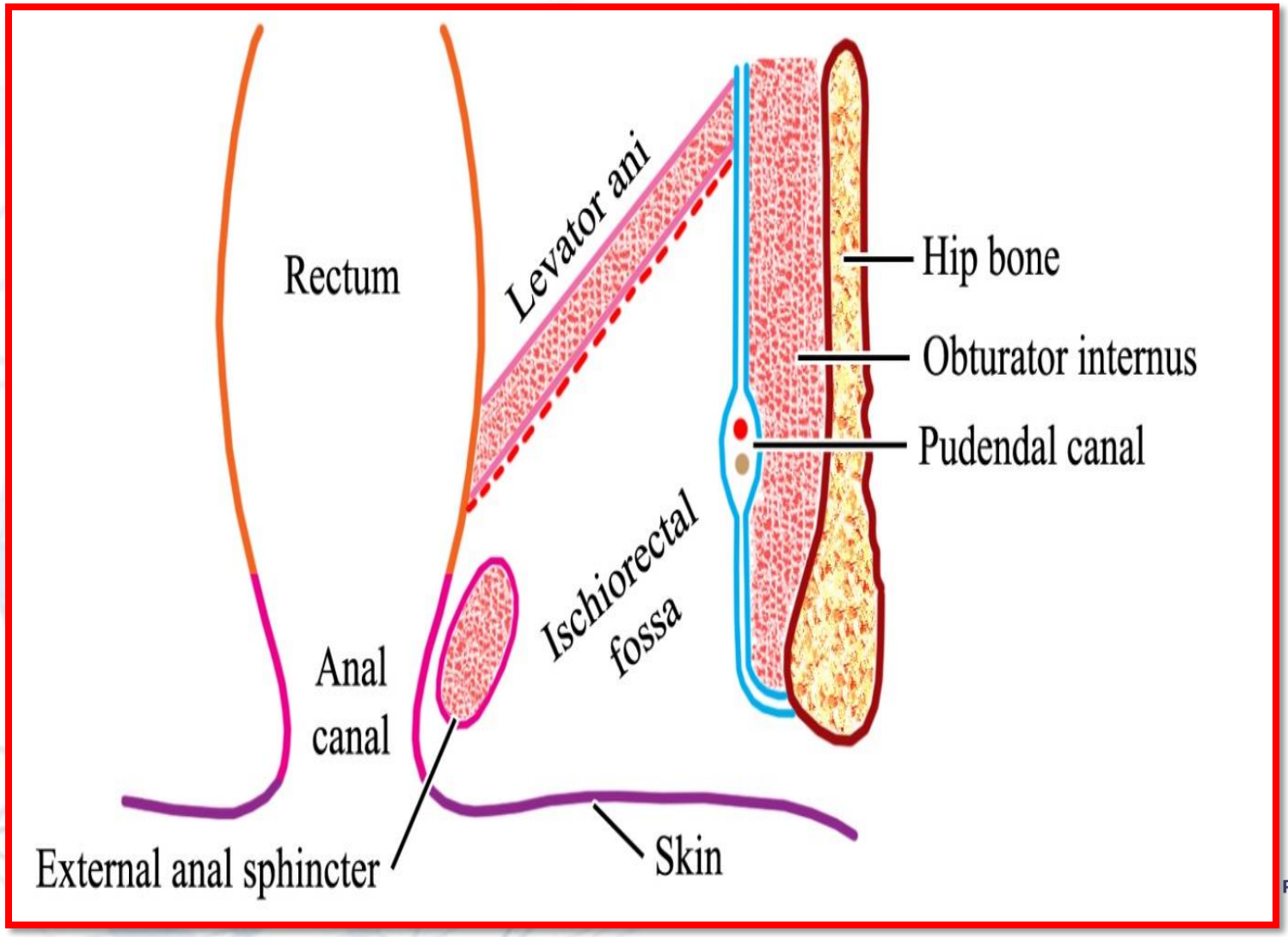
2- Posterior : sacrotuberous ligament.



ANU MEDICAL SCHOOL PROGRAM

Ischiorectal fossa

Boundaries :



ANU MEDICAL SCHOOL PROGRAM

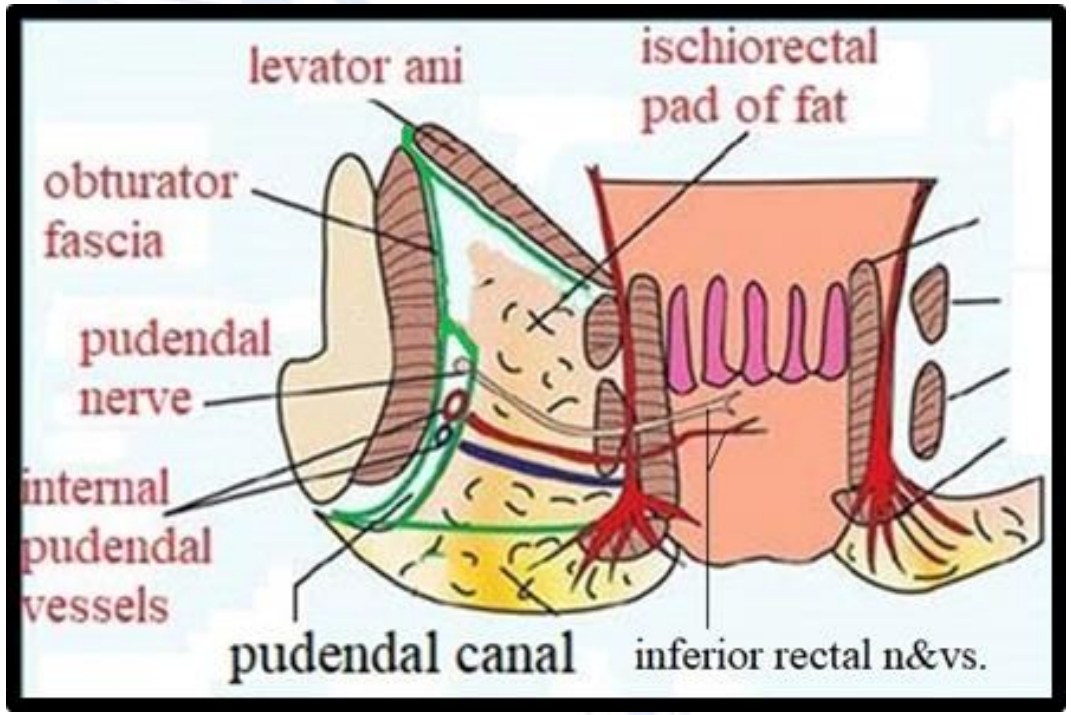
Ischiorectal fossa

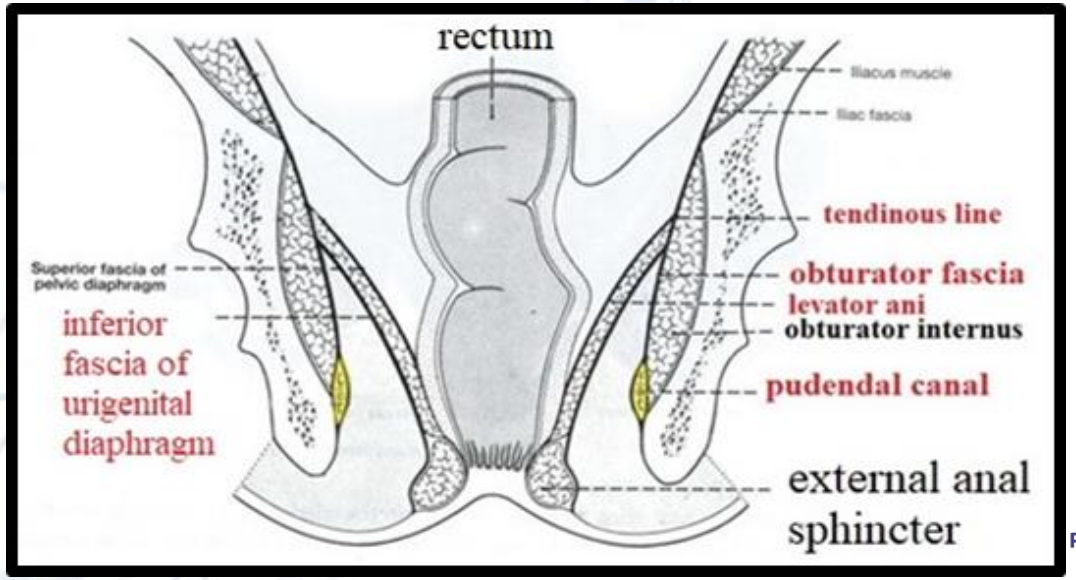
3- Lateral : obturator internus muscle and fascia and pudendal canal.

4- Medial : sloping wall made by levator ani and external anal sphincter.

5- Superior : tendinous line of obturator fascia (origin of levator ani).

6- Inferior : skin of the perineum.





ANU MEDICAL SCHOOL PROGRAM