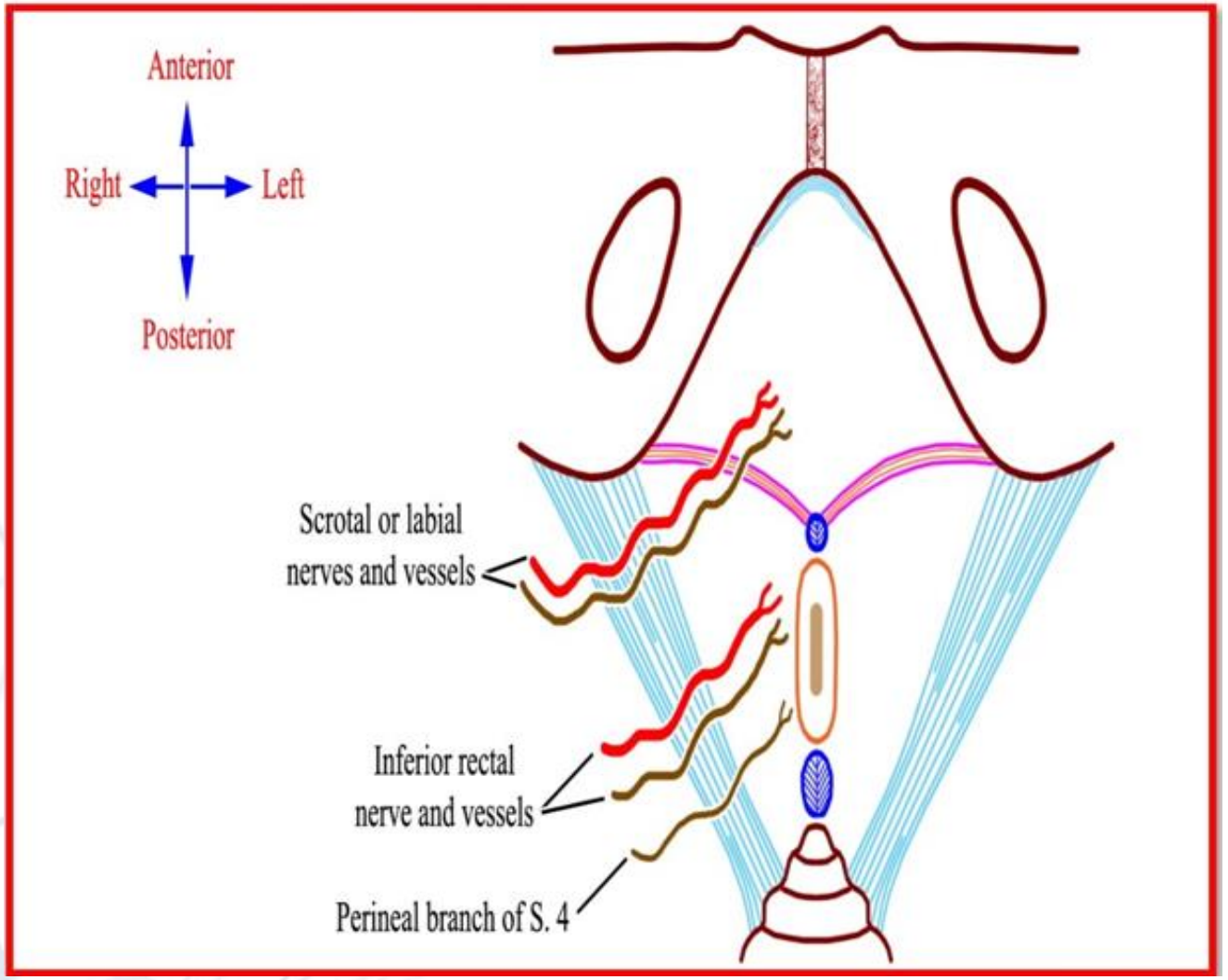
Contents of ischiorectal fossa

- **Ischiorectal pad of fat** to allow distension of the anal canal during defecation.
- **Vessels** : inferior rectal and scrotal or labial.
- **Nerves** : inferior rectal and scrotal or labial.



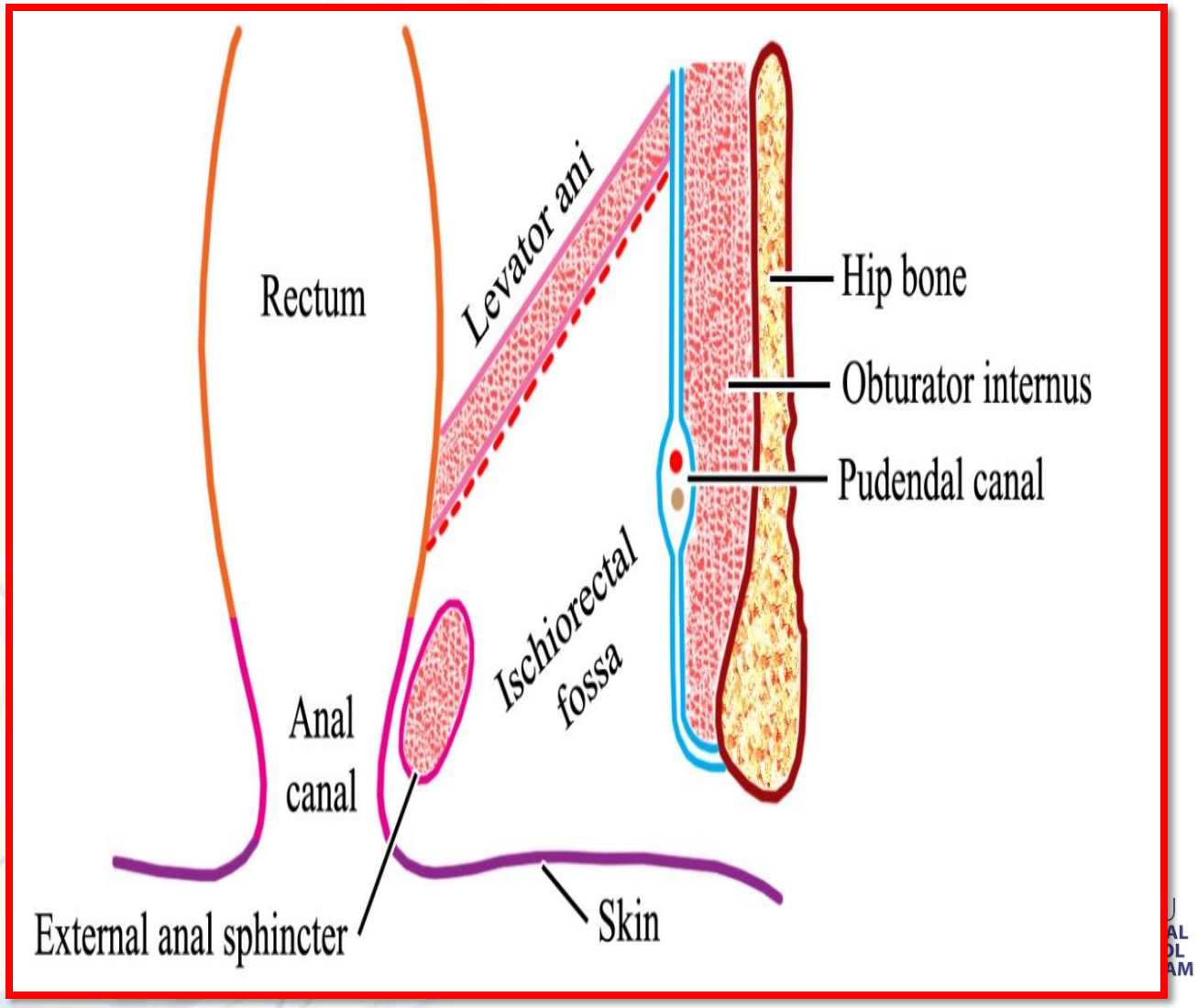
The Pudendal canal

It is splitting of the obturator fascia on the medial side of the ischial tuberosity (lateral wall of ischiorectal fossa).

Contents:

1- Internal pudendal artery.

2- Pudendal nerve.



The Pudendal canal

It is splitting of the obturator fascia on the medial side of the ischial tuberosity (lateral wall of ischiorectal fossa).

Contents:

1- Internal pudendal artery.

2- Pudendal nerve.

