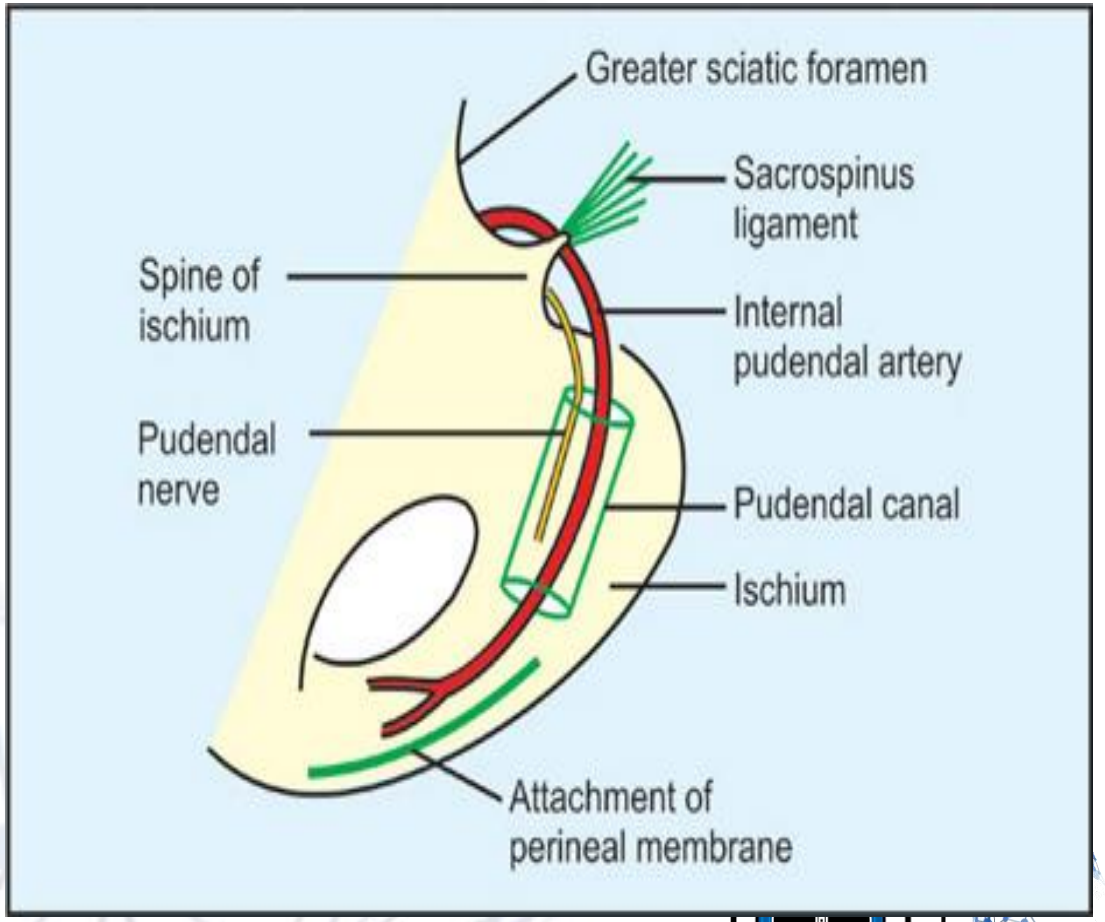
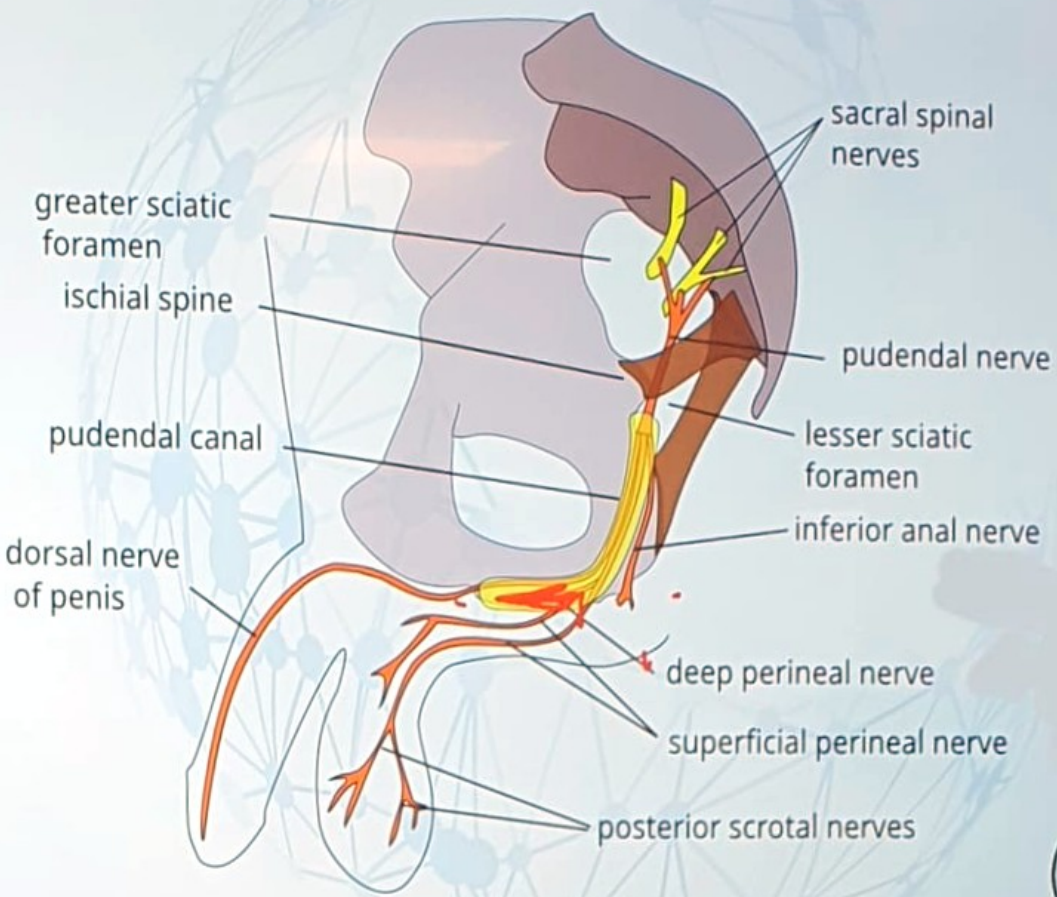
The Pudendal canal

- Lesser sciatic foramen
- Deep perineal pouch

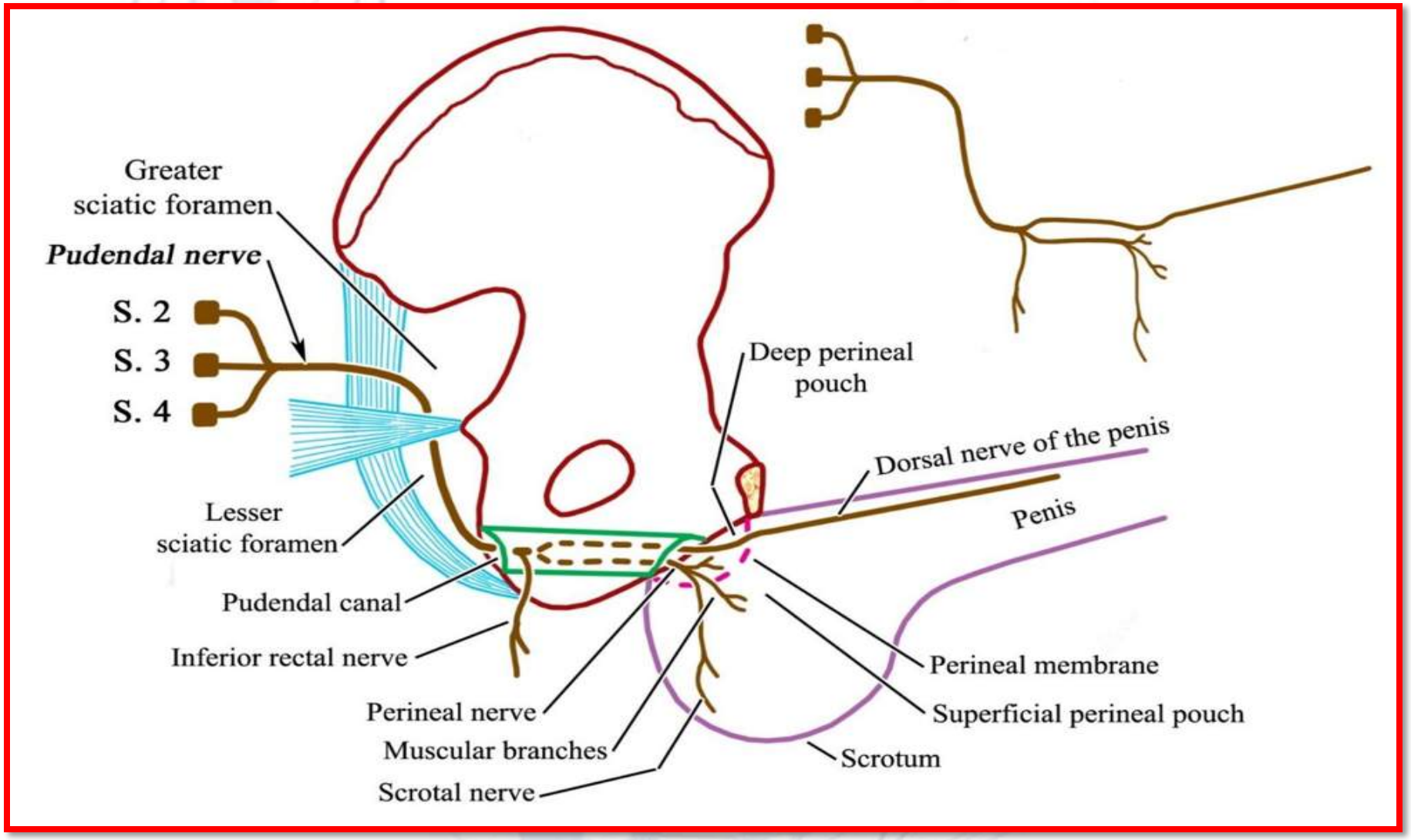


ANU MEDICAL SCHOOL PROGRAM



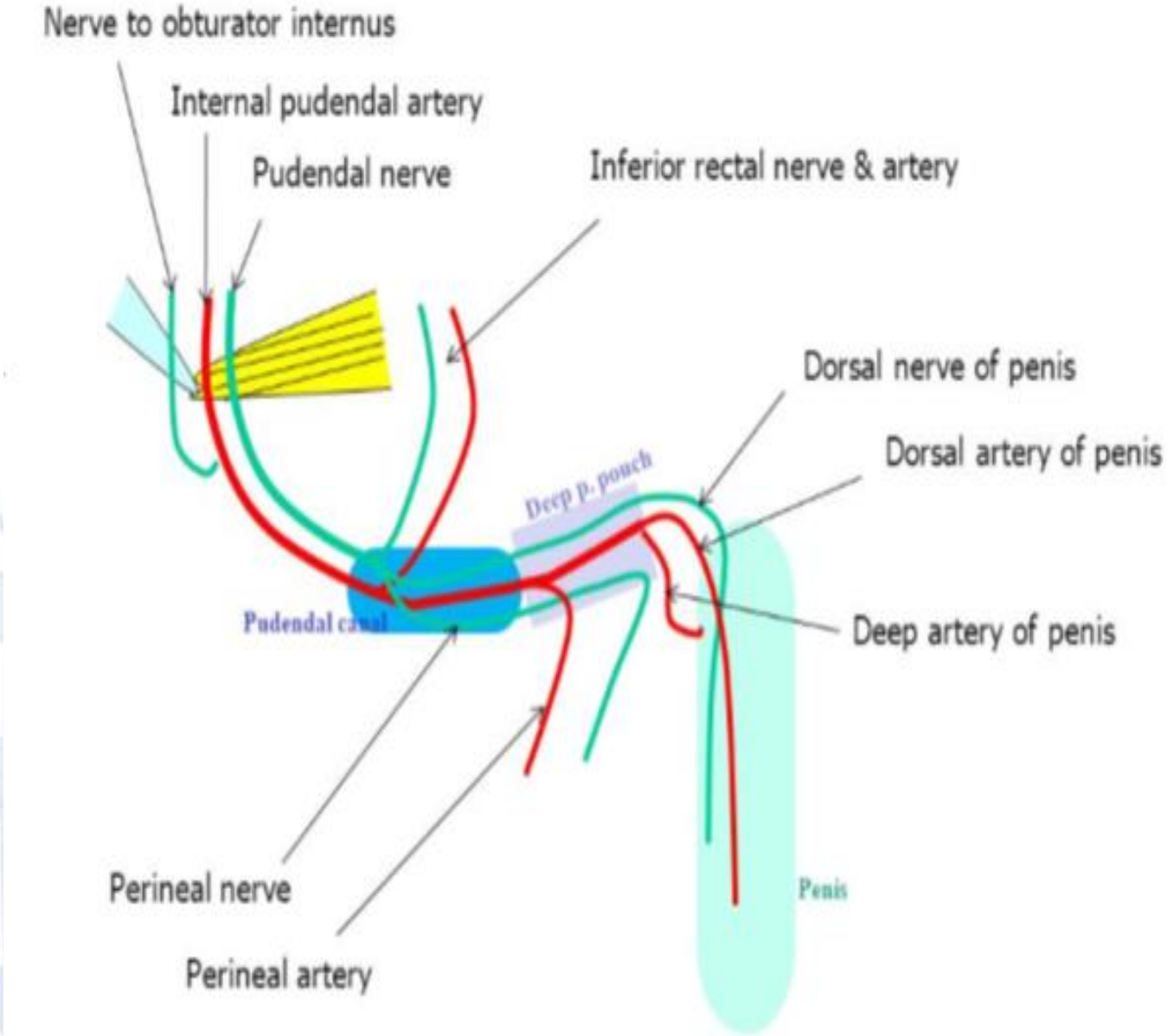
ANU MEDICAL SCHOOL PROGRAM

Pudendal nerve



ANU MEDICAL SCHOOL PROGRAM

Pudendal nerve



Pudendal nerve

Origin:

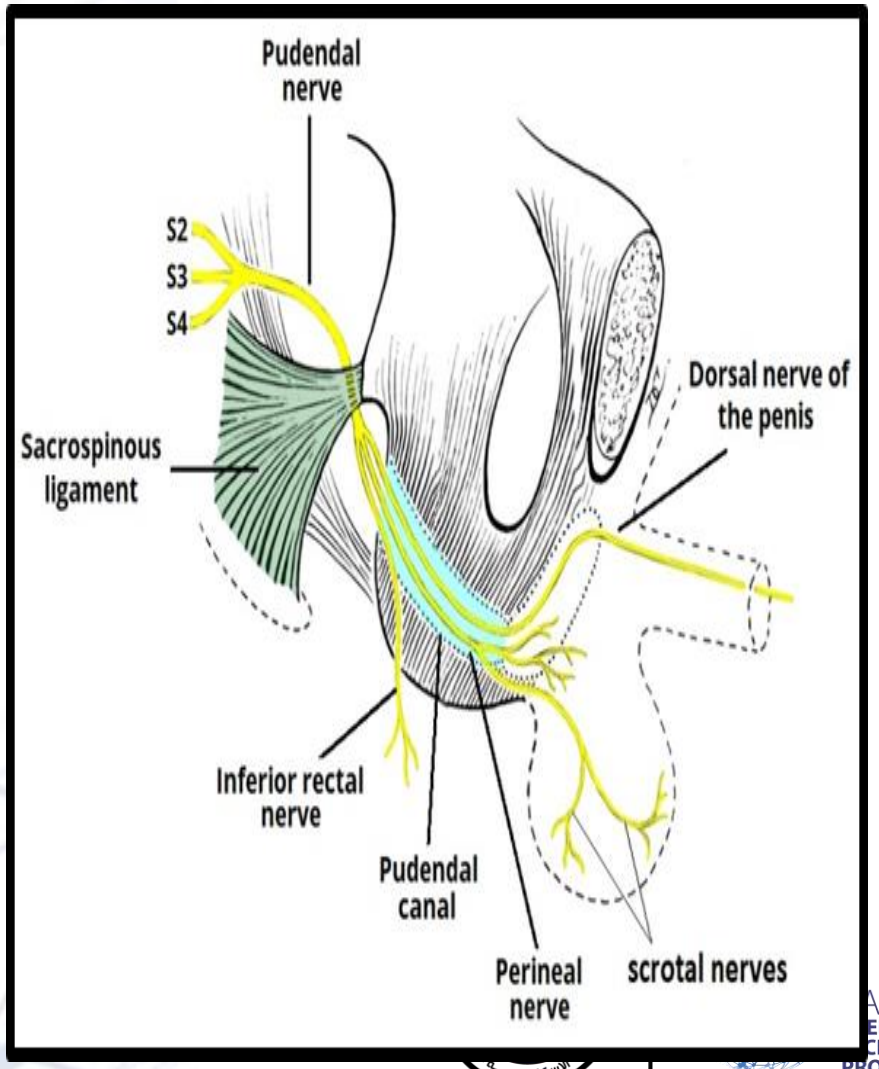
It is one of the two terminal branches of the sacral plexus.

Course:

- It leaves the pelvis through the greater sciatic foramen to the gluteal region then through the lesser sciatic foramen to the perineum.
- It passes through the pudendal canal.

Termination:

Perineal nerve and dorsal nerve of the penis or clitoris.



Pudendal nerve

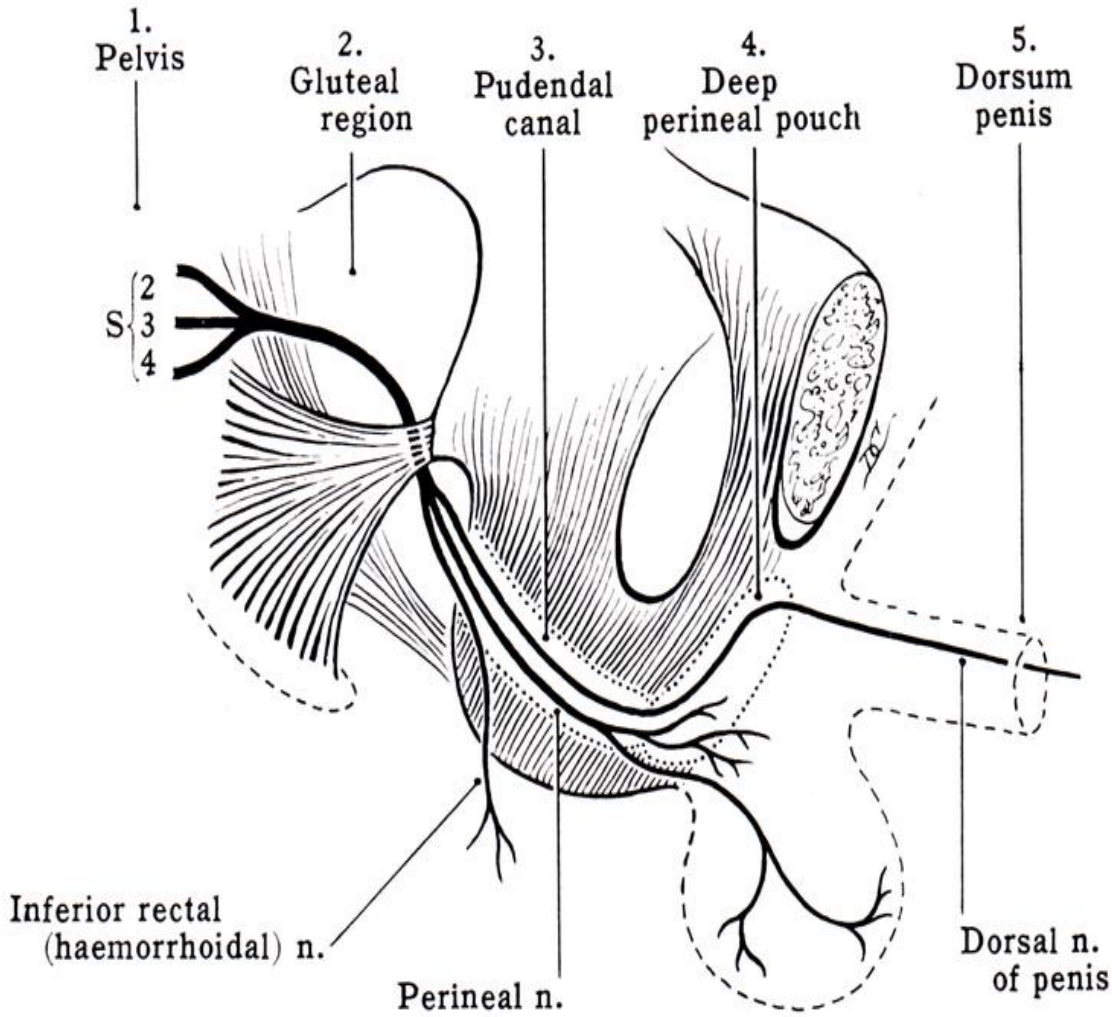
Branches :

1- Inferior rectal nerve that passes in the ischiorectal fossa to supply the external anal sphincter and levator ani muscle.

2- Perineal nerve: that gives :

a. muscular branches to the muscles of the perineum.

b. scrotal or labial nerves to the scrotum or labia majora.



ANU
EDICAL
CHOOL
OGRAM