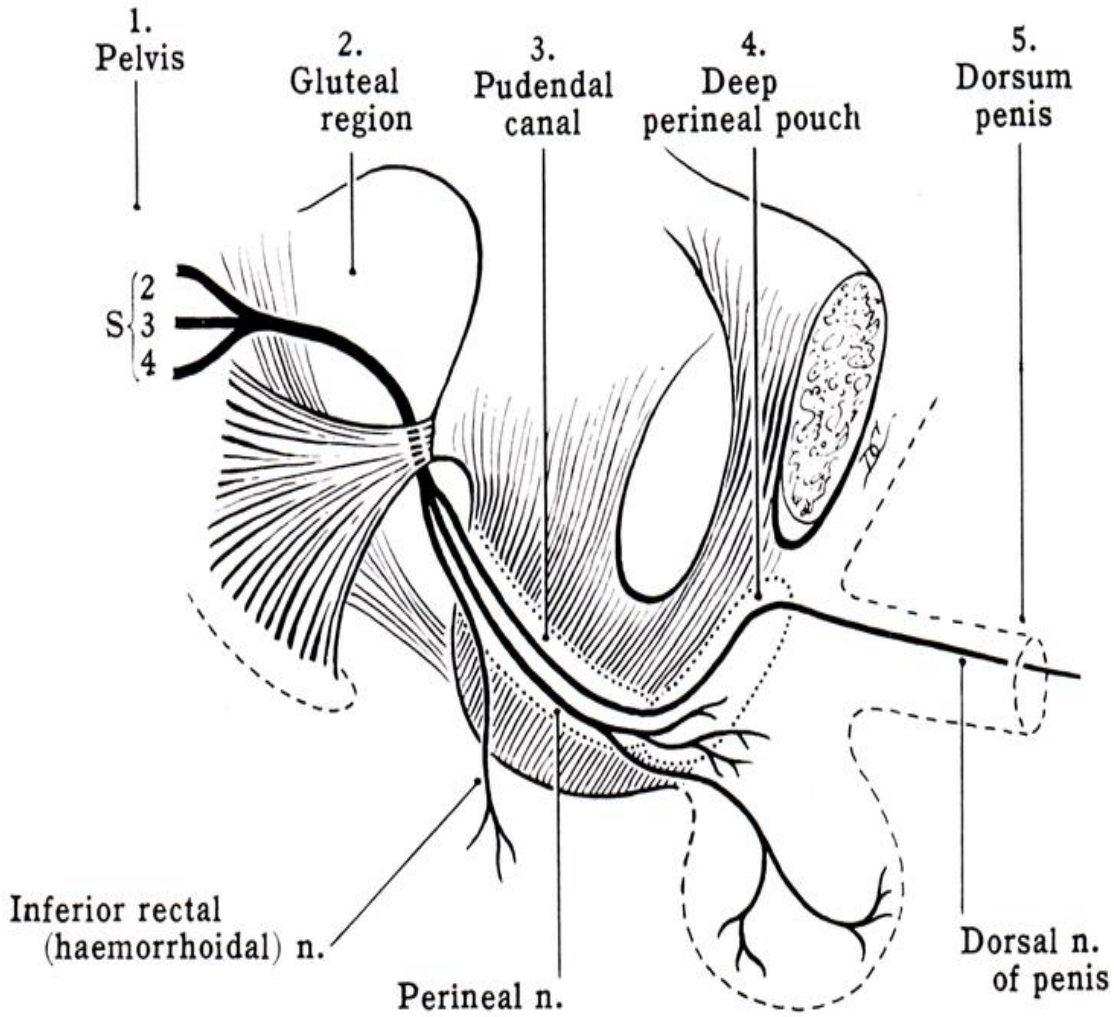
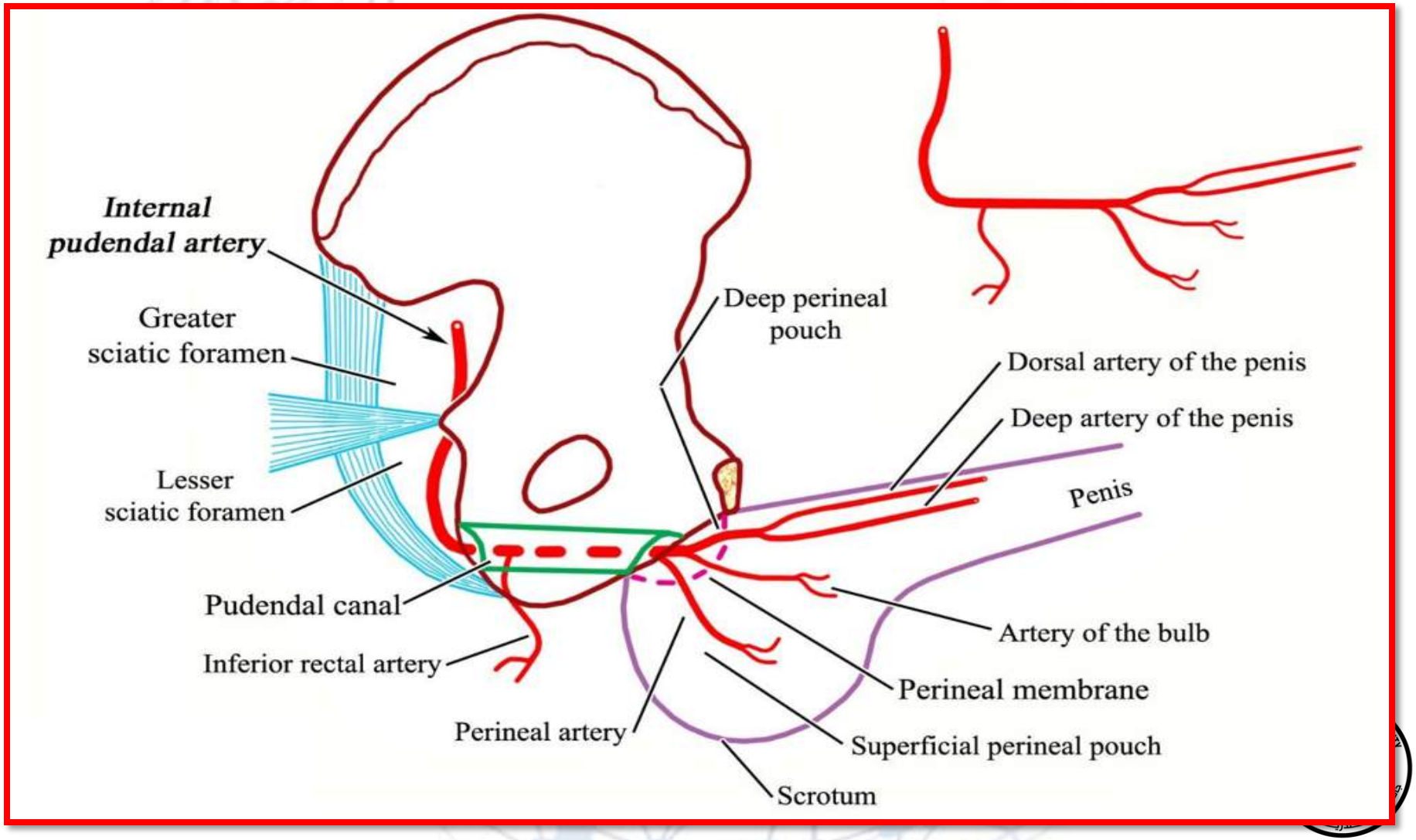
Pudendal nerve

Branches :

3- Dorsal nerve of penis or clitoris: that pierces the perineal membrane and supplies the dorsal aspect of the penis or clitoris.



Internal pudendal artery



ANU MEDICAL SCHOOL PROGRAM

Internal pudendal artery

Origin:

It is one of the two terminal branches of the anterior division of the internal iliac artery.

