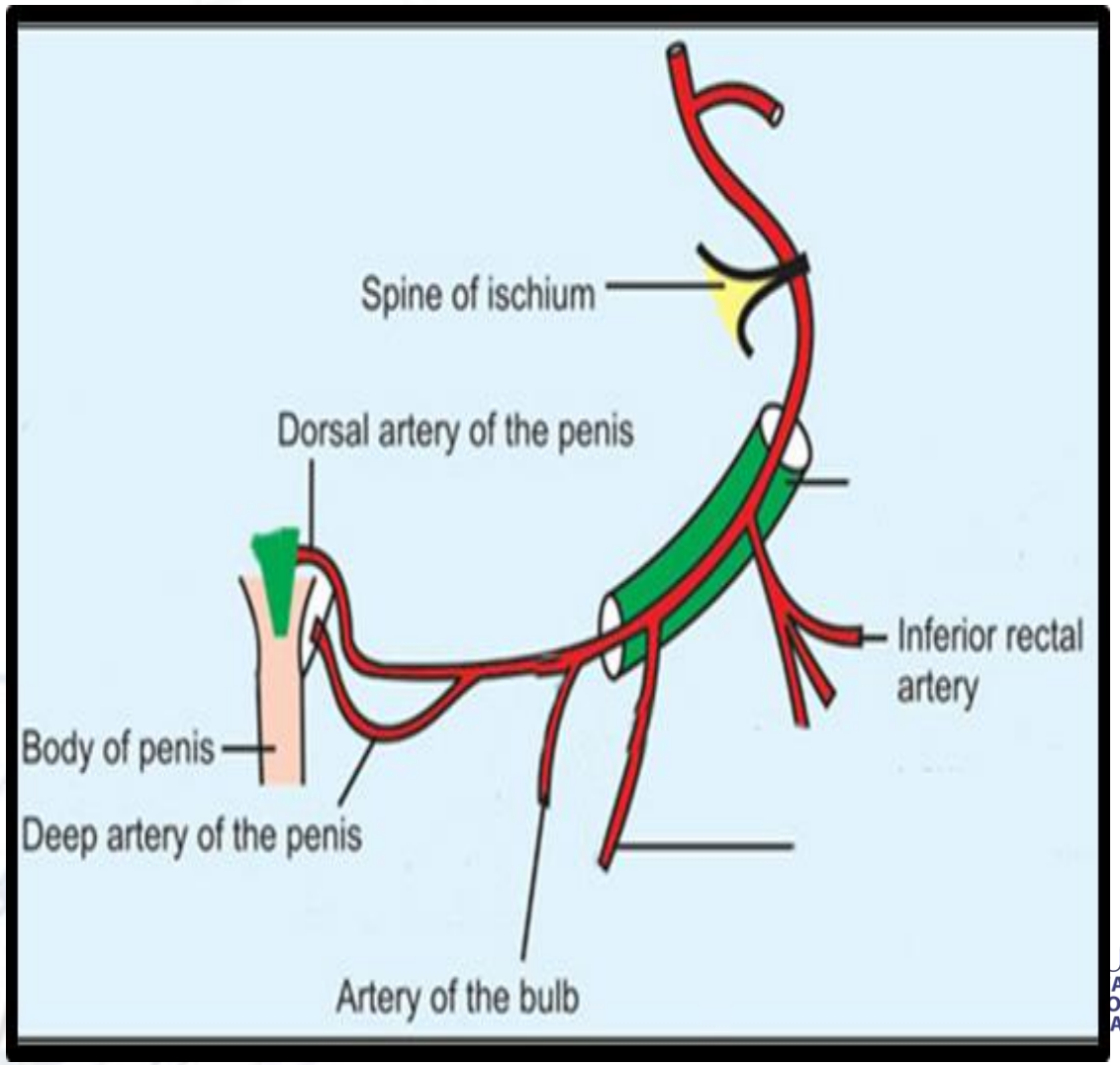
Internal pudendal artery

Course:

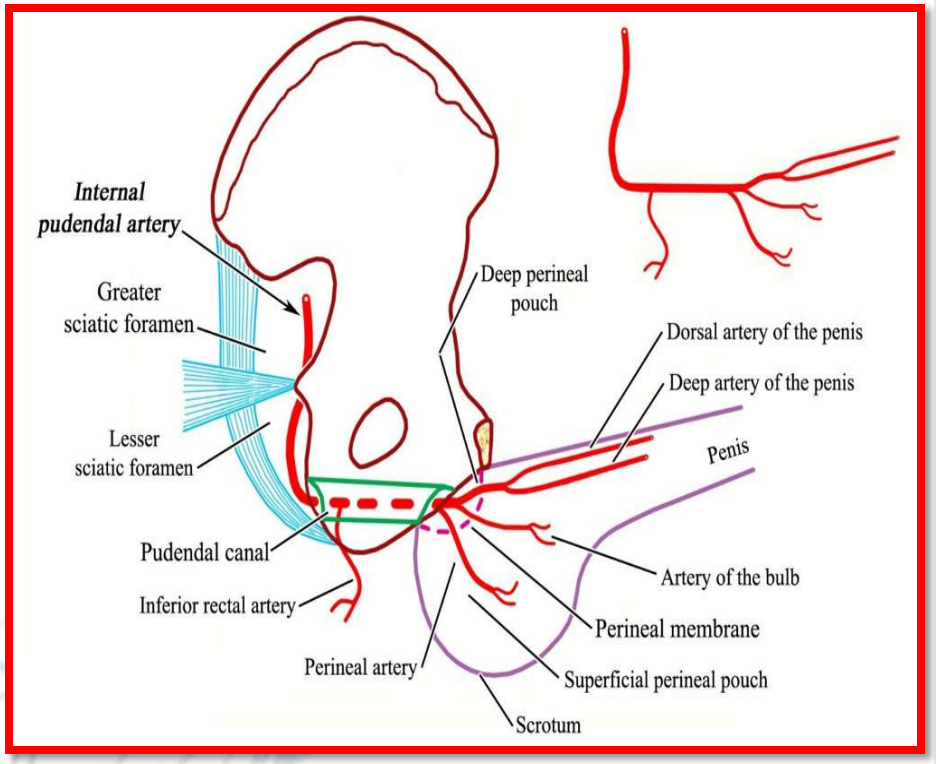
- It leaves the pelvis through the greater sciatic foramen to the gluteal region then through the lesser sciatic foramen to the perineum.

- It passes through the pudendal canal then through the deep perineal pouch and pierces the perineal membrane.



Branches

- Artery of the bulb
- Deep artery of the clitoris /penis
- Inferior rectal artery
- Branches
- Dorsal artery of clitoris / penis
- Perineal artery



ALEXANDRIA NATIONAL UNIVERSITY

ANU MEDICAL SCHOOL PROGRAM

Termination

By division into 2 terminal branches

- Deep artery of penis/clitoris
- Dorsal artery of penis/clitoris

