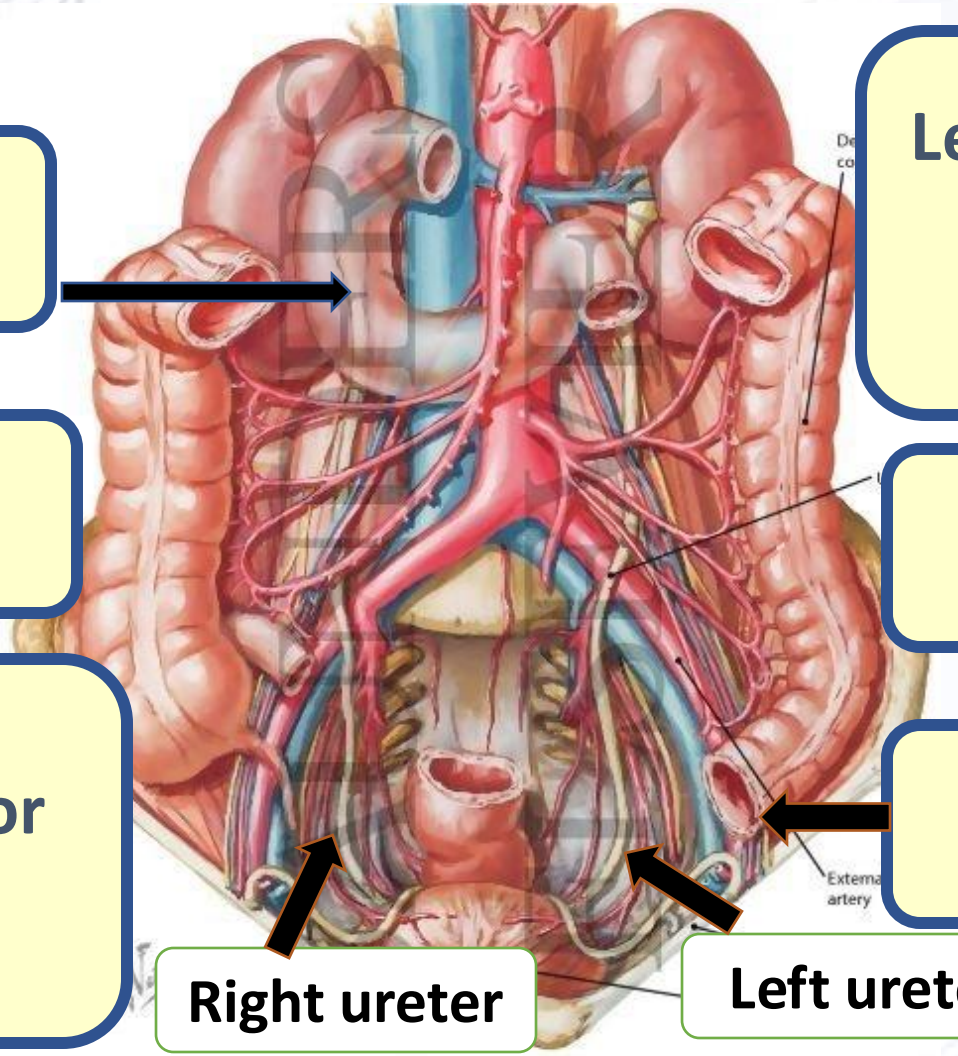
Anterior relation of the ureter

Duodenum

Small intestine

Right testicular or ovarian arteries.



Left testicular or ovarian arteries.

Small intestine

Sigmoid colon

Ureter

Relations of the ureters:

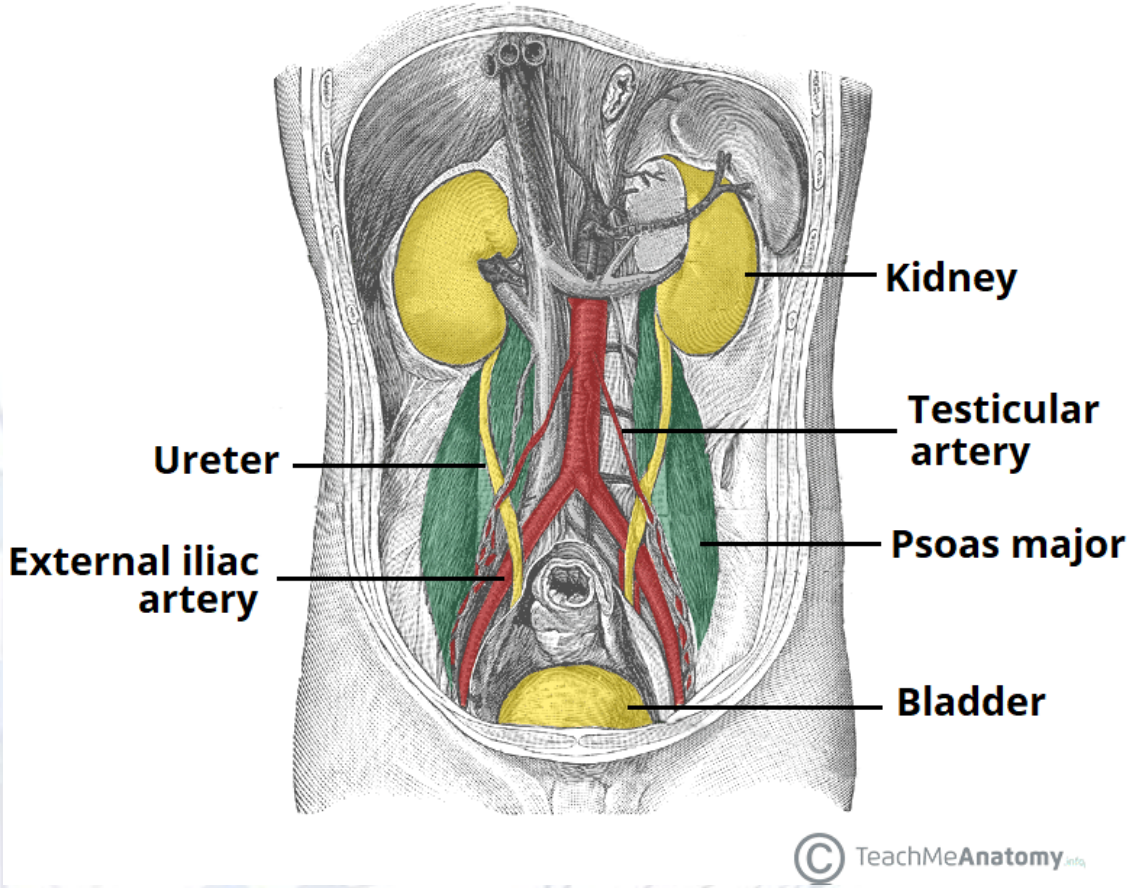
	Right	Left
Anterior	• Duodenum. • Small intestine. • Right testicular or ovarian arteries.	• Small intestine. • Sigmoid colon. • Left testicular or ovarian arteries.

ANU MEDICAL SCHOOL PROGRAM

Posterior relation of the ureter

Posterior relations:

- psoas major muscle
- Genitofemoral nerve

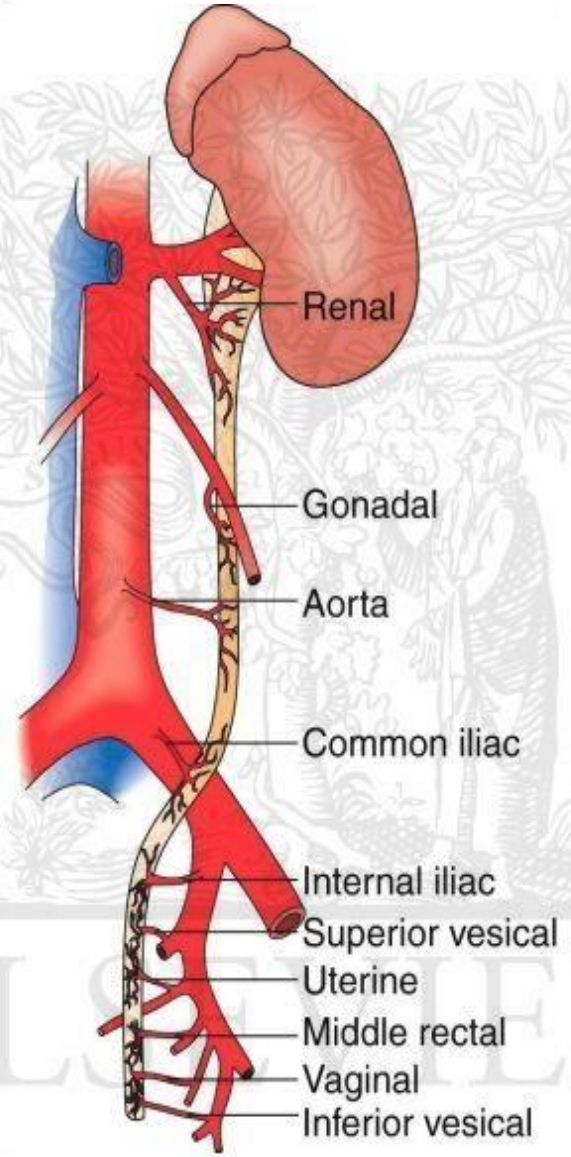


ALEXANDRIA NATIONAL UNIVERSITY
ANU MEDICAL SCHOOL PROGRAM

Ureter

Arterial supply:

Part	Arterial supply
Renal pelvis	Renal artery
Abdominal	Aorta, and testicular/ovarian arteries
Pelvic	Testicular/ovarian and internal iliac arteries
Intravesical	inferior vesical artery

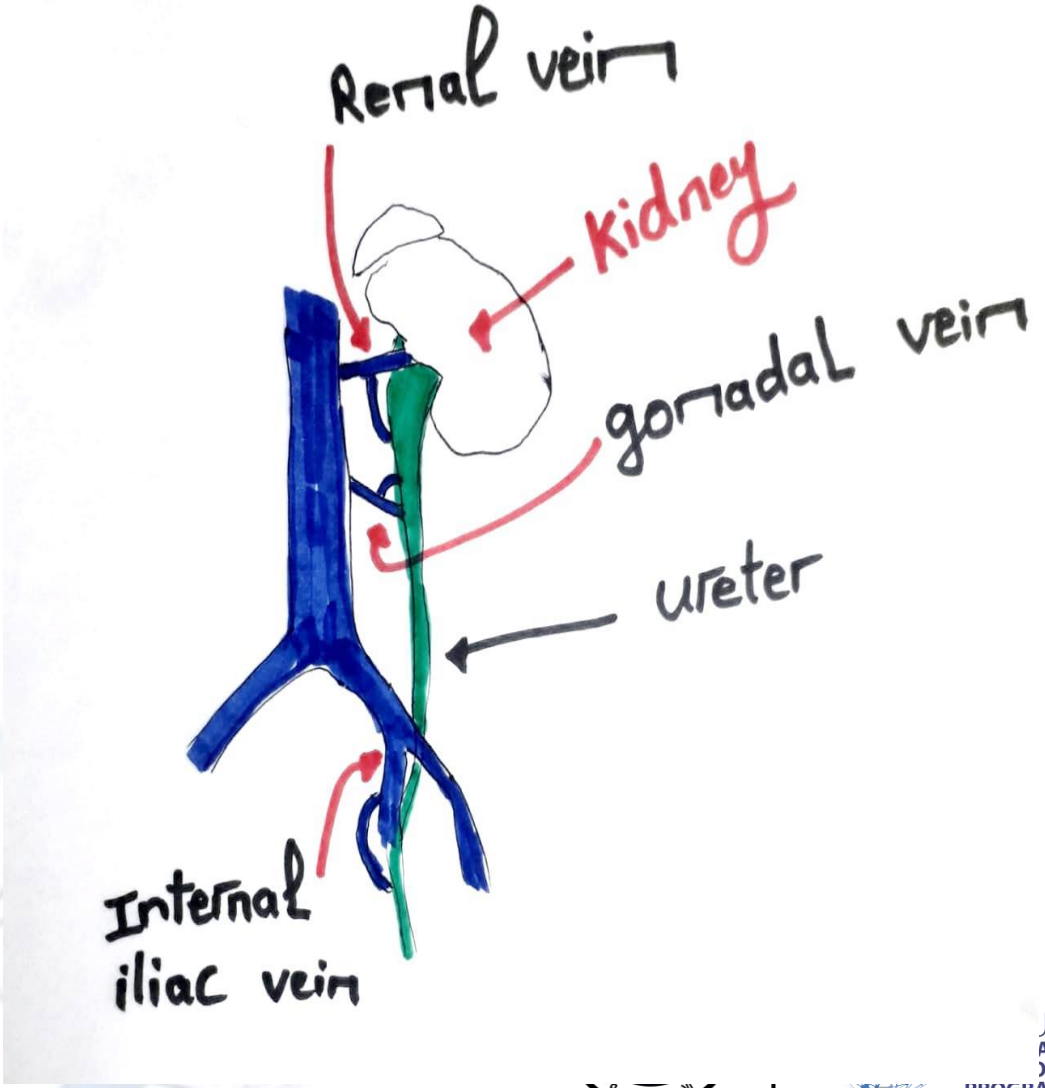


©ELSEVIER, INC. – ELSEVIERIMAGES.COM

Ureter

Venous drainage:

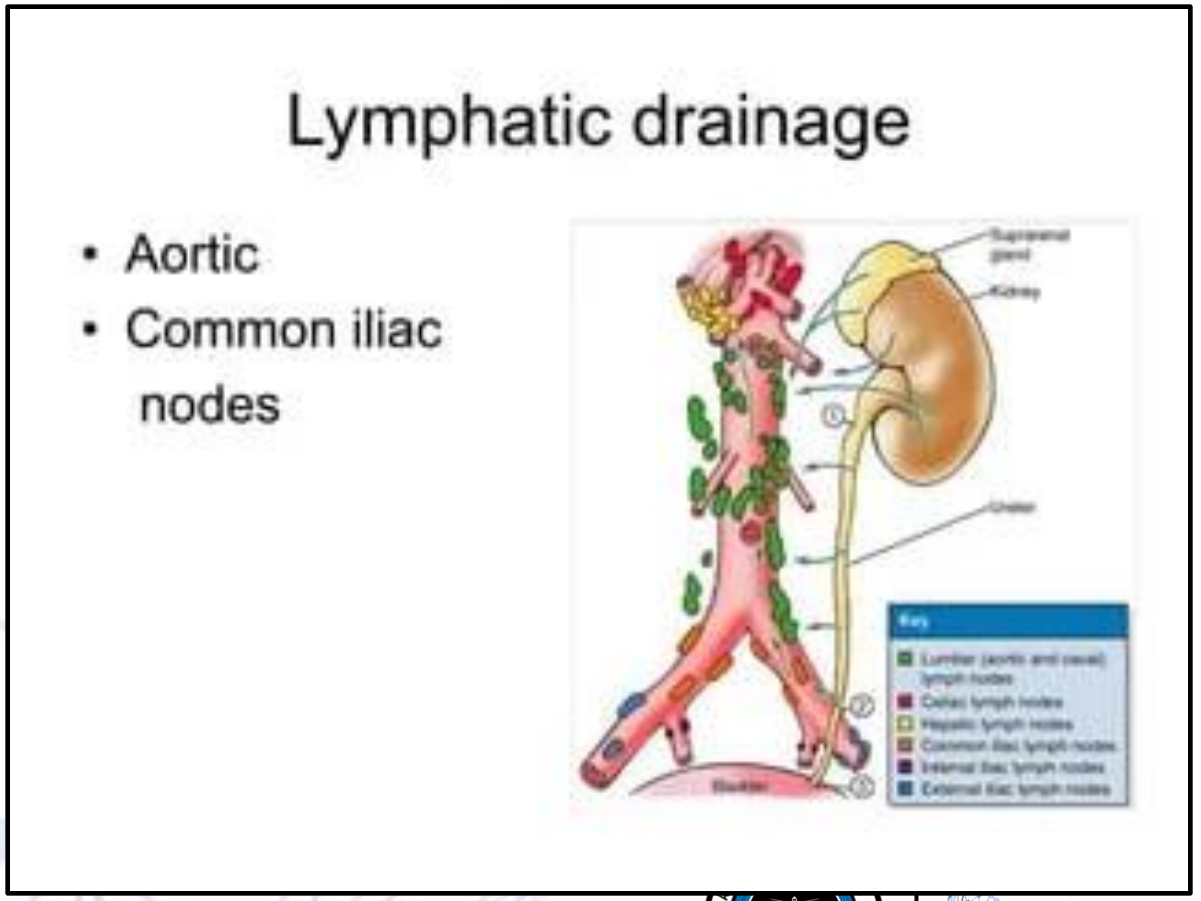
The ureters are drained by **veins corresponding to the arteries**



Ureter

Lymphatic drainage :

Internal and external iliac lymph nodes.



ANU MEDICAL SCHOOL PROGRAM