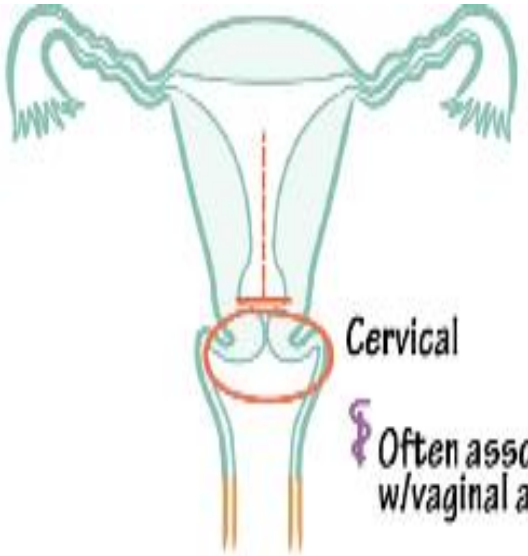
Congenital anomalies

5- Atresia of cervix



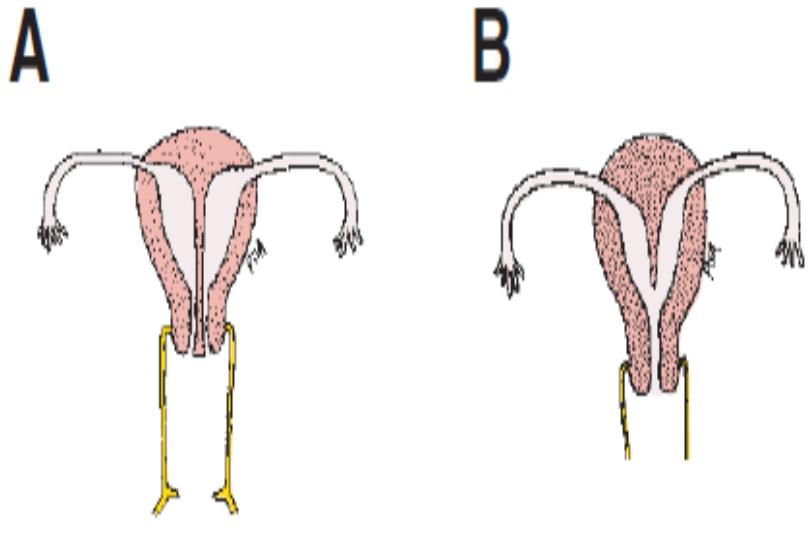
Atresia of cervix

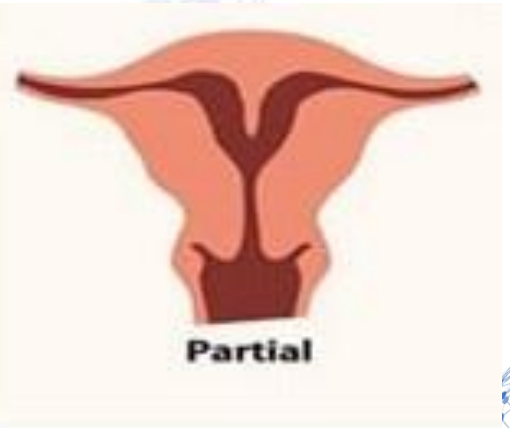


Congenital anomalies

6. Septate uterus : a septum in the upper part of the uterine cavity due to persistence of the wall between the two paramesonephric ducts.





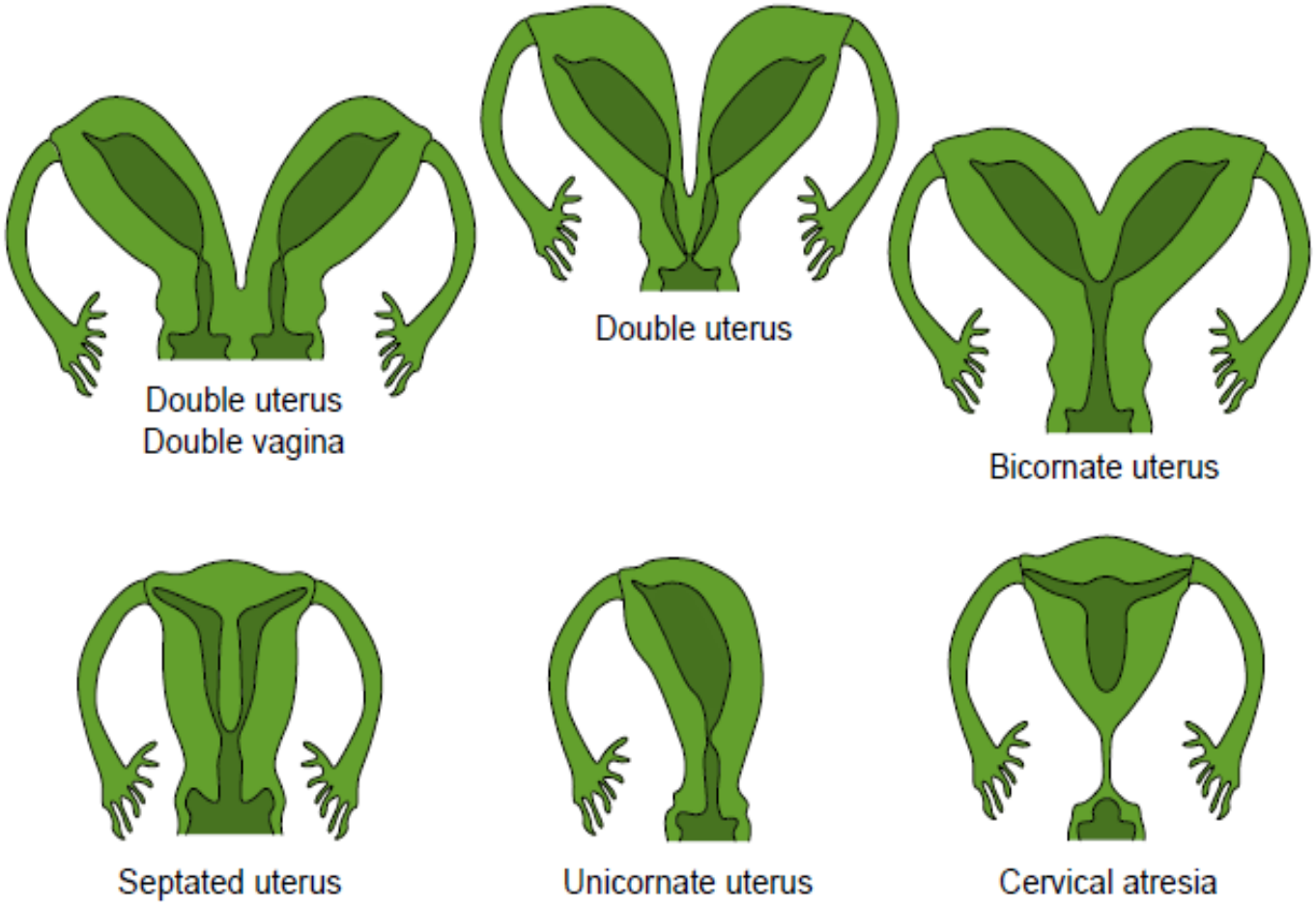


ANU MEDICAL SCHOOL PROGRAM

Congenital anomalies

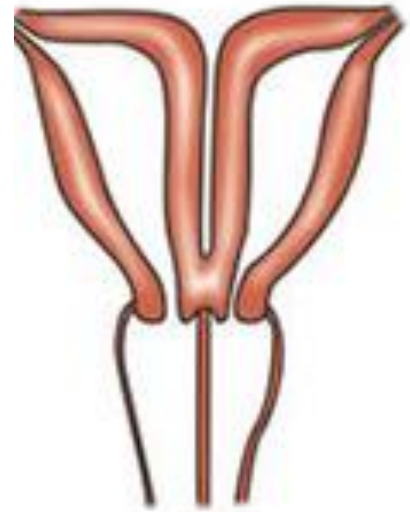
7. **Agenesis of the uterus :** due to absence of the paramesonephric ducts.

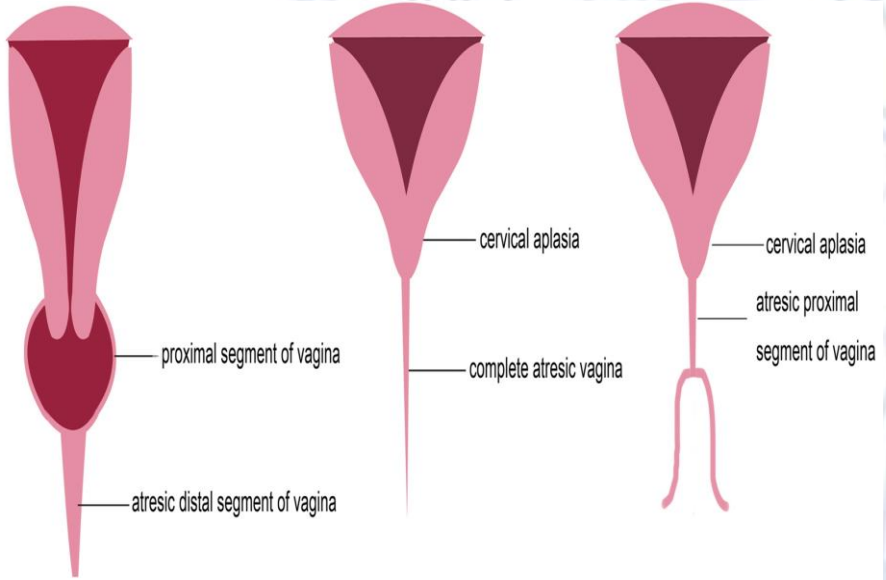
Congenital anomalies



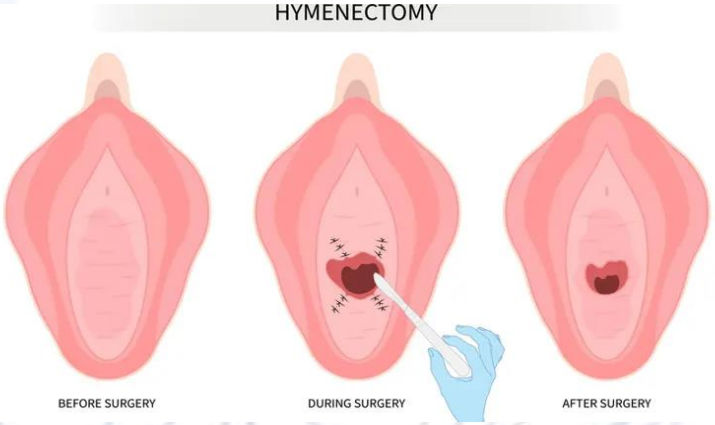
Congenital anomalies of the vagina:

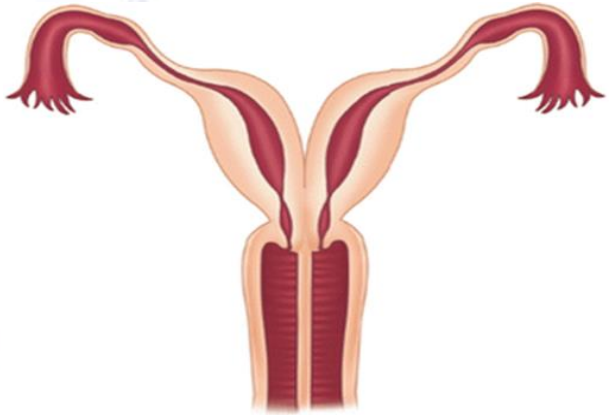
1. Atresia of the vagina due to failure of canalization of the vaginal plate.
2. Double vagina due to failure of fusion of the paramesonephric ducts.
3. Imperforate hymen due to failure of canalization of lower end of vaginal plate.





(A) Distal atresia of vagina (B) Complete atresia of vagina (C) Proximal segment atresia of vagina





ANU MEDICAL SCHOOL PROGRAM