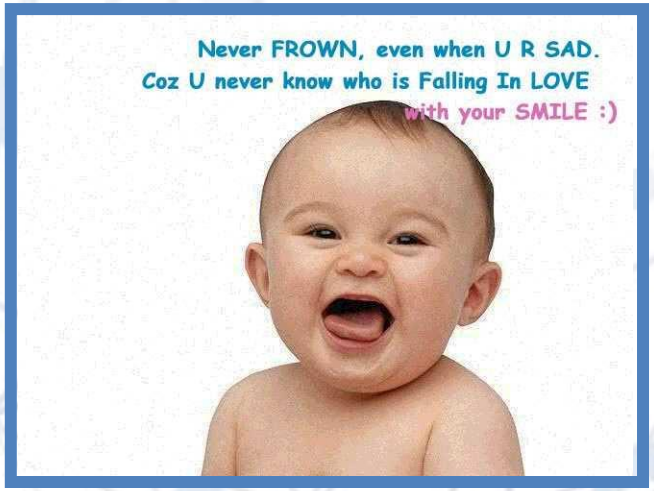
Test your self

Put true or false:

1. The caudal vertical part of paramesonephric duct forms the cervix of the uterus.
2. Upper 3/5 of the vagina is endodermal in origin.
3. In epispadias, the urethral opening lies on the dorsal surface of the penis.
4. The genital swellings in male will form phallus.

References

- Gray’s Anatomy
- Gray’s Anatomy for Students
- Snell’s Clinical Anatomy



ALEXANDRIA NATIONAL UNIVERSITY
ANU MEDICAL SCHOOL PROGRAM



ANU
MEDICAL
SCHOOL
PROGRAM