Test your self

- True or false :

1. Lesser pelvis lies above the pelvic inlet. **F**

2- Rectovesical pouch is a peritoneal pouch in females. **F**

3- 4th and 5th pairs of sacral nerves exit the sacral hiatus. **F**

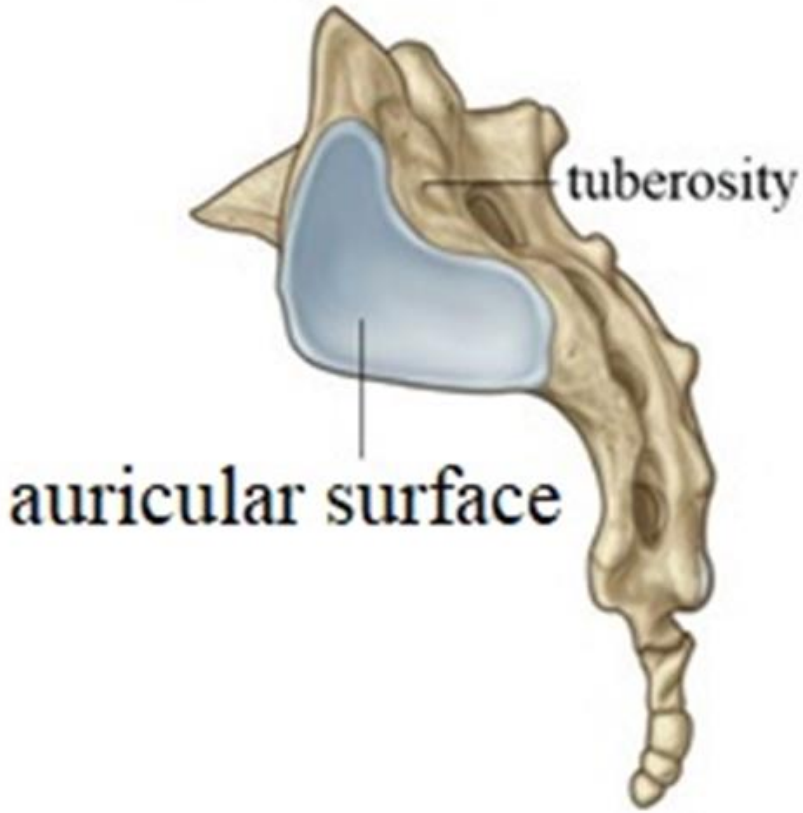
4- Symphysis pubis is a secondary cartilaginous joint. **T**

Test your self

- What is the type of anterior part of the sacroiliac joint?

A. Synovial pivot.
B. Secondary cartilaginous.
C. Synovial plane.
D. Fibrous (syndysmosis).

Synovial plane



THANK YOU

ANU MEDICAL SCHOOL PROGRAM