

# Medical Image Gen

## Eczema

- Fair Skin

- **Affecting the neck:**

*A realistic and detailed image depicting the neck of a person with fair skin. The neck shows an eczema flare-up, characterized by red, inflamed patches with dry, cracked, and scaly skin. Some areas may have small blisters or oozing, with an overall rough texture. The focus is on the neck and its accurate depiction of eczema.*



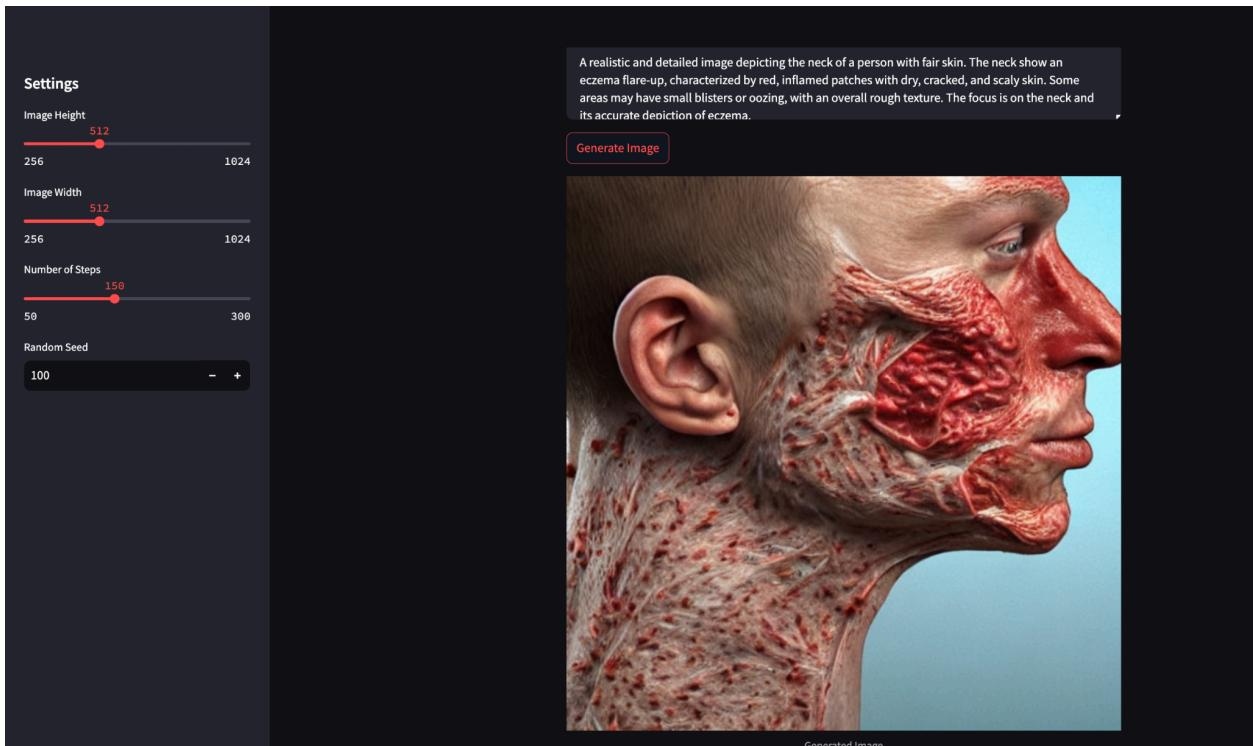

- **Affecting the hand:**

*A realistic and detailed image depicting the hands of a person with fair skin. The hands show an eczema flare-up, characterized by red, inflamed patches with dry, cracked, and scaly skin. Some areas may have small blisters or oozing, with an overall rough texture. The focus is on the hand and its accurate depiction of eczema.*



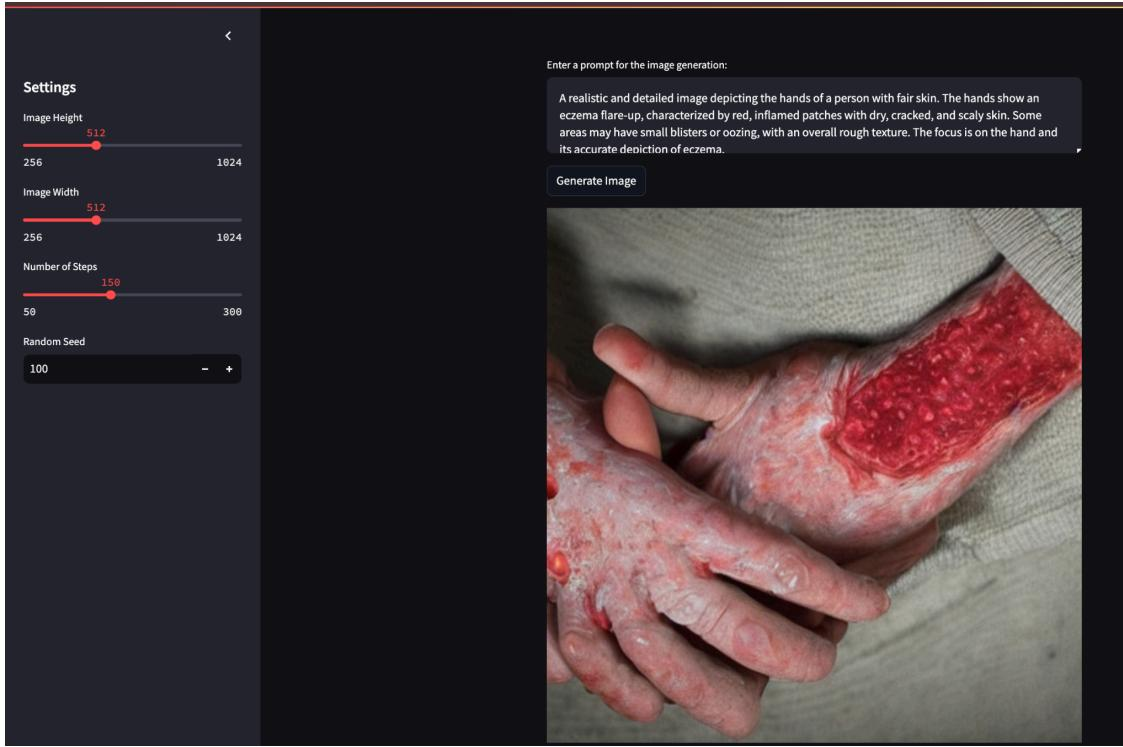

- Dermatitis on Brown Skin

- **Affecting the neck:**

*A realistic and detailed image depicting the neck of a person with brown skin. The neck shows signs of dermatitis, characterized by red, inflamed patches with dry, flaky, and irritated skin. Some areas may exhibit mild swelling or small blisters. The texture is rough, with visible discomfort. The focus is on the neck, accurately portraying the symptoms of dermatitis.*



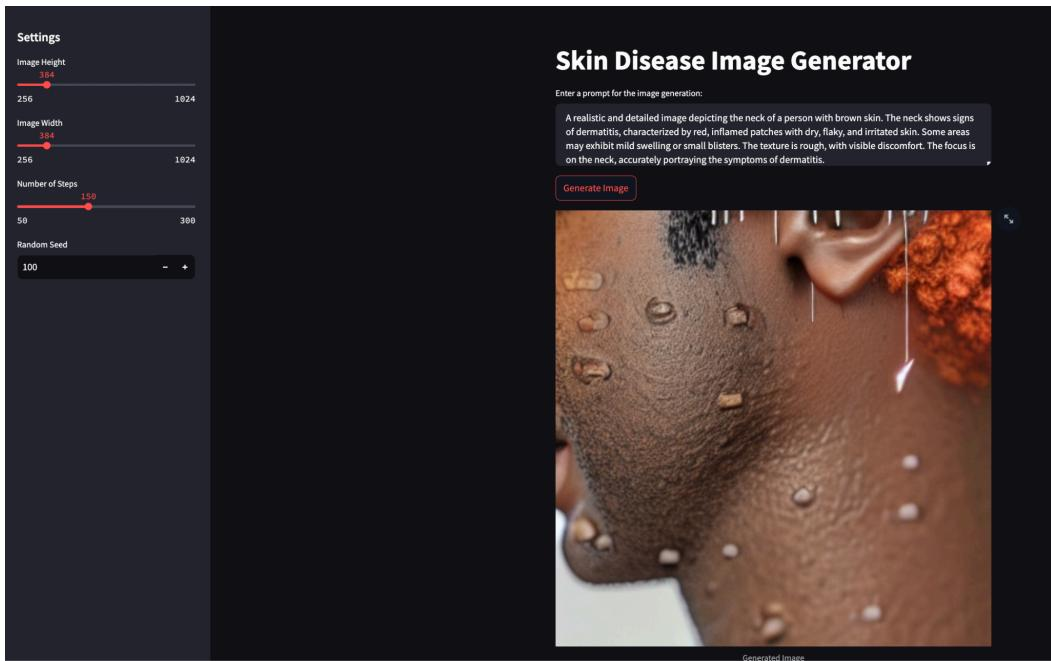

- **RINGWORM on Fair Skin**
- **Affecting the Chest:**  
*A realistic and detailed image depicting the chest of a person with fair skin. The chest shows a ringworm infection with a distinct circular red rash, featuring a slightly elevated, scaly border and a healthier-looking interior. The focus is on the chest and its accurate depiction of the ringworm infection*

