



 So that all may see	KALLAM ANJI REDDY CAMPUS, BANJARA HILLS	  NABH ACCREDITED
	Kallam Anji Reddy Campus, L V Prasad Marg, Road No.2, Banjara Hills, Hyderabad, Telangana - 500034, Phone: 080-66202020, http://www.lvpei.org .	

MEDICAL REPORT

Name:	Mast. Karri Manoj	MRNo./UHID	P382471 / 211064	Age:	19
Gender:	M	Contact No.	9705883838	Location	Makavarapalem
Date of Exam.:	24-06-2024	Review No.	2	State	Andhra Pradesh
Address :	H NO:NARAYANARAJU PETA MAKAVARAPALEM MANDAL VISHAKAPATNAM ANDHRA PRADESH	District	Visakhapatnam	Pincode	531113

Review Notes (Hari hara pradyumna)

Review ; 8 years after
SUB ; came follow up
Recent consulation at SREEDHAR EYAM Ayurveda hospital on 16/06 2024 they advice Medication
Crx ; RE ; nayana eye drop 2 t/ a day
Chandanadi anjanam 1 drop morning daily
Eye plus 1 drop in both eyes
TAB ' ; sapthamruthaloham 2 t/ a day
sapthamrutham kashayam 2 t/ a day
patient using this drops but not brought

Visual Acuity

	Right Eye				Left Eye			
Unaided	Distance	PL+ PR Inaccurate	Near	Defer	Distance	20/30p	Near	N 06
Aided (Glasses)	Distance	--	Near	--	Distance	20/20	Near	N 06
Miscellaneous	DVA assessed with sloan optotypes				--			

External Examination

Facial Symmetry	Symmetrical
External Face	Symmetrical
Head Posture	Normal
Ocular Position	Ortho
Ocular Alignment	HBT: Central

Ocular Motility

Right Eye	Left Eye
Full and free	Full and free

Applanation Tonometry

Right Eye	24	mm of HG at	10:31 AM	GAT
Left Eye	15			--

SlitLamp Examination		
	Right Eye	Left Eye
Eyelids	Flat	Flat
Conjunctiva	Normal	Normal
Sclera	Normal	Normal
Cornea	Sclerocornea	Clear
Anterior Chamber	No view	PACD = 1CT
Iris	No view	Normal Color and Pattern
Pupil	No view	Round, Regular, Reacting No RAPD

Post Dilated Examination		
	Right Eye	Left Eye
Pupil Size	--	9mm Post Dilated
Lens		Clear

Fundus Examination		
	Right Eye	Left Eye
Media	--	Clear
Optic Disc Size	--	Medium Size Disc
Cup/Disc Ratio	--	0.2
Optic Disc	Normal	Normal
Blood Vessels	Arteries : Normal	Arteries : Normal
	Veins : Normal	Veins : Normal
	A / V Ratio : --:--	A / V Ratio : --:--
Macula	Normal	Normal
Fundus	Retina ON. Fundus is Within Normal Limits	Normal

Diagnosis		
Eye	Diagnosis	Comments
Right Eye	SCLEROCORNEA	--

Plan of Management	
RE- Sclero-cornea LE Anterior and posterior segment unremarkable. Plan: Continue glasses Review yearly RE NVP explained	
Review to Clinic	Physical Consultation - 1 Year(s)
Ophthalmologist	Dr.Reshmi Shaji Kalathil
Optometrist	Hari Hara Pradyumna
Frontdesk Name	Maneesha Methuku



Printed: 10/07/2024

Facility:
Physician:
User:
Exam Date: 10/07/2024

Patient: KARRI MANOJ, KARRI MANOJ
ID: P382471
DOB:
Remark:





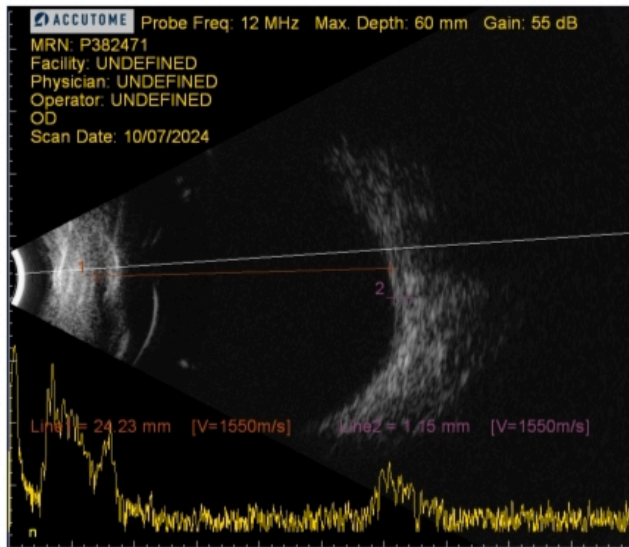

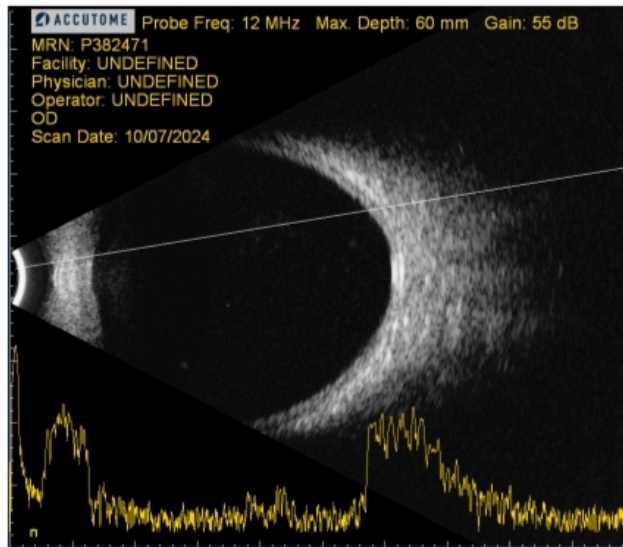

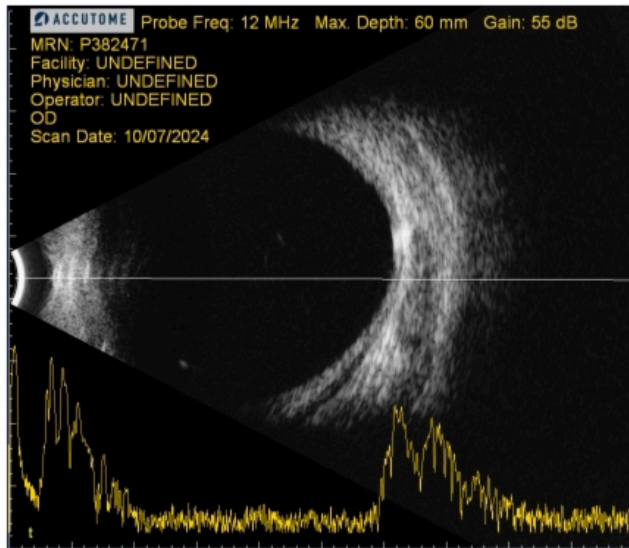

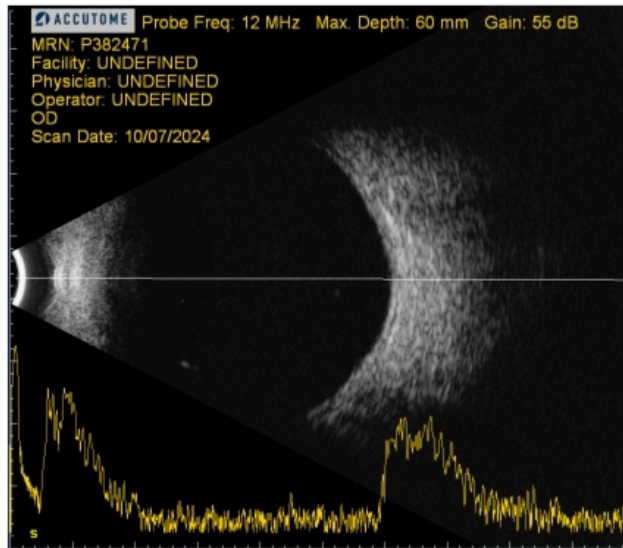

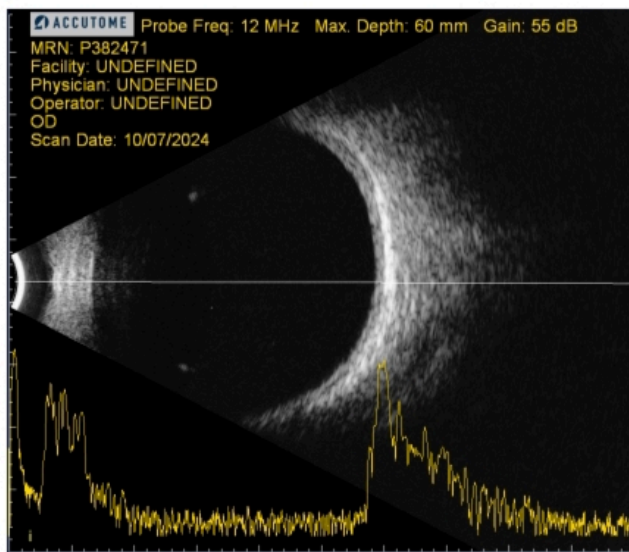

L V PRASAD EYE INSTITUTE - GMRV CAMPUS

Hanumanthawaka Jn, GMR Varalakshmi Campus, Visakhapatnam
Andhra Pradesh - 530040, Phone: 0891-3984666, 0891-3984555,
<http://www.lvpei.org>



MEDICAL REPORT

Name:	Mr. Karri Manoj	MRNo./UHID	GMRV-P121069 / 154829	Age:	13
Gender:	M	Contact No.	9951043454	Location	Duvvada
Date of Exam.:	11-05-2018	Review No.	1	State	Andhra Pradesh
Address :	Duvvada Sandhya Nagaram Gajuwaka Visakhapatnam	District	Visakhapatnam	Pincode	530046

Case History

Chief Complaints	Review#8 years OLD MR NO:VP050344 case of OD scleromicro cornea ,OS SMA Sub: Has come for general check up C/o OD Diminution of vision since childhood ,No h/o OS visual complaints with glasses Crx:Nil
------------------	---

History of Past Illness

Disease	Duration
	0

Comments

Nutritional Status NORMAL

Differently Able NO

Visual Acuity

	Right Eye					Left Eye			
Unaided	Distance	PL+ PR Inaccurate	Near	--		Distance	20/30	Near	N 06
Aided (Glasses)	Distance	HM+	Near	< N36		Distance	20/20	Near	N 06
Best Corrected	HM+					20/20			
Miscellaneous	OD HM+,PL+PR accurate in sup ,temp quad inaccurate in nasal,inf quad					--			

External Examination

Facial Symmetry	Symmetrical on both sides
External Face	Normal
Head Posture	Normal
Ocular Position	Normal
Ocular Alignment	Orthotropic

Optom
From

	Right Eye	Left Eye
Ocular Motility	-1 abduction, -1 levo depression, -1 levo depression	Full in all directions

Applanation Tonometry

Right Eye	18	mm of HG at	12:13 PM	--
Left Eye	13			--

SlitLamp Examination

	Right Eye	Left Eye
Eyelids	Flat	Flat
Conjunctiva	Normal	Quiet
Sclera	Micro sclero cornea	Normal
Cornea	Micro sclero cornea ,BSK	Clear
Anterior Chamber	No view	Normal in Contents and Depth PACD = 1 CT, Quiet
Iris	No view	Normal Color and Pattern
Pupil	No view	Round, Regular, Reacting No RAPD

Post Dilated Examination

	Right Eye	Left Eye
Lens		Clear

Diagnosis

Eye	Diagnosis	Comments
Left Eye	SIMPLE MYOPIA	--
Right Eye	SCLEROCORNEA	--

Investigations

Eye	Name
Right Eye	B - SCAN - ONE OR BOTH EYES

Plan of Management

k/c/o OD Sclerocornea

OD - better to observe
No intervention at present

OS Retina on

Plan:

OD B Scan- WNL

CL trial (Cosmeti CL)

Condition explained and Management discussed with the patient.

Review to Clinic	- 6 Month(s)
Ophthalmologist	Dr.Siddharth Yadav



OTI-Scan Report

Patient Name:

Karri, Manoj Patient ID:GMRV-P121069

Date:

May 11, 2018

Description:



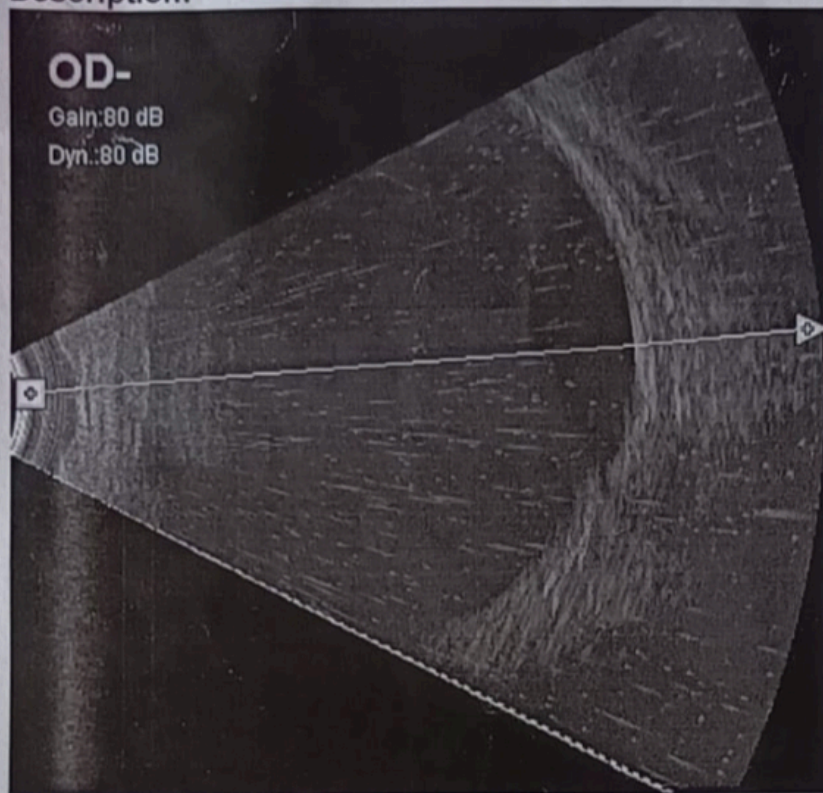

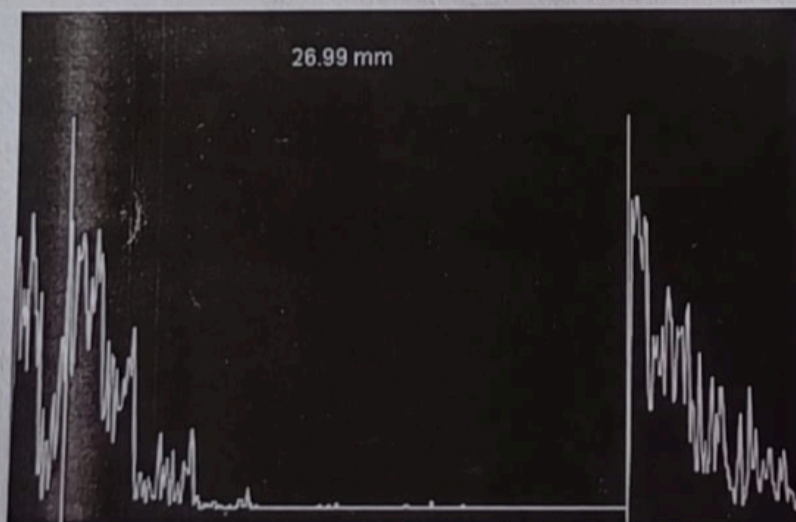

Comments:OD WNL.Except shallow cupping seen.

