



Tract: Association_CingulumL_SuperiorLongitudinalFasciculus1

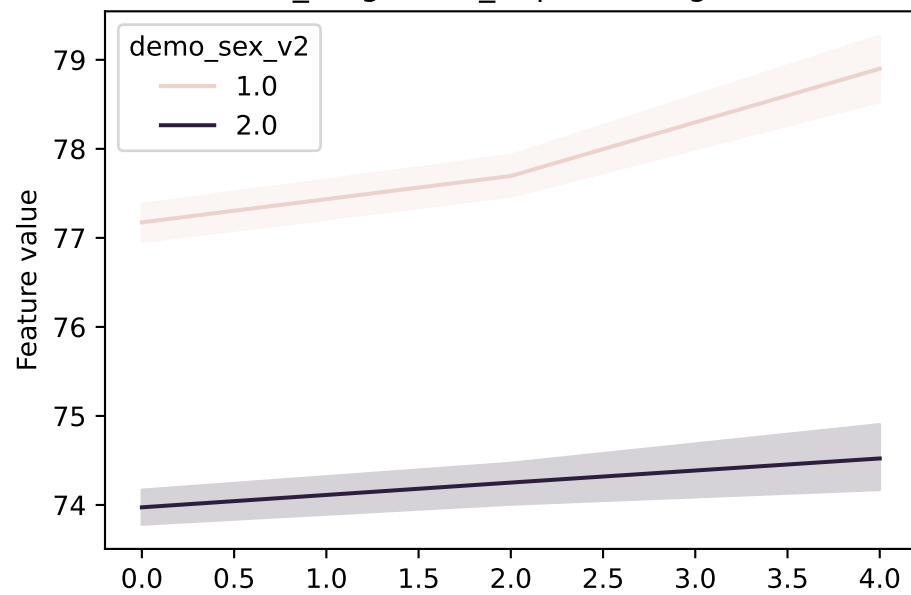

Tract: Association_CingulumL_ParahippocampalParietal

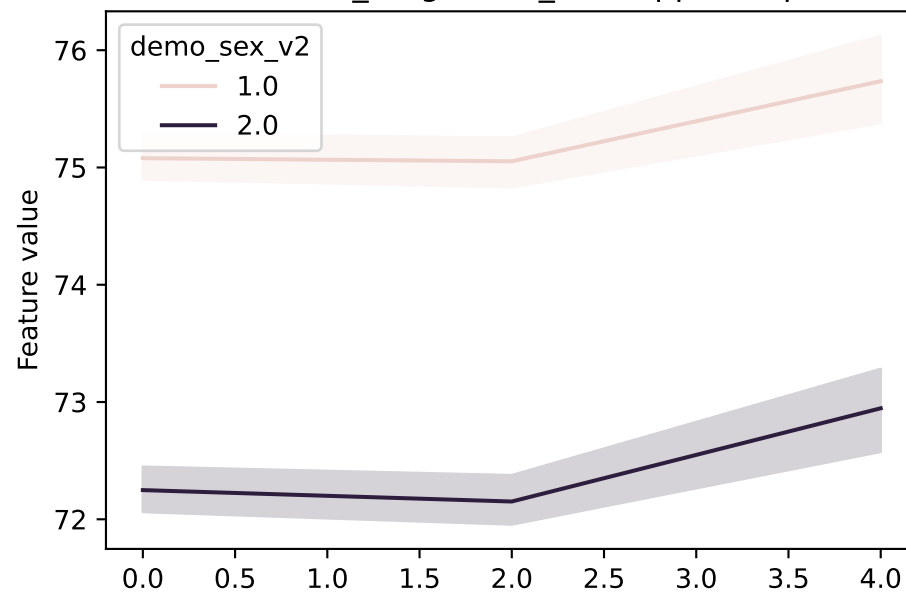

Tract: Association_CingulumL_Parahippocampal

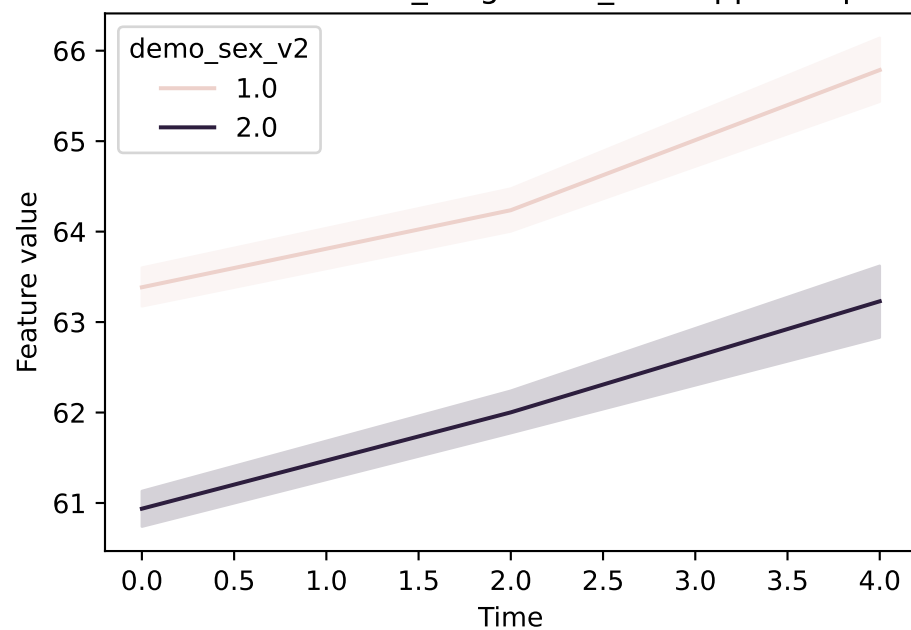

Tract: Association_CingulumL_Parolfactory

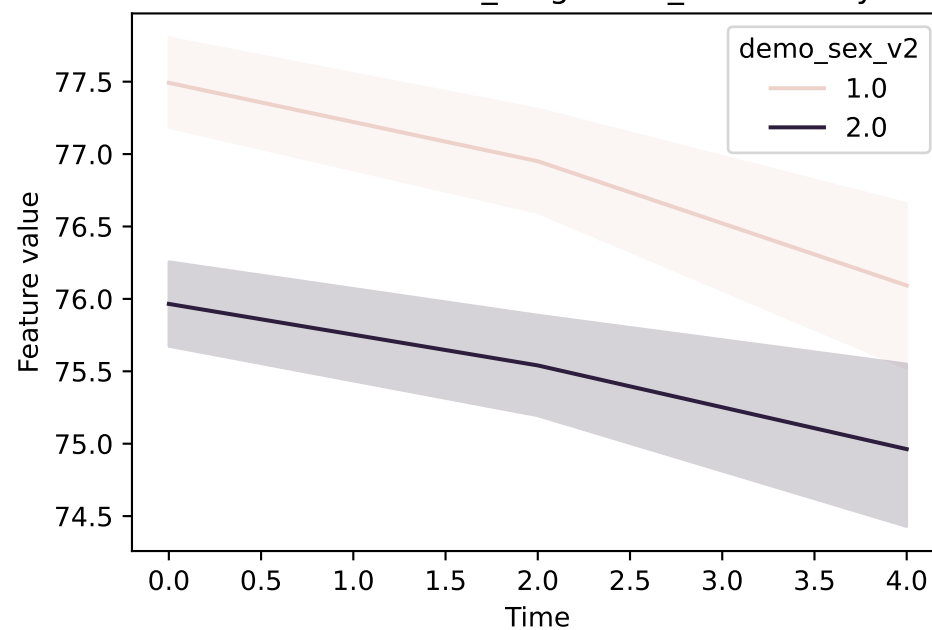

Tract: Association_CingulumR_FrontalParahippocampal

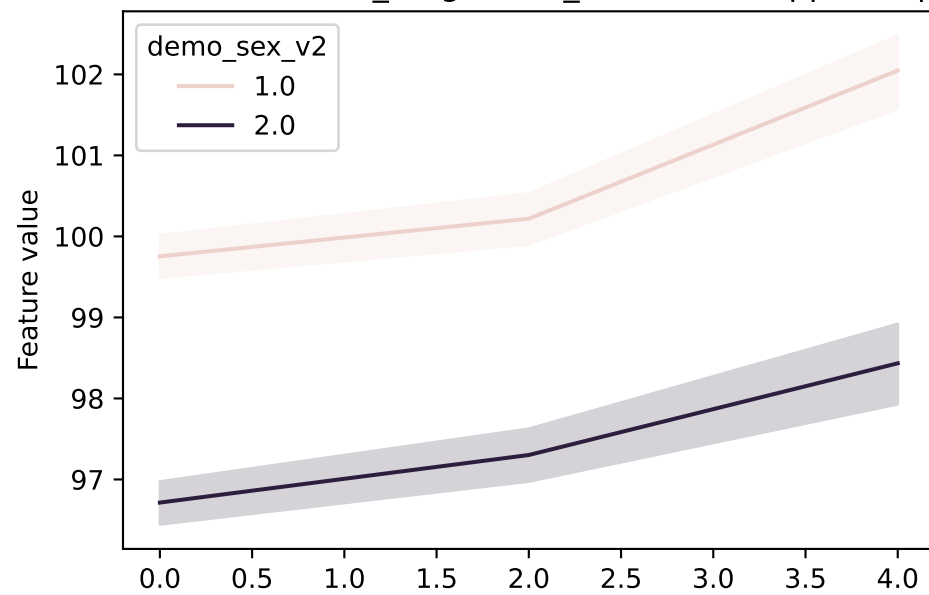

Tract: Association_CingulumR_FrontalParietal

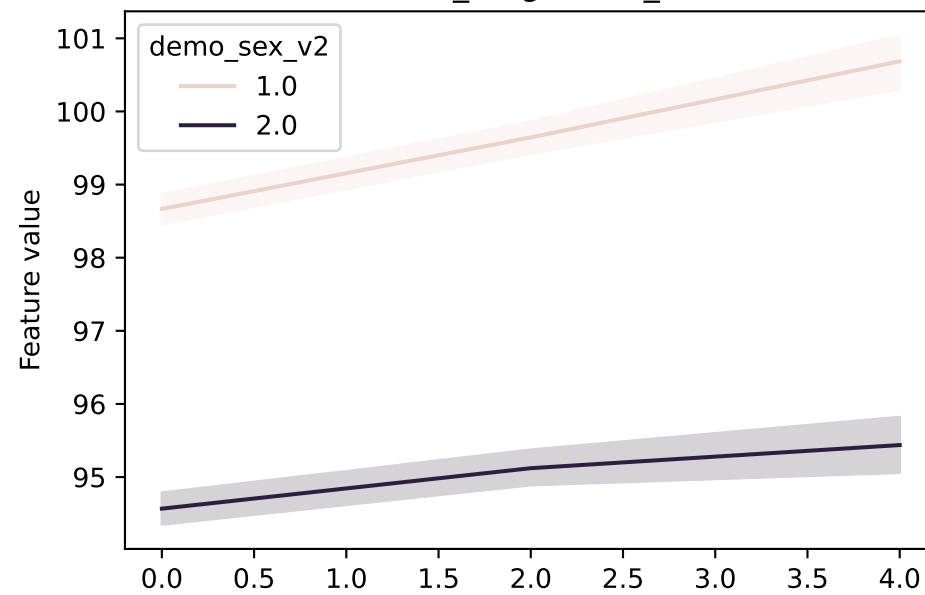

Tract: Association_CingulumR_SuperiorLongitudinalFasciculus1

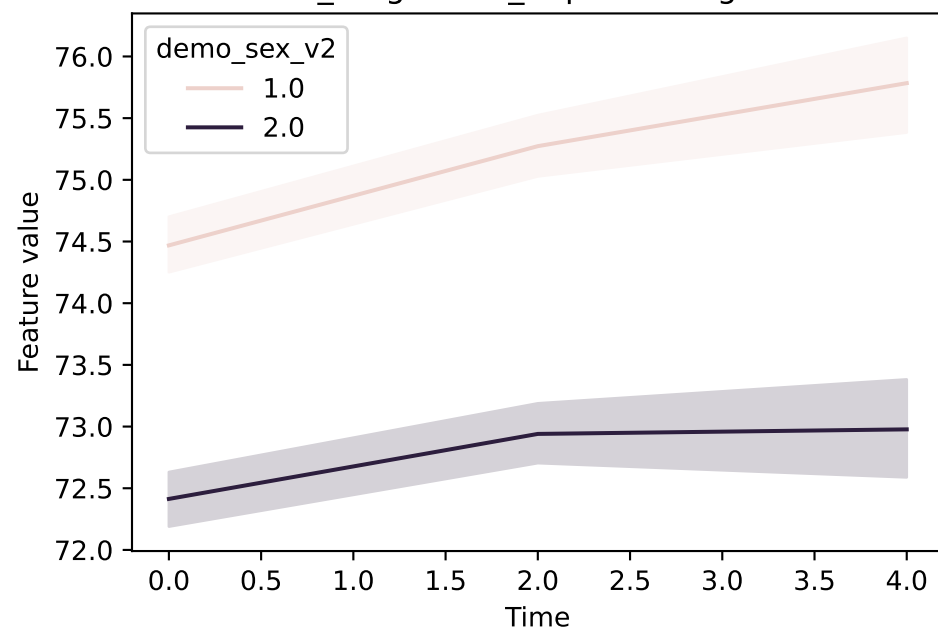

Tract: Association_CingulumR_ParahippocampalParietal

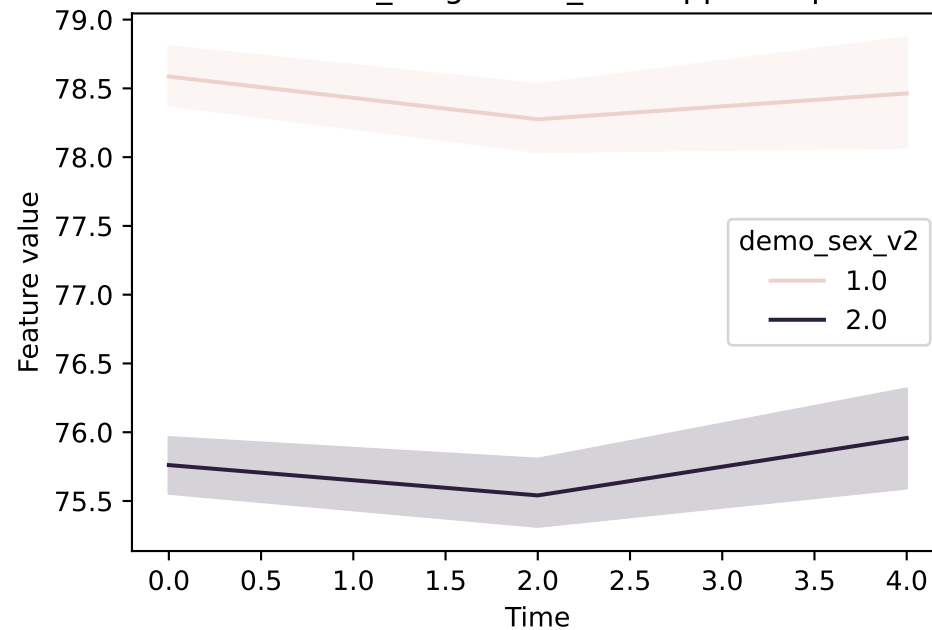

Tract: Association_CingulumR_Parahippocampal

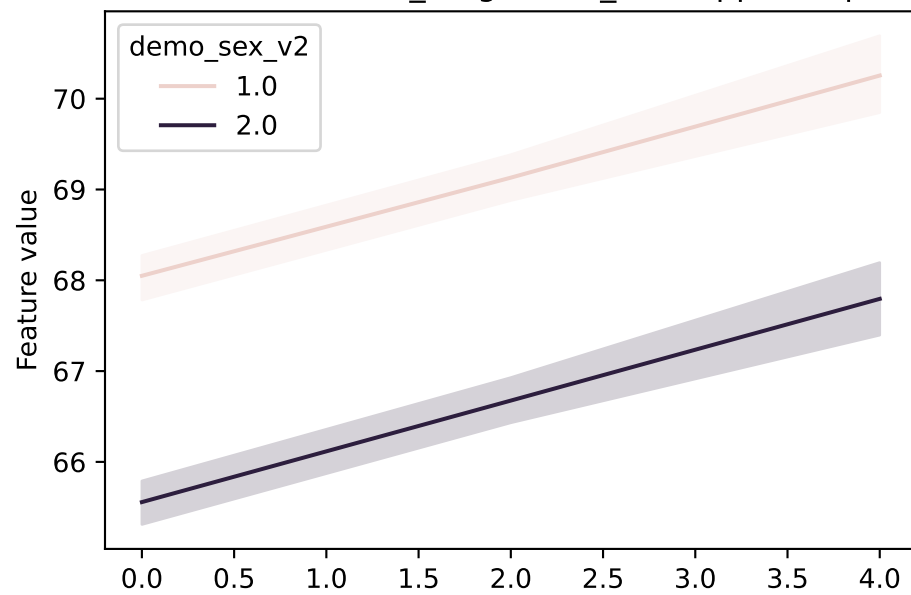

Tract: Association_CingulumR_Parolfactory

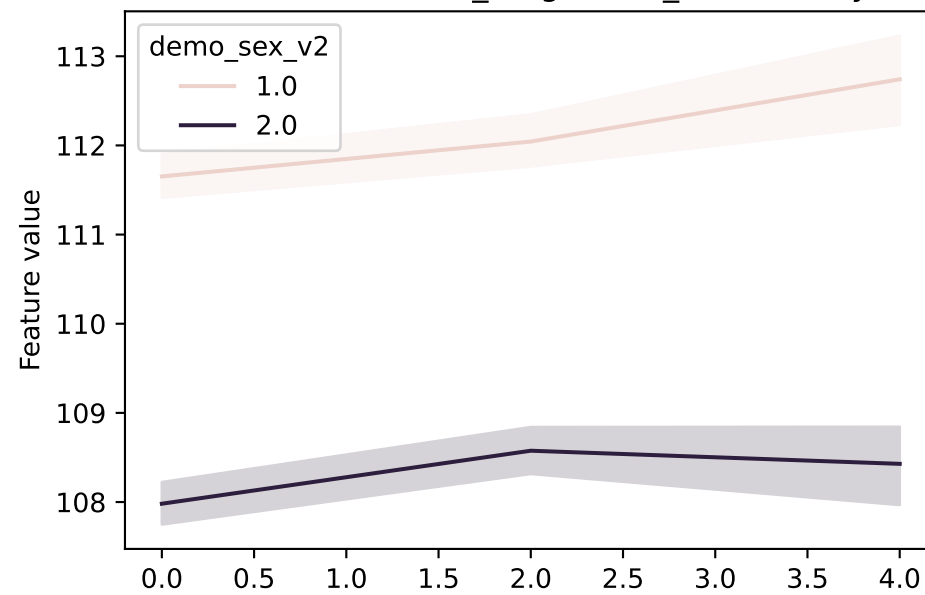

Tract: Association_ExtremeCapsuleL

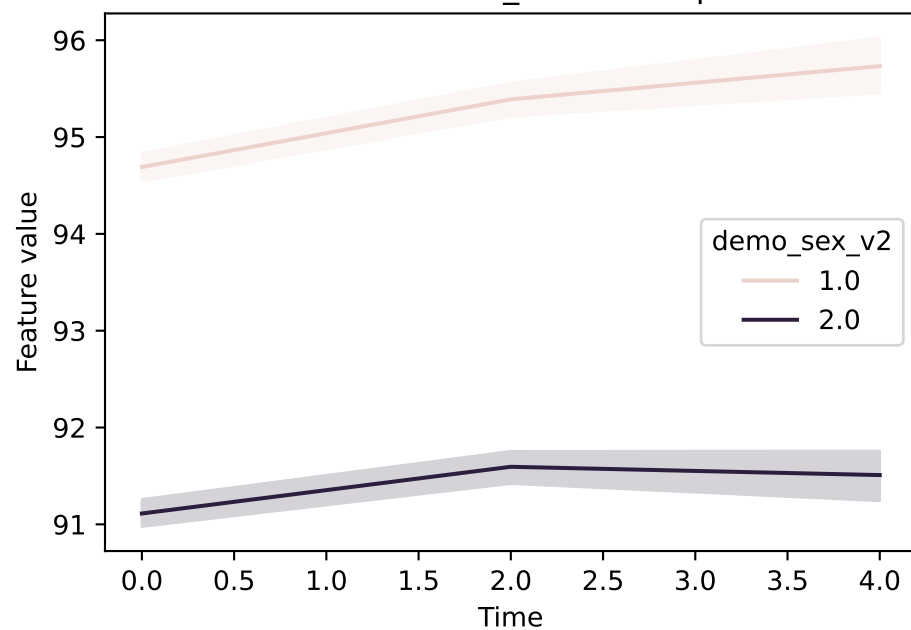

Tract: Association_ExtremeCapsuleR

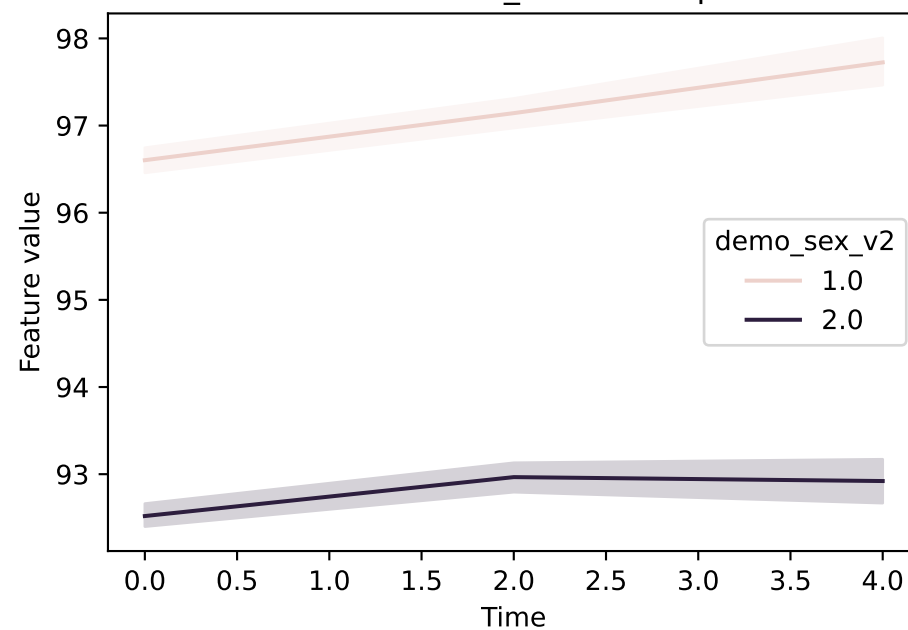

Tract: Association_FrontalAslantTractL

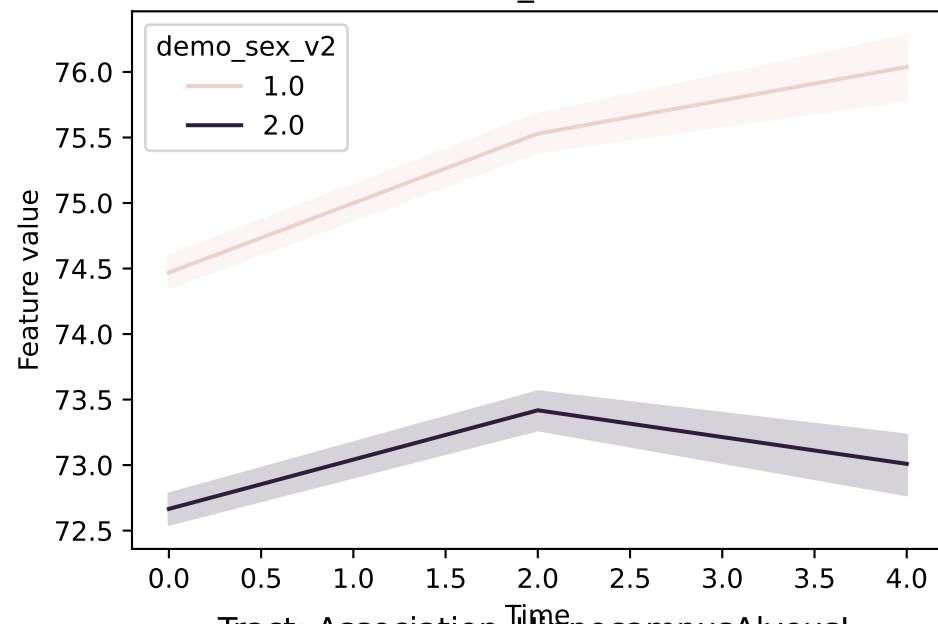

Tract: Association_FrontalAslantTractR

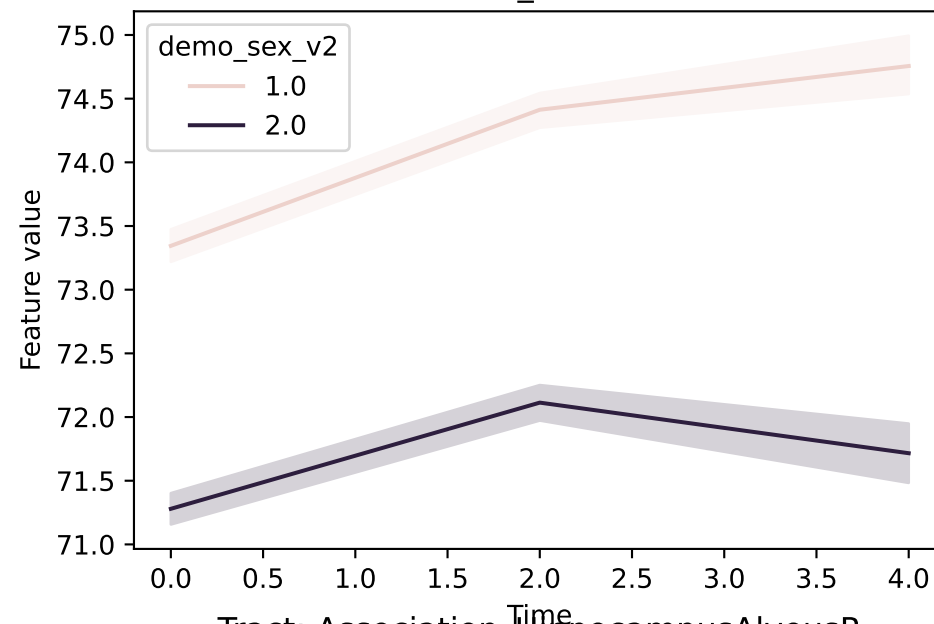

Tract: Association_HippocampusAlveusL

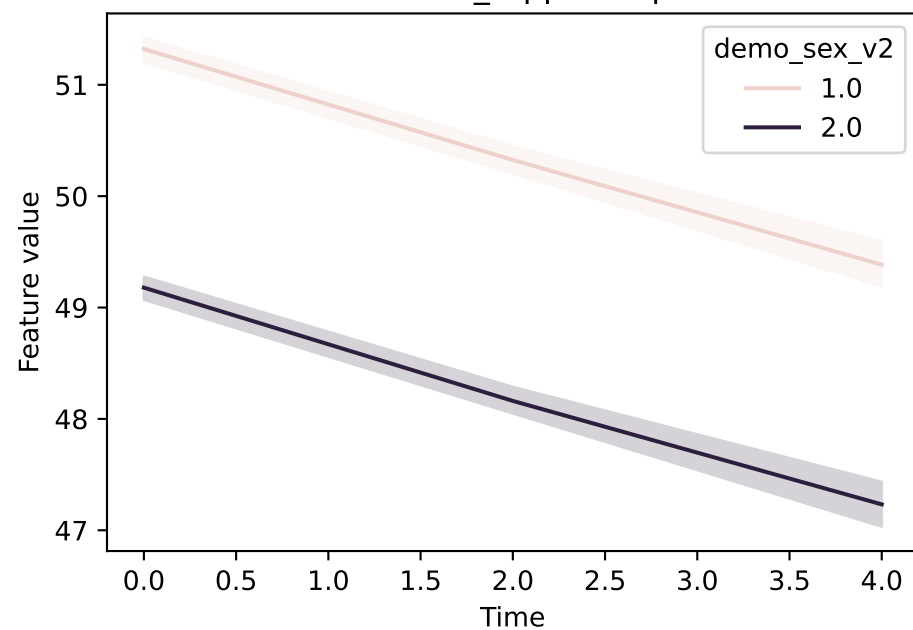

Tract: Association_HippocampusAlveusR

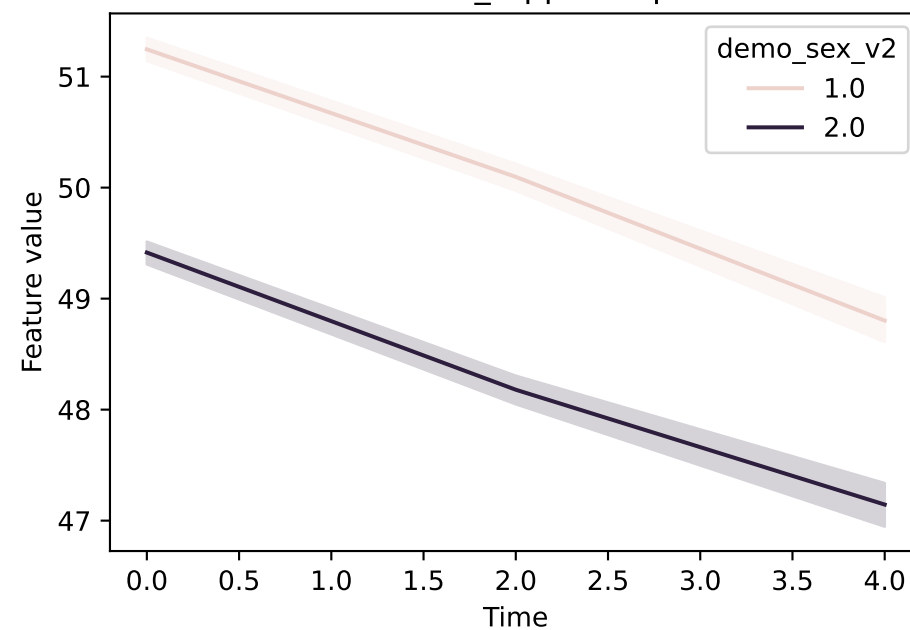

Tract: Association_InferiorFrontoOccipitalFasciculusL

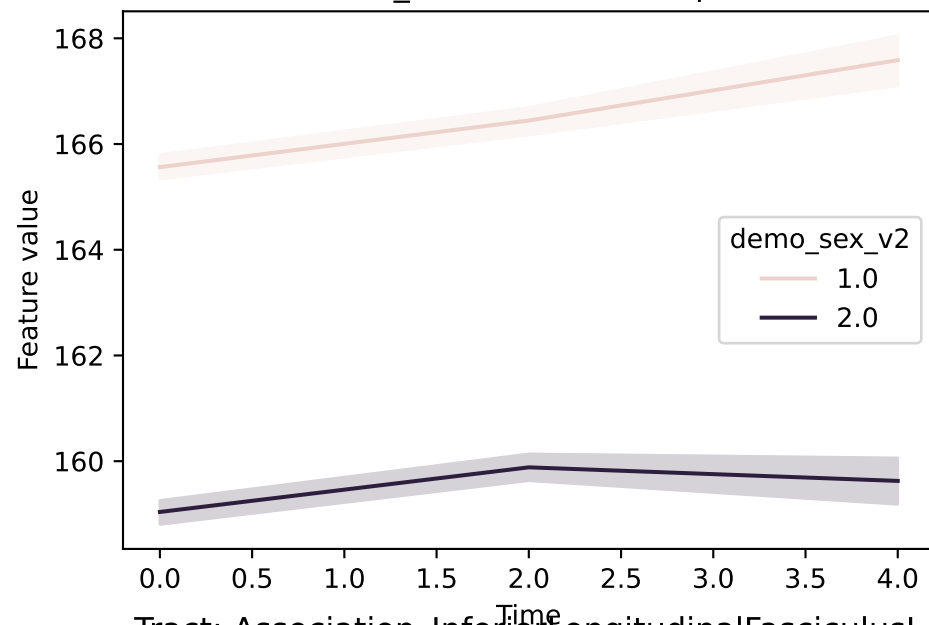

Tract: Association_InferiorFrontoOccipitalFasciculusR

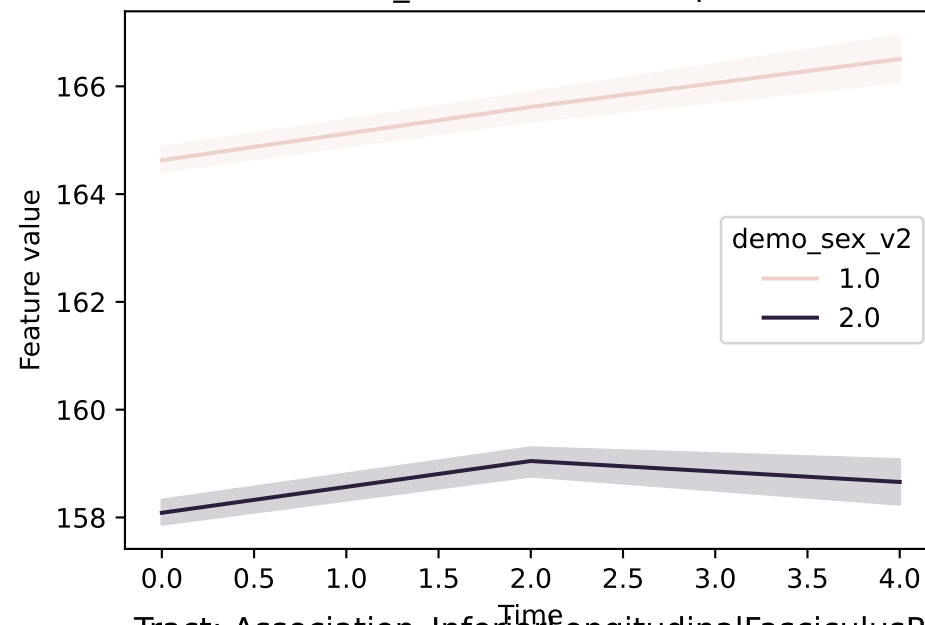

Tract: Association_InferiorLongitudinalFasciculusL

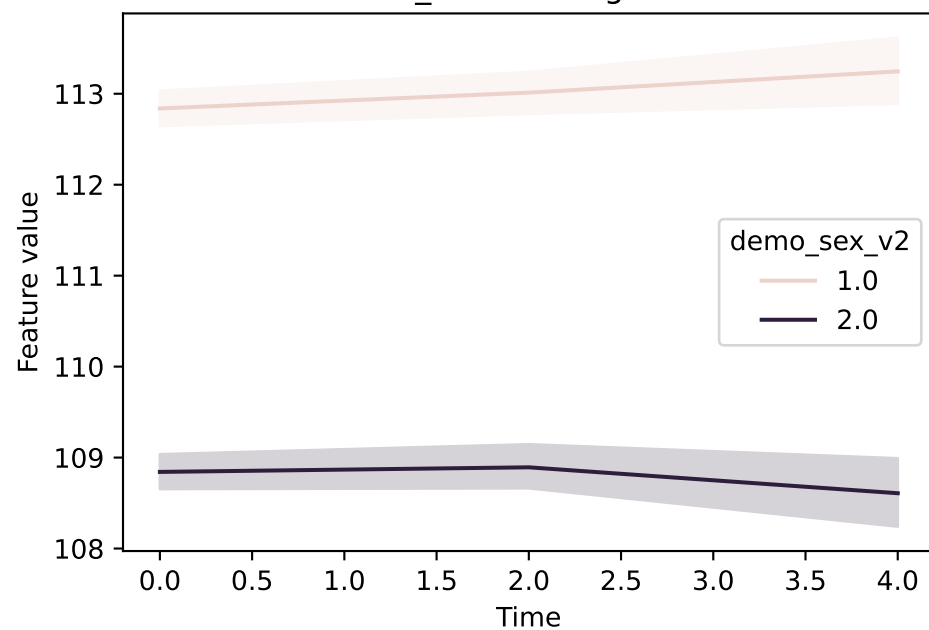

Tract: Association_InferiorLongitudinalFasciculusR

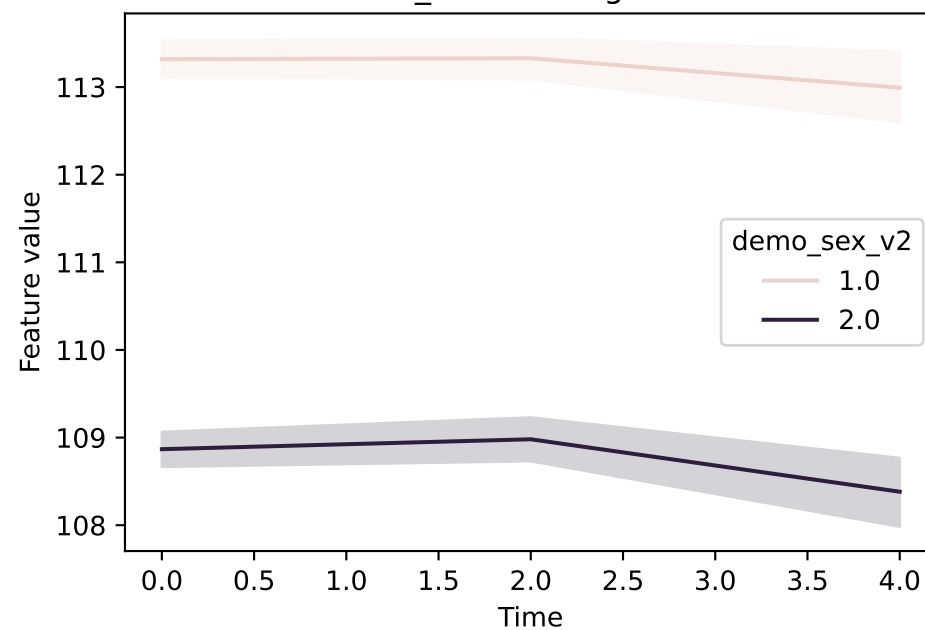

Tract: Association_MiddleLongitudinalFasciculusL

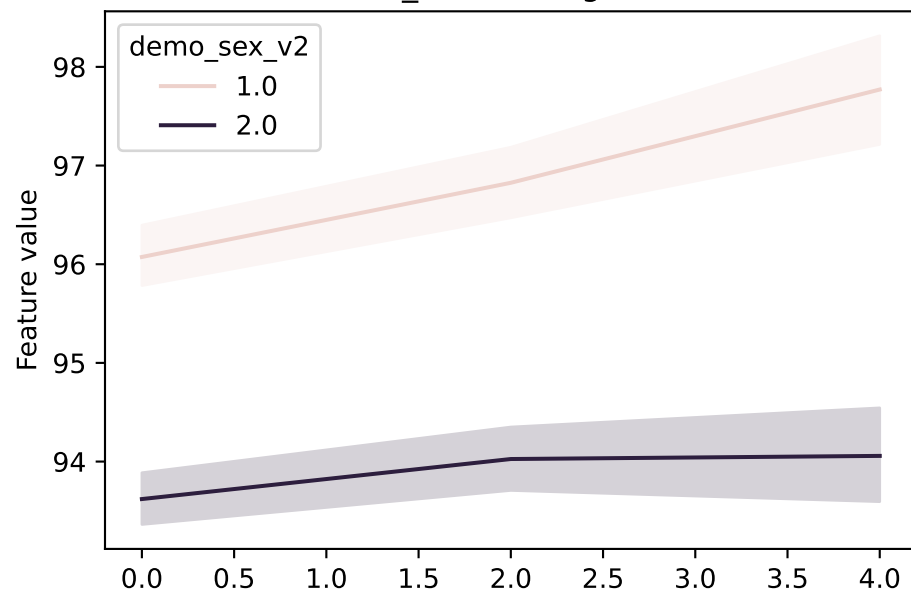

Tract: Association_MiddleLongitudinalFasciculusR

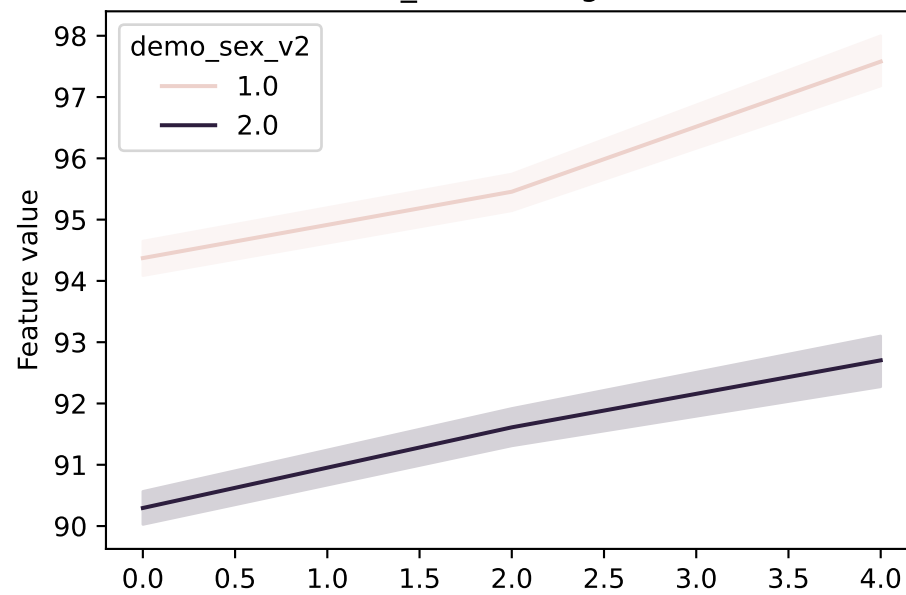

Tract: Association_ParietalAslantTractL

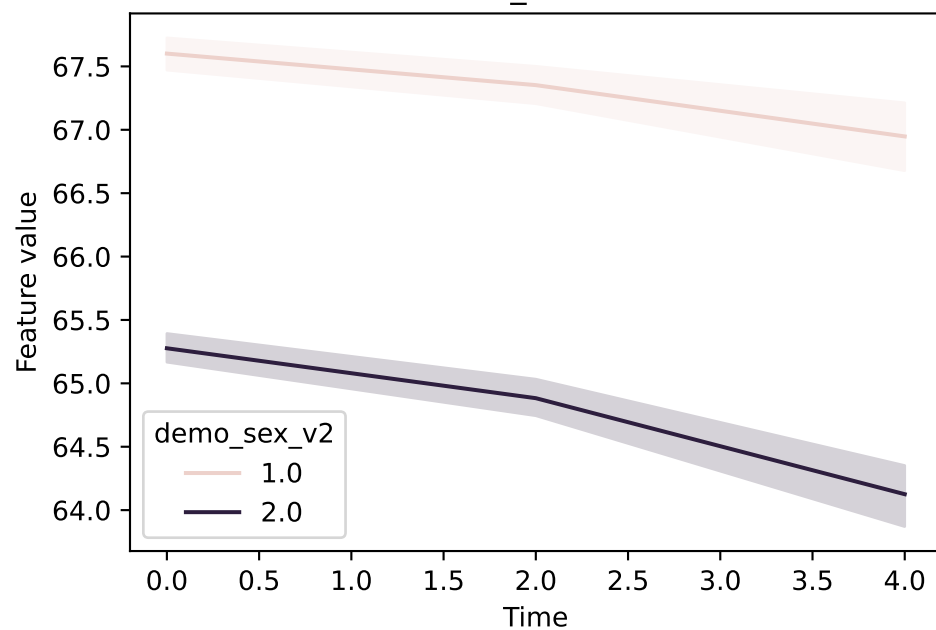

Tract: Association_ParietalAslantTractR

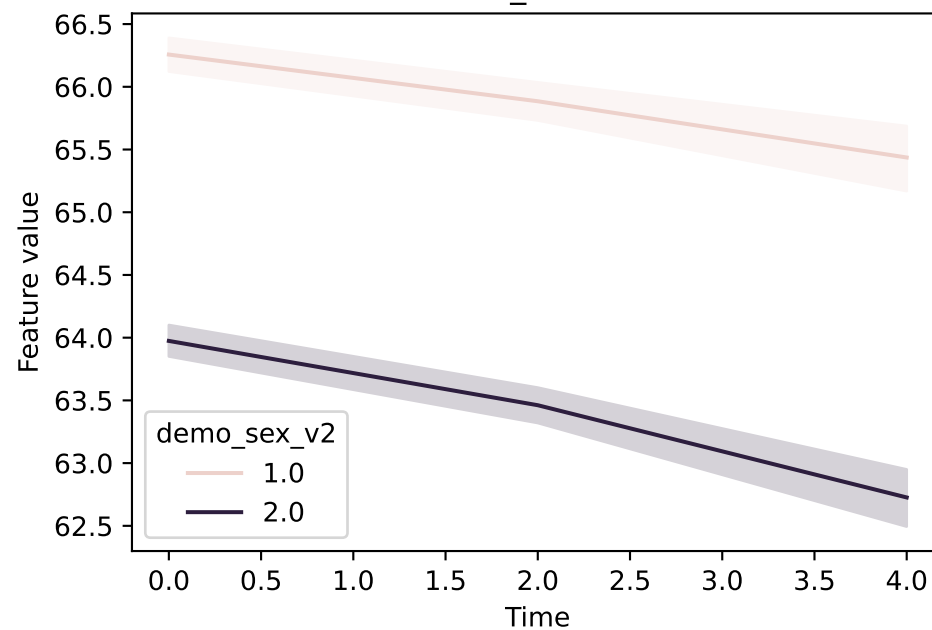

Tract: Association_SuperiorLongitudinalFasciculusL_2

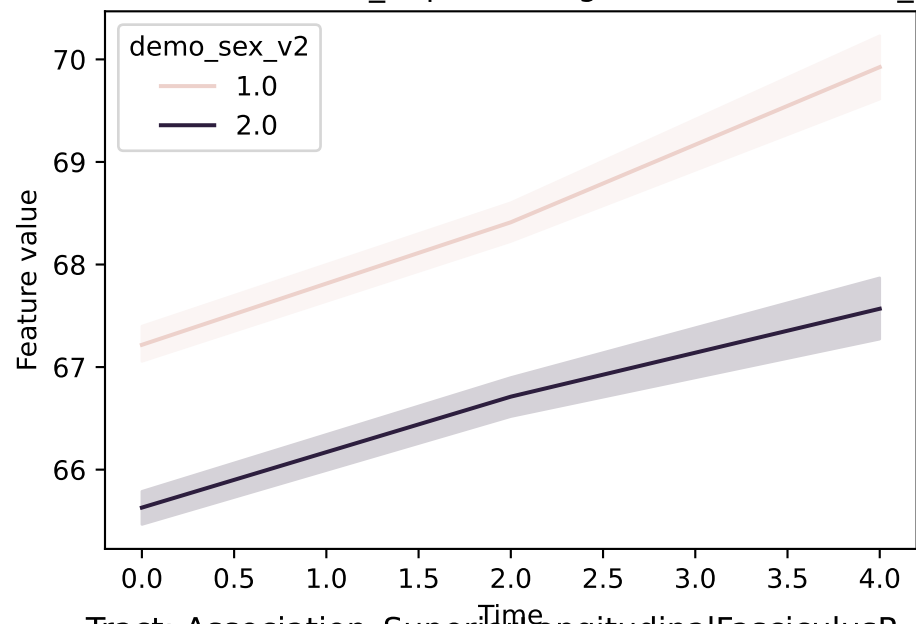

Tract: Association_SuperiorLongitudinalFasciculusL_3

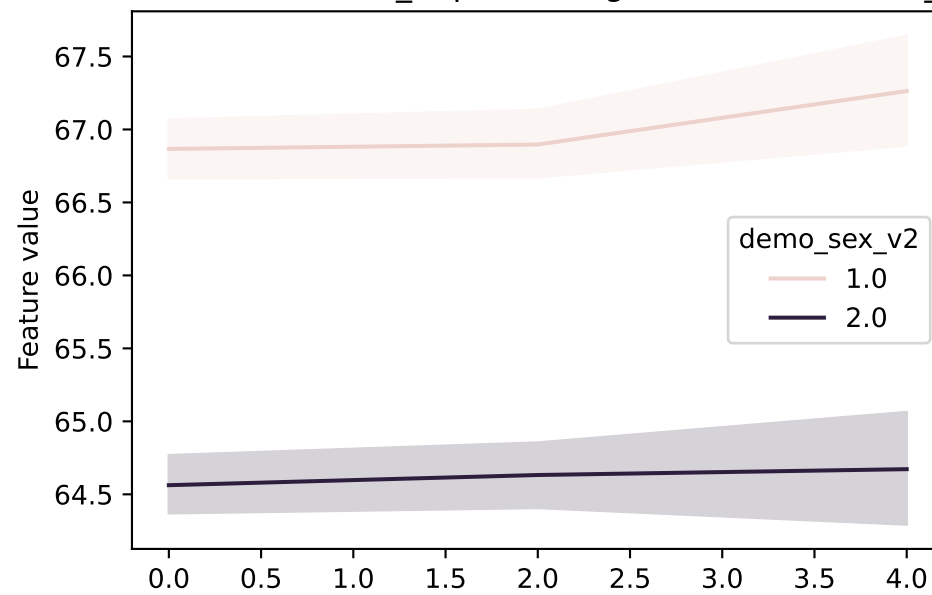

Tract: Association_SuperiorLongitudinalFasciculusR_2

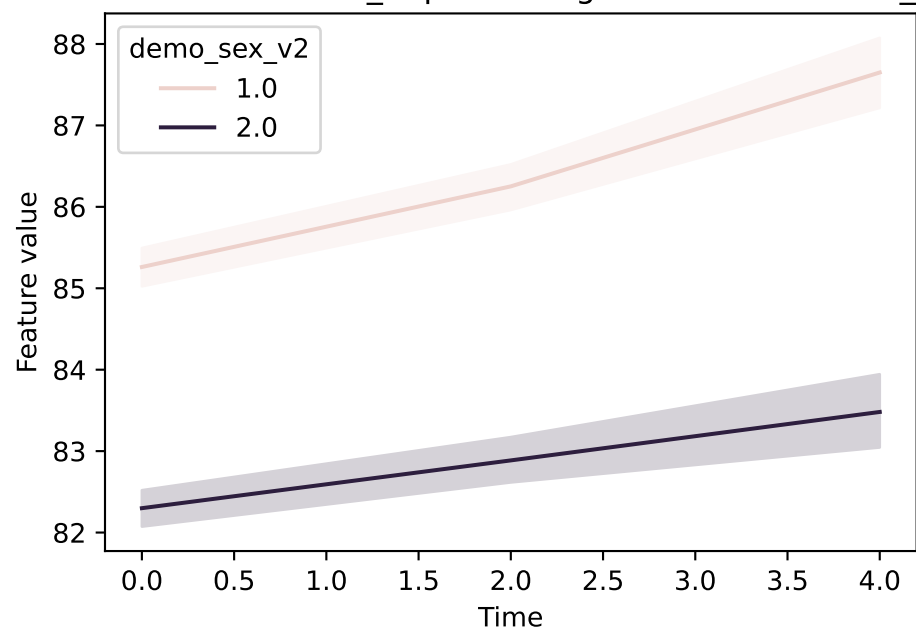

Tract: Association_SuperiorLongitudinalFasciculusR_3

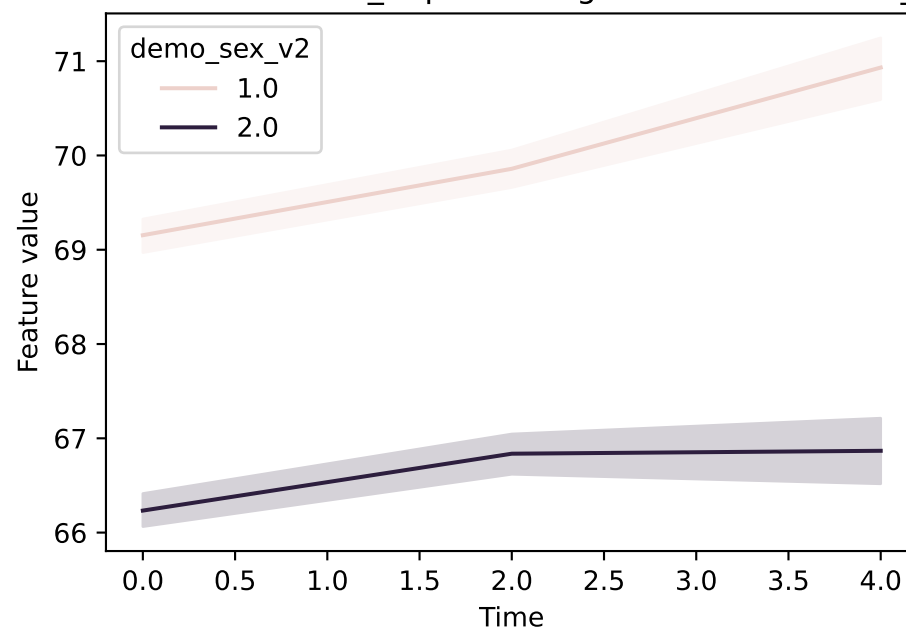

Tract: Association_UncinateFasciculusL

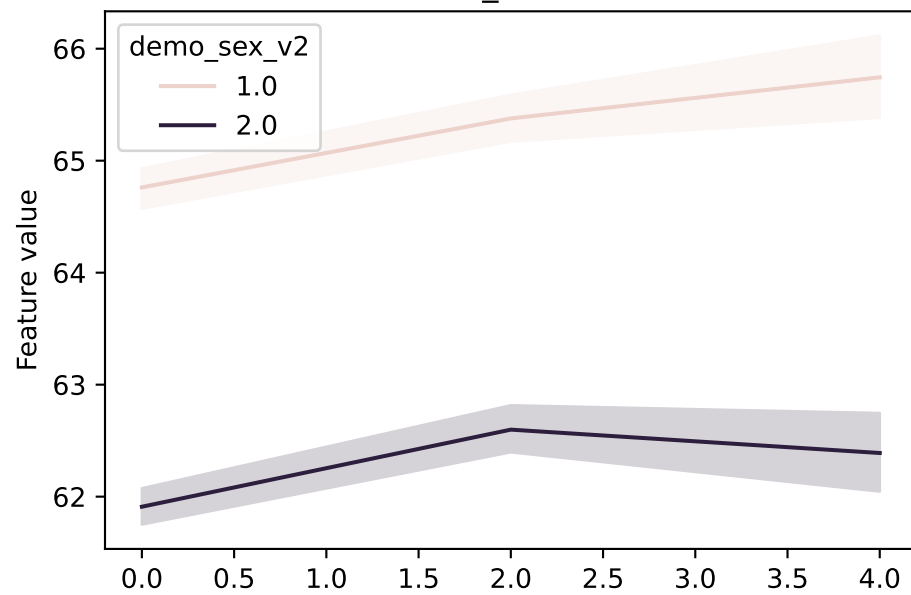

Tract: Association_UncinateFasciculusR

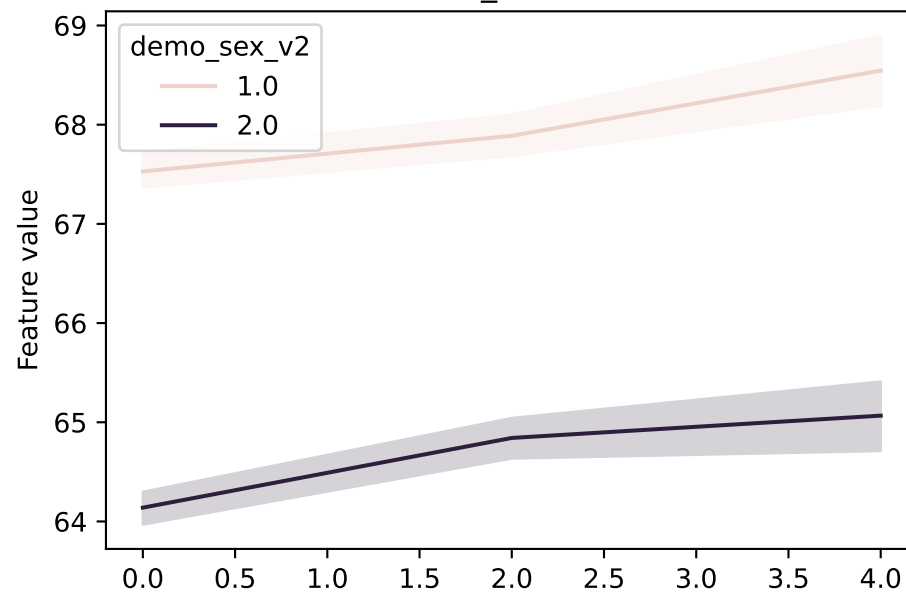

Tract: Association_VerticalOccipitalFasciculusL

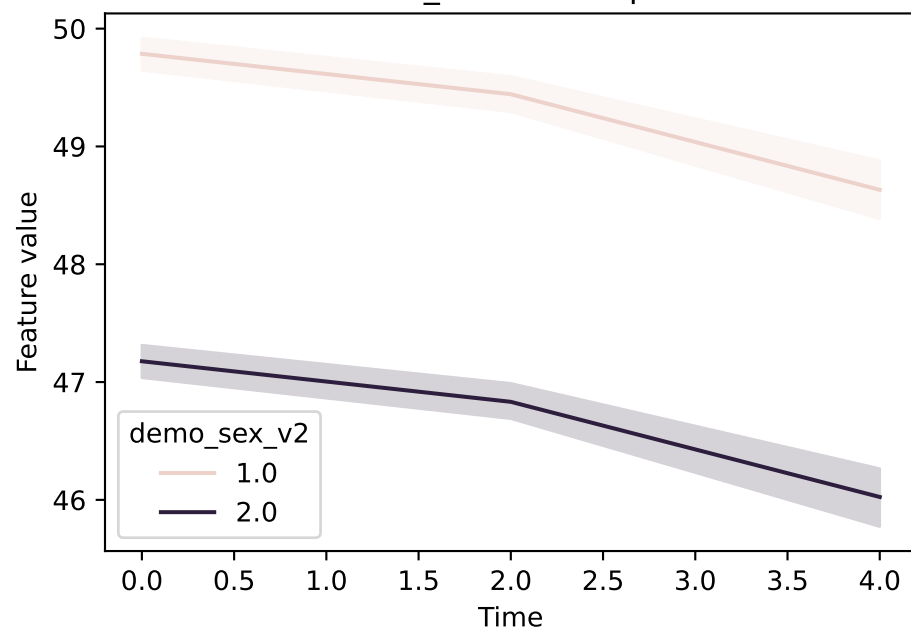

Tract: Association_VerticalOccipitalFasciculusR

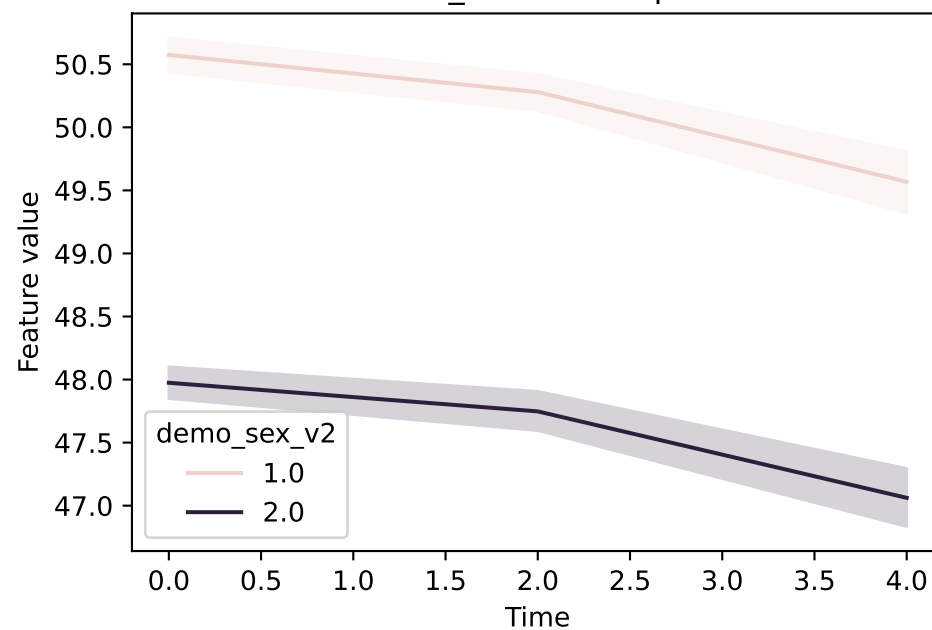

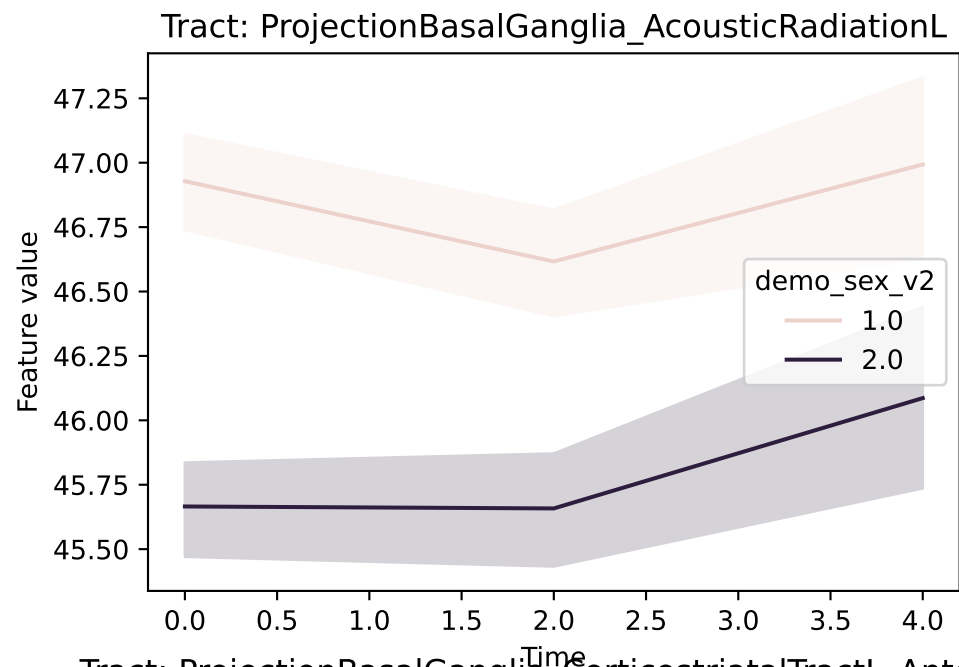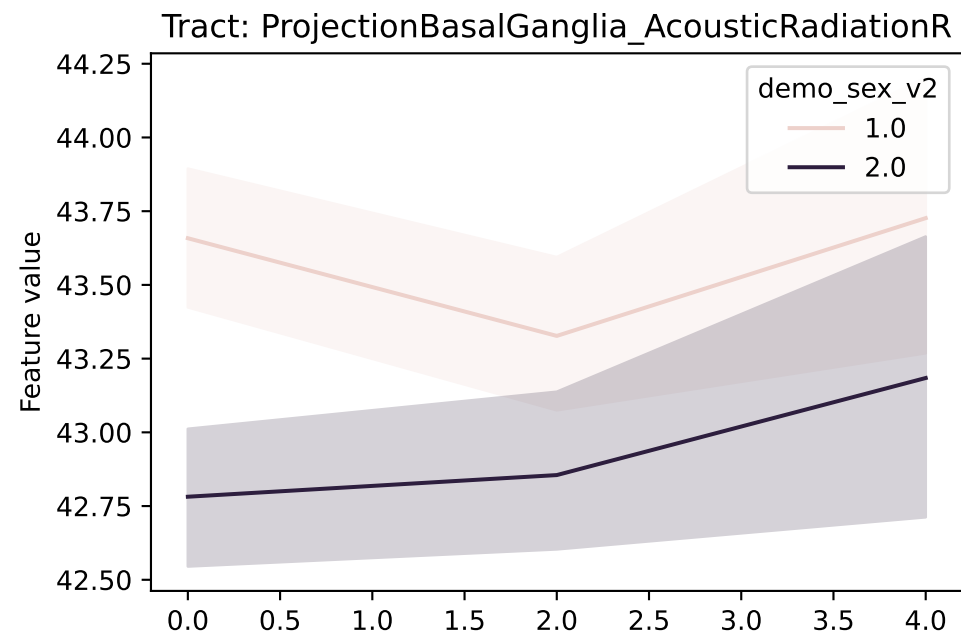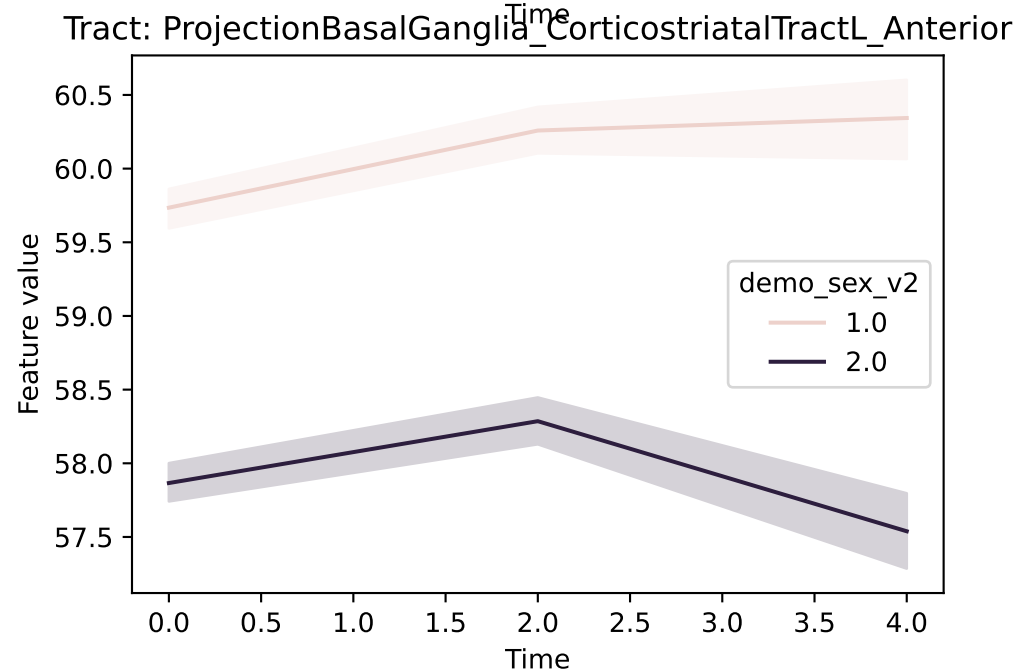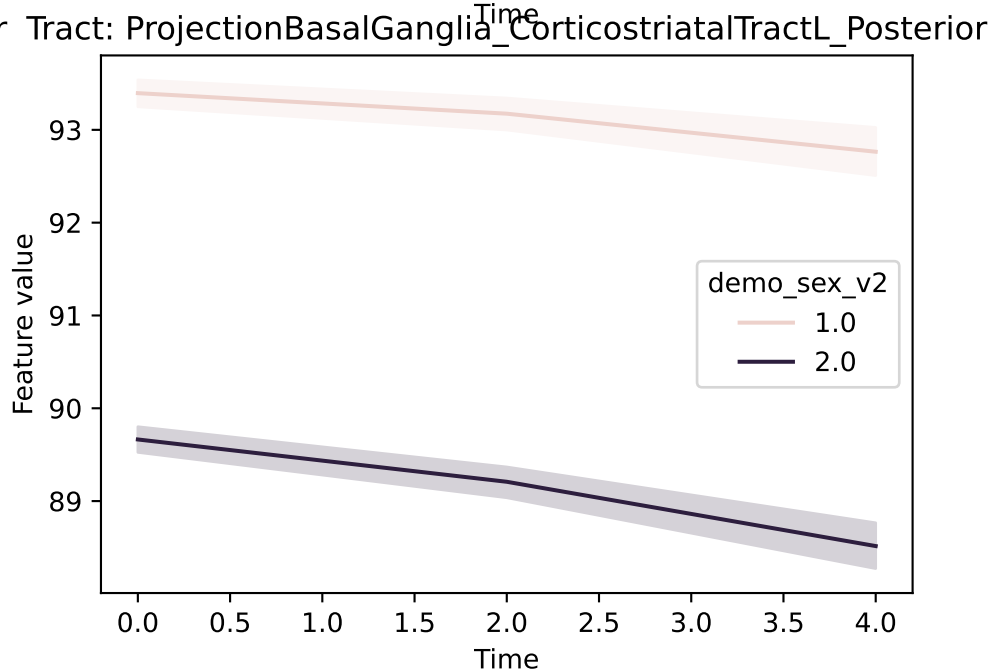

Tract: ProjectionBasalGanglia_CorticostriatalTractL_Superior

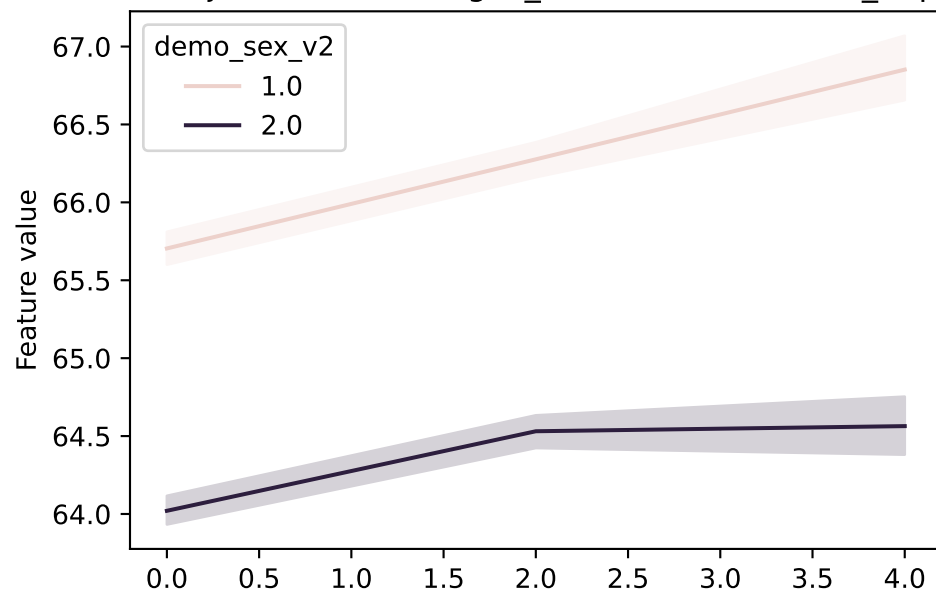

Tract: ProjectionBasalGanglia_CorticostriatalTractR_Anterior

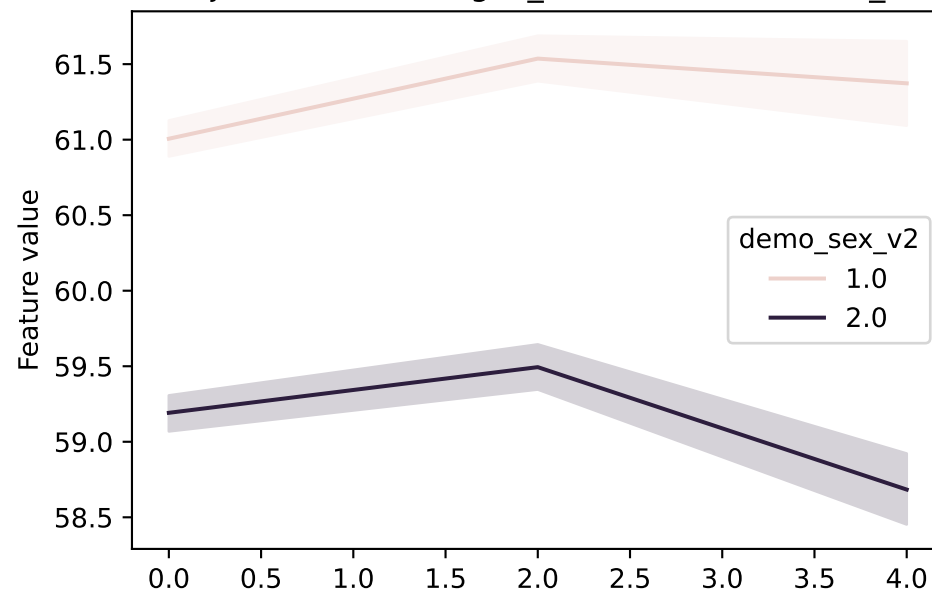

Tract: ProjectionBasalGanglia_CorticostriatalTractR_Posterior

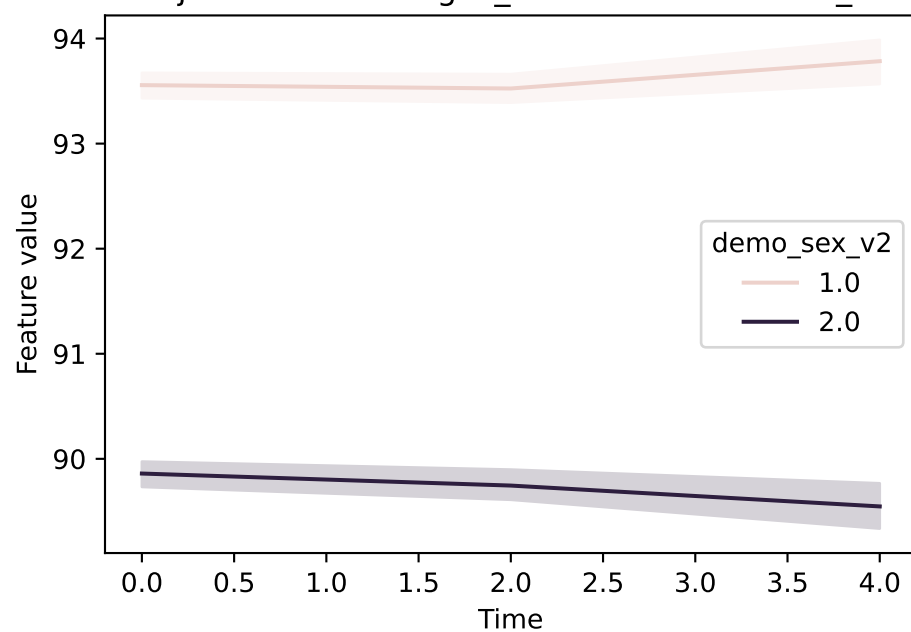

Tract: ProjectionBasalGanglia_CorticostriatalTractR_Superior

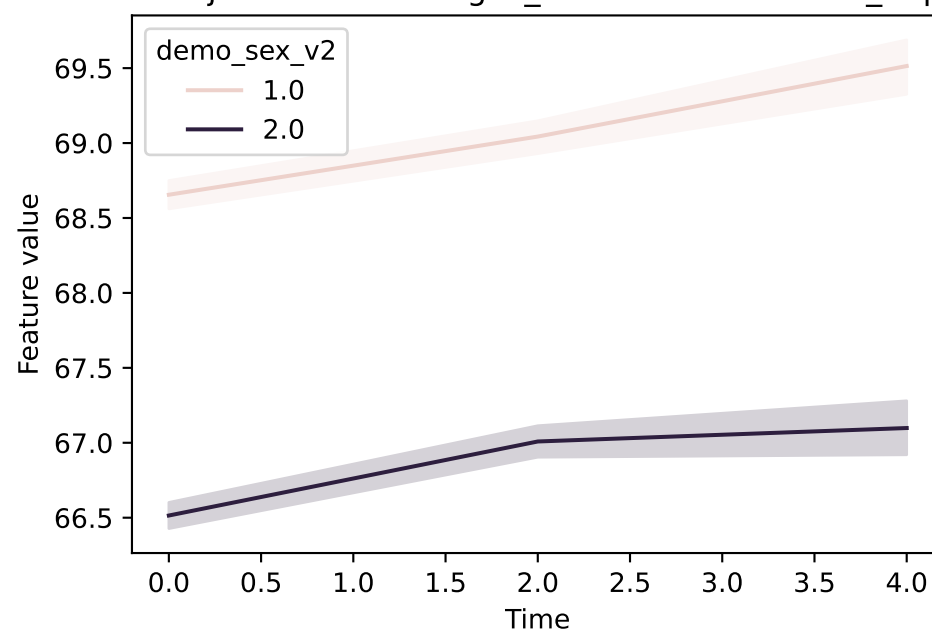

Tract: ProjectionBasalGanglia_ThalamicRadiationL_Anterior

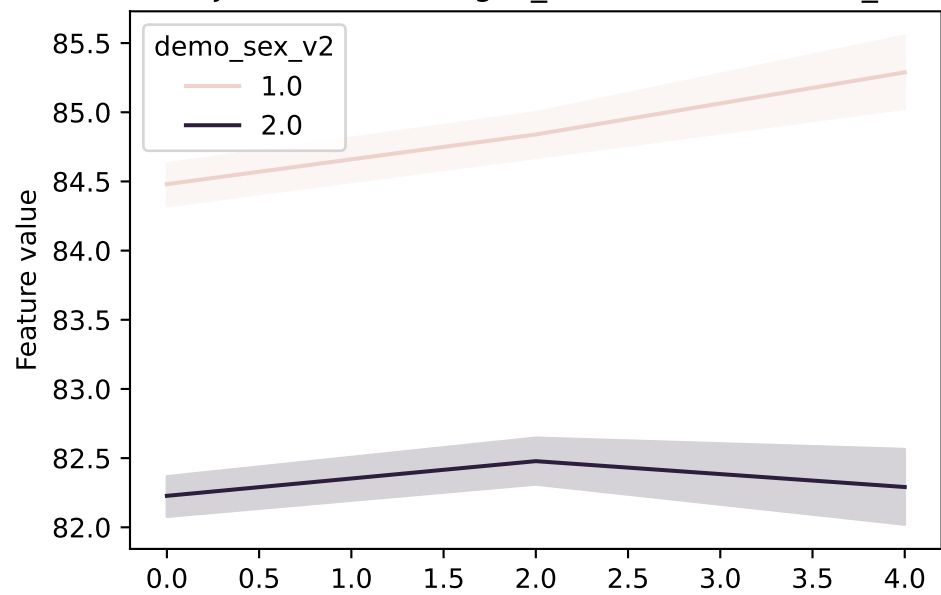

Tract: ProjectionBasalGanglia_ThalamicRadiationL_Posterior

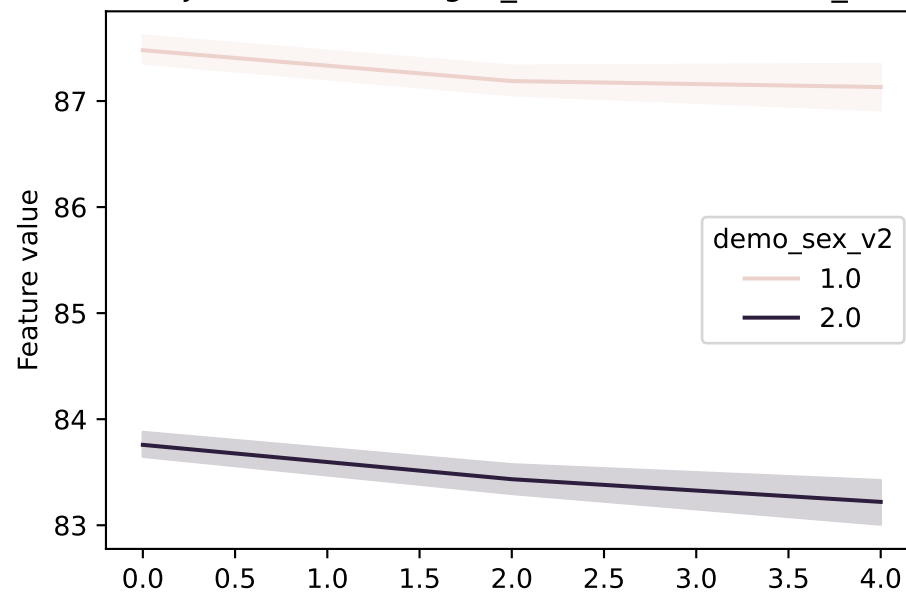

Tract: ProjectionBasalGanglia_ThalamicRadiationL_Superior

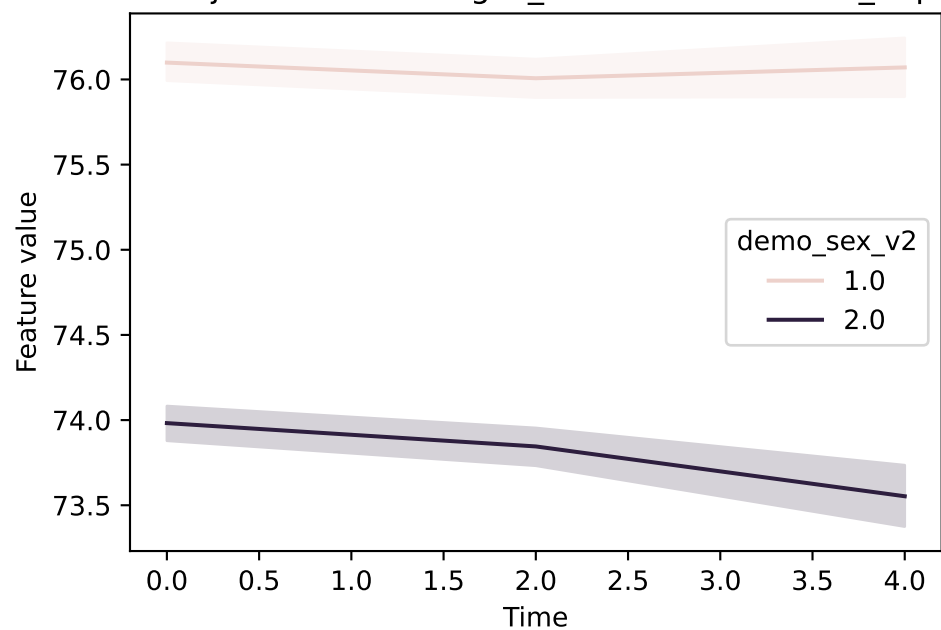

Tract: ProjectionBasalGanglia_ThalamicRadiationR_Anterior

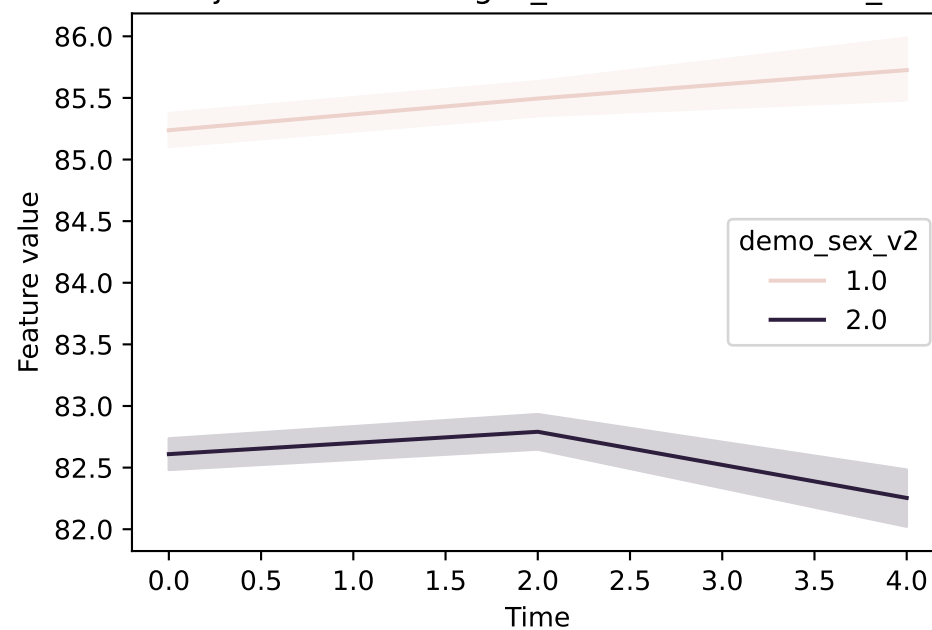

Tract: ProjectionBasalGanglia_ThalamicRadiationR_Posterior

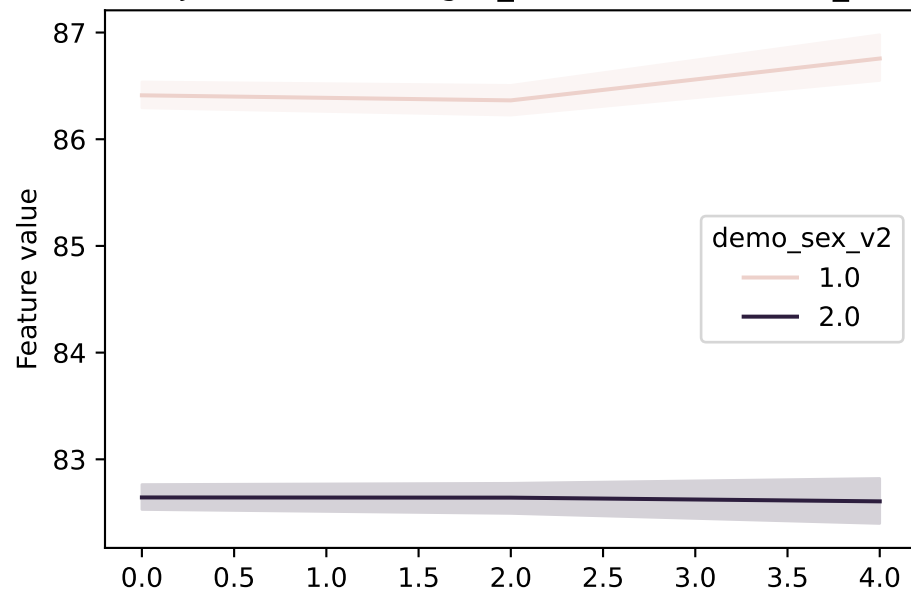

Tract: ProjectionBasalGanglia_ThalamicRadiationR_Superior

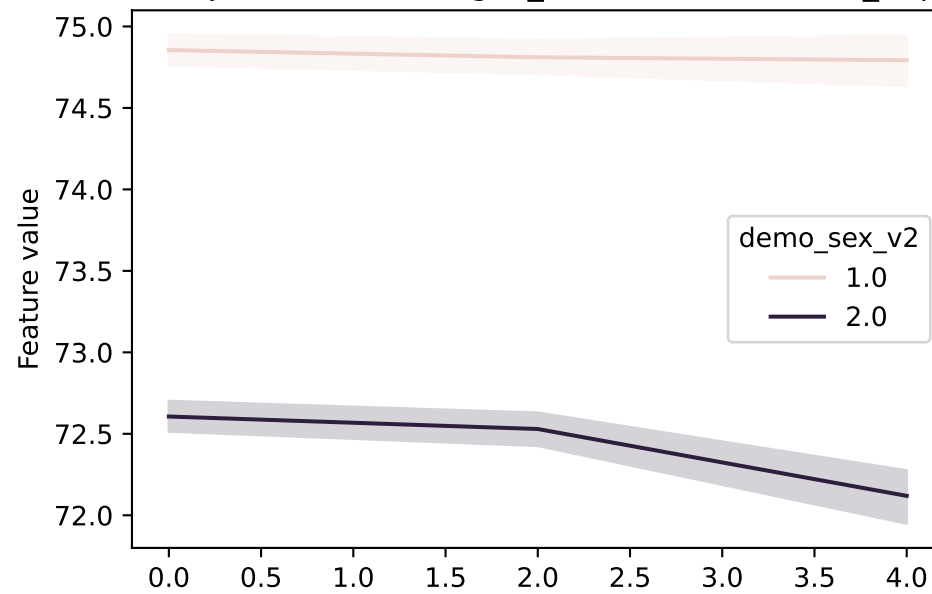

Tract: ProjectionBasalGanglia_OpticRadiationL

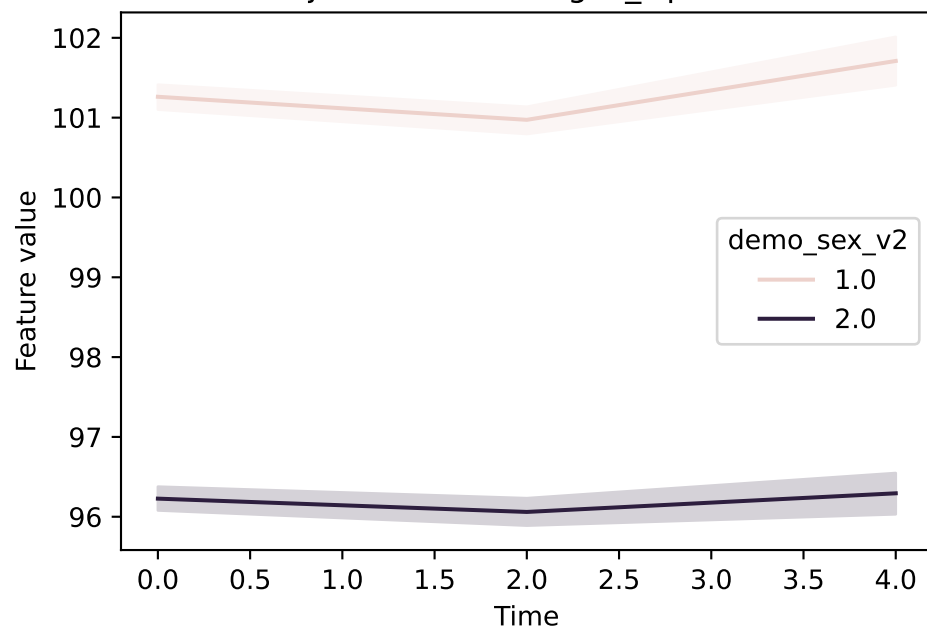

Tract: ProjectionBasalGanglia_OpticRadiationR

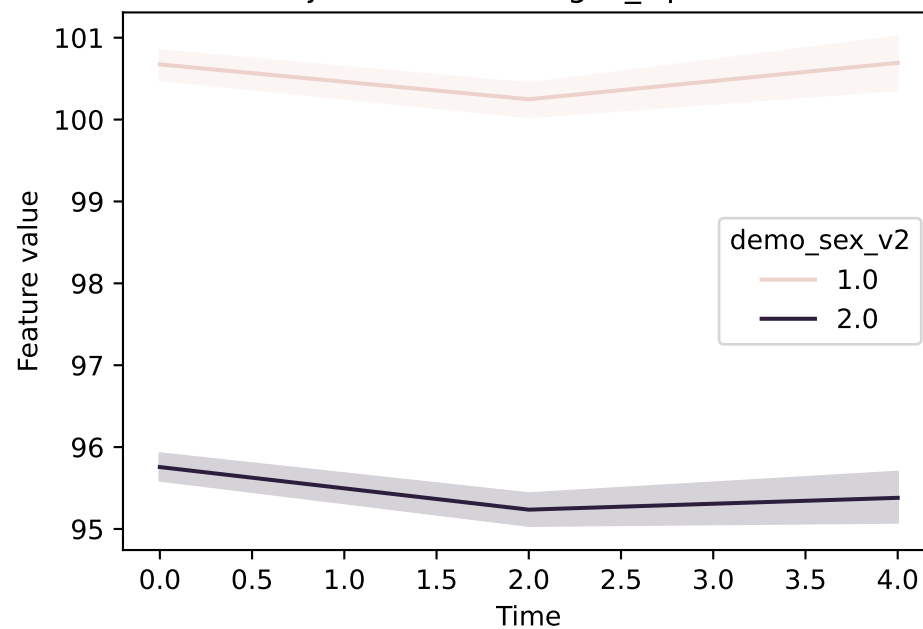

Tract: ProjectionBasalGanglia_FornixL

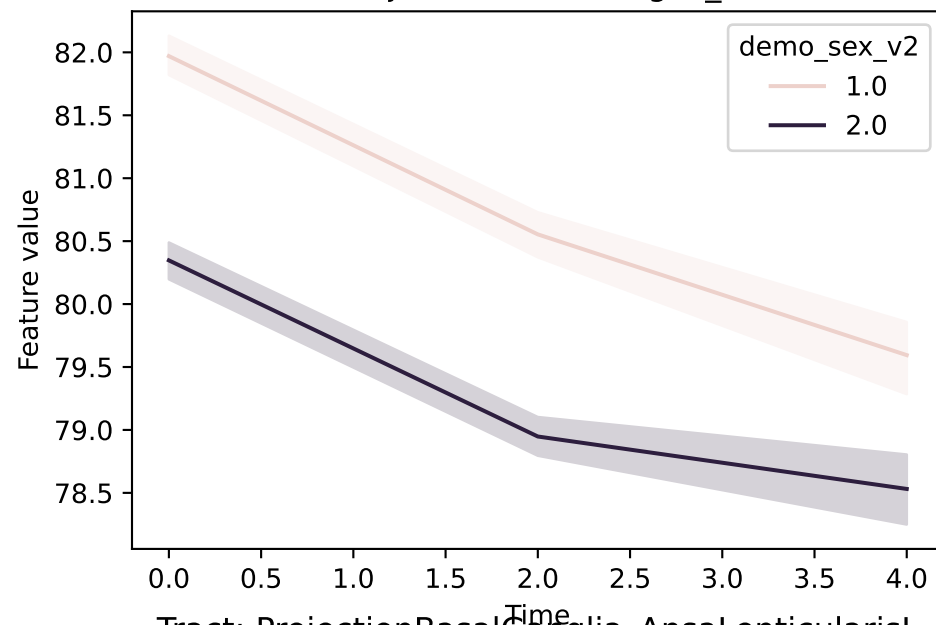

Tract: ProjectionBasalGanglia_FornixR

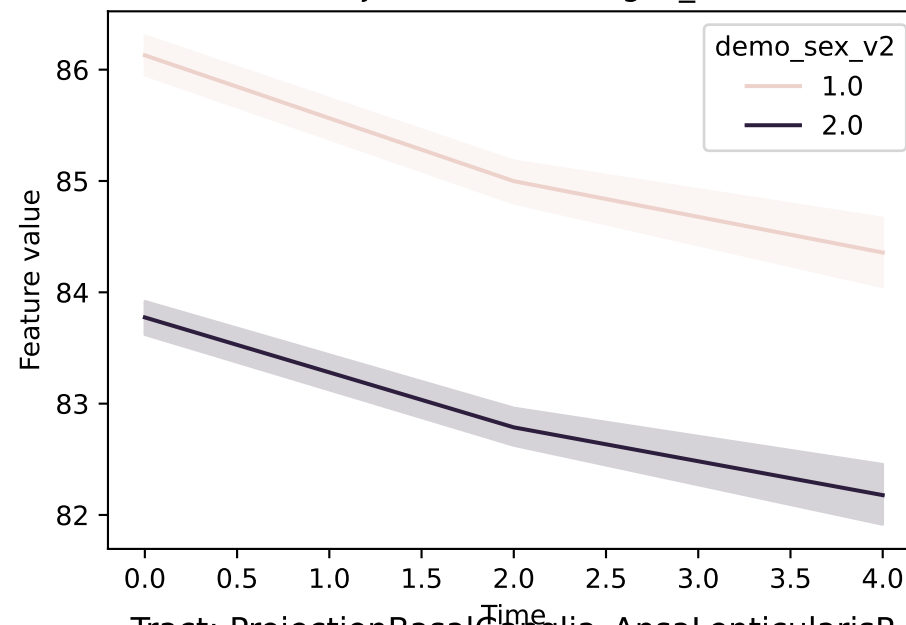

Tract: ProjectionBasalGanglia_AnsaLenticularisL

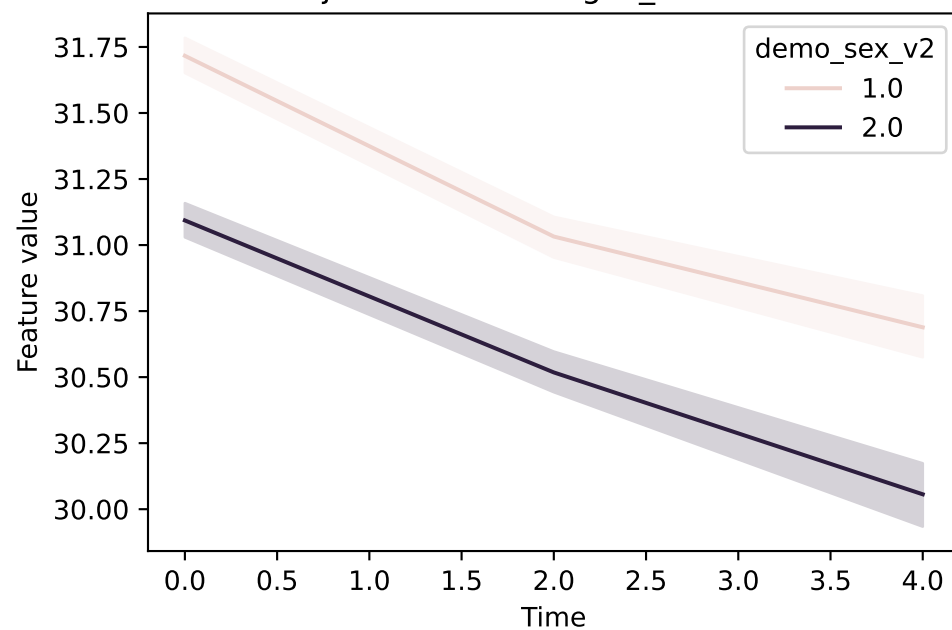

Tract: ProjectionBasalGanglia_AnsaLenticularisR

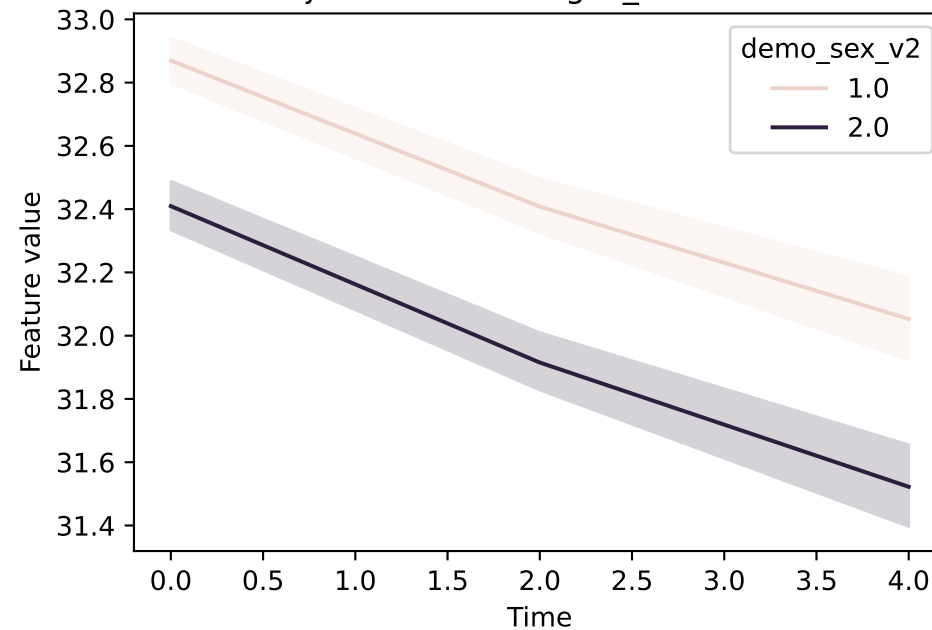

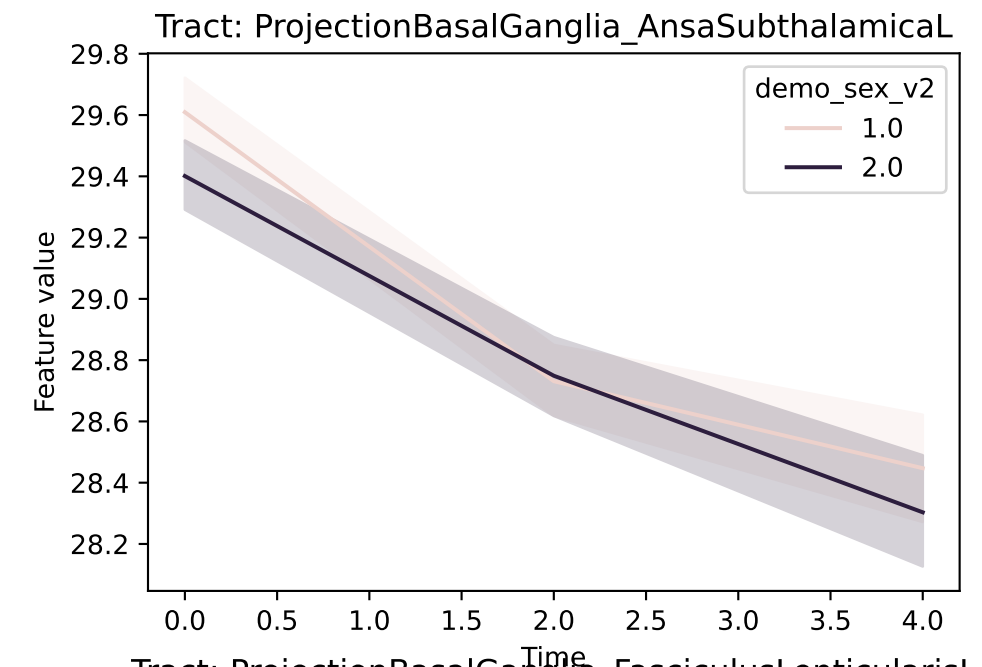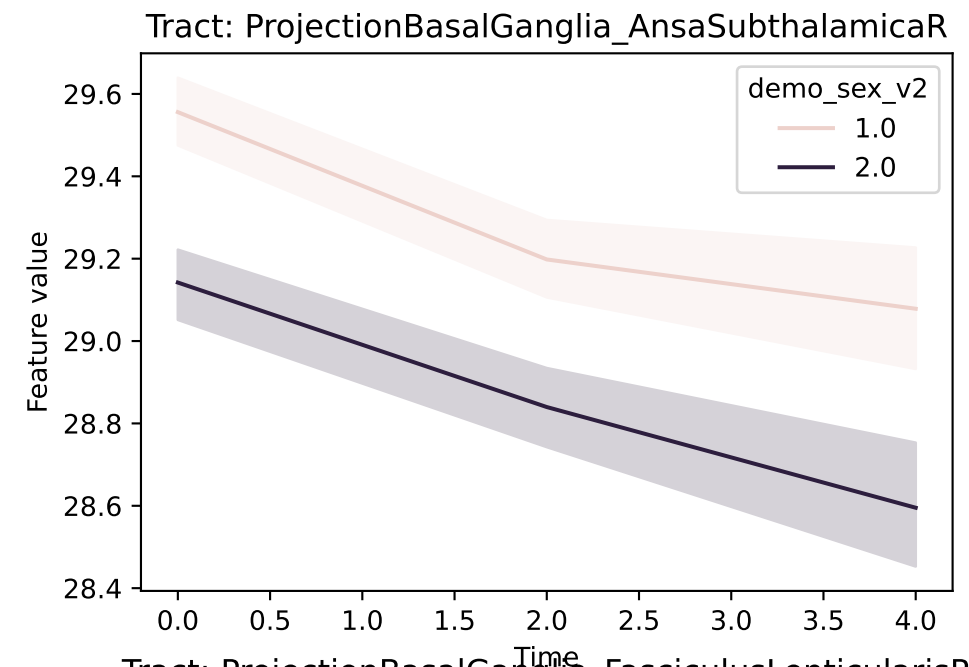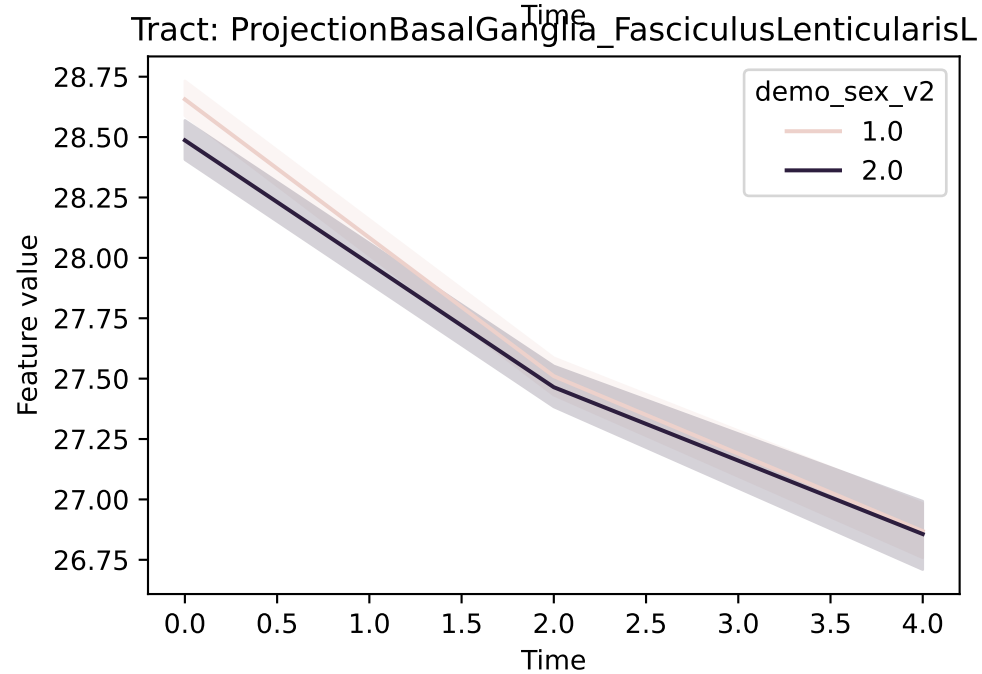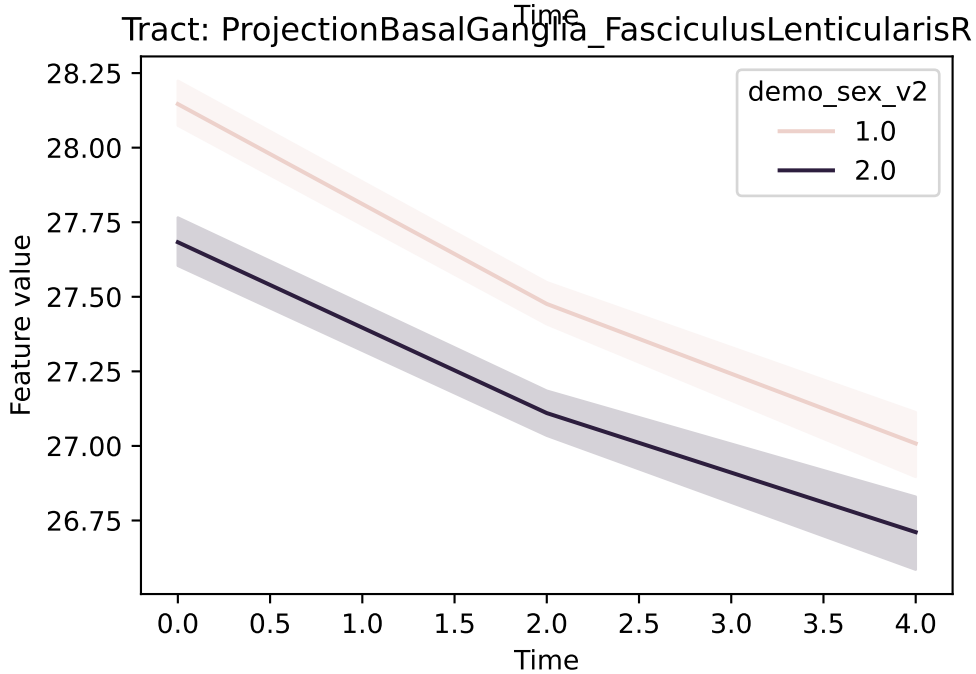

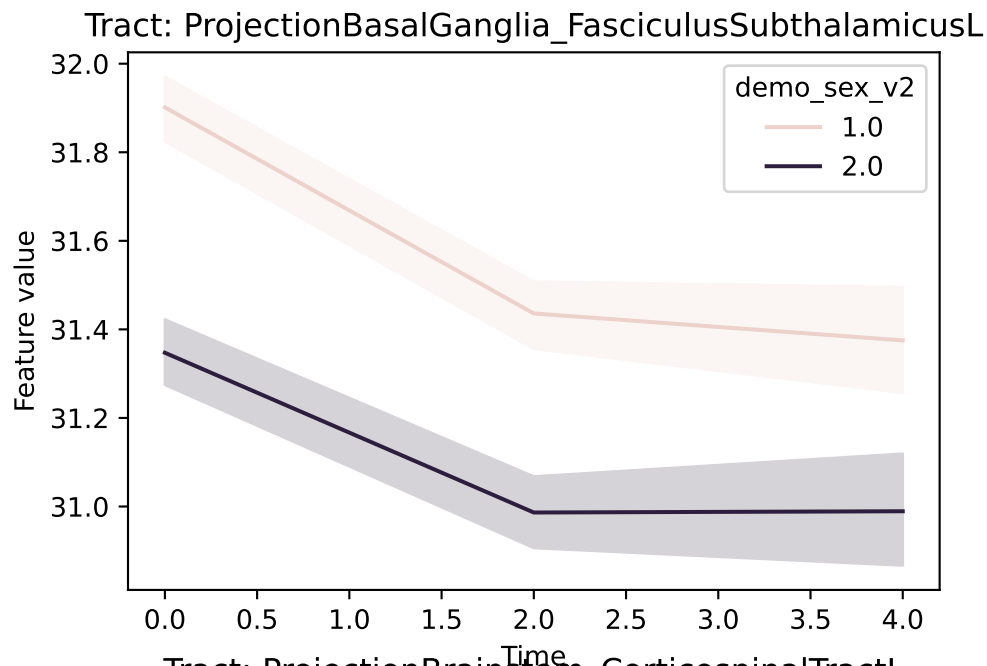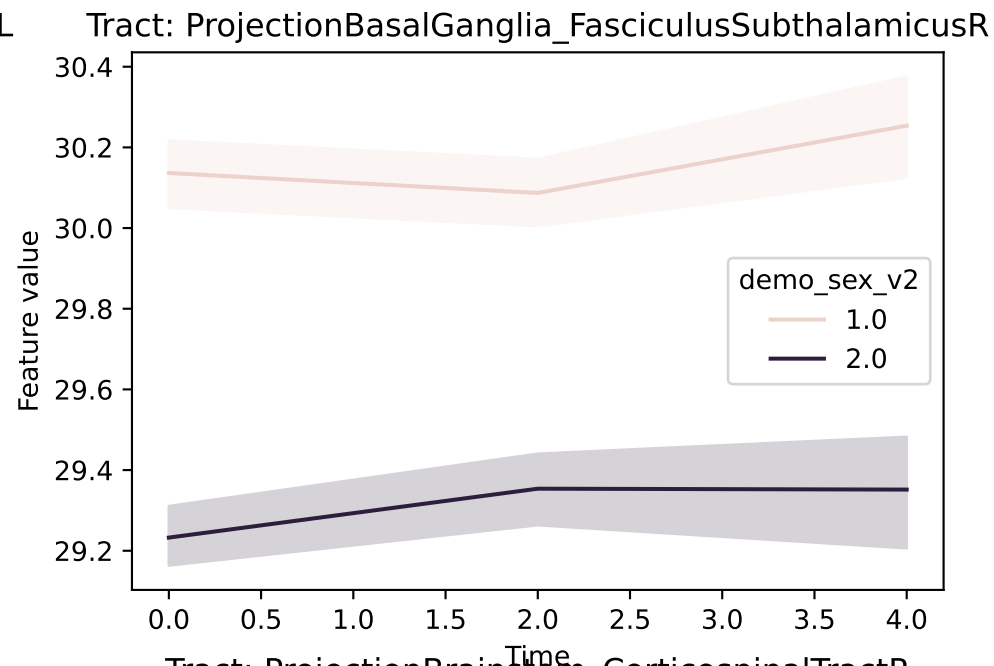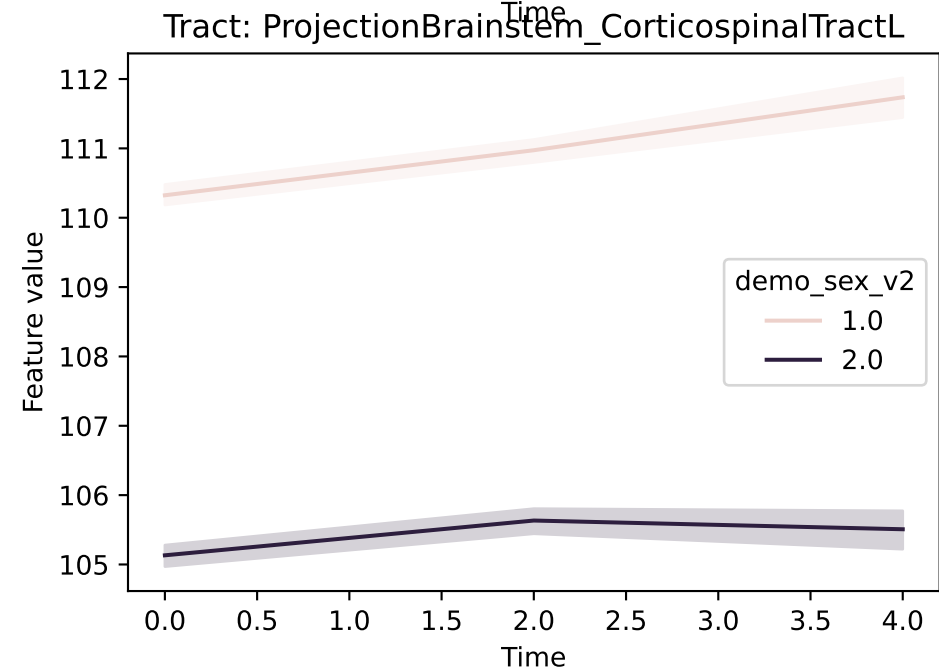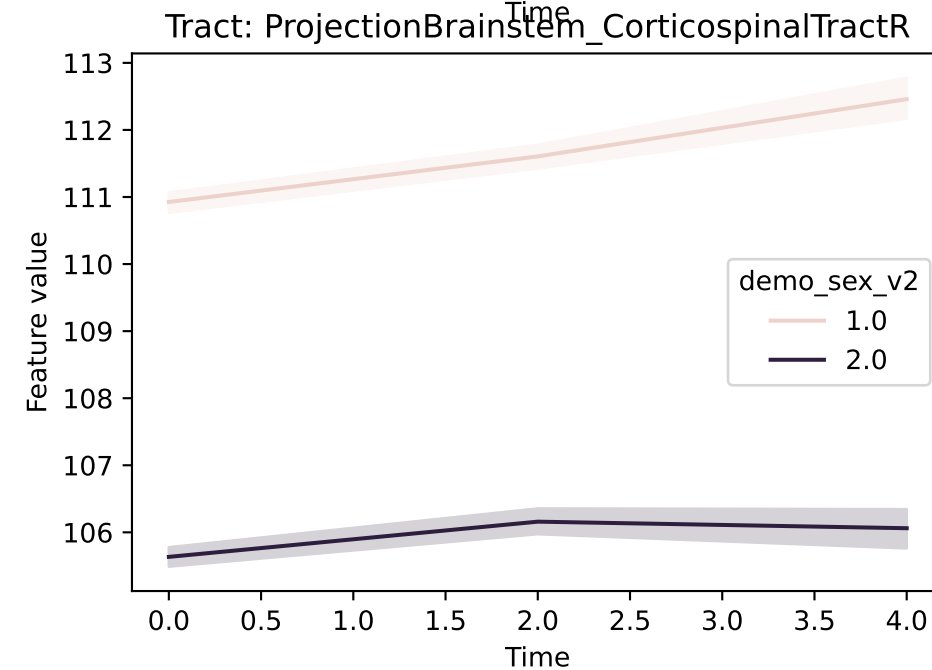

Tract: ProjectionBrainstem_CorticobulbarTractL

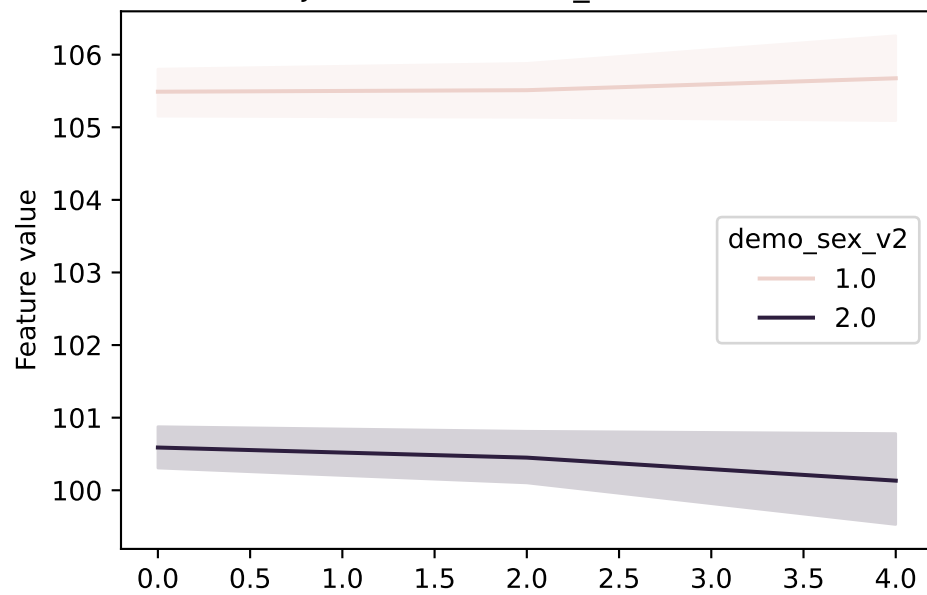

Tract: ProjectionBrainstem_CorticobulbarTractR

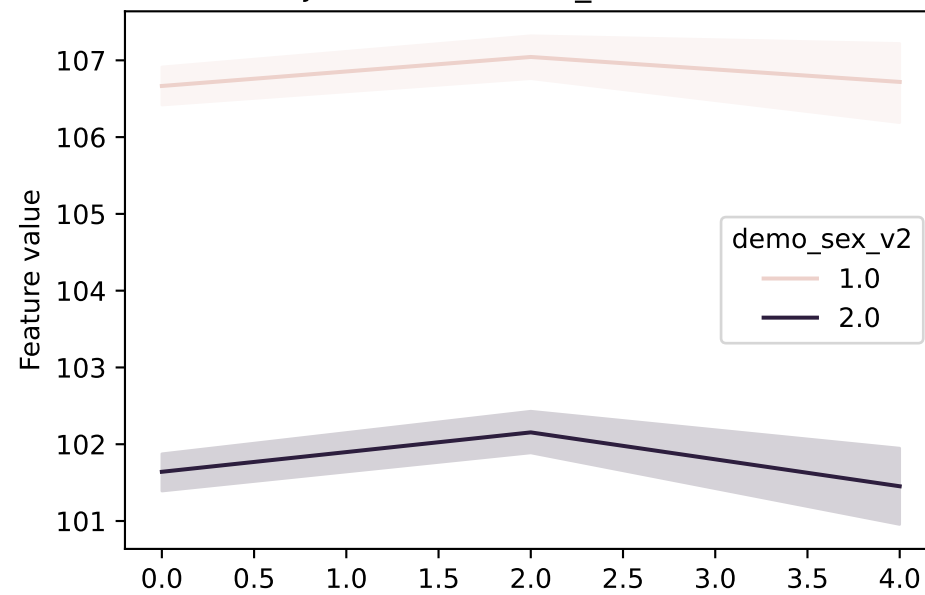

Tract: ProjectionBrainstem_CorticopontineTractL_Frontal

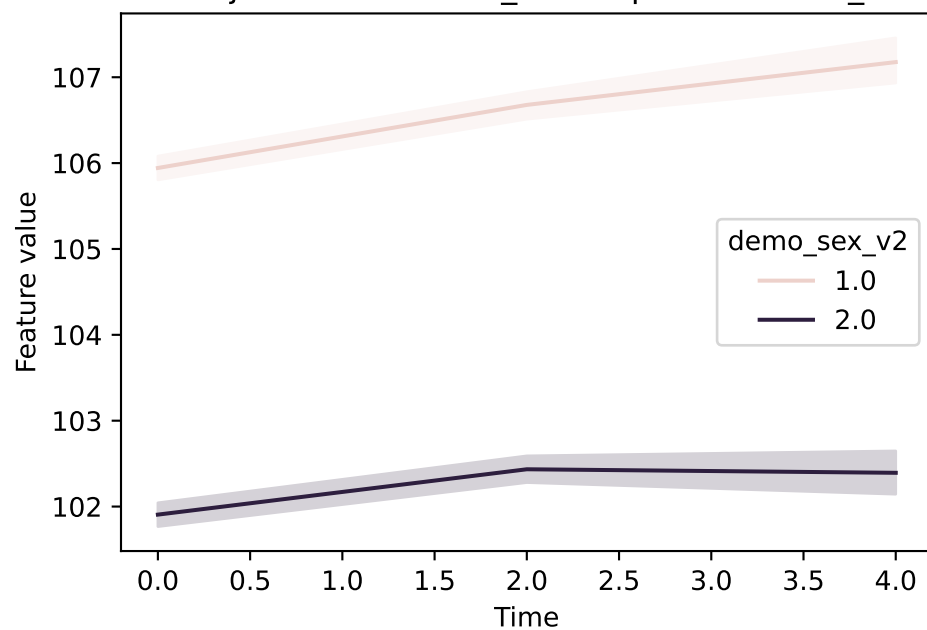

Tract: ProjectionBrainstem_CorticopontineTractL_Parietal

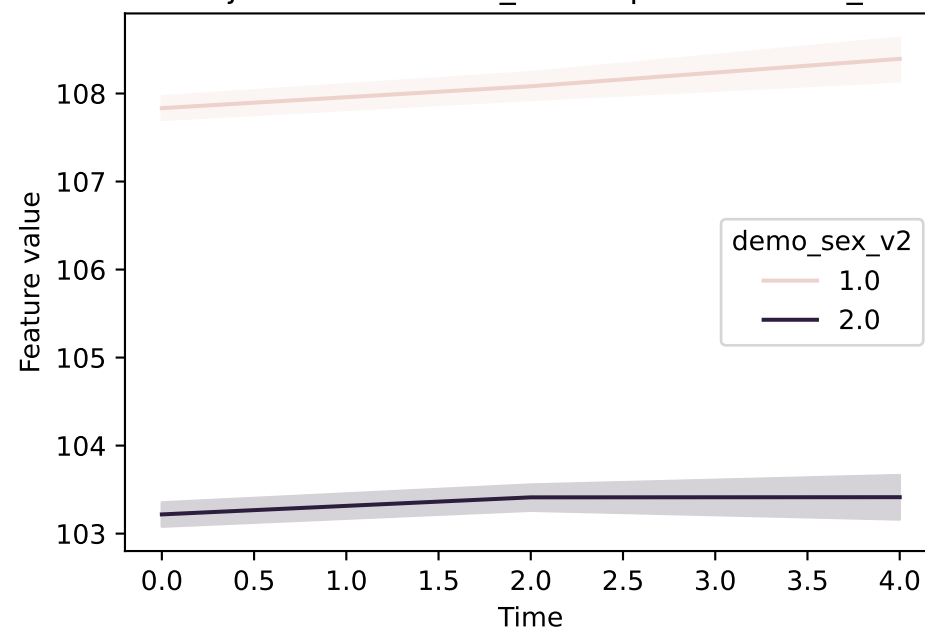

Tract: ProjectionBrainstem_CorticopontineTractL_Occipital

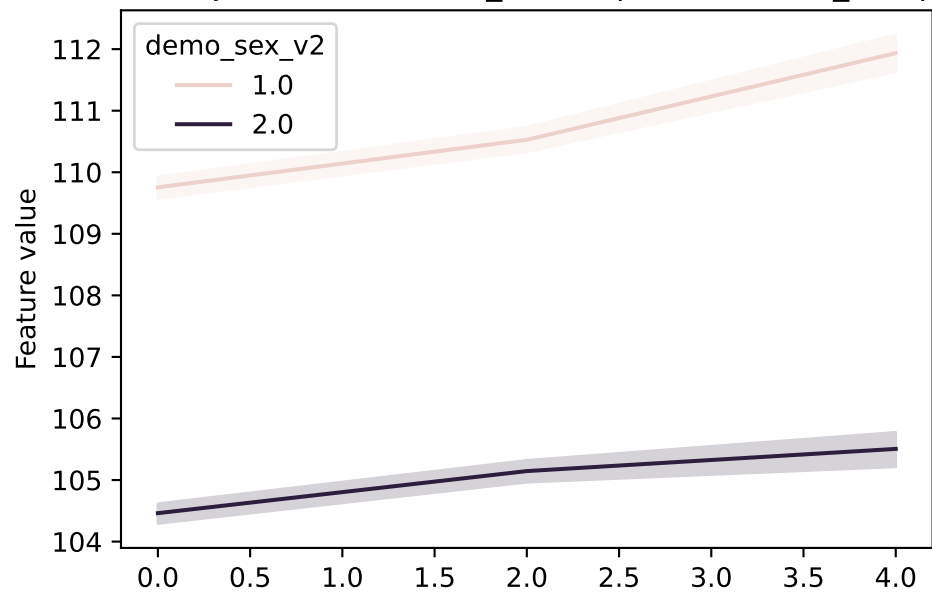

Tract: ProjectionBrainstem_CorticopontineTractR_Frontal

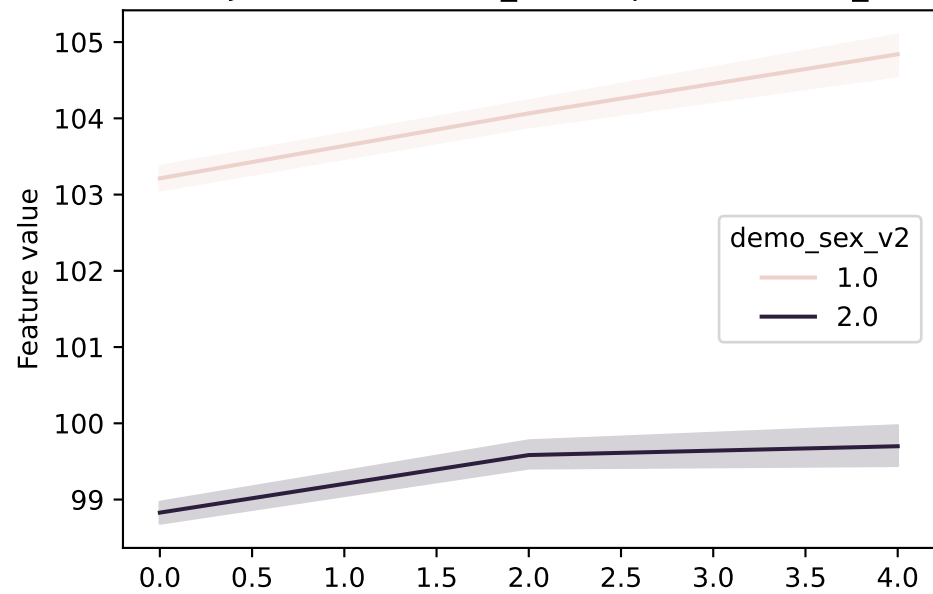

Tract: ProjectionBrainstem_CorticopontineTractR_Parietal

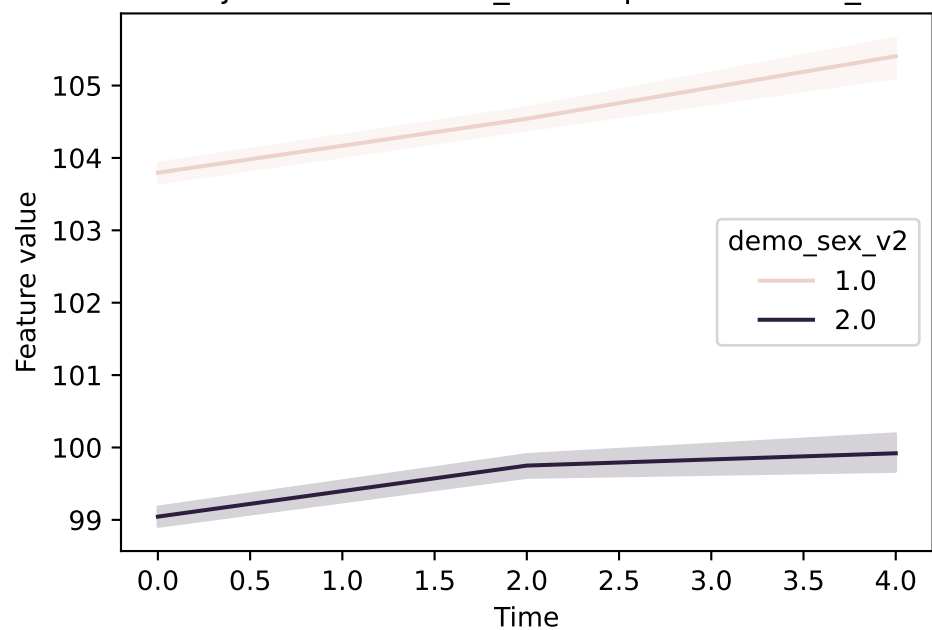

Tract: ProjectionBrainstem_CorticopontineTractR_Occipital

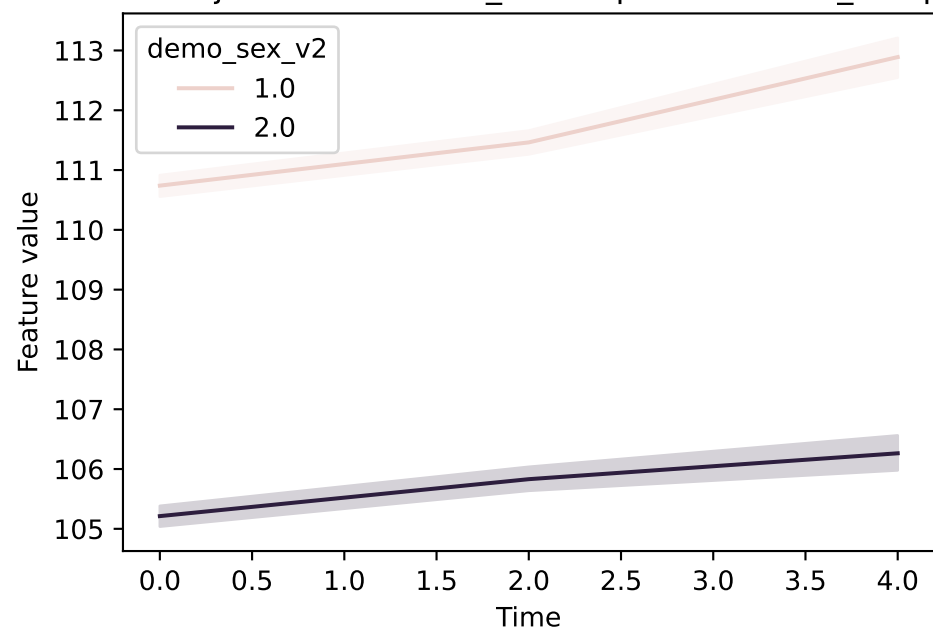

Tract: ProjectionBrainstem_MedialLemniscusL

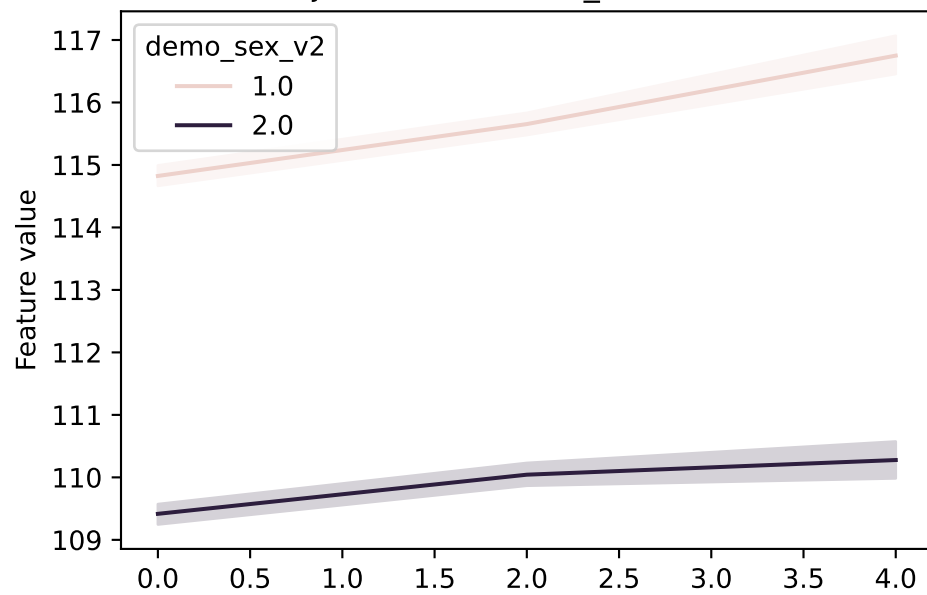

Tract: ProjectionBrainstem_MedialLemniscusR

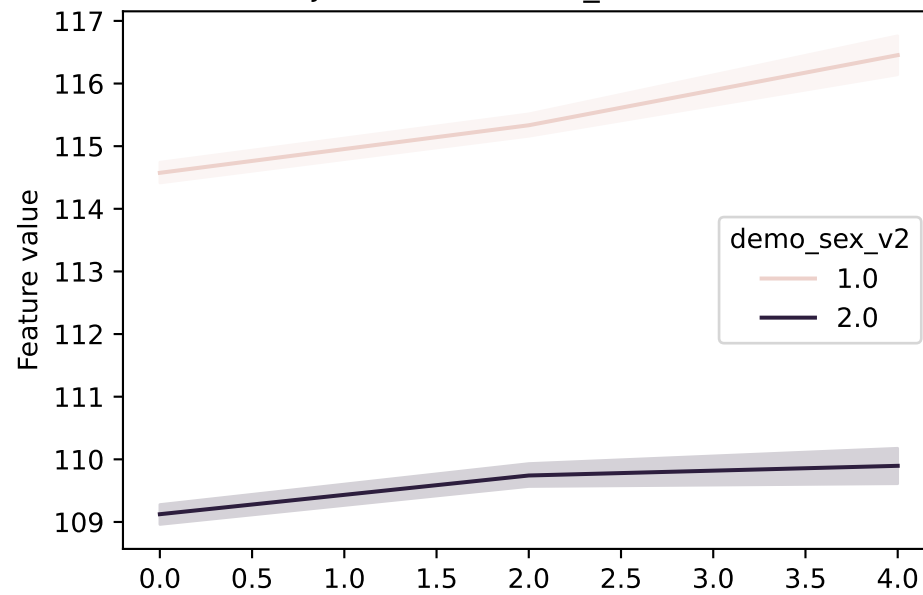

Tract: ProjectionBrainstem_DentatorubrothalamicTractL

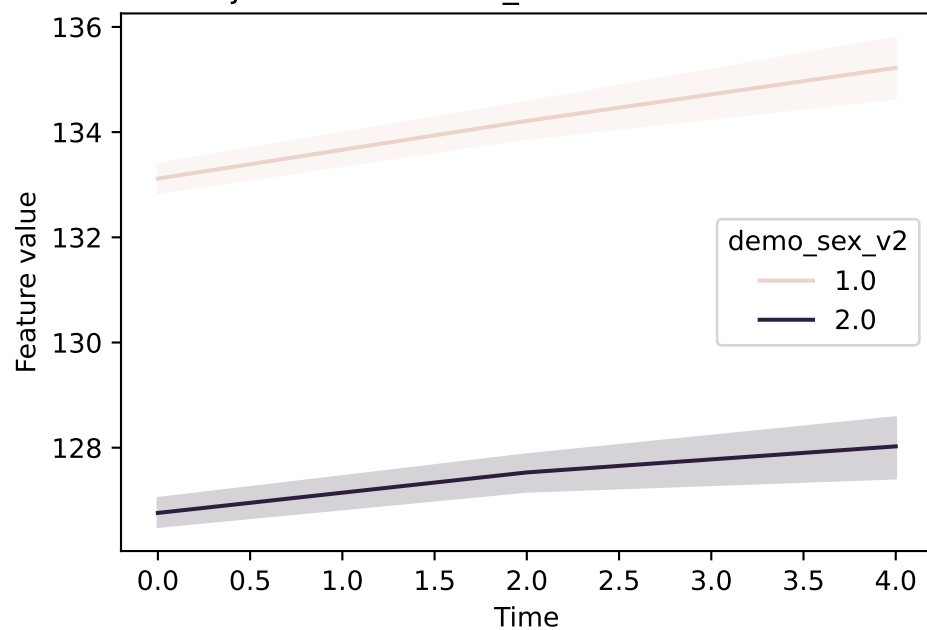

Tract: ProjectionBrainstem_DentatorubrothalamicTractR

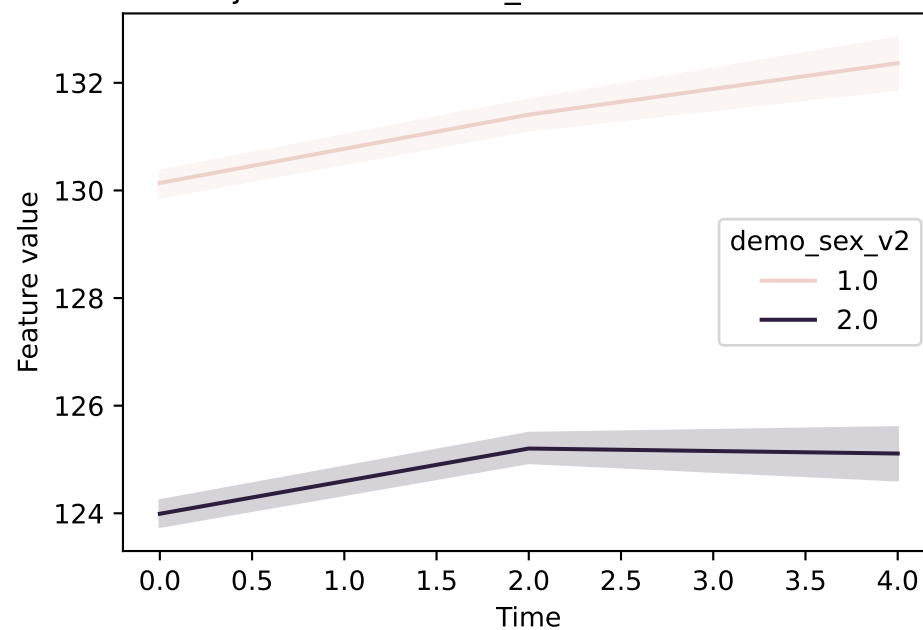

Tract: ProjectionBrainstem_NonDecussatingDentatorubrothalamicTractL

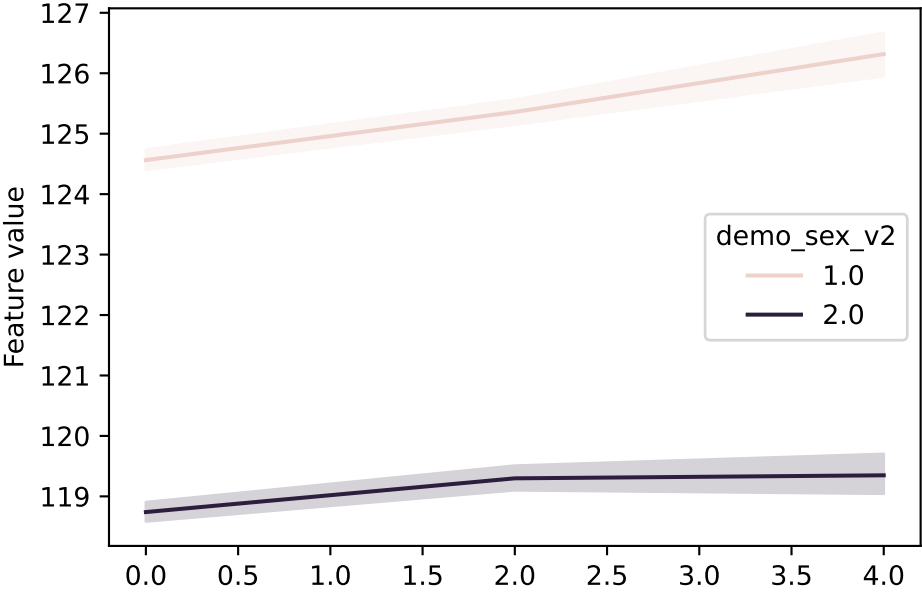

Tract: ProjectionBrainstem_NonDecussatingDentatorubrothalamicTractR

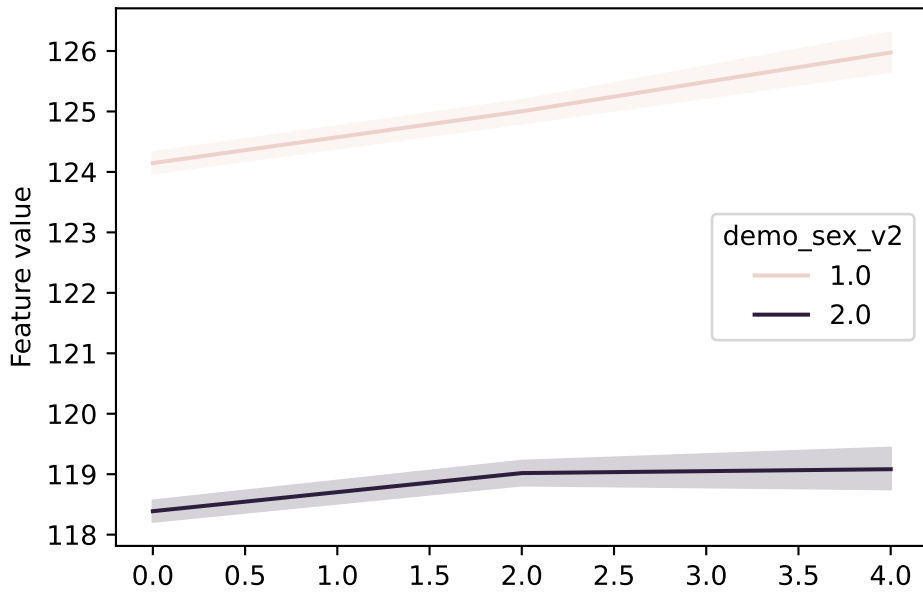

Tract: ProjectionBrainstem_ReticularTractL

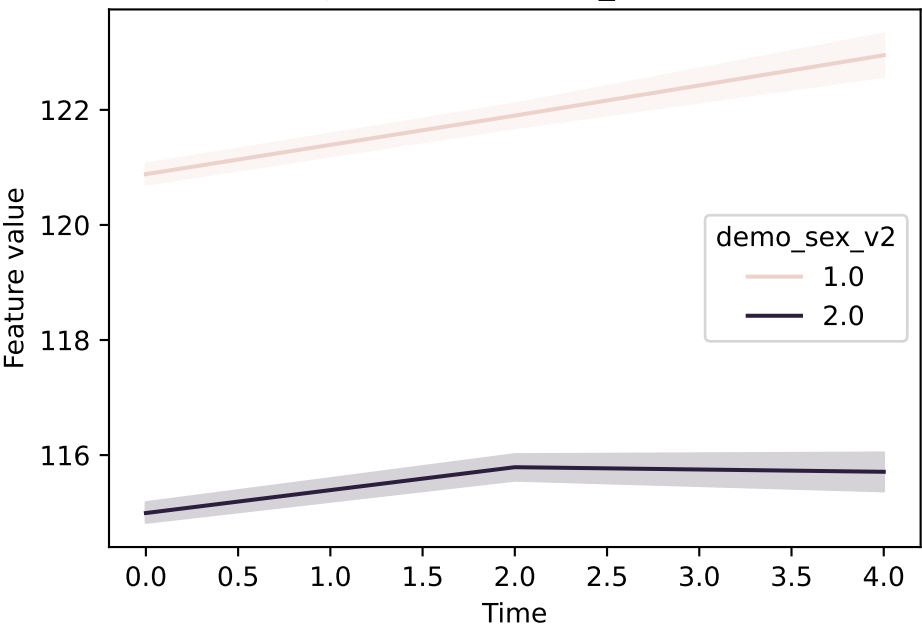

Tract: ProjectionBrainstem_ReticularTractR

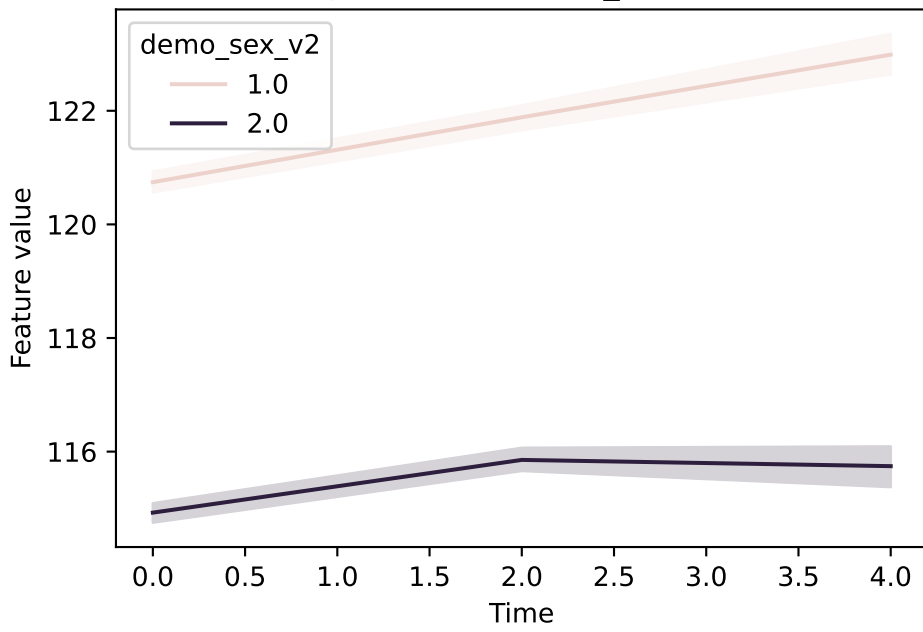

Tract: ProjectionBrainstem_MedialForebrainBundleL

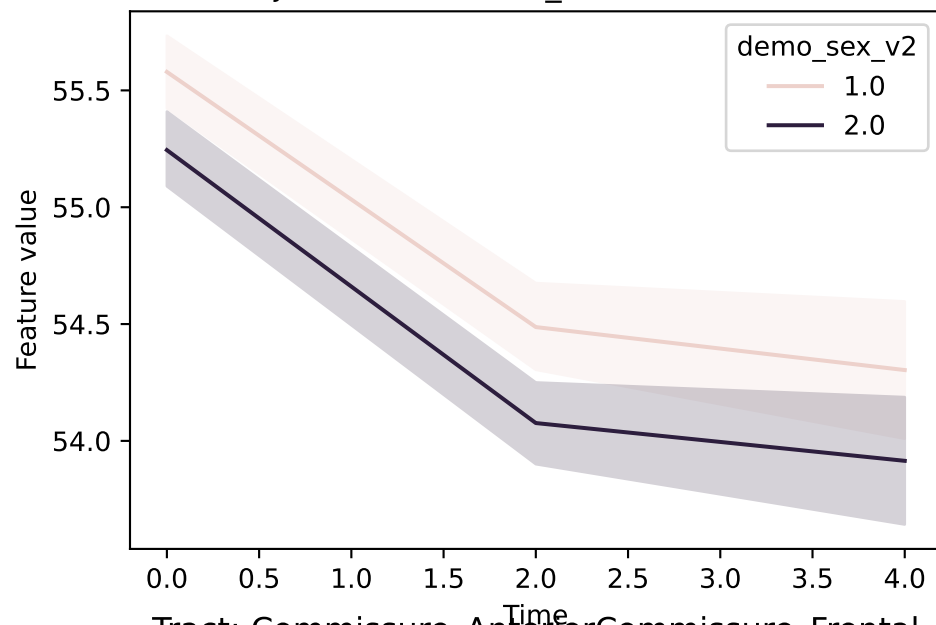

Tract: ProjectionBrainstem_MedialForebrainBundleR

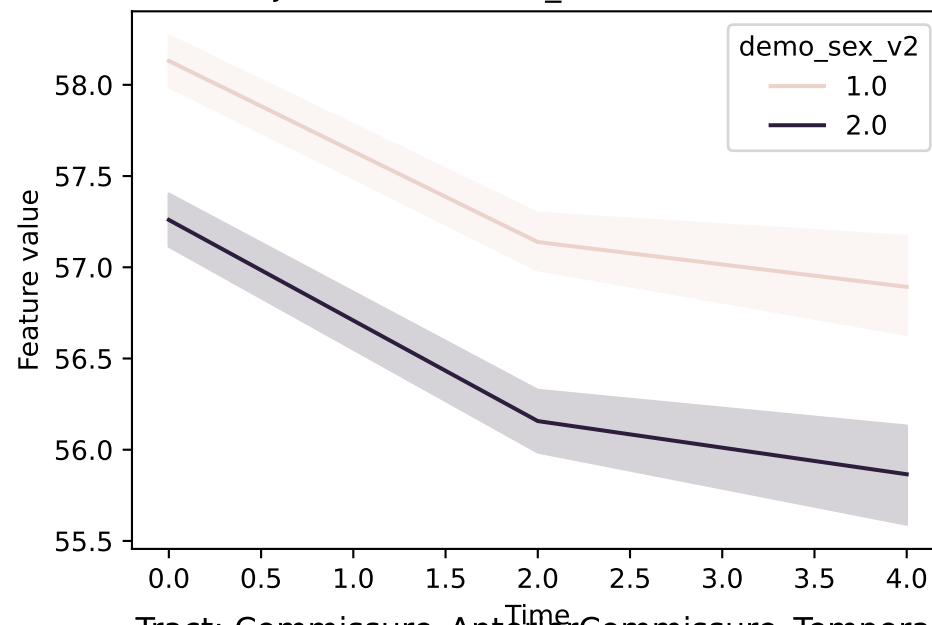

Tract: Commissure_AnteriorCommissure_Frontal

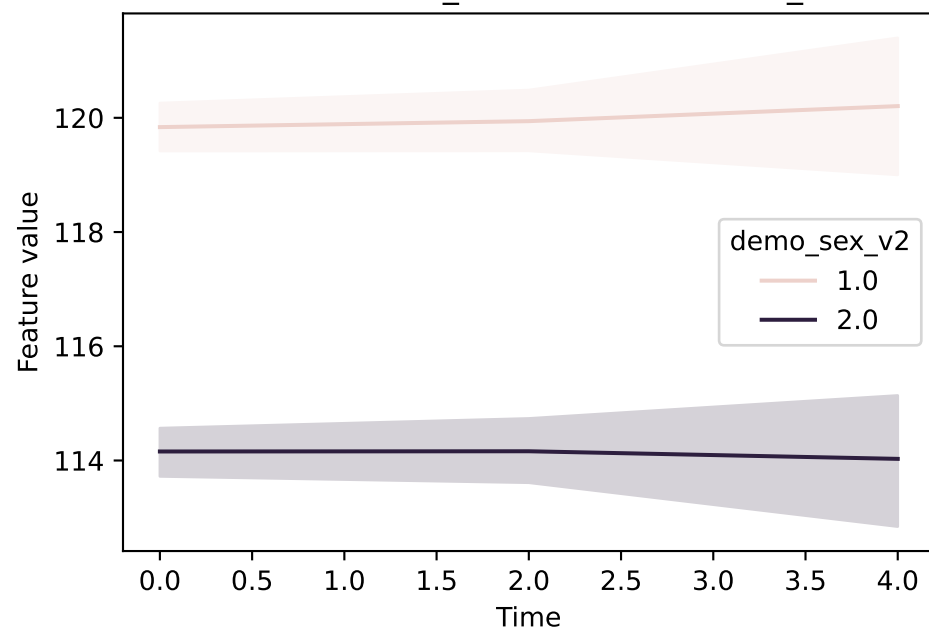

Tract: Commissure_AnteriorCommissure_Temporal

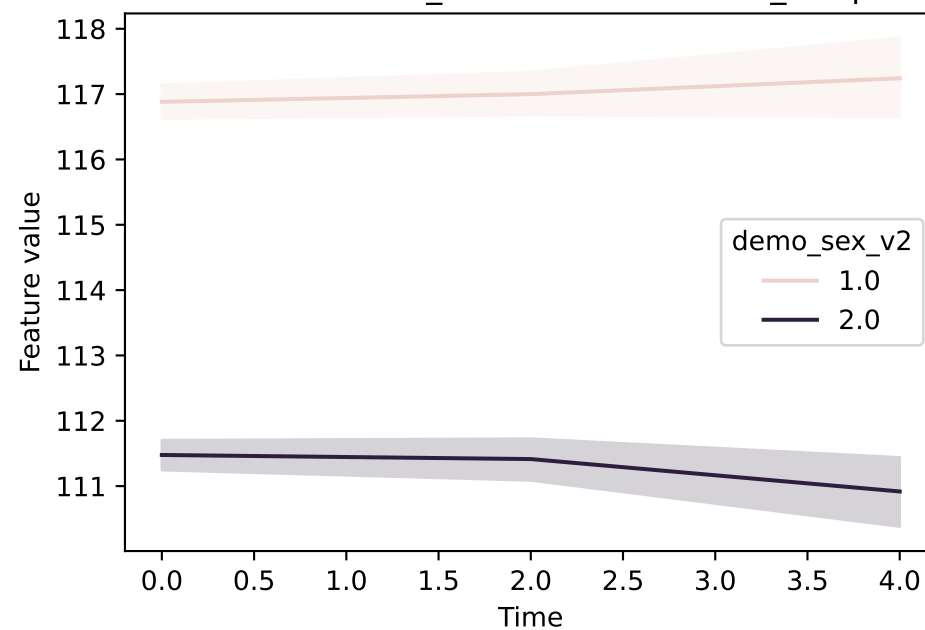

Tract: Commissure_AnteriorCommissure_Occipital

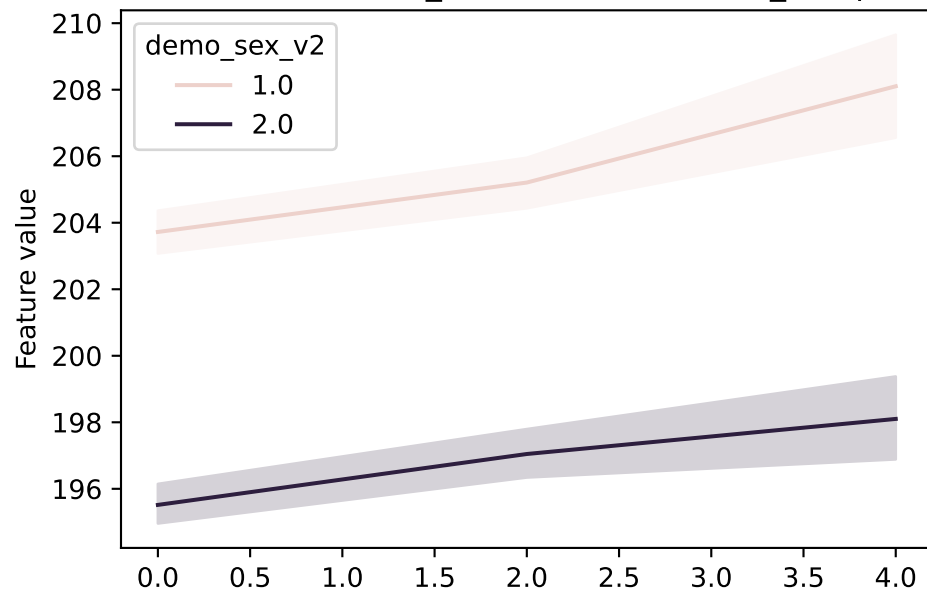

Tract: Commissure_CorpusCallosum_ForcepsMinor

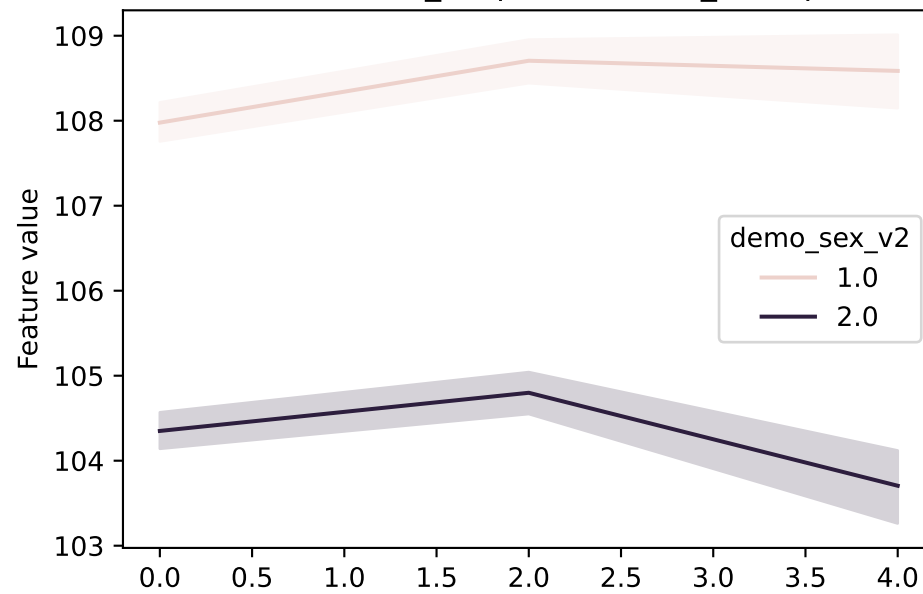

Tract: Commissure_CorpusCallosum_Body

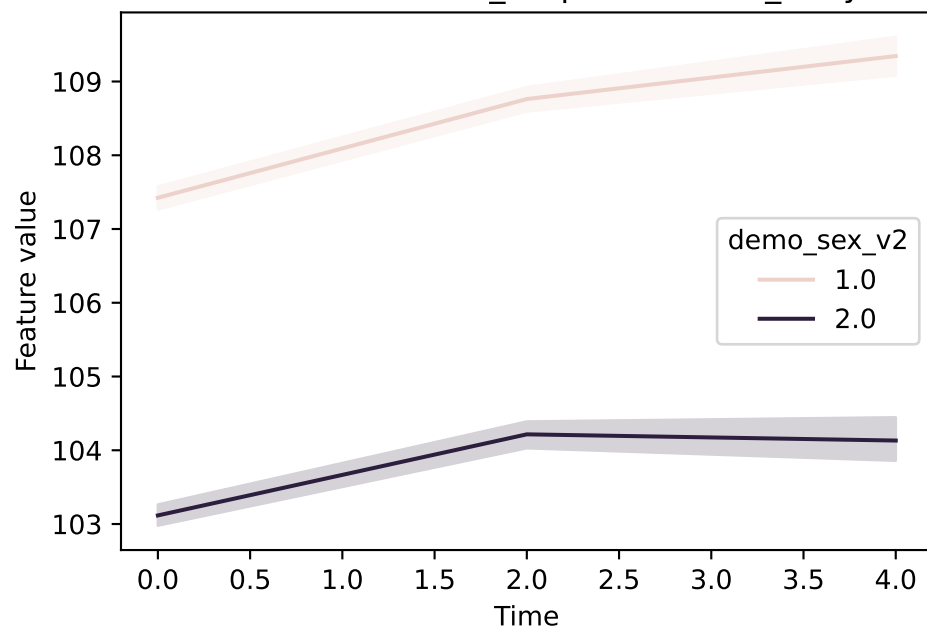

Tract: Commissure_CorpusCallosum_Tapetum

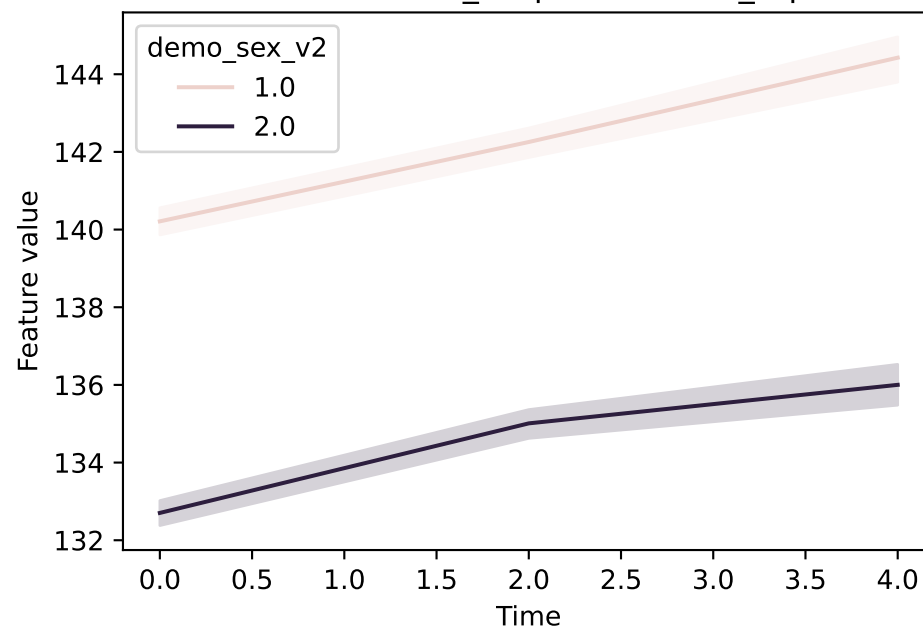

Tract: Commissure_CorpusCallosum_ForcepsMajor

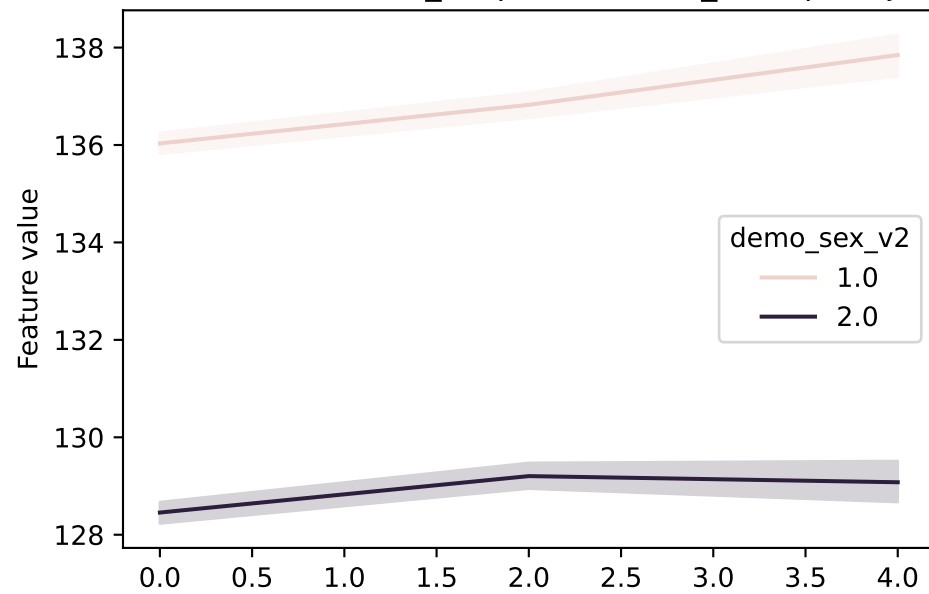

Tract: Cerebellum_CerebellumL

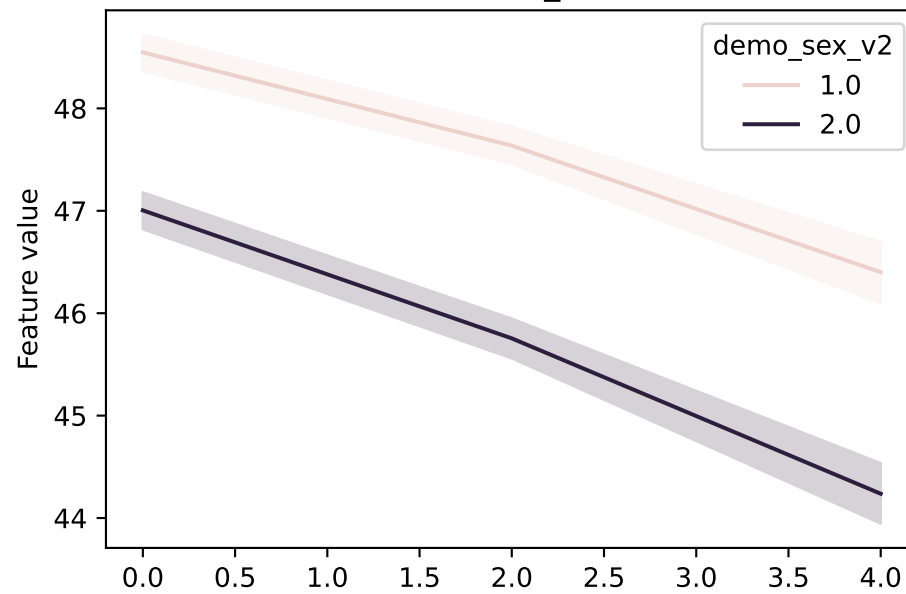

Tract: Cerebellum_CerebellumR

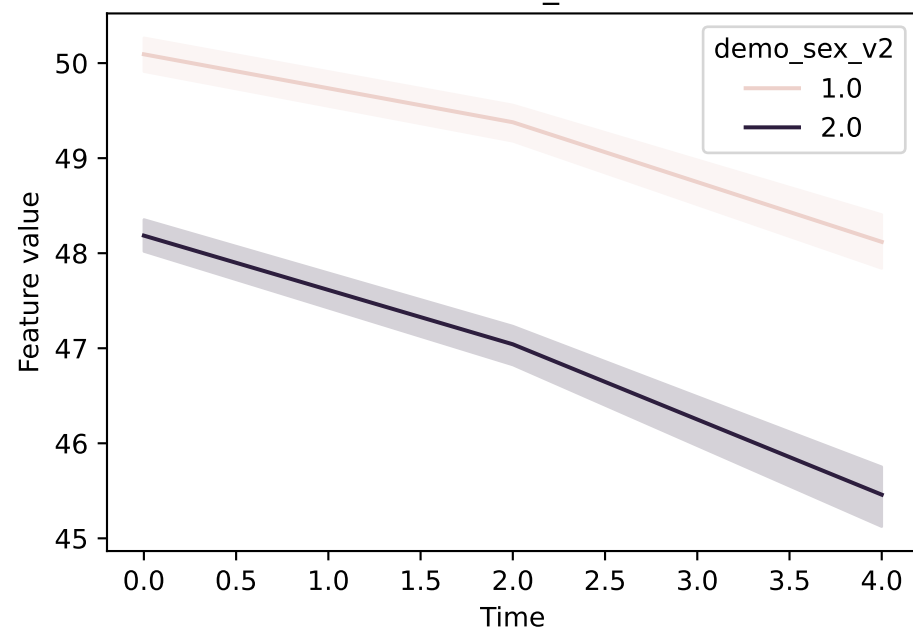

Tract: Cerebellum_InferiorCerebellarPeduncleL

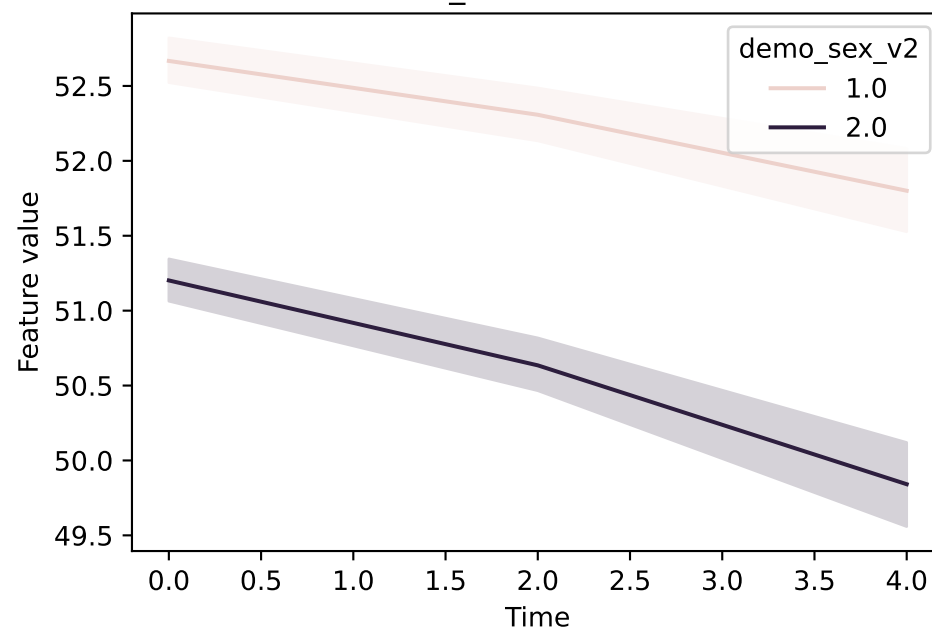

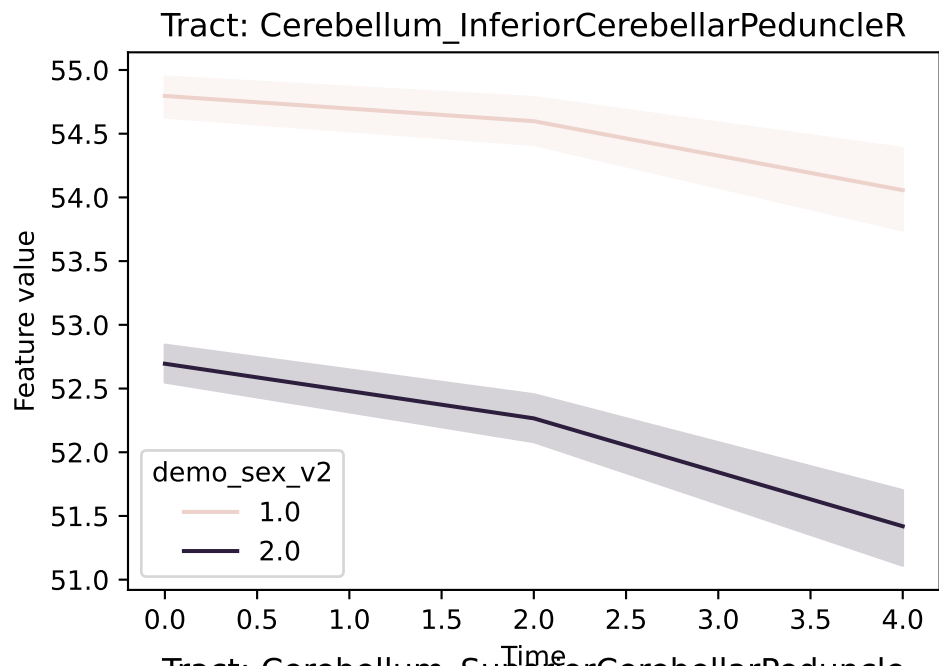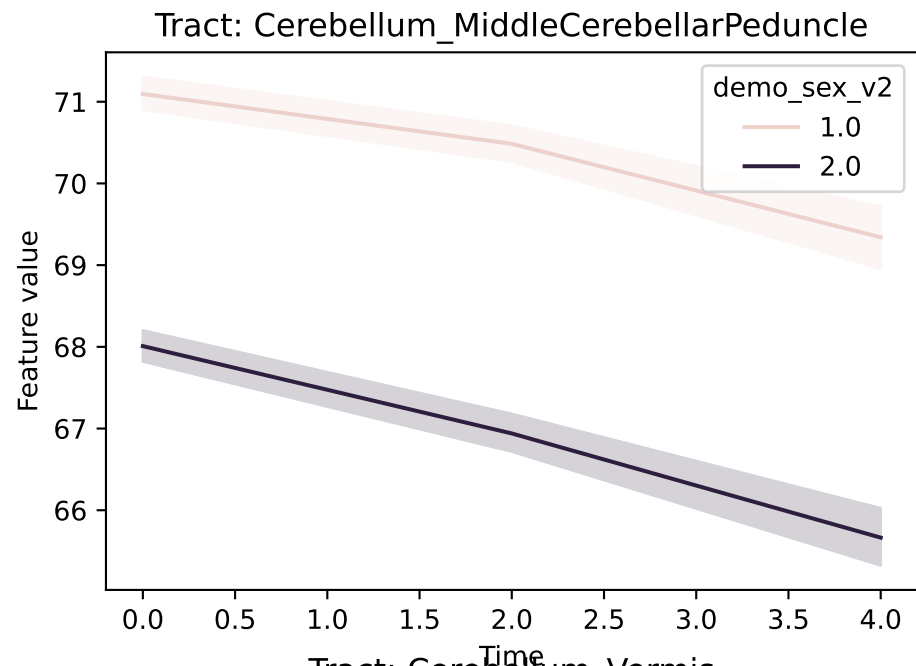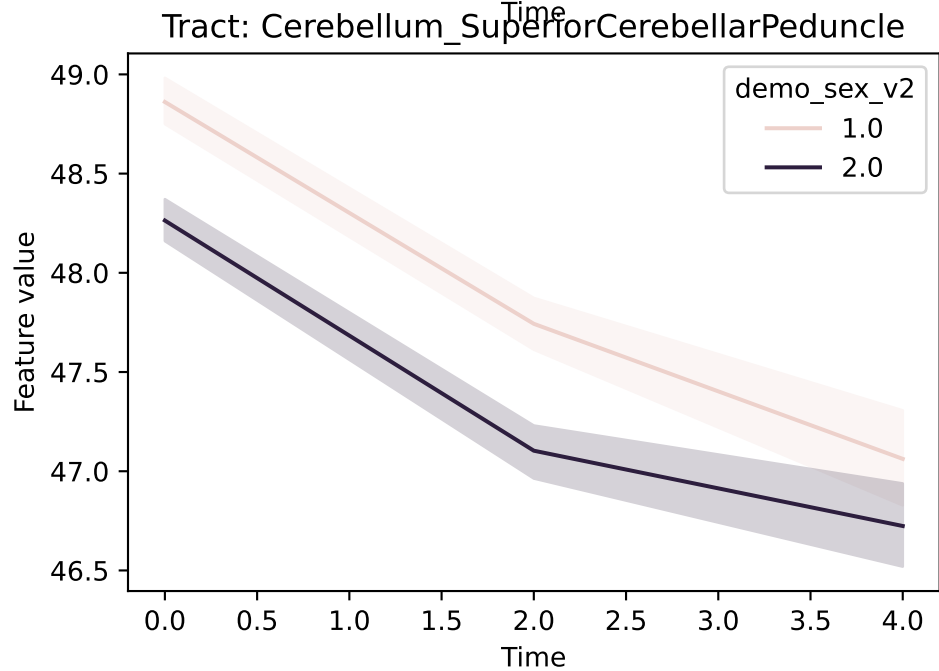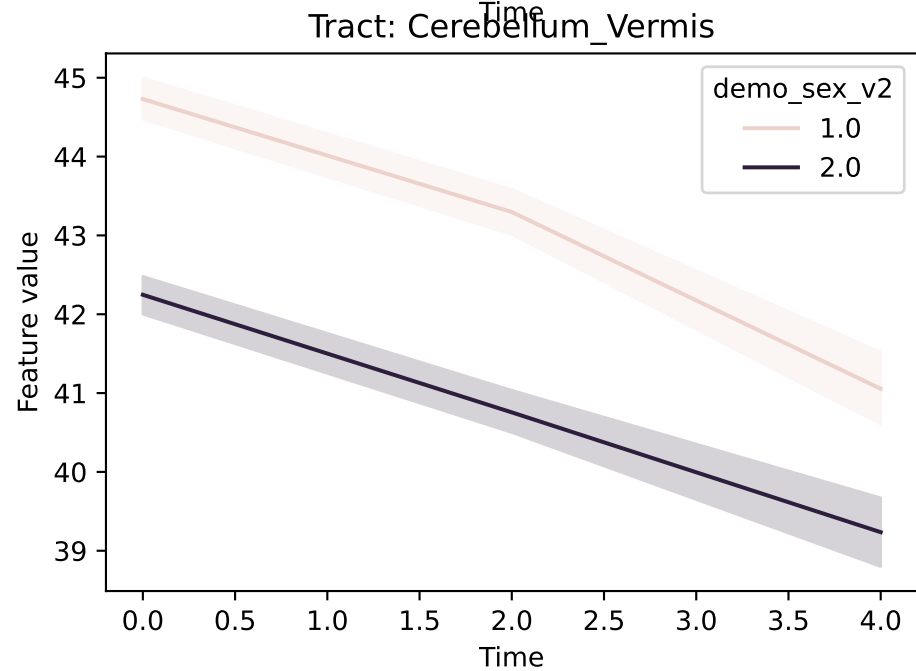

Tract: CranialNerve_CNIIL

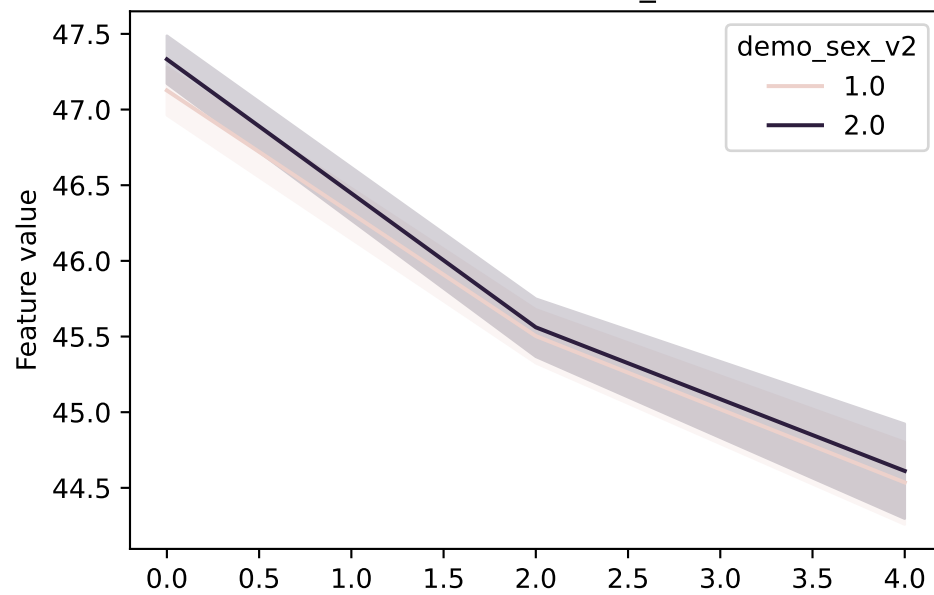

Tract: CranialNerve_CNIIR

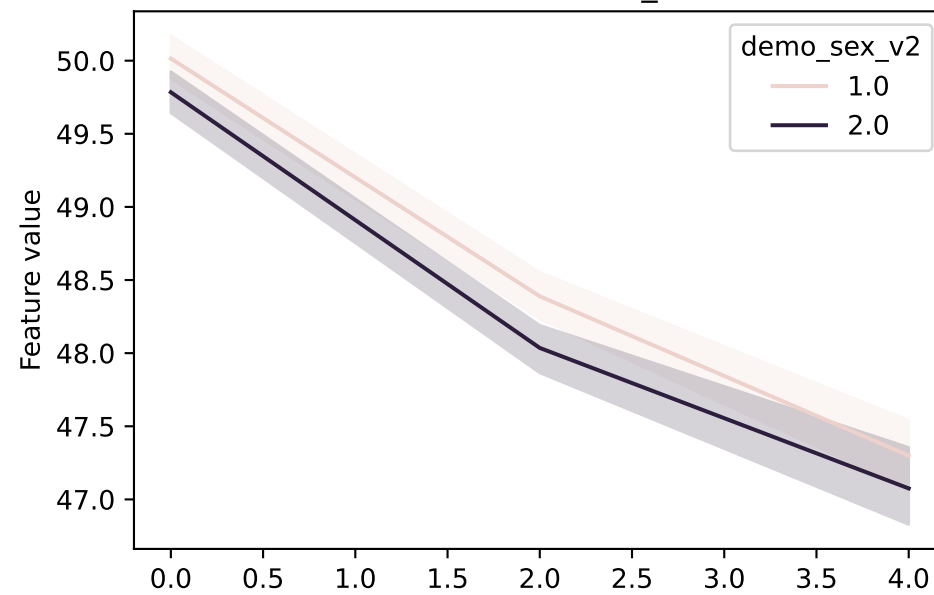

Tract: CranialNerve_CNIIL

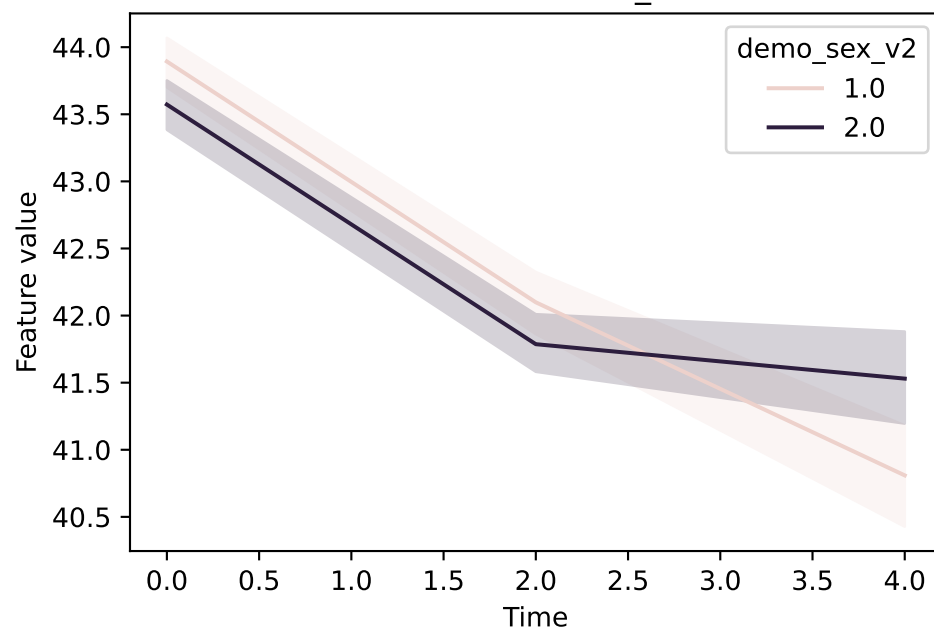

Tract: CranialNerve_CNIIR

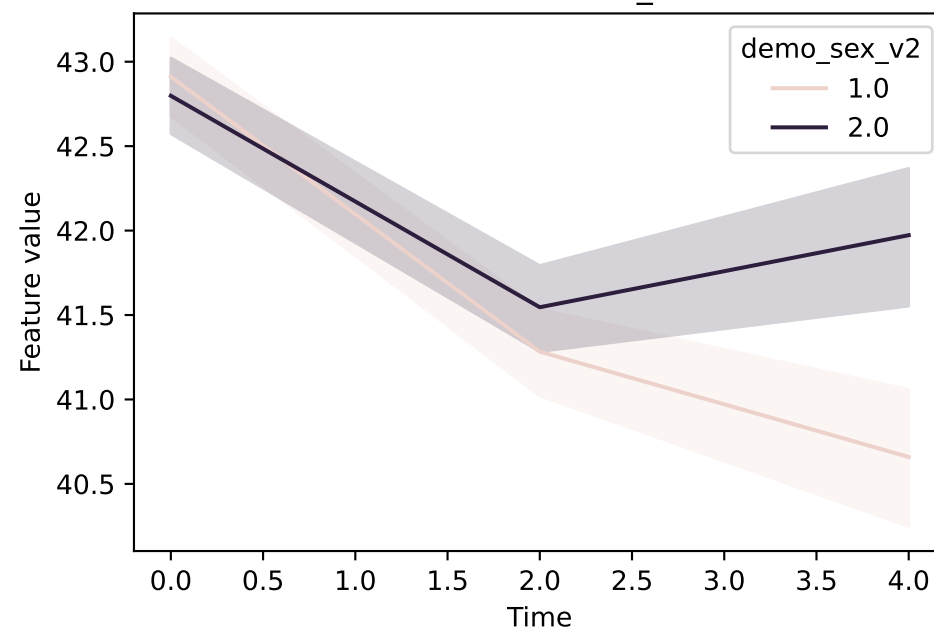

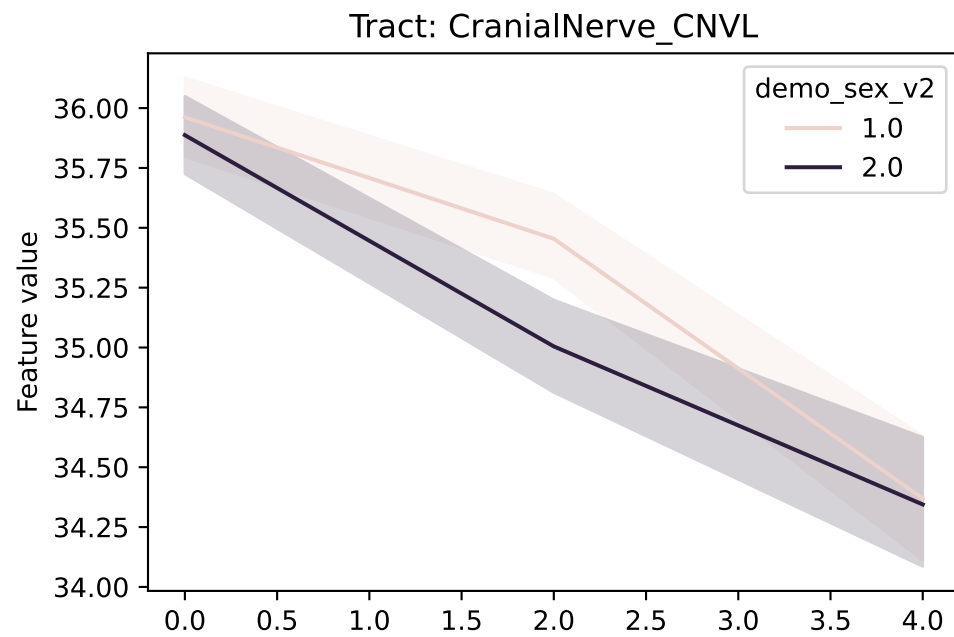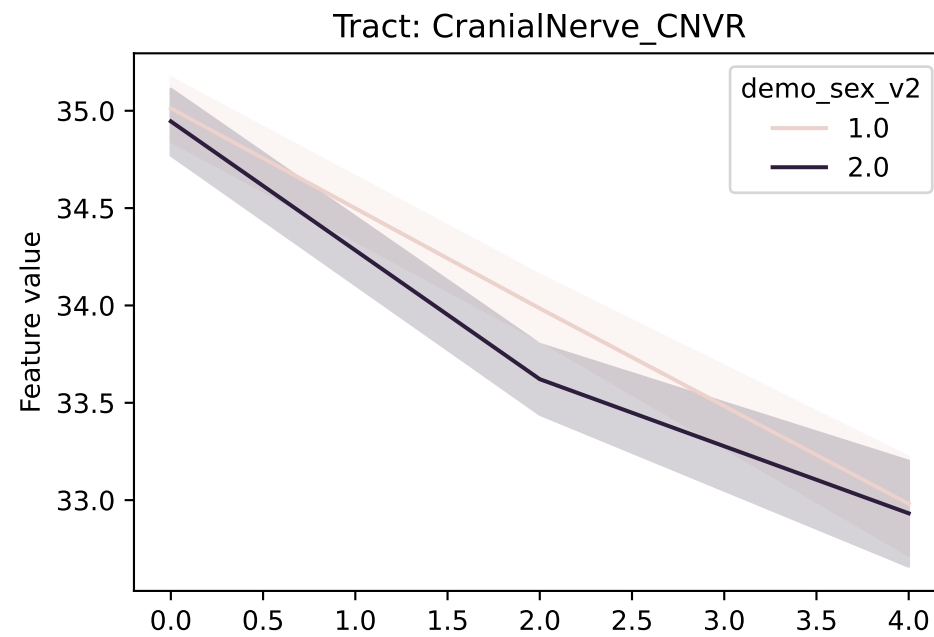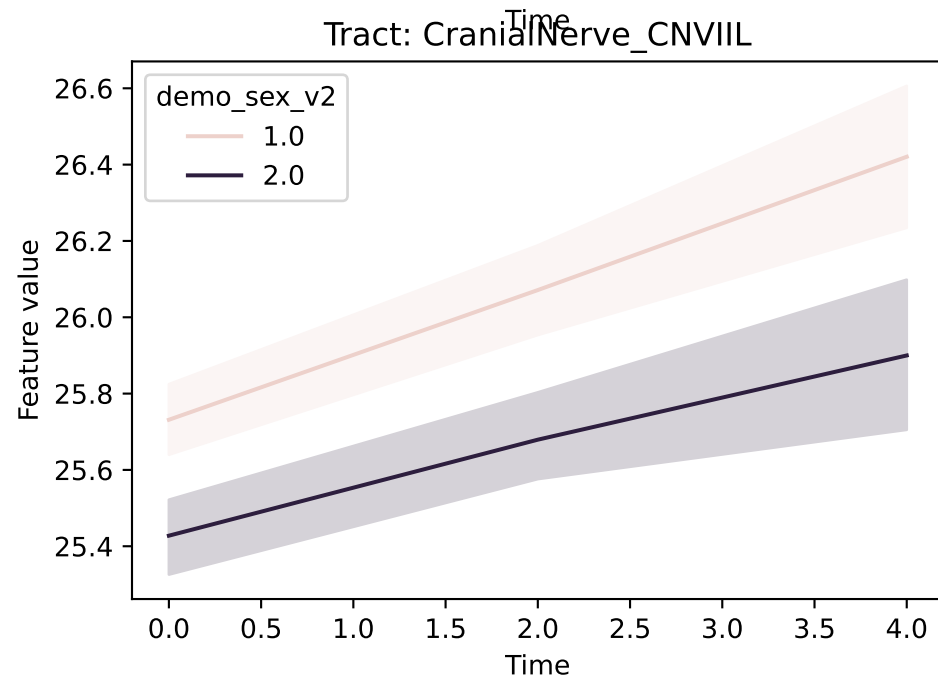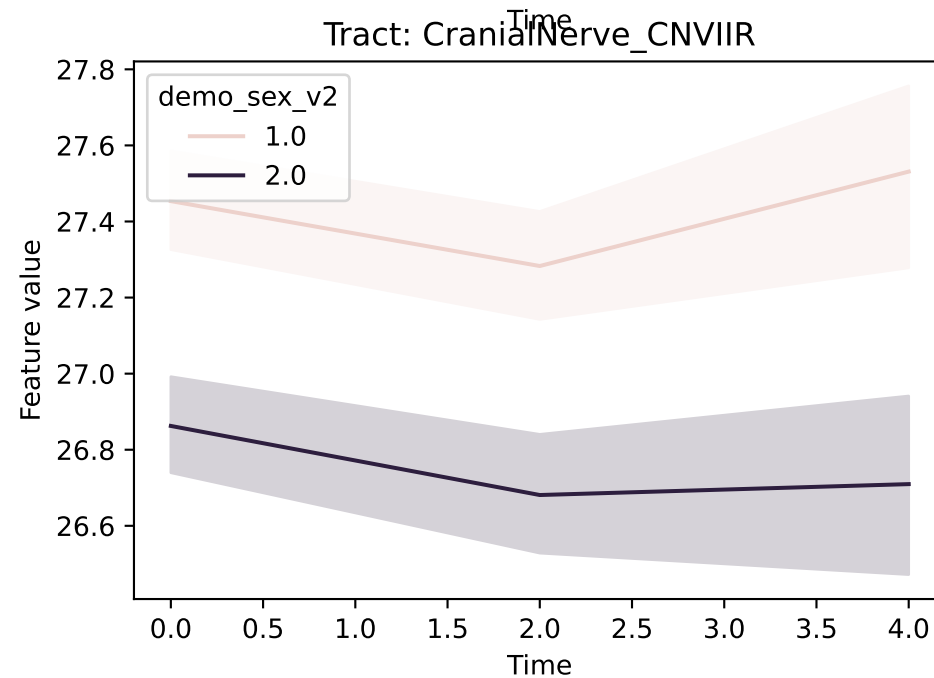

Tract: CranialNerve_CNVIIL

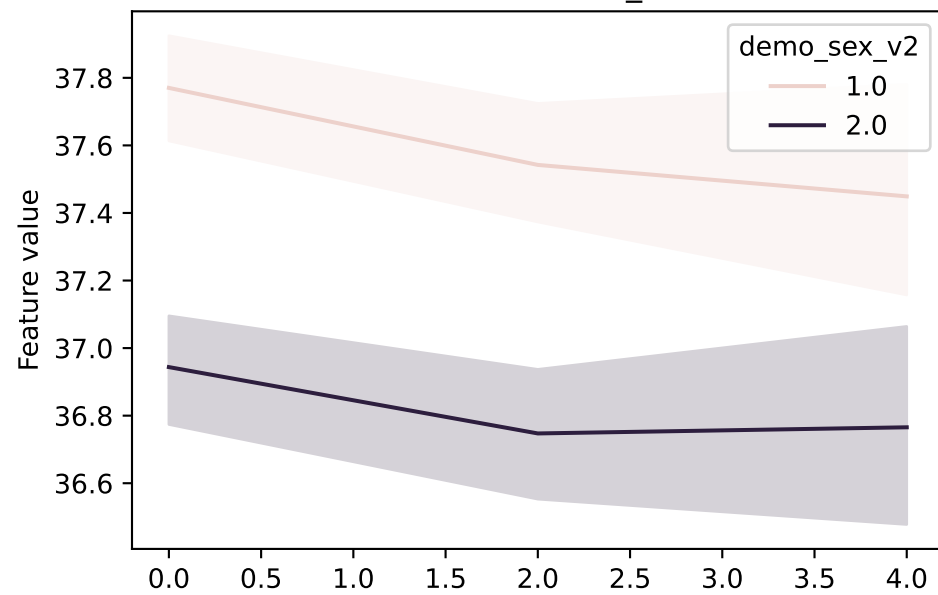

Tract: CranialNerve_CNVIIR

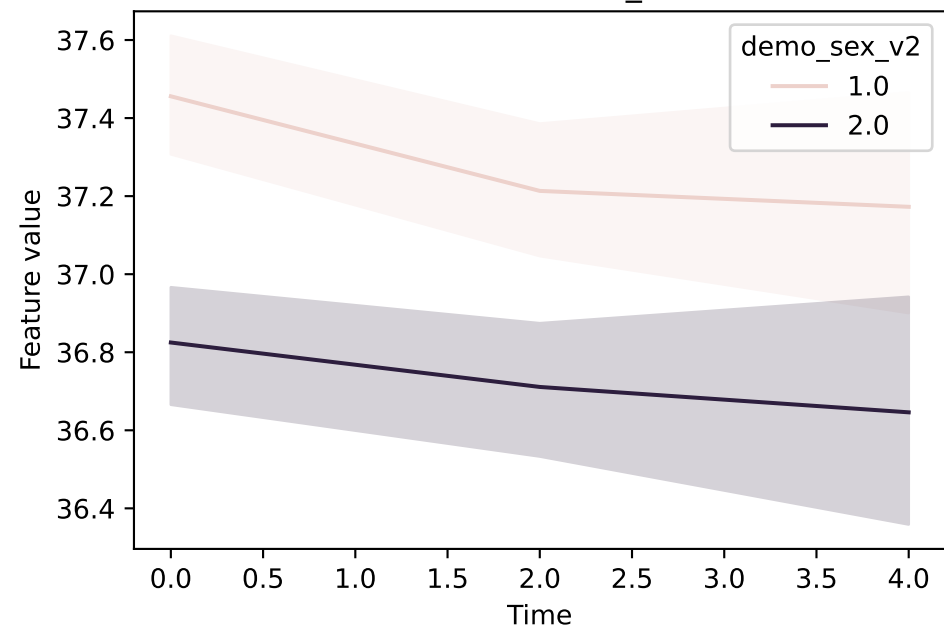

Tract: demo_sex_v2

