

Case Notes — Meena Subramaniam

Date: 22-Feb-2025 Ward: Ortho IP: IP/2025/2193

Pre-op Assessment:

Pt 62F, planned R-TKR
Diagnosis: Severe OA Right Knee Grade IV
H/o bilateral knee pain > 2 years
Failed: Physiotherapy, Steroid injections x3
X-ray: Complete joint space loss, osteophytes
Pre-op bloods: Acceptable for surgery
Anaesthesia: Spinal planned
Consent taken — patient understanding good

Intra-op Note:

Position: Supine, tourniquet applied
Approach: Midline incision 15cm
Triathlon cemented implant (Stryker) used
EBL: approx 350mL, 1 unit PRBC transfused
Drain placed — Jackson Pratt
Closure: Vicryl + staples

Post-op Days 1-3:

Pain: Controlled on Tramadol + Celecoxib
Physio: CPM started Day 1
Drain output: 180mL, removed Day 2
Knee bend: 0-60 degrees at discharge

Discharge (28-Feb-2025):

Ambulating with walker, pain acceptable
Staples to be removed Day 12
DVT prophylaxis: Enoxaparin x 10 days



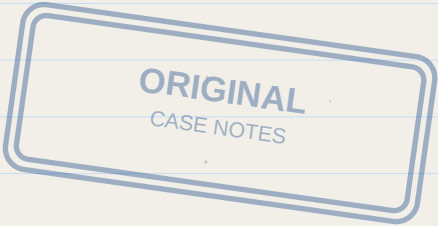

Dr Anil Kumar Hegde
MBBS, MS (Ortho), DNB
Date: 28-Feb-2025