

Central Venous  
Insufficiency

Non-Immune  
Hydrops  
Fetalis

Intrauterine  
Demise

Potential  
CLE

Fear  
of CLE

Immediate  
Resection

Lung  
Collapse

Gas on  
the Fire

Pulmonary  
Hypoplasia

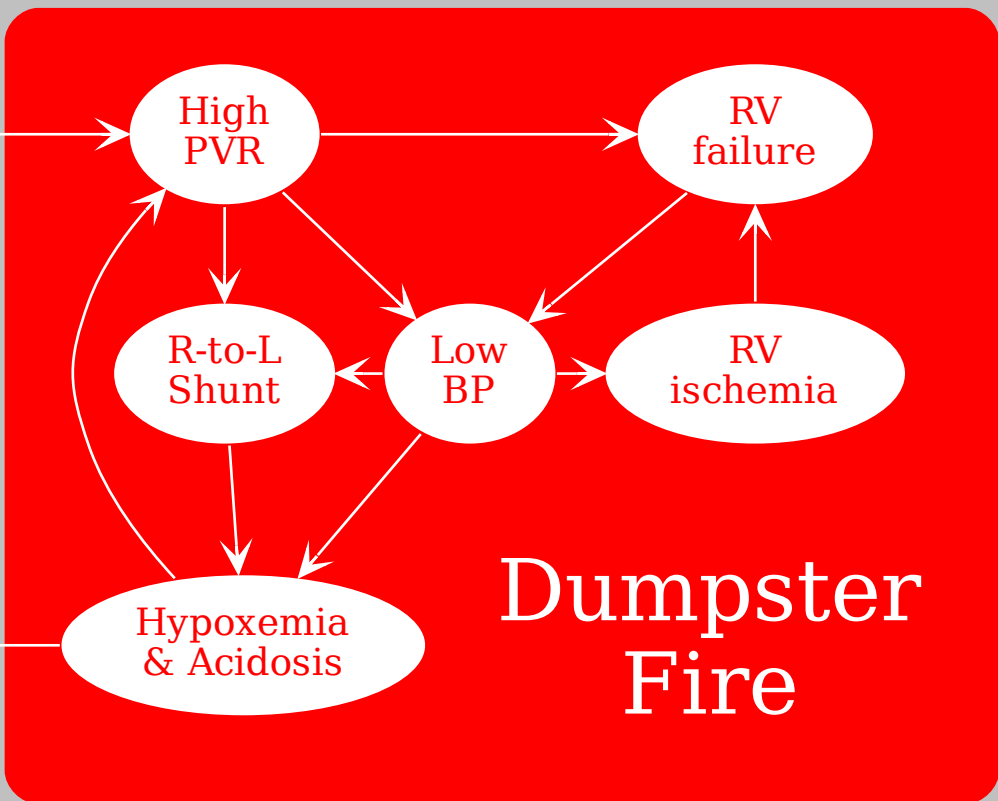

Postnatal  
Demise