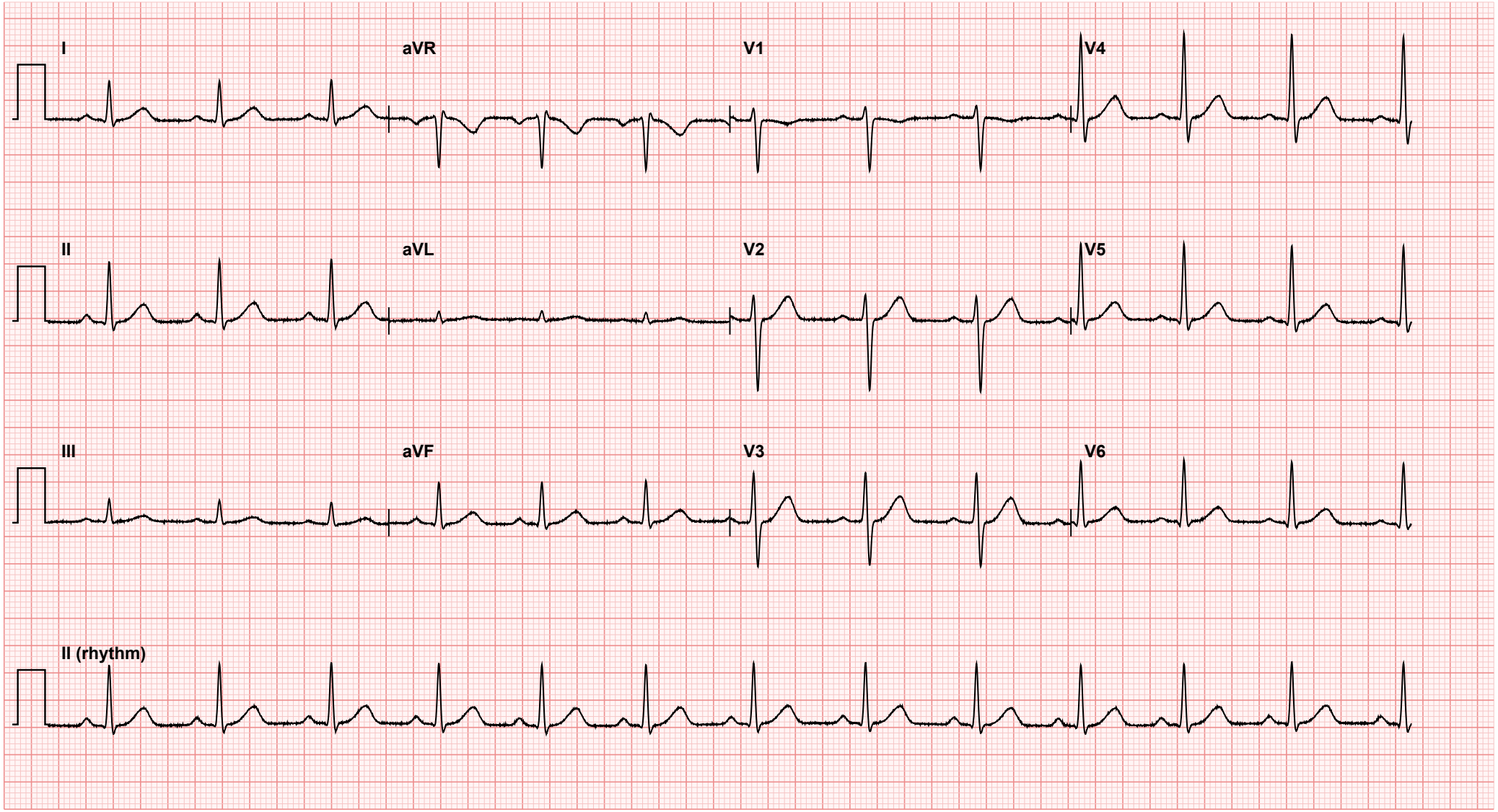
AHMAD FAIZ BIN RAHMAN
IC 010203-14-1234
25 Y / Male · 172 cm · 68 kg
Recorded 05/10/2026 09:24
Requested by Dr. Sarah Jenkins (Cardiology)

Vent. rate	**76 bpm**
PR interval	**156 ms**
QRS duration	**92 ms**
QT / QTc (Bazett)	**380 / 427 ms**
P-R-T axes	**54 49 42**

Interpretation
Sinus rhythm, normal axis.
Normal intervals. No LVH by voltage criteria.
No acute ST-segment or T-wave changes.
Normal ECG.
Indication: hypertension review, type 2 diabetes.



25 mm/s 10 mm/mV Filter 0.05–150 Hz 50 Hz notch

Sample ECG generated for the NFC MediCard demo. Not a real person's recording.