

Brain MRI Segmentation Volume Report

Axial - T1w

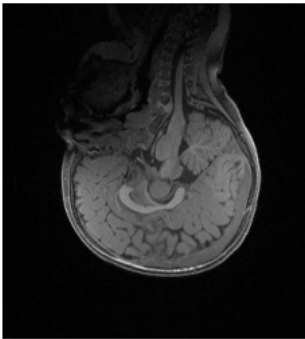

Sagittal - T1w

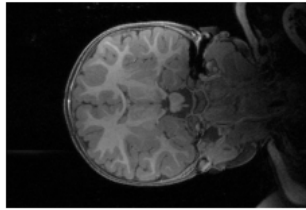

Coronal - T1w

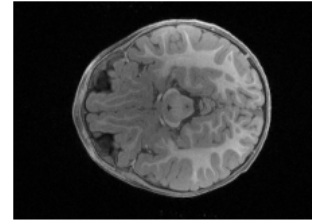

Axial - Segmentation

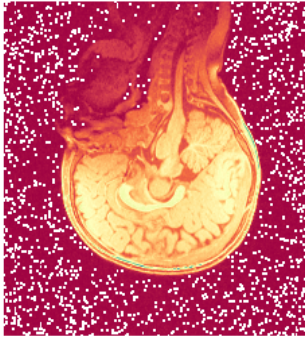

Sagittal - Segmentation

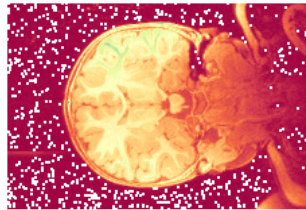

Coronal - Segmentation

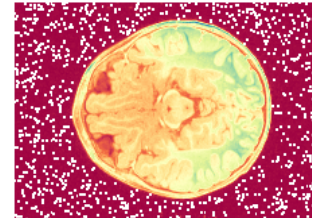

Patient Name: p2

Sex: -

Date of Birth: 2023-06-01

Age at Scan: 15 months

Region	Total Volume (mL)	Right Volume (mL)	Left Volume (mL)
Frontal Lobe	193.6	97	96.5
Parietal Lobe	143.3	72.5	70.7
Temporal Lobe	123	60.6	62.4
Occipital Lobe	61.4	30.1	31.2
Cingulate Cortex	15.4	6.7	8.7
Insula	12	6.3	5.7
Cerebral White Matter	268.8	130.7	132.2
Cerebellum	102.7	50.2	52.5
Lateral Ventricle	8.6	4.1	4.4
Corpus Callosum	5.9	N/A	N/A
Lentiform Nucleus	11.9	5.7	6.1
Caudate	6.4	3.2	3.2

Thalamus	15.3	7.6	7.7
Hippocampus	5.2	2.6	2.6
Amygdala	2.5	1.3	1.2