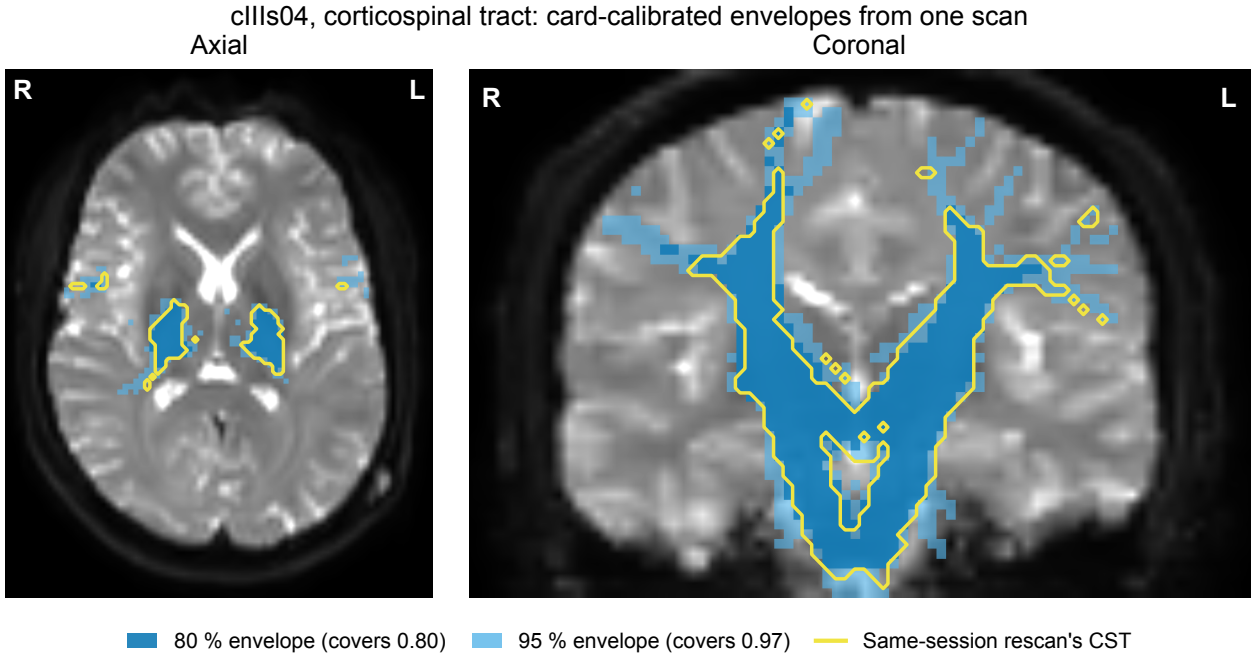

cIIIs04, corticospinal tract: card-calibrated envelopes from one scan
Axial
Coronal
R
L
R
L
80 % envelope (covers 0.80)
95 % envelope (covers 0.97)
Same-session rescan's CST