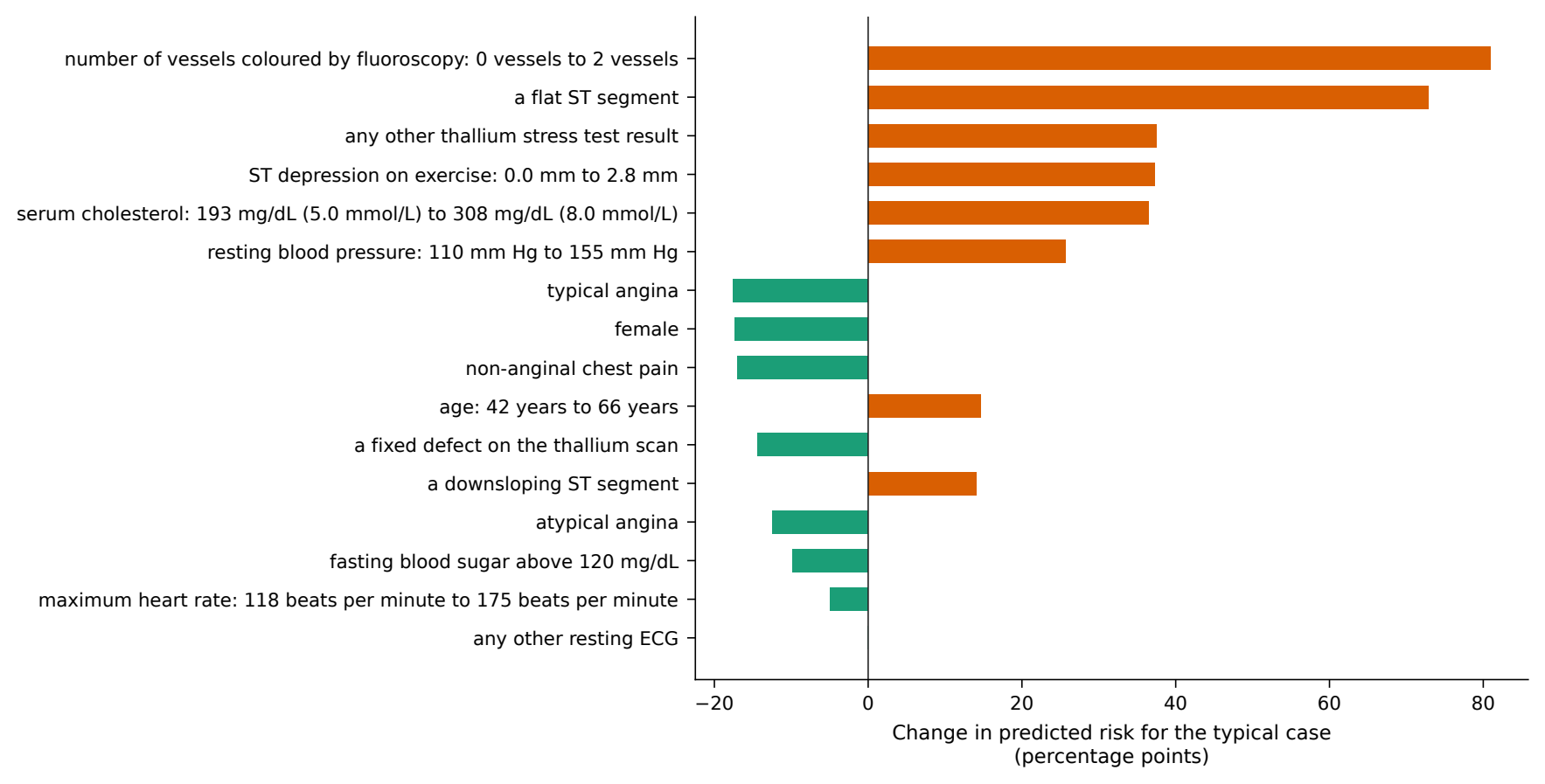
number of vessels coloured by fluoroscopy: 0 vessels to 2 vessels
a flat ST segment
any other thallium stress test result
ST depression on exercise: 0.0 mm to 2.8 mm
serum cholesterol: 193 mg/dL (5.0 mmol/L) to 308 mg/dL (8.0 mmol/L)
resting blood pressure: 110 mm Hg to 155 mm Hg
typical angina
female
non-anginal chest pain
age: 42 years to 66 years
a fixed defect on the thallium scan
a downsloping ST segment
atypical angina
fasting blood sugar above 120 mg/dL
maximum heart rate: 118 beats per minute to 175 beats per minute
any other resting ECG
−20
0
20
40
60
80
Change in predicted risk for the typical case
(percentage points)