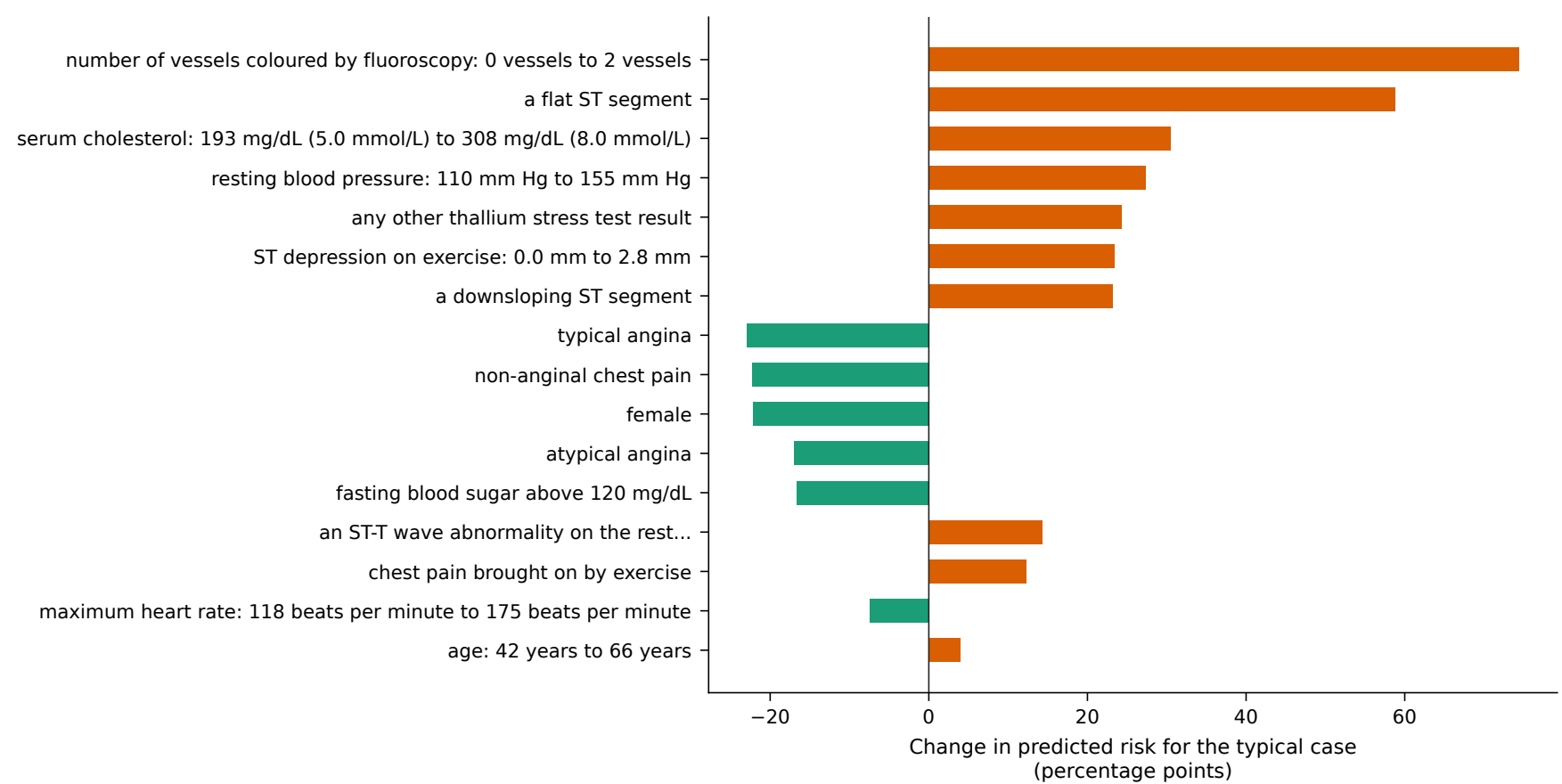
number of vessels coloured by fluoroscopy: 0 vessels to 2 vessels
a flat ST segment
serum cholesterol: 193 mg/dL (5.0 mmol/L) to 308 mg/dL (8.0 mmol/L)
resting blood pressure: 110 mm Hg to 155 mm Hg
any other thallium stress test result
ST depression on exercise: 0.0 mm to 2.8 mm
a downsloping ST segment
typical angina
non-anginal chest pain
female
atypical angina
fasting blood sugar above 120 mg/dL
an ST-T wave abnormality on the rest...
chest pain brought on by exercise
maximum heart rate: 118 beats per minute to 175 beats per minute
age: 42 years to 66 years
−20
0
20
40
60
Change in predicted risk for the typical case
(percentage points)