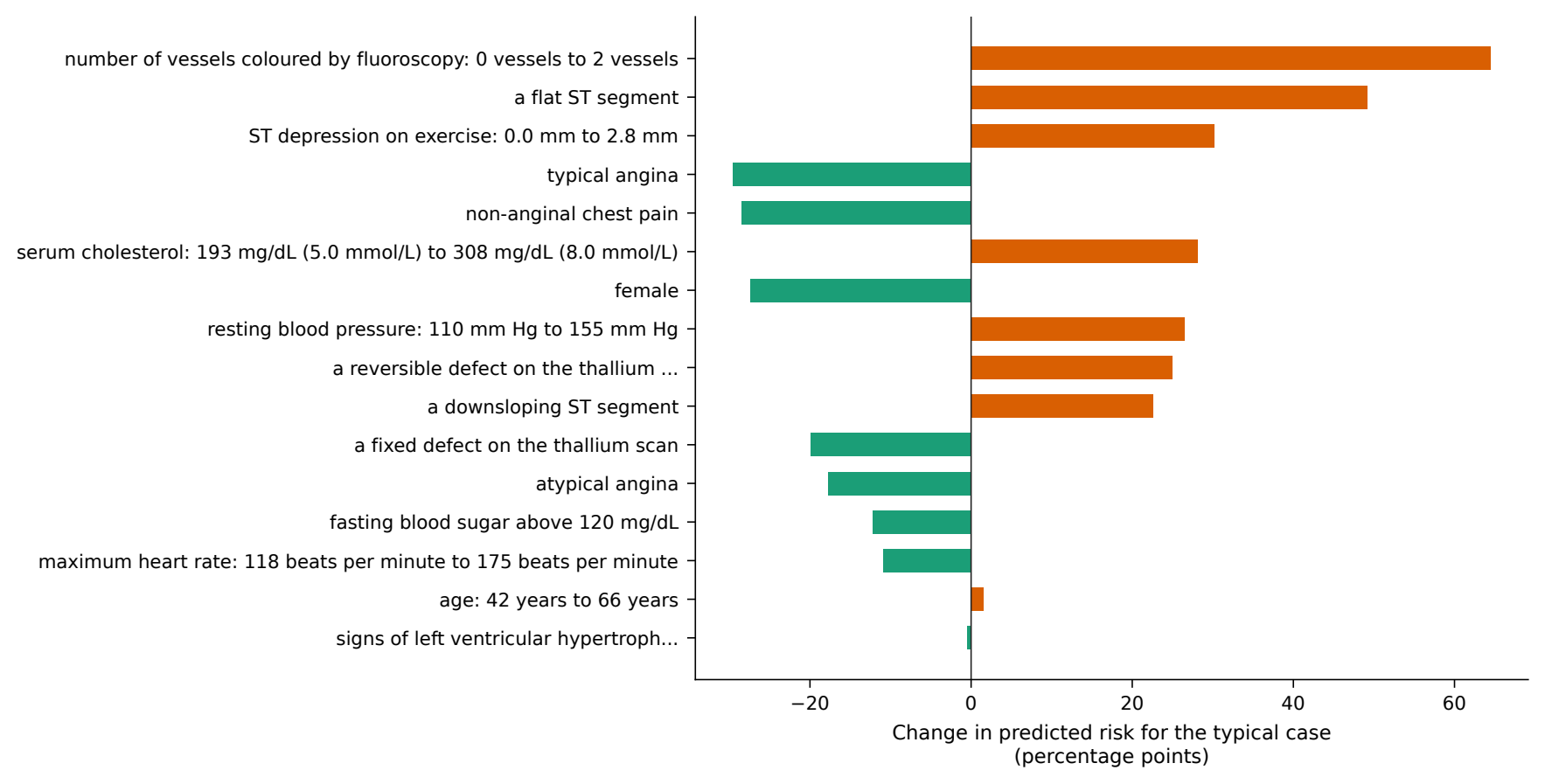
number of vessels coloured by fluoroscopy: 0 vessels to 2 vessels
a flat ST segment
ST depression on exercise: 0.0 mm to 2.8 mm
typical angina
non-anginal chest pain
serum cholesterol: 193 mg/dL (5.0 mmol/L) to 308 mg/dL (8.0 mmol/L)
female
resting blood pressure: 110 mm Hg to 155 mm Hg
a reversible defect on the thallium ...
a downsloping ST segment
a fixed defect on the thallium scan
atypical angina
fasting blood sugar above 120 mg/dL
maximum heart rate: 118 beats per minute to 175 beats per minute
age: 42 years to 66 years
signs of left ventricular hypertroph...
−20
0
20
40
60
Change in predicted risk for the typical case
(percentage points)