



# PATIENT REPORT

## Case

patient101

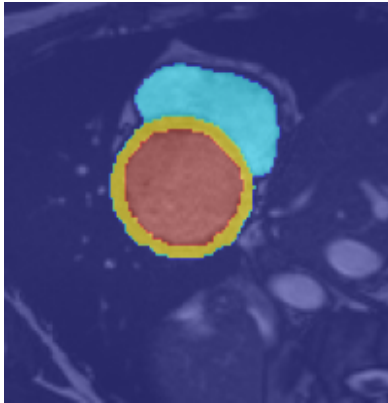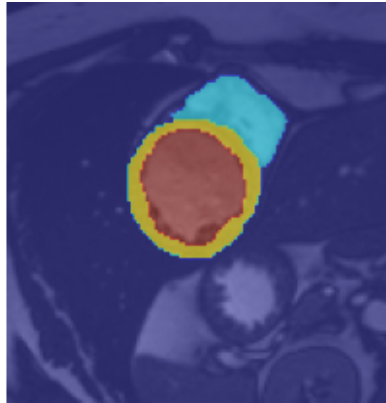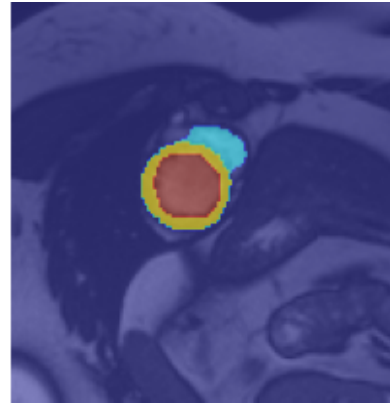

Right Ventricle  
Myocardium  
Left Ventricle

## Clinical Data

Group: Dilated Cardiomyopathy

Height: 169.0

NbFrame: 30

Weight: 79.0

ED: 01

ES: 14

## Segmentation Data

Volume:

Left Ventricle ED: 133.77 mL

Left Ventricle ES: 64.49 mL

Right Ventricle ED: 220.12 mL

Right Ventricle ES: 163.38 mL

Myocardium ED: 124.33 mL

Myocardium ES: 136.76 mL

Ejection Fraction:

Left Ventricle: 51.79%

Right Ventricle: 25.78%

Myocardium Mass:

Myocardium Mass ED: 130.55 g

Myocardium Mass ES: 143.6 g