PATIENT REPORT

Case

patient101



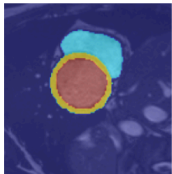

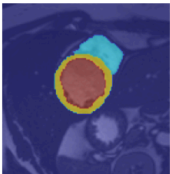

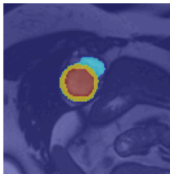

■ Left Ventricle (LV)
■ Myocardium (MYO)
■ Right Ventricle (RV)

Clinical Data

Group: Dilated Cardiomyopathy

Height: 169.0 cm

Weight: 79.0 kg

NbFrame: Frame 30

End-Diastolic (ED): Frame 01

End-Systolic (ES): Frame 14

Segmentation Data

Volume:

LV ED: 220.12 mL

LV ES: 163.38 mL

RV ED: 133.77 mL

RV ES: 64.49 mL

MYO ED: 124.33 mL

MYO ES: 136.76 mL

Ejection Fraction:

LV: 25.78%

RV: 51.79%

Myocardium Mass:

MYO Mass ED: 130.55 g

MYO Mass ES: 143.6 g

This report was automatically generated by a Deep Learning model using patient information and CMRI images.

A



PATIENT REPORT

Case

P045

Age

54

Sex

M



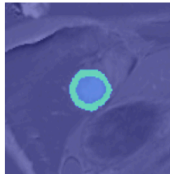

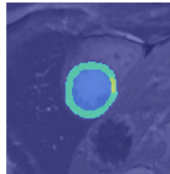

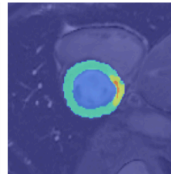

■ Left Ventricle
■ Myocardium
■ Infarction
■ No Reflow

Clinical Data

Gap between slices: 13 mm

Tobacco: 1

Overweight: N

Arterial hypertension: Y

Diabetes: N

Familial history of coronary artery disease: N

ECG (ST +): Y

Troponin: 46

Killip Max: 1

FEVG: 65

NTProBNP: 47

Segmentation Data

Volume:

Left Ventricle: 74.19 mL

Myocardium: 75.33 mL

Infarction: 7.12 mL

No Reflow: 0.8 mL

Fraction of myocardium infarcted: 9.45%

Fraction of myocardium with no-reflow: 1.06%

This report was automatically generated by a Deep Learning model using patient information and CMRI images.

B