

105-108, SMART VISION COMPLEX, HEALTHCARE ROAD, OPPOSITE HEALTHCARE COMPLEX. MUMBAI - 689578

www.drlogy.com

Yashvi M. Patel

Age : 21 Years Sex : Female



PID : 556 Apt ID : 2025252

Ref. By : Dr. Hiren Shah

Registered on:

02:31 PM 02 Dec, 2X

Reported on:

04:35 PM 02 Dec, 2X

CT BRAIN

Part

Brain: Plain

Technique

Plain CT Scan was carried out on Multi detector scanner. Axial sections from base of skull to cranial vault were obtained and evaluated.

Findings

- Both cerebral hemispheres show normal CT-attenuation values in plain study.
- Basal ganglia and thalami appear normal. Brainstem, cerebellar hemispheres and vermis appear normal.
- · Ventricular system appears normal.
- · There is no midline shift.
- · Basal cisterns are normal.
- Sella and suprasellar regions are normal.
- · Skull vault appears normal.
- · Visualised portions of orbits and paranasal sinuses are normal.

Impression

CT Brain study is within normal limits.



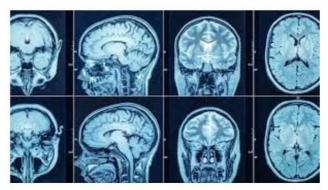

Thanks for Reference

Radiologic Technologists

(MSC, PGDM)

K atalist

****End of Report****

Dr. Payal Shah (MD, Radiologist)

Dr. Vimal Shah (MD, Radiologist)

Generated on: 02 Dec, 202X 05:00 PM

Page 1 of 1



