Example 1



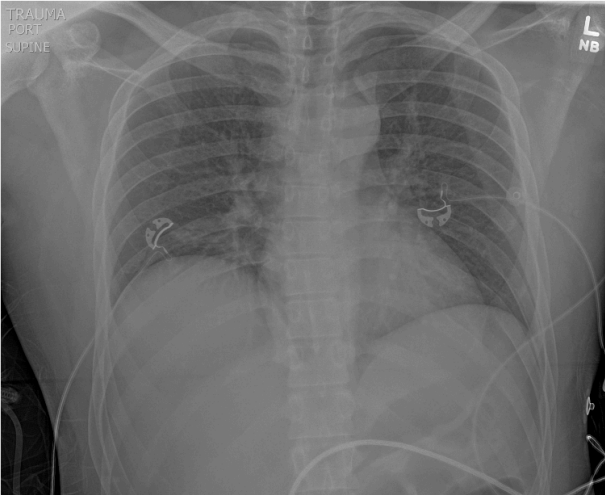

Pathology	AI Prediction
Airspace Opacity	<div><div></div></div> 16%
<ul style="list-style-type: none"><li>Edema</li></ul>	<div><div></div></div> 7%
<ul style="list-style-type: none"><li>Consolidation<ul style="list-style-type: none"><li>Bacterial Pneumonia/Lobar Pneumonia</li></ul></li></ul>	<div><div></div></div> 3%
<ul style="list-style-type: none"><li>Atelectasis</li></ul>	<div><div></div></div> 9%
<ul style="list-style-type: none"><li>Lesion</li></ul>	<div><div></div></div> 4%
Pleural Abnormality	
<ul style="list-style-type: none"><li>Pneumothorax</li></ul>	<div><div></div></div> 7%
<ul style="list-style-type: none"><li>Pleural Effusion</li></ul>	<div><div></div></div> 1%
<ul style="list-style-type: none"><li>Pleural Other</li></ul>	<div><div></div></div> 0%
Cardiomediastinal Abnormality	<div><div></div></div> 14%
<ul style="list-style-type: none"><li>Cardiomegaly</li></ul>	<div><div></div></div> 1%
Musculoskeletal Abnormality	
<ul style="list-style-type: none"><li>Fracture</li></ul>	<div><div></div></div> 9%
Support Device / Hardware	<div><div></div></div> 12%
Normal	<div><div></div></div> 47%

Example 2



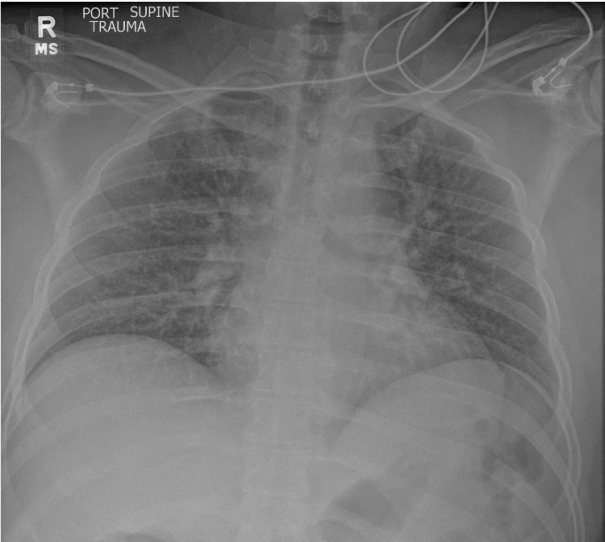

Pathology	AI Prediction
Airspace Opacity	<div><div></div></div> 42%
<ul style="list-style-type: none"><li>Edema</li></ul>	<div><div></div></div> 42%
<ul style="list-style-type: none"><li>Consolidation<ul style="list-style-type: none"><li>Bacterial Pneumonia/Lobar Pneumonia</li></ul></li></ul>	<div><div></div></div> 14%
<ul style="list-style-type: none"><li>Atelectasis</li></ul>	<div><div></div></div> 5%
<ul style="list-style-type: none"><li>Lesion</li></ul>	<div><div></div></div> 5%
Pleural Abnormality	
<ul style="list-style-type: none"><li>Pneumothorax</li></ul>	<div><div></div></div> 3%
<ul style="list-style-type: none"><li>Pleural Effusion</li></ul>	<div><div></div></div> 0%
<ul style="list-style-type: none"><li>Pleural Other</li></ul>	<div><div></div></div> 1%
Cardiomediastinal Abnormality	<div><div></div></div> 16%
<ul style="list-style-type: none"><li>Cardiomegaly</li></ul>	<div><div></div></div> 5%
Musculoskeletal Abnormality	
<ul style="list-style-type: none"><li>Fracture</li></ul>	<div><div></div></div> 9%
Support Device / Hardware	<div><div></div></div> 3%
Normal	<div><div></div></div> 21%