

HMC Inc.

Healthway

MEDICAL

December 20, 2020, 7:50 pm

Exam Type: PRE-EMPLOYMENT EXAM Date of Birth: 1994-04-08 Exam Date: 2020-12-19
Patient Name: LUPANGO, MARK JOSEPH CENABRE Age: 26 Queue Number: 976925907
Gender: M Civil Status: S Patient ID#: 610058407
Company Name: 2007369 ING BUSINESS SHARED SERVICES B.V BRANCH OFFICE
Home Address: 126 UNIVERSITY AVENUE, POTRERO, Malabon City - Metro Manila Home Phone:
Office Address: „Taguig Office Phone:

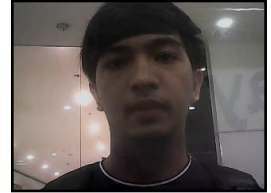

PAST MEDICAL HISTORY

Date of Diagnosis	Illness / Operation / Trauma	Medication / Intervention	Remarks

FAMILY HISTORY

Allergy	Unremarkable	Diabetes Mellitus	Unremarkable
Arthritis	Unremarkable	Heart Disease	Unremarkable
Bronchial Asthma	Unremarkable	Gastrointestinal Disease	Unremarkable
Pulmonary Tuberculosis	Unremarkable	Kidney Disease	Unremarkable
Hypertension	mother	Blood Disorder	Unremarkable
Thyroid Abnormalities	Unremarkable	Psychiatric Illness	Unremarkable
Neurological Disorders	Unremarkable	Others	PTB father

PERSONAL & SOCIAL HISTORY

Present Smoker? NO	Number of Sticks / Day 0	Alcoholic Beverage Drinker? NO	Number of Bottle or Shots / Week 0-0
Previous Smoker? NO	Number of Sticks / Day 0		Number of Bottle or Shots / Month 0-0
Average Duration 0	Average Duration 0	Previous Drinker? NO	Number of Bottle or Shots / Week 0-0
Remarks NON SMOKER	Year Quit Smoking 0	Drinking Remarks NON ALCOHOLIC BEVERAGE DRINKER	Number of Bottle or Shots / Month 0-0

OCCUPATIONAL HISTORY

WORK HISTORY	YEAR	NATURE OF WORK

REVIEW OF SYSTEMS

Skin	Unremarkable	Neck	Unremarkable	Genitourinary	Unremarkable
Eye	Unremarkable	Breast / Chest	Unremarkable	Endocrine	Unremarkable
Ear	Unremarkable	Cardiac	Unremarkable	Hema	Unremarkable
Throat	Unremarkable	Pulmo	Unremarkable	Neurologic	Unremarkable
Nose	Unremarkable	Vascular	Unremarkable	Psychiatric	Unremarkable
Head	Unremarkable	Musculo Skeletal	Unremarkable		
Mouth	Unremarkable	Gastrointestinal	Unremarkable		

DIGESTIVE/COLON HEALTH

	YES	NO		YES	NO
Changes in bowel movement			Weight Loss		
Constipation			Vomiting		
Diarrhea			Extreme Tiredness/Fatigue		
Narrower Stools			Abdominal Discomfort		
Fresh blood in stool			- Pain		
Black colored stool			- Bloating		
			- Cramp		
			- Others :		
With family history of colon cancer :					
Attending Physician's Recommendation:					

PHYSICAL EXAMINATION

Blood Pressure	Pulse Rate / Min	Height	Weight	Temperature	Respiratory Rate / Min	
120/80	76	162.3 CM / 63.90 IN	61.7 KGS / 135.74 LBS	35.7 CELSIUS	18	
Visual Acuity	Far Vision		Near Vision		Ishihara Vision	Hearing (Rinne's)
Uncorrected	OD 20/	20/20	OS 20/	20/25	OD J/	J2
Corrected	OD 20/		OS 20/		OD J/	J2
Skin	Normal	Neck	Normal	Back	Normal	
Eye	Normal	Breast / Chest	Normal	Extremities	Normal	
Ear	Normal	Axilla	Normal	Neurological	Normal	
Throat	Normal	Lungs	Normal	External Genitalia	Normal	
Nose	Normal	Heart	Normal	External Anal	Normal	
Mouth	Normal	Abdomen	Normal	Digital Rectal	Normal	

DENTAL FINDINGS

	8	7	6	5	4	3	2	1		1	2	3	4	5	6	7	8
UPPER																	
LOWER																	
Remarks																	

POSTURAL EVALUATION

	YES	NO		YES	NO
Forward Head			Lordotic		
Unleveled Shoulders			Unleveled Hips		
Winged Scapula			Unleveled Knees		
Kyphotic			With Foot Deformity		
Remarks :					
Attending Physician's Recommendation :					

LABORATORY AND DIAGNOSTIC EXAMINATIONS

ITEM DESC	FINDINGS
CBC	INCREASED NEUTROPHIL, MONOCYTE, RBC
FECALYSIS	NORMAL
URINALYSIS	NORMAL
CHEST PA	FINDINGS ARE SUGGESTIVE OF PTB DISEASE OF UNKNOWN DURATION. RECOMMEND CORRELATION WITH CLINICAL AND LABORATORY FINDINGS, DIRECT COMPARISON WITH PRIOR STUDIES IF AVAILABLE, AND FOLLOW-UP AS INDICATED.

Assessment and Recommendations

1. Error of refraction, uncorrected. Suggest consult at Healthway Medical for refraction and prescription of corrective lenses.
2. Suggest consult with Pulmonologist for further evaluation and management of chest x-ray findings

Pending classification because clearance is suggested regarding chest x-ray findings

FOR PRE EMPLOYMENT FITNESS EXAMINATIONS

I certify that I have performed a complete physical examination and found the person to be
Pending

Examining Physician: Dr. CONSOLACION ALBORNOZ

Examining Dentist: ,

Evaluated by: Dr. MARY JOYCE, LOMIBAO

Branch Name: SM

HMC Inc.

Healthway
MEDICAL

December 20, 2020, 7:50 pm

Queue No.: 976925907

Routine: _____

Status: _____

Patient No.: 610058407

Specimen No:

Patient Name: LUPANGO, MARK JOSEPH CENABRE

Requested by:

ALBORNOZ, CONSOLACION CABILDO

Age: 26

Date Received


2020-12-19

Gender: M

HEMATOLOGY

EXAMINATION	RESULTS	REFERENCE RANGE/INTERVAL	REMARKS
HEMOGLOBIN	168	(M)135-180 g/L; (F)125-160 g/L	
HEMATOCRIT	0.50	(M)0.42-0.52; (F)0.37-0.47	
WBC	9.1	4.5 - 10.0 x 10e9/L	
-NEUTROPHIL	0.68	0.40 - 0.60	
-LYMPHOCYTE	0.20	0.20 - 0.40	
-MONOCYTE	0.09	0.02 - 0.08	
-EOSINOPHIL	0.03	0.01 - 0.06	
-BASOPHIL	0.00	0 - 0.01	
RBC	6.09	(M)4.7-6.0;(F)4.2-5.4x10e12/L	
PLATELET	324	150 - 400 x 10e9/L	
MCV	81	80.0 - 99.9 fL	
MCH	28	27.0 - 31.0 pg	
MCHC	34	31.0 - 36.0 g/dL	
RDW	13	12.26 - 15.10 %	

ROCHELLE MAE ANTONIO .
MEDICAL TECHNOLOGIST


ARTURO LOPEZ, JR. CARAANG
PATHOLOGIST

HEALTHWAY - ALABANG TOWN CENTER: 2nd Floor, Alabang Town Center, Alabang-Zapote Rd., Alabang Muntinlupa City Tel 8506721/7723527; Fax 8076235

HEALTHWAY - FESTIVAL SUPERMALL: 2nd Floor, Pixie Forest Entrance, Festival Supermall, Filinvest Corporate, City, Alabang, Muntinlupa City Tel 8504028-30 8504263-65; Fax 8504031

HEALTHWAY - MARKET!MARKET!: 4th Level, Market!Market! Bonifacio Global City, Taguig City Tel 8894421-24; Fax 8894424

HEALTHWAY - SHANGRI-LA: 5th Level, Wellness Zone, Shangri-la Plaza Mall, EDSA cor Shaw Blvd., Mandaluyong City Tel 9104929-44; Fax 9104930

HEALTHWAY-ROBINSONS PLACE MANILA: Ground Floor, Padre Faura Entrance, Robinsons Place Manila,

Pedro Gil cor. Adriatico Sts., Ermita, Manila City Tel 5284547-48 5284552-54 5284556-57; Fax 5284551

HEALTHWAY-SM CITY NORTH EDSA: 5th Level, The Block, SM City North EDSA, Quezon City Tel 442-03-39 - 44; Fax 442-0360

HEALTHWAY MEDICAL LABORATORY: 2F Grand Asia Bldg., 35 Shaw Blvd., Pasig City Tel/Fax 9102130

HEALTHWAY MEDICAL -GREENBELT: 4F Greenbelt 5 Ayala Center, Makati City Tel 239-8621

Date locked 2020-12-19 Encoded by: ANTONIO ROCHELLE MAE Locked by: TURQUEZA JR.,NOLASCO

HMC Inc.

Healthway
MEDICAL

December 20, 2020, 7:50 pm

Queue No.: 976925907

Routine: _____

Status: _____

Patient No.: 610058407

Specimen No:

Patient Name: LUPANGO, MARK JOSEPH CENABRE

Requested by: ALBORNOZ, CONSOLACION CABILDO

Age: 26


Date Received 2020-12-19

Gender: M

FECALYSIS

EXAMINATION	RESULTS	REFERENCE RANGE/INTERVAL	REMARKS
COLOR	YELLOWISH BROWN		
CONSISTENCY	SOFT		
PUS CELLS	0-1/HPF		
RED BLOOD CELLS	0-1/HPF		
PARASITE	NO PARASITE SEEN		

ARCHIA ANNE MARIE REMETRE CORNELIO
MEDICAL TECHNOLOGIST


ARTURO LOPEZ, JR. CARAANG
PATHOLOGIST

HEALTHWAY - ALABANG TOWN CENTER: 2nd Floor, Alabang Town Center, Alabang-Zapote Rd., Alabang Muntinlupa City Tel 8506721/7723527; Fax 8076235

HEALTHWAY - FESTIVAL SUPERMALL: 2nd Floor, Pixie Forest Entrance, Festival Supermall, Filinvest Corporate, City, Alabang, Muntinlupa City Tel 8504028-30 8504263-65; Fax 8504031

HEALTHWAY - MARKET!MARKET!: 4th Level, Market!Market! Bonifacio Global City, Taguig City Tel 8894421-24; Fax 8894424

HEALTHWAY - SHANGRI-LA: 5th Level, Wellness Zone, Shangri-la Plaza Mall, EDSA cor Shaw Blvd., Mandaluyong City Tel 9104929-44; Fax 9104930

HEALTHWAY-ROBINSONS PLACE MANILA: Ground Floor, Padre Faura Entrance, Robinsons Place Manila,

Pedro Gil cor. Adriatico Sts., Ermita, Manila City Tel 5284547-48 5284552-54 5284556-57; Fax 5284551

HEALTHWAY-SM CITY NORTH EDSA: 5th Level, The Block, SM City North EDSA, Quezon City Tel 442-03-39 - 44; Fax 442-0360

HEALTHWAY MEDICAL LABORATORY: 2F Grand Asia Bldg., 35 Shaw Blvd., Pasig City Tel/Fax 9102130

HEALTHWAY MEDICAL -GREENBELT: 4F Greenbelt 5 Ayala Center, Makati City Tel 239-8621

Date locked 2020-12-19 Encoded by: ANTONIO ROCHELLE MAE Locked by: TURQUEZA JR.,NOLASCO

HMC Inc.

Healthway
MEDICAL

December 20, 2020, 7:50 pm

Queue No.: 976925907

Patient No.: 610058407

Patient Name: LUPANGO, MARK JOSEPH CENABRE

Age: 26

Gender: M

Routine: _____

Status: _____

Specimen No:


Requested by: ALBORNOZ, CONSOLACION CABILDO

Date Received: 2020-12-19

URINALYSIS

EXAMINATION	RESULTS	REFERENCE RANGE/INTERVAL	REMARKS
COLOR	LIGHT YELLOW	Light Yellow to Yellow	
TRANSPARENCY	CLEAR	Clear to Hazy	
REACTION	6.0 (ACIDIC)	4.6 - 8.0	
SPECIFIC GRAVITY	1.005	1.002 - 1.030	
SUGAR	NEGATIVE	Negative	
PROTEIN	NEGATIVE	Negative	
PUS CELLS	0-2/HPF	0 - 4/HPF	
RED BLOOD CELLS	0-2/HPF	0 - 2/HPF	
EPITHELIAL CELLS	RARE	Few	
BACTERIA	RARE	NONE	
MUCUS THREADS	OCCASIONAL		
AMORPHOUS URATES	RARE	Few	

ARCHIA ANNE MARIE REMETRE CORNELIO
MEDICAL TECHNOLOGIST


ARTURO LOPEZ, JR. CARAANG
PATHOLOGIST

HEALTHWAY - ALABANG TOWN CENTER: 2nd Floor, Alabang Town Center, Alabang-Zapote Rd., Alabang Muntinlupa City Tel 8506721/7723527; Fax 8076235

HEALTHWAY - FESTIVAL SUPERMALL: 2nd Floor, Pixie Forest Entrance, Festival Supermall, Filinvest Corporate, City, Alabang, Muntinlupa City Tel 8504028-30 8504263-65; Fax 8504031

HEALTHWAY - MARKET!MARKET!: 4th Level, Market!Market! Bonifacio Global City, Taguig City Tel 8894421-24; Fax 8894424

HEALTHWAY - SHANGRI-LA: 5th Level, Wellness Zone, Shangri-la Plaza Mall, EDSA cor Shaw Blvd., Mandaluyong City Tel 9104929-44; Fax 9104930

HEALTHWAY-ROBINSONS PLACE MANILA: Ground Floor, Padre Faura Entrance, Robinsons Place Manila,

Pedro Gil cor. Adriatico Sts., Ermita, Manila City Tel 5284547-48 5284552-54 5284556-57; Fax 5284551

HEALTHWAY-SM CITY NORTH EDSA: 5th Level, The Block, SM City North EDSA, Quezon City Tel 442-03-39 - 44; Fax 442-0360

HEALTHWAY MEDICAL LABORATORY: 2F Grand Asia Bldg., 35 Shaw Blvd., Pasig City Tel/Fax 9102130

HEALTHWAY MEDICAL -GREENBELT: 4F Greenbelt 5 Ayala Center, Makati City Tel 239-8621

Date locked 2020-12-19 Encoded by: ANTONIO ROCHELLE MAE Locked by: TURQUEZA JR.,NOLASCO

December 20, 2020, 7:50 pm

Queue No.:	976925907	Routine : _____	Status : _____
Patient No.:	610058407	Specimen No:	PRE-EN/SM
Patient Name:	LUPANGO MARK JOSEPH CENABRE	Requested by:	CONSOLACION ALBORNOZ
Age / Gender:	26 / M	Date Received	2020-12-19

CHEST PA - IMAGING

There are fibrohazy densities in the right upper lung.

The heart is not enlarged.

The trachea is at midline.

The costophrenic sulci are intact.

IMPRESSION:

1. FINDINGS ARE SUGGESTIVE OF PTB DISEASE OF UNKNOWN DURATION.
RECOMMEND CORRELATION WITH CLINICAL AND LABORATORY FINDINGS,
DIRECT COMPARISON WITH PRIOR STUDIES IF AVAILABLE, AND FOLLOW-UP AS INDICATED.
2. OTHER DETAILS AS DISCUSSED.

KENNETH ROSE,
License#
IMAGING TECHNOLOGIST

JOHN EDWARD MANGUBAT, MD
License#
RADIOLOGIST

This computer generated report has been validated electronically. No signature is required.

**This result is only part of overall assessment of patient's condition at the time of examination. It is best interpreted by attending physician
in correlation with the clinical data, imaging and other diagnostic test results.**