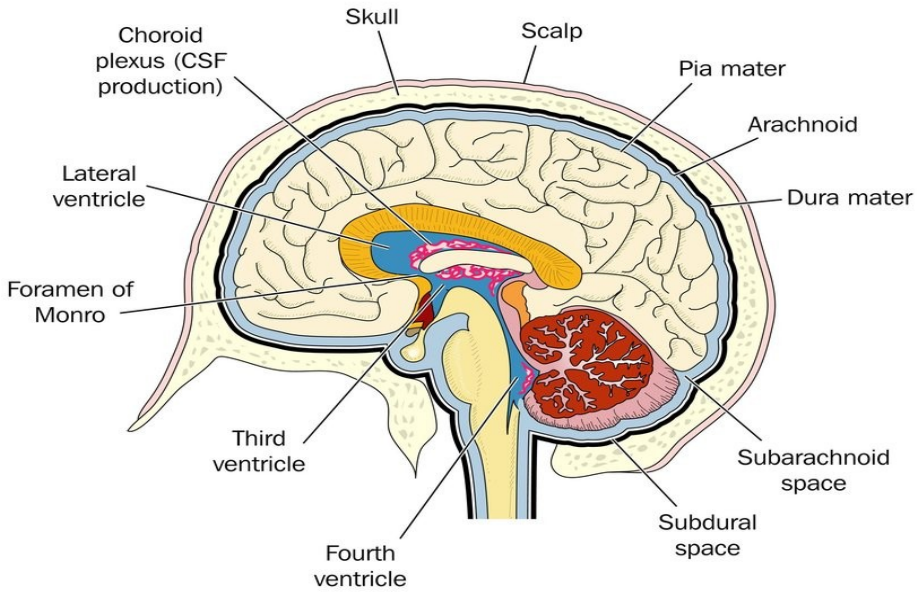
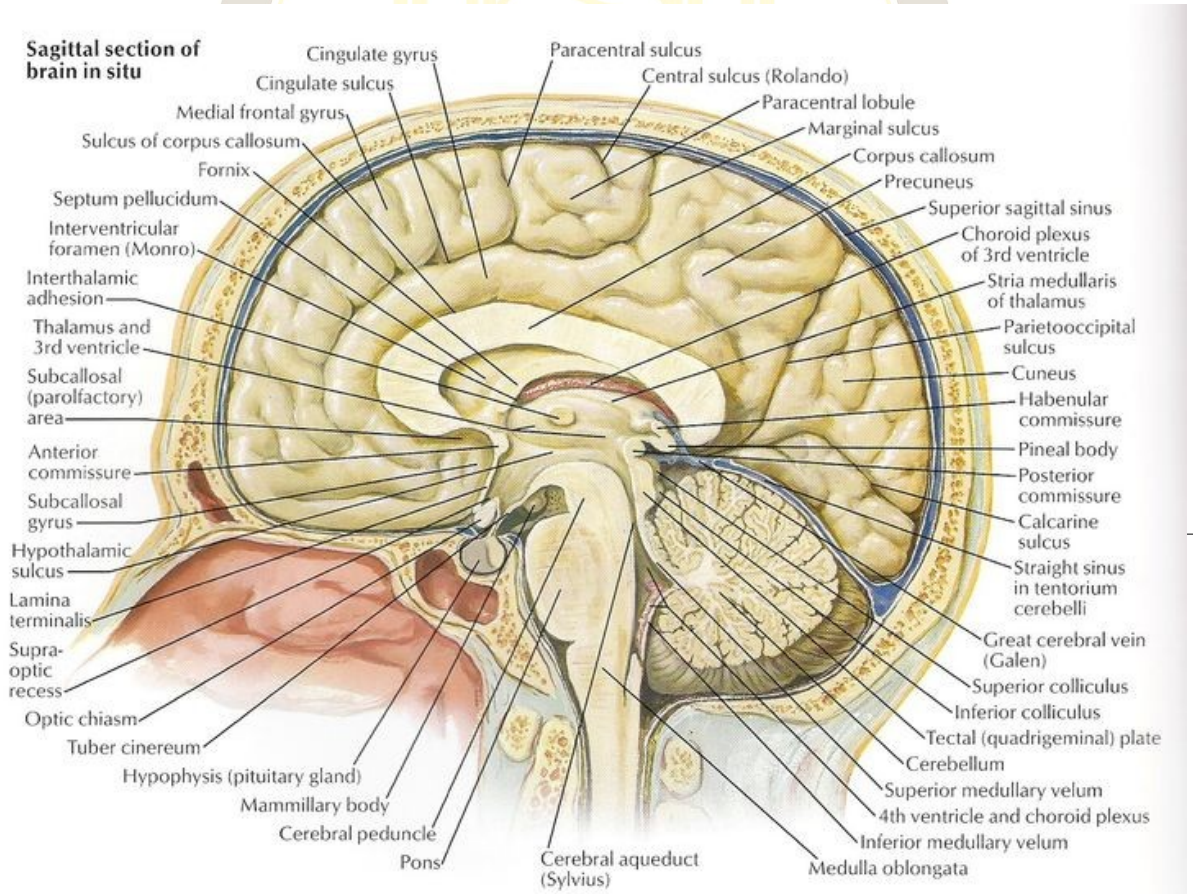
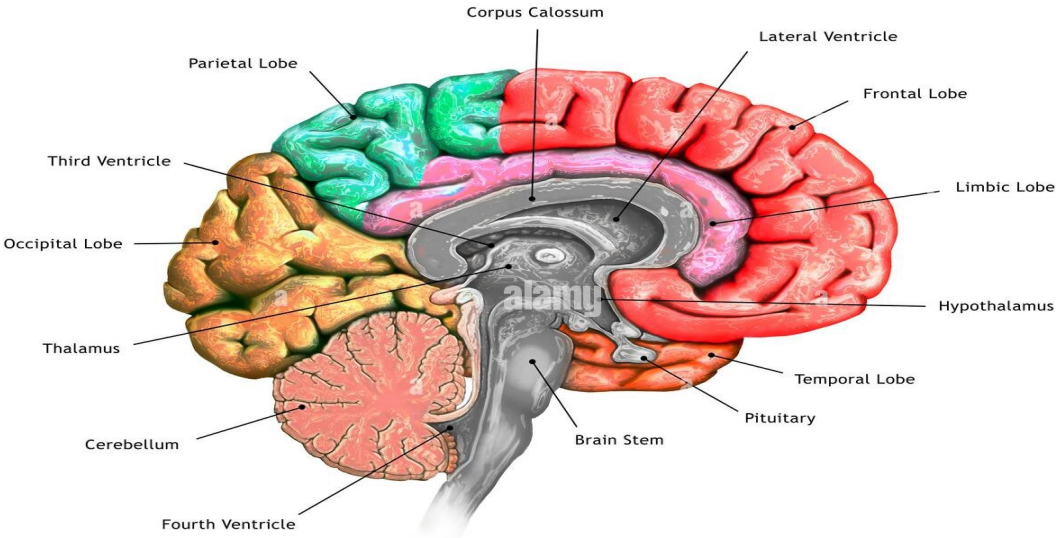
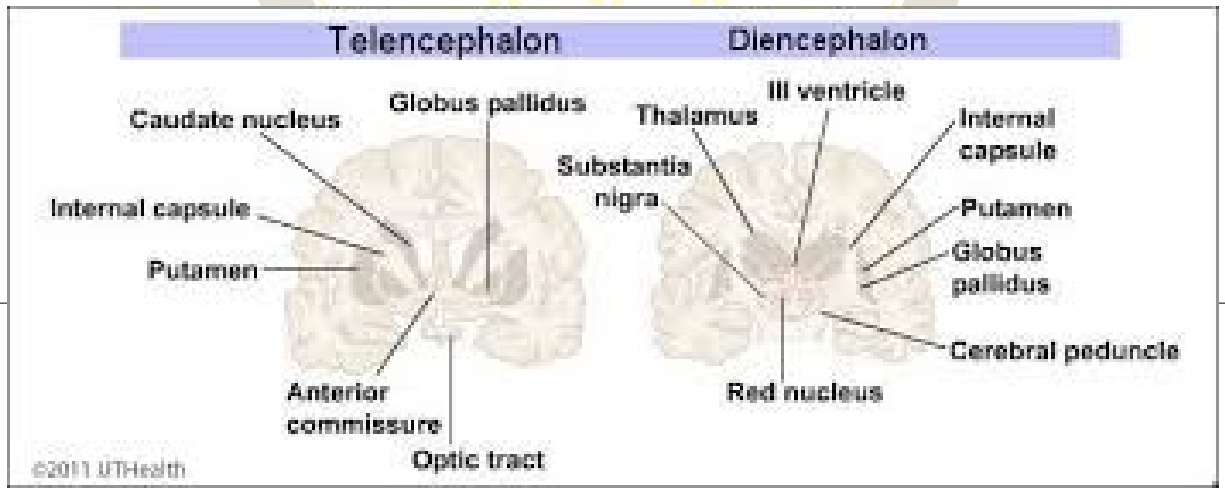
Atlas of Neuroscience (Brain+Spinal Cord)

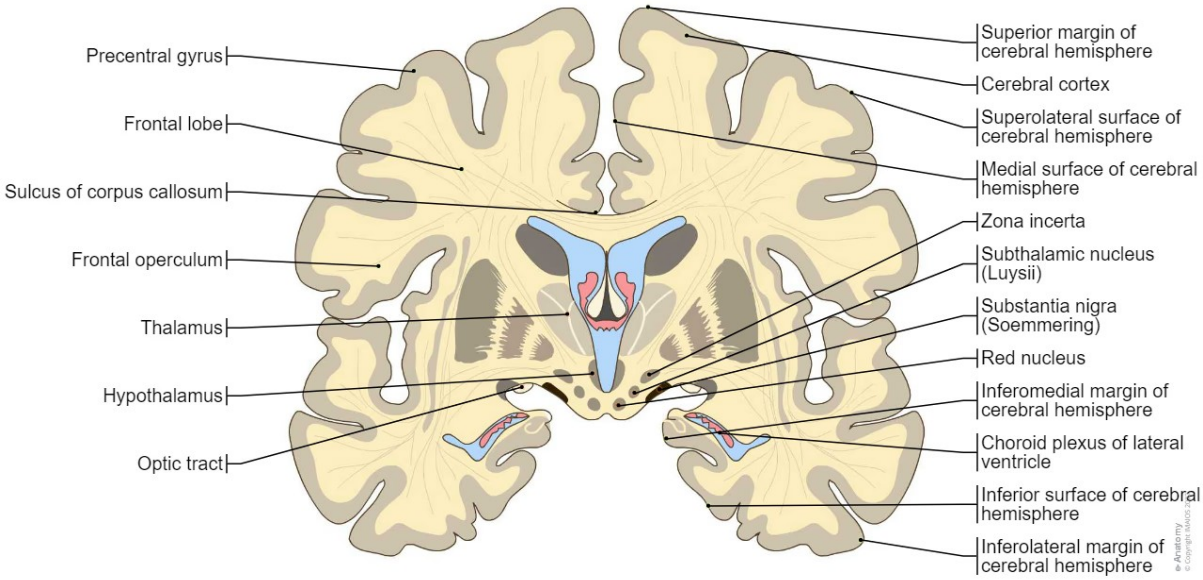
VERTICAL CrossSection OF BRAIN



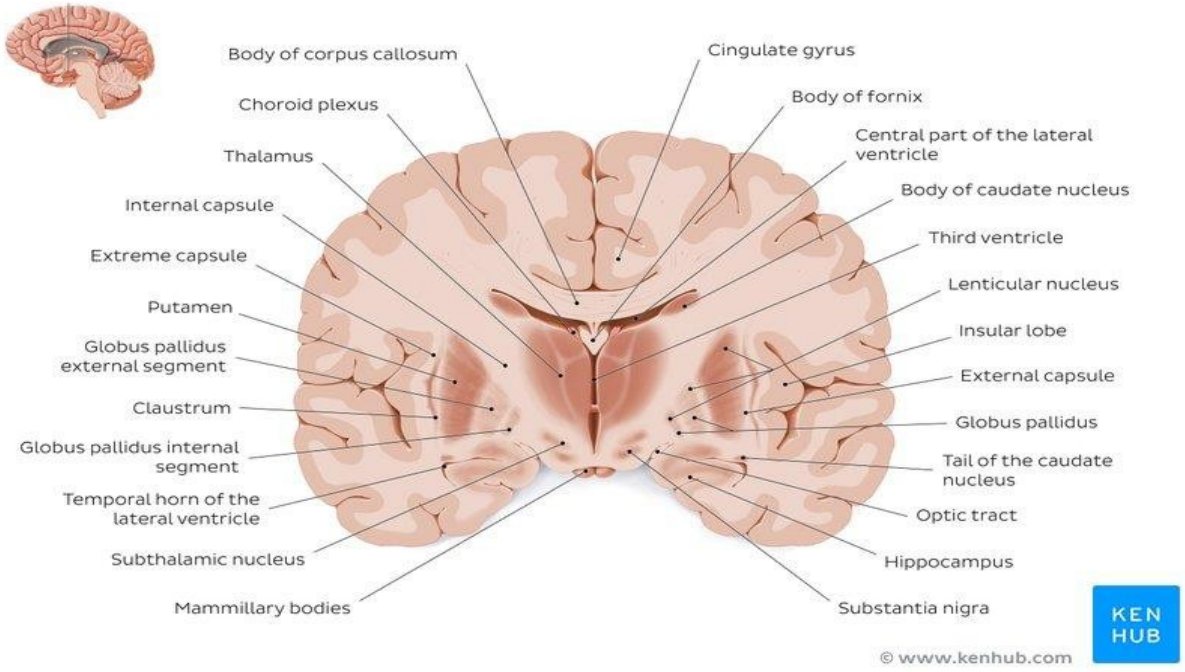



Corpus Calossum
Lateral Ventricle
Parietal Lobe
Frontal Lobe
Third Ventricle
Limbic Lobe
Occipital Lobe
Hypothalamus
Thalamus
Temporal Lobe
Pituitary
Cerebellum
Brain Stem
Fourth Ventricle


Telencephalon
Diencephalon
Caudate nucleus
Globus pallidus
Thalamus
III ventricle
Internal capsule
Substantia nigra
Internal capsule
Putamen
Putamen
Globus pallidus
Cerebral peduncle
Anterior commissure
Red nucleus
Optic tract
©2011 UTHealth



Horizontal Cross section (Nucleus)



HMHDental