Ask Your Veterinanarian about Sildenafil to keep heart from beating like a big bass drum : The Happy Pill

Release Notes xxxx-xx-xx : : not ready at all
ToDo : Most issues common with early large manuscript.
This is a draft and has not been peer reviewed or completely proof read but released in some state where it seems worthwhile given time or other constraints. Typographical errors are quite likely particularly in manually entered numbers. This work may include output from software which has not been fully debugged. For information only, not for use for any particular purpose see fuller disclaimers in the text. Caveat Emptor.
This document is a non-public DRAFT and contents may be speculative or undocumented or simple musings and should be read as such.
Note that any item given to a non-human must be checked for safety alone and in combination with other ingredients or medicines for that animal. Animals including dogs and cats have decreased tolerance for many common ingredients in things meant for human consumption.
I am not a veterinarian or a doctor or health care professional and this is not particular advice for any given situation. Read the disclaimers in the appendicies or text, take them seriously and take prudent steps to evaluate this information.
This work addresses a controversial topic and likely advances one or more viewspoints that are not well accepted in an attempt to resolve confusion. The reader is assumed familiar with the related literature and controversial issues and in any case should seek additional input from sources the reader trusts likely with differing opinions. For information and thought only not intended for any particular purpose. Caveat Emptor
The release may use an experimental bibliography code that is not designed to achieve a particular format but to allow multiple links to reference works with modifications to the query string to allow identification of the citing work for tracking purposes. This may be useful for a bill-of-materials and purchases later.

Sildenafil Seems Beneficial in Dog with Heartworm 8 years ago

Mike Marchywka*
157 Zachary Dr Talking Rock GA 30175 USA
(Dated: November 12, 2026)

This work describes the results of almost 2 months of sildenafil monotherapy for a dog, Happy, with persistent cough thought to be due largely to hearworm damage 8 years ago and possibly trachea collapse. She has been the topic of several recent manuscripts as her diet was adjusted to remove persistent cough and optimize vigor. After an acute episode of apparent heart failure, she was treated with antibiotics and furosemide before switching to sildenafil on request. Her recovery appears complete from the acute episode and her cough reduction is the most robust seen so far and nearly complete through part of the therapy. Its likely her right sided heart and vasculature never healed properly from the initial heartworm infection. Some common medicines like pimodendan with positive inotropic effects may increase the pathological remodelling if the right side already has an effecitve outflow obstruction. Sildenafil may improve pulmonary dilation and have a negative inotropic effect which may allow beneficial remodelling for some dogs with heartworm related damage. Importantly however, she experienced an increase in coughing over 2 days after about 50 days of dosing withouth apparent impact on exercise tolerance which led to discontinuation of sildenafil due to concerns about worsening collapsed trachea. It may be worth consideration when heartworm damage is suspected without any echocardiography to confirm PAH but also to consider possibility of less commonly considered drug related side effects like trachea collapse. Possible impact of diet changes are also considered in particular soybean oil.

CONTENTS

I. Introduction 3
I.1. Heartworm 3

* marchywka@hotmail.com; to cite or credit this work, see bibtex in E

I.2. Right Ventricle Pulmonary Artery Death Spiral 3
I.3. Sildenafil 4

II. Event Description 6

III. Discussion 7

IV. Conclusions 8

V. Supplemental Information 9
V.1. Computer Code 9

VI. Bibliography 9

References 9

Acknowledgments 12

A. Statement of Conflicts 13

B. About the Authors and Facility 13

C. Symbols, Abbreviations and Colloquialisms 13

D. General caveats and disclaimer 13

E. Citing this as a tech report or white paper 13

I. INTRODUCTION

Heart failure is fairly common in dogs due to many reasons. Recently, new cases of DCM emerged in breeds that were not thought to be predisposed to the condition. Treatment for left sided failure such as degenerative mitral valve disease commonly consists of drugs such as furosemide, pimobendan, and an ACE inhbitor [43] . But even in this case, right sided damagexi such as tricuspid regurgitation [41] commonly occurs [8]. Pimobendan shows some early signs of beneficial left sided remodelling in myxomatous mitral valve disease (MMVD) [5] but here the question is considered of how this translates into heartworm related damage. Heartworm disease is another cause and is likely responsible for the chronic heart condition experienced by the dog discussed here, Happy , although it is not mutually exclusive with other cardiac or respiratory diseases. Her story has been detailed in several prior reports as she initially recoverd from heartworm [29] then experienced some kind of event which resolved with more vitamins of unknown significance [26] possible role her varying copper supplementation [27], and more recently addition of canola and krill oil [28]. Briefly, she arrived here with heartworm in late 2018 and was treated with ivermection and doxycycline successfully. She briefly stopped coughing in early 2019 but continued to cough at varying amounts up until present in 2026. Contributors to cough were considered including heart related, trachea related, and respiratory irritation such as infection or allergy. In response to acute episodes in the past, she was prescribed variations of the above with a diuretic, ACE inhbitors, and vetmeden.

In late 2020, another dog here, Andy, had partially recovered from severe heartworm disease after receiving Diroban on 2020-08-04 and 2020-09-08 but suffered from excessive abdominal fluid accumulation. He adopted out and, based on second hand information, a specialist diagnosed PAH based on echo and prescibed sildenafil which was thought to work well. Echo alone may not be complete [51] but given the heartworm history is probably quite convincing. On further investigation of heartworm specific heart damage it became clear that this may be a better approach for Happy than the prior drugs.

I.1. Heartworm

The damage caused by canine heartworm infection has been described as, " characterized by endothelial proliferation, perivascular inflammation and thrombo-embolism, all leading to chronic pulmonary hypertension and right-side congestive heart disease. " [10]. Little change in pulmonary parameters were noted during and 1 month after a 90 day heartworm treatment [46]. And indeed in the case of Happy little consistent change was observed in 7 years.

One well known target for this condition is PDE5 which appears to control nitric oxide levels in pulmonary vasodilation [12]. . Both PDE5 and PDE3 expression levels can increase in response to hypoxia [33]. Ventricular PDE5 contributes to remodelling in mice [52].

Some forms of pulmonary artery relaxation can be inhibited by heartworm infection although nitroglycerin response is intact even as some doubt about the mechanisms exist [32].

Echocardiography has been recommended after treatment to determine PAH status [25].

I.2. Right Ventricle Pulmonary Artery Death Spiral

Pylmonary hypertension can occur for a variety of reasons [3] although the immediate interest is PAH due to heartworm damage.

The two components contributing to PAH are several structural changes of muscle and matrix proteins as well as unregulated vasoconstriction [24].

Administration of sildenafil to hypoxic rats was able to reduce and reverse some pulmonary muscularization [45]/

The use of pimobendan and sildenafil in managing active adult heartworm infection has been discussed at least since 2019 where movement of worm from the heart was observed [50]. In that work, the positive inotropy of pimobendan was considered benefical in the acute situation of immediate concern. Similar migration was also observed with sildenafil in caval syndrome with pimodendan added for hemodynamic stabilization in 4 of 5 dogs [38]. Simiarly, another work comparing pimobendan and sildenafil in chemically created PH found some benefits from both or in combination [35]. In a chronic setting, without resolution of PAH, it is essentially a right outflow obstruction. While beneficial in long term human heart failure studies, some excess deaths were noted in pimobendan treatment groups although not reaching statistical significance [11].

I.3. Sildenafil

It is available off-label in dogs and therefore specific prescribing information is not available. Literature reports suggest pharmacokinetics in dogs is highly variable in dogs with natural PH due to health state, other stomach contents, and hepatic metabolism which may saturate over the relevant oral dosage range of .5 to 3mg/kg (typically 2-3 times per day) [56] . Earlier work with induced PH from artificial empoli suggested increased half life at higher doses such as 4mg/kg versus 1mg/kg [3]. Dosing in the fed state decreased peak plasma concentration and AUC and again the non-proportional results were observed between 1 and 4mg/kg [2]. Accidental exposure of up to 14mg/kg have been survived according to informal reports [1]. Although daily dosing for 4months at 14.3mg/kg in PDE6A heterozygous dogs did produce reversible retina abnormalities and reductions in low light vision [19] . Although interestingly, rat pups recovered better from hypoxic retinal damage with sildenafil doses about 10mg/kg [18]. Concerns do exist about dangerout decreases in coronary artery flow when sildenafil is combined with nitrates [16].

In dogs with active heartworm infection that has migrated to the tricuspid valve, combined sildenafil and pimobendan in dogs without hypotension can cause worm to migrate to pulmonary artery [49].

In small breed dogs with various causes of PH the benefits of sildenafil were less clear when most dogs displayed syncope as well as cough [17].

One potentially serious side effect that may be relevant to dogs is the observation of desaturation in 2 of 269 pediatric patients leading to discontinuation of sildenafil and may be related to tracheobronchomalacia [14]. Effects related to obstructive sleep apnea are being explored although currently confusing [4].

The same targets, like TRPC members, may reduce smooth mucle proliferation but also cartilage sufficiency leading to some relief in hyperresponsivness but also adding to susceptibility to collapse. Sildenafil has a variety of effects on TRPC channel expression which may prevent pathological remodelling and contribute to modulation of airway responsiveness in rats [48]. Expression changes were also observed in pulmonary arterial smooth muscle [54] that may relate to its antiproliferative effect [53] . TRPC1 activity appears important to prevent chondrocyte senesence and proper cartilage growth [44]. It appears to improve bone fracture in mice in part due to angiogenesis [15] and delays pathological bone remodelling in aged mice [30]. Notably, it appeared to allow ”superior” callus formation during healing in a rat fracture study [22].

Happy has been the subject of several recent works but limited progress had been made in curing her persistent cough which is believed to be due to a 2018 heartworm infection. Several dogs here have been treated for heartworm, including one pregnant pit bull. While all have survived, one dog, Andy, adopted out while still recovering in 2020. Based on second hand information, he was diagnosed with echo to have pulmonay arterial hypertension and prescribed Sildenafil. Upon further investigation, that appeared to be a good match for heartworm treated dogs with residual damage as it may reduce right side load selectively allowing for reverse remodelling and ultimate resolution. However, it was not until this acute episode that it could be evaluated on Happy over 5 years later.

When presented with heart failure, the prevailing standard of care appears to include furosemide, pimobendan, and an ACE inhibitor. Furosemide is a brute force attempt to remove excess fluid accumulation while the ACE inhibitor is largely to remove peripheral load. Pimobendan is largely a positive inotrope based on calcium sensitization but also had a PDE3 inhbiting effect possibly dilating pulmonary circulation. In the case of heartworm damage, which is predominantly right sided, its not clear how beneficial peripheral dilation would be. If there is heavy scarring in the pulmonary circulation dilation may not be significant and the positive inotropic effect on the right side may stimulate more maladaptive responses. Pimbdendan is strongly contraindicated in the presence of outflow obstructions but this warning may invoke largely concerns about the left side. Pimobendan

At least in rats with isoproterenol-induced heart damage, pimobendan had opposite deleterious effects on cardiac collagen while sildenafil appeared to benefit presumably due to difference in PDE3 and PDE5 effects [36].

Sildenafil is largely noted for PDE5 inhbitions and dilation of arteries controlled by this signalling. It also has a negative inotropic effect which may help allow reverse remodelling by eliminating the constant mechanical loading.

Thinking outloud



FIG. 1. Happy on 2020-12-16



FIG. 2. Happy on 2026-11-09. Due to differences in photo parameters, notably color balance or other processing, comparison to the 2020 image may be difficult but she is becoming more white on ventral side mostly.



FIG. 3. Happy's weight (blue) at various times. Claireś weight i (red) is shown for comparison generally measured on the same day. A household scale was used with significant tare weight possibly leading to fluctuations that were reduced later by allowing the scale to "warm up." Claire is of similar size as Happy but generally healthy although maybe a little heavier than she should be. They had diet adjustments and exercise that nominally tracked each other although sometimes ajustments were made separately to control weight.

II. EVENT DESCRIPTION

Day	Serial	Date	Event
20604	0	2026-05-31	last day she ate ok
20607	3	2026-06-03	6 mg new furosmide started
20610	6	2026-06-06	began eating again
20611	7	2026-06-07	replace canola with soybean oil
20614	10	2026-06-10	first sildenafil 5 mg
20618	14	2026-06-14	final furosemide
20626	22	2026-06-22	slowly increase sildenafil to 6,10,10 mg
20641	37	2026-07-07	last snack until 18th, nomrinal continue sildenafil
20652	48	2026-07-18	restart snacks and regular early schedule
20652	48	2026-07-18	not coughing much
20657	53	2026-07-23	thought to be coughing more
20658	54	2026-07-24	clearly coughing a lot more but very active suspect trachea
20658	54	2026-07-24	last sildenafil
20735	141	2026-10-09	continues to forage well cough stable some neglect
20766	162	2026-11-09	cough, foraging good and stable little neglect

TABLE I.

Happy began to experience symptoms consistent with heart failure and was given expired furosemide, vetmeden, and an ACE inhbitors which had been presdribed for her years ago but not used. When she got to the vet, she was prescribed prednisone, furosemide, and "Amoxi-clav." Antibiotics and furosemide were given as prescribed but not the presnisone. She appareared to improve to almost her prior condition although remaining a bit slower than before and not quite as eager to eat. Upon request to Happy's vet, sildenafil was prescribed at 5mg 3x per day. She was found to do better with 6,10, and 10 mg and the furosemide was discontinued. Coughing seemed to improve although since she was a bit "slow" initially while recovering she is pretty much back to normal and coughing less on initial wake up and morning as well afternoon. Does not appear to cough as much during some stresses. She continues to be wary of some spoon feeding suspicious for dental pain or an unknown incident. As of 2026-07-08 or so she appears to continue to reduce coughing frequency and is generally better than she has been since 2019. Eventually her coughing increased greatly in 2day and the sildenafil was discontinued over concerns about collapsed traches mentioned above. She continues to "bounce around" indicating good energy and well being but the cough is loud and honky.

As of early October 2026, she continues to be playful and expressive with good foraging speed. She routinely plays with the bigger dogs Daisy and Murphy and barks while waiting for owner to return home. She appear to have some neglect however perhaps not responding all the time to food preperation cues. She is likely going deaf which may explain some of these issue. Recently she was sitting with her back towards me in the kitchen which previously was an indication something was wrong. She no longer hesistates to eat or prefers food dropped on floor to spoon (in the past suggesting something was wrong with her neck).

By early November 2026 seems to be stable in fairly low cough and medium speed mode with few obvious defects.

The switch to soybean oil was made due to concerns that the canola may have deleterious components. Dose fluctuated during the recovery period and a close look may be considered.

III. DISCUSSION

Pimodendan is strongly contraindicated in the pressnce of an outflow obstruction although some work with cats suggests it may be safe with some obstructions [55] . This is probably true for right sided obstructions as well as left. Scarred or hypertrophic pulmonary vasculature may continue to act as a right sided outflow obstruction even if some moderate dilation can be induced. Right sided positive inotropes would likely add stimuli for increases patholggical remodelling of both the heart and pulmonary system. While pimodendam apparently does have some PDE3 inhibiting ability, positive inotropic effects may be couterproductive. For the presumed heartworm related damage, without echo proven PAH, sildenafil may be a better guess to allow reverse remodelling and final resolution of heartworm maladaptations. Vascular remodelling is an incompletely understood process that seems to respond to details of the blood pressure waveform [9] and could be expected to respond to changes in ventricular waveform.

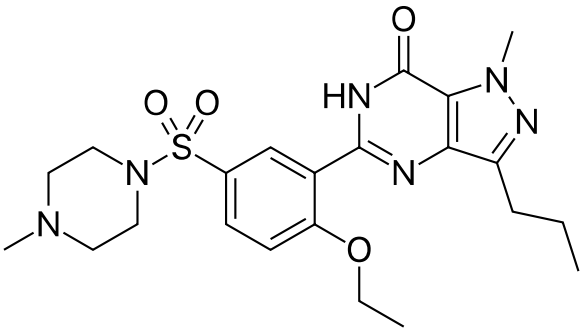


FIG. 4. Sildenafil, By Mrgreen71 - Own work, CC BY-SA 3.0, https://commons.wikimedia.org/w/index.php?curid=4994287 Believed to be accurate but not verified.

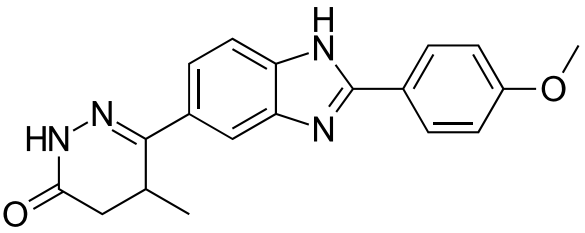


FIG. 5. Pimobendan, By Fvasconcellos - Own work, Public Domain, https://commons.wikimedia.org/w/index.php?curid=4511641 Believed to be accurate but not verified.

Happy is perhaps notable for a diet that is higher in copper and vitamin K than most dogs. In some cases, copper deficient diets however may reduce angioproliferation and PAH in response to some stimuli in rats but also stimulate right ventricle fibrosis [7] suggesting important tradeoffs and the importance of copper in heart health. It is possible in some diets that copper could be limiting in angiogenesis and healing from any worm related damage. It is thought that both of these supplementat contribute to her resilence although the initial event and clinical course without sildenafil and antibiotics remain unknown both of these could moderate disease severity through several mechanisms. In the past copper appeared to reduce coughing but as a sole focus has not entirely eliminated Happy's cough. Essential fatty acids may have been marginal too. Upon further investigation, vitamin D supplementation was not started until 2020-09-19 which was well after Happy's cough free week in early 2019. Andy had received several doses. Combined with high amino acid diet, there is some concern for excess muscle grwoth. Some role for vitamin D in muscle

growth generally is accepted [39] but details remain unclear and that is probably more true in dogs than humans. Interestingly, salmon supplemented with high dose vitamin D demonstrated increased cardiac experssion of a large ribosomal subunit [13] suggestive of increased ribosomal protein production. Indeed, overexpression of vitamin D receptor was found to produce skeletal muscle hypertrophy and ribosomal biogenesis [6]. It has been characterized as promoting VSMC growth and calcification [42].

Canola oil prior to the event was switched to soybean oil afterward and that may have contributed to some longer term effects. Essential and deleterious oil intake may be another factor to look at in more detail. The first soybean oil was given on 2026-06-04 while the krilloil had been started on 2026-02-20 and canola on 2026-02-27. Noted improvements seemed to occur weeks after the soybean oil was started although there could have been a delayed effect of months of krilloil or another incidental dietary modification. Alternatively, a deleterious component could exist in the canola oil. Components of interest inclue ALA (alpha-linolenic acid), LA (linoleic acid) , EPA/DHA, an Erucic Acid [28]. In table IV in the above work, soybean oil was listed as being about 50 percent LA while canola is closer to 20 and krilloil is highly variable up to 50 percent. Soybean is similar to canola in ALA and reduced in olceic acid but higher in stearic acid. Previously it was observed the group does better with fattier meat such as chicken thighs and 20 percent fat ground beef suggesting a need for saturated fats. Soybean oil may contribute additional stearic or even palmitic acids. Alternatively LA could be limiting as it appears to be plentiful in chicken thigh and soybean oil. Its also possible the Erucic acid content is enough to be harmful. If LA is largely important, the variable content in krilloil could give sporadic successes for this supplement that are incorrectly attributed to EPA/DHA.

Previously, Happy seemed to be sensitive to tryptophan as well as other aromatic amino acids. Metabolites such as kynurenine may be elevated in PH [47] but also vasocilatory [34]. Tryptophan hydroxylase inhibitors are being investigrated to block serotonin synthesis with the potential for many beneficial effects on PAH and related remodelling [23] [31].

Other dietary components that may be relevant include argnine. From the above, nitric oxide production is a good suspect to mediate the clinical response and arginine may be a factor. Whlie peak amounts were as high as 250mg per sitting, which was higher than currently, average amounts were similar or lower. Its possible that slight elevations combined with other unidentified factors could act with or in place of sildenafil. One small study suggested that PAH patients metabolize arginine differently than healthy controls [20] which may be reducing NO synthesis and causing PAH although it could also be regulated by some other cause. In Happy's case the presumed problem is unhealed heartworm damage but mofidication of arginine metabolism throught diet may still be possible to encourage dilation. In the time between 2019 and 2026, she did have up to almost double the arginine amounts but with no remarkable changes.

Pimobendan appears to be a very good drug in specific applications but this has also made it trendy. While not intended for HCM it may still be beneficial in some respects. It appeared to have acute beneficial effects in HCM cats [37] although any reactions to chronic dosing would not be observed. It seems to be common for medicines, even blockbusters, to fix one immediate problem while possibly creating others at least in some populations. Pimobendan's most well known function is inotropy through calcium sensitization. It may be worth considering however if there is some reason for the heart to reduce calcium sensitivity before attmpting to enhance it. Copper deficiency is one common reason for hypertrophy and ultimate failure and there is some indication that deficient myocytes may be prone to death with normal calcium levels in ex vivo preparations although various channel blockers do not appear to improve the response [40]. Mice with heart specific loss of Ctr1 developed dilated cardiomyopathy and alterations in SERCA2 related regulators [21] further suggesting a link between Ca and Cu. Prior work discusses some issues with Cu and the heart [27] although not addressing Ca or pimobendan per se. Happy's diet was notable for copper supplementation averaging several mg per day because earlier she seemed to cough less and act better with more copper. Its possible that calcium desensitiation could be adaptive to some other condition that is possible fix. It would be interesting to see how many pimobendan responsive dogs do well with added copper in the right dietary context.

IV. CONCLUSIONS

For a dog with a history of heartworm and incompletely diagnosed heart problems, Sildenafil may be a better guess. Pimobendan may even be counter productive. The nature of heartworm damage is not completely elucidated but perhaps reduced signals for patholgoical remodelling can allow for reverse remodelling and final resolution. Its quite common in medicine to see one thing produce some improvements in similar conditions but lead to unappreciated damage in specific common situations. Pimobendan appears to be trendy but may not be a good match to the reality of many dogs' conditions. Echo and related tests can be expensive and time consuming and not even conclusive. "Talk to your vet about Viagra."

V. SUPPLEMENTAL INFORMATION

V.1. Computer Code

VI. BIBLIOGRAPHY

[1] agraham. Sildenafil exposure in a dog. 07 2026. URL: https://todaysveterinarynurse.com/emergency-medicine-critical-care/sildenafil-exposure-in-a-dog/.

[2] R Akabane, T Sato, A Sakatani, Y Miyagawa, H Tazaki, and N Takemura. Pharmacokinetics of single-dose sildenafil administered orally in clinically healthy dogs: Effect of feeding and dose proportionality. *Journal of veterinary pharmacology and therapeutics*, pages 457–462, 01 2018. URL: https://pubmed.ncbi.nlm.nih.gov/29352474/, doi:10.1111/jvp.12487.

[3] Ryota Akabane, Touko Sato, Atsushi Sakatani, Mizuki Ogawa, Masayoshi Nagakawa, Hirosumi Miyakawa, Yuichi Miyagawa, Hiroyuki Tazaki, and Naoyuki Takemura. Pharmacokinetics of single dose sildenafil orally administered in canine models of chronic embolic pulmonary hypertension. *The Journal of veterinary medical science*, pages 446–451, 02 2020. URL: https://pmc.ncbi.nlm.nih.gov/articles/PMC7192714/, doi:10.1292/jvms.19-0595.

[4] Monica L Andersen and Sergio Tufik. The effects of sildenafil on the respiratory system of patients with obstructive sleep apnea and erectile dysfunction., 05 2018. URL: https://pmc.ncbi.nlm.nih.gov/articles/PMC5940445/, doi:10.5664/jcsm.7138.

[5] Irene Apolloni, Stefano Oricco, Serena Crosara, Giorgia Cavalleri, Marco Poggi, and Cecilia Quintavalla. Short-term effects of pimobendan in dogs with preclinical myxomatous mitral valve disease. *Frontiers in veterinary science*, page 1903502, 08 2026. URL: https://pubmed.ncbi.nlm.nih.gov/42682558/, doi:10.3389/fvets.2026.1903502.

[6] Joseph J. Bass, Asif Nakhuda, Colleen S. Deane, Matthew S. Brook, Daniel J. Wilkinson, Bethan E. Phillips, Andrew Philp, Janelle Tarum, Fawzi Kadi, Ditte Andersen, Amadeo Muñoz Garcia, Ken Smith, Iain J. Gallagher, Nathaniel J. Szewczyk, Mark E. Cleasby, and Philip J. Atherton. Overexpression of the vitamin d receptor (vdr) induces skeletal muscle hypertrophy. *Molecular Metabolism*, 42:101059, 2020. URL: https://www.sciencedirect.com/science/article/pii/S2212877820301332, doi:10.1016/j.molmet.2020.101059.

[7] Harm J Bogaard, Shiro Mizuno, Christophe Guignabert, Aysar A Al Hussaini, Daniela Farkas, Gerrina Ruiter, Donatas Kraskauskas, Elie Fadel, Jeremy C Allegood, Marc Humbert, Anton Vonk Noordegraaf, Sarah Spiegel, Laszlo Farkas, and Norbert F Voelkel. Copper dependence of angioproliferation in pulmonary arterial hypertension in rats and humans. *American journal of respiratory cell and molecular biology*, pages 582–91, 12 2011. URL: https://pmc.ncbi.nlm.nih.gov/articles/PMC3361355/, doi:10.1165/rcmb.2011-0296OC.

[8] M. Borgarelli, J. Abbott, L. Braz-Ruivo, D. Chiavegato, S. Crosara, K. Lamb, I. Ljungvall, M. Poggi, R.A. Santilli, and J. Haggstrom. Prevalence and prognostic importance of pulmonary hypertension in dogs with myxomatous mitral valve disease. *Journal of Veterinary Internal Medicine*, 29, 03 2015. doi:10.1111/jvim.12564.

[9] Isola M Brown, Lukas Diederich, Miranda E Good, Leon J DeLalio, Sara A Murphy, Miriam M Cortese-Krott, Jennifer L Hall, Thu H Le, and Brant E Isakson. Vascular smooth muscle remodeling in conductive and resistance arteries in hypertension. *Arteriosclerosis, thrombosis, and vascular biology*, pages 1969–1985, Sep 2018. URL: https://pmc.ncbi.nlm.nih.gov/articles/PMC6205219/, doi:10.1161/ATVBAHA.118.311229.

[10] E. Carretón, G. Grandi, R. Morchón, F. Simón, B. Passeri, A.M. Cantoni, L. Kramer, and J.A. Montoya-Alonso. Myocardial damage in dogs affected by heartworm disease (dirofilaria immitis): Immunohistochemical study of cardiac myoglobin and troponin i in naturally infected dogs. *Veterinary Parasitology*, 189, 10 2012. URL: https://www.academia.edu/download/104510412/j.vetpar.2012.04.01320230725-1-bctiud.pdf, doi:10.1016/j.vetpar.2012.04.013.

[11] Virginia Luis Fuentes. Use of pimobendan in the management of heart failure. *Veterinary Clinics of North America: Small Animal Practice*, 34, 09 2004. doi:10.1016/j.cvsm.2004.05.018.

[12] Hossein A Ghofrani, Joanna Pepke-Zaba, Joan A Barbera, Richard Channick, Anne M Keogh, Miguel A Gomez-Sanchez, Meinhard Kneussl, and Friedrich Grimminger. Nitric oxide pathway and phosphodiesterase inhibitors in pulmonary arterial hypertension. *Journal of the American College of Cardiology*, 43, 06 2004. doi:10.1016/j.jacc.2004.02.031.

[13] Courtney E. Gorman, Fintan Egan, Francisco Javier Alarcón-López, Jette Jakobsen, Philip McGinnity, and C. Darrin Hulsey. Vitamin d modulates gene expression in four major muscle tissues in atlantic salmon. *Scientific Reports*, 15, 11 2025. URL: https://www.nature.com/articles/s41598-025-22850-1, doi:10.1038/s41598-025-22850-1.

[14] Paul D. Hansen. Airway spasm or collapse? an alternate mechanism of action for an important side effect of sildenafil warrants consideration in patients with tracheobronchomalacia. *The Journal of Pediatrics*, 213, 10 2019. doi:10.1016/j.jpeds.2019.06.019.

[15] Tina Histing, Kerstin Marciniak, Claudia Scheuer, Patric Garcia, Joerg H. Holstein, Moritz Klein, Romano Matthys, Tim

Pohlemann, and Michael D. Menger. Sildenafil accelerates fracture healing in mice. *Journal of Orthopaedic Research*, 29, 06 2011. doi:10.1002/jor.21324.

[16] Fuminobu Ishikura, Shintaro Beppu, Toshiaki Hamada, Bijoy K. Khandheria, James B. Seward, and Ajay Nehra. Effects of sildenafil citrate (viagra) combined with nitrate on the heart. *Circulation*, 102, 11 2000. doi:10.1161/01.cir.102.20.2516.

[17] Lynelle R. Johnson and Joshua A. Stern. Clinical features and outcome in 25 dogs with respiratory-associated pulmonary hypertension treated with sildenafil. *Journal of Veterinary Internal Medicine*, 34, 01 2020. doi:10.1111/jvim.15679.

[18] Suna Jung, Aaron Johnstone, Zehra Khoja, Emmanouil Rampakakis, Pierre Lachapelle, and Pia Wintermark. Sildenafil improves functional and structural outcome of retinal injury following term neonatal hypoxia-ischemia. *Investigative Opthalmology & Visual Science*, 57, 08 2016. doi:10.1167/iovs.16-19385.

[19] Jr. K. E. Pierce, J. T. Bartoe, J. Hauptman, C. Zelinka, A. J. Fischer, and S. M. Petersen-Jones. Sildenafil reduces retinal sensitivity and vision in dogs heterozygous for a pde6a mutation. *Investigative Ophthalmology & Visual Science*, 50, 04 2009. URL: https://iovs.arvojournals.org/article.aspx?articleid=2362984.

[20] Christina C Kao, Samuel H Wedes, Jean W Hsu, Kurt M Bohren, Suzy A Comhair, Farook Jahoor, and Serpil C Erzurum. Arginine metabolic endotypes in pulmonary arterial hypertension. *Pulmonary circulation*, pages 124–34, Mar 2015. URL: https://pmc.ncbi.nlm.nih.gov/articles/PMC4405713/, doi:10.1086/679720.

[21] Byung-Eun Kim, Michelle L. Turski, Yasuhiro Nose, Michelle Casad, Howard A. Rockman, and Dennis J. Thiele. Cardiac copper deficiency activates a systemic signaling mechanism that communicates with the copper acquisition and storage organs. *Cell Metabolism*, 11, 05 2010. doi:10.1016/j.cmet.2010.04.003.

[22] Cem Yaln Klnç, Selahattin Özcan, Ethem Acar, UUx011f[bad vv=287]ur Tiftikçi, Serkan Aykut, and BarUx015f[bad vv=351] Klnç. Effects of sildenafil on the inflammatory and repair phase of bone healing speed in a rat model. *Carbone Editore*, 11 2020. URL: https://acikerisim.mu.edu.tr/xmlui/handle/20.500.12809/3183.

[23] Ekaterina Legchenko, Philippe Chouvarine, Fatimunnisa Qadri, Edgar Specker, Marc Nazare, Radoslaw Wesolowski, Susann Matthes, Michael Bader, and Georg Hansmann. Novel tryptophan hydroxylase inhibitor tpt-001 reverses pah, vascular remodeling, and proliferative-proinflammatory gene expression. *JACC. Basic to translational science*, pages 890–902, 06 2024. URL: https://pubmed.ncbi.nlm.nih.gov/39170954/, doi:10.1016/j.jacbts.2024.04.006.

[24] Melissa A Lyle, Jonathan P Davis, and Frank V Brozovich. Regulation of pulmonary vascular smooth muscle contractility in pulmonary arterial hypertension: Implications for therapy. *Frontiers in physiology*, page 614, 08 2017. URL: https://pmc.ncbi.nlm.nih.gov/articles/PMC5572347/, doi:10.3389/fphys.2017.00614.

[25] Imke Maerz. Clinical and diagnostic imaging findings in 37 rescued dogs with heartworm disease in germany. *Veterinary Parasitology*, 283:109156, 2020. URL: https://www.sciencedirect.com/science/article/pii/S0304401720301369, doi:10.1016/j.vetpar.2020.109156.

[26] Mike J Marchywka. Happy again : Possible canine riboflavin deficiency. techreport MJM-2022-009, not institutionalized, independent, 306 Charles Cox , Canton GA 30115, 3 2022. URL: https://www.researchgate.net/publication/359504498_Happy_Again_Possible_Canine_Riboflavin_Deficiency.

[27] Mike J Marchywka. Copper supplementation in dogs: Listen to her heart everybody's got a hungry heart. techreport MJM-2024-010, not institutionalized, independent, 157 Zachary Drive Talking Rock GA 30175 GA, 7 2025. URL: https://www.researchgate.net/publication/393240388_Copper_Supplementation_in_Dogs, doi:10.5281/zenodo.15785347.

[28] Mike J Marchywka. Optimization of a dog diet with various supplements including fatty acid sources : Cause and effect, chain of events. techreport MJM-2025-004, not institutionalized, independent, 157 Zachary Dr Talking Rock GA 30175 USA, 5 2026. URL: https://www.researchgate.net/publication/405251759_Optimization_of_a_Dog_Diet_with_Various_Supplements_Including_Fatty_acid_Sources_Cause_and_E_ect_Chain_of_Events, doi:10.5281/zenodo.20387914.

[29] M.J. Marchywka. Canine heartworm treated with doxycycline, ivermectin and various supplements. Technical Report MJM-2019-001, not institutionalized , independent, 306 Charles Cox , Canton GA 30115, March 2021. May be recycled in appropriate media. URL: https://www.researchgate.net/publication/350442384_Canine_Heartworm_Treated_with_Doxycycline_Ivermectin_and_Various_Supplements.

[30] Maximilian M. Menger, Maximilian Emmerich, Claudia Scheuer, Sandra Hans, Benedikt J. Braun, Steven C. Herath, Mika F. Rollmann, Michael D. Menger, Matthias W. Laschke, and Tina Histing. Sildenafil delays bone remodeling of fractured femora in aged mice by reducing the number and activity of osteoclasts within the callus tissue. *Biomedicine & Pharmacotherapy*, 173:116291, 2024. URL: https://www.sciencedirect.com/science/article/pii/S0753332224001720, doi:10.1016/j.biopha.2024.116291.

[31] Ian Morecroft, Yvonne Dempsie, Michael Bader, Diego J. Walther, Katarina Kotnik, Lynn Loughlin, Margaret Nilsen, and Margaret R. MacLean. Effect of tryptophan hydroxylase 1 deficiency on the development of hypoxia-induced pulmonary hypertension. *Hypertension*, 49, 01 2007. doi:10.1161/01.hyp.0000252210.58849.78.

[32] Maria Mupanomunda, Jeffrey F. Williams, Charles D. Mackenzie, and Lana Kaiser. *Dirofilaria immitis*: heartworm infection alters pulmonary artery endothelial cell behavior. *Journal of Applied Physiology*, 82, 02 1997. doi:10.1152/jappl.1997.82.2.389.

[33] Fiona Murray, Margaret R MacLean, and Nigel J Pyne. Increased expression of the cgmp-inhibited camp-specific (pde3) and cgmp binding cgmp-specific (pde5) phosphodiesterases in models of pulmonary hypertension. *British Journal of Pharmacology*, 137(8):1187–1194, 2002. URL: https://onlinelibrary.wiley.com/doi/abs/10.1038/sj.bjp.0704984, arXiv:https://onlinelibrary.wiley.com/doi/pdf/10.1038/sj.bjp.0704984, doi:10.1038/sj.bjp.0704984.

[34] Bence Nagy, Chandran Nagaraj, Andreas Meinitzer, Rita Papp, Vasile Foris, Bahil Ghanim, Grazyna Kwapiszewska, Gabor Kovacs, Walter Klepetko, Thomas R. Pieber, Harald Mangge, Horst Olschewski, and Andrea Olschewski. An intrinsic tryptophan metabolite acts as pulmonary vasodilator in pulmonary hypertension. *The FASEB Journal*, 31, 04

2017. doi:10.1096/fasebj.31.1_supplement.1073.8.

[35] Telma M Nakata, Ryou Tanaka, Rieko Yoshiyuki, Toshiharu Fukayama, Seijiro Goya, and Ryuji Fukushima. Effects of single drug and combined short-term administration of sildenafil, pimobendan, and nicorandil on right ventricular function in rats with monocrotaline-induced pulmonary hypertension. *Journal of cardiovascular pharmacology*, pages 640–8, Jun 2015. URL: https://pmc.ncbi.nlm.nih.gov/articles/PMC4461396/pdf/jcvp-65-640.pdf, doi:10.1097/FJC.0000000000000236.

[36] Telma Mary Nakata, Kazuhiko Suzuki, Akiko Uemura, Kazumi Shimada, and Ryou Tanaka. Contrasting effects of inhibition of phosphodiesterase 3 and 5 on cardiac function and interstitial fibrosis in rats with isoproterenol-induced cardiac dysfunction. *Journal of Cardiovascular Pharmacology*, 73, 2019. doi:10.1097/fjc.0000000000000652.

[37] Maureen S. Oldach, Yu Ueda, Eric S. Ontiveros, Samantha L. Fousse, Lance C. Visser, and Joshua A. Stern. Acute pharmacodynamic effects of pimobendan in client-owned cats with subclinical hypertrophic cardiomyopathy. *BMC Veterinary Research*, 17(1):89, Feb 2021. doi:10.1186/s12917-021-02799-9.

[38] Romain Pariaut, Seung Woo Jung, Jorge Vila, and Daniel K. Newhard. Resolution of caval syndrome during initial hemodynamic stabilization in dogs with heartworm disease. *Journal of Veterinary Emergency and Critical Care*, 30, 05 2020. doi:10.1111/vec.12948.

[39] Patsie Polly and Timothy C. Tan. The role of vitamin d in skeletal and cardiac muscle function. *Frontiers in Physiology*, 5, 04 2014. doi:10.3389/fphys.2014.00145.

[40] Joseph R. Prohaska and Lois J. Heller. Calcium reintroduction decreases viability of cardiac myocytes from copper-deficient rats1. *The Journal of Nutrition*, 129(10):1842–1845, 1999. URL: https://www.sciencedirect.com/science/article/pii/S0022316623021739, doi:10.1093/jn/129.10.1842.

[41] Tanmoy Rana. *Fundamentals of Veterinary Pathophysiology*. CRC Press, 06 2025. URL: https://www.google.com/books/edition/Fundamentals_of_Veterinary_Pathophysiolo/wRtbEQAAQBAJ?hl=en&gbpv=1&dq=heartworm+mmvd++pimobendan+incidence+++tricuspid+&pg=PA119&printsec=frontcover.

[42] Michela C. Rebsamen, Jianxin Sun, Anthony W. Norman, and James K. Liao. 1upalpha,25-dihydroxyvitamin d $_3$ induces vascular smooth muscle cell migration via activation of phosphatidylinositol 3-kinase. *Circulation Research*, 91, 07 2002. doi:10.1161/01.res.0000025269.60668.0f.

[43] Karun Saetang and Sirilak Disatian Surachetpong. Short-term effects of sildenafil in the treatment of dogs with pulmonary hypertension secondary to degenerative mitral valve disease. *Veterinary world*, pages 2260–2268, 10 2020. URL: https://pmc.ncbi.nlm.nih.gov/articles/PMC7704324/, doi:10.14202/vetworld.2020.2260-2268.

[44] Meike Sambale, Starlee Lively, Osvaldo Espin-Garcia, Pratibha Potla, Chiara Pastrello, Sarah Bdecker, Linda Wessendorf, Simon Kleimann, Peter Paruzel, Rojiar Asgarian, Alexandra Tosun, Johanna Intemann, Jessica Bertrand, Francesco Dell'Accio, Mohit Kapoor, Thomas Pap, and Joanna Sherwood. Trpc1 links calcium signaling to cellular senescence in the protection against posttraumatic osteoarthritis. *JCI insight*, 12 2024. URL: https://pmc.ncbi.nlm.nih.gov/articles/PMC11948585/, doi:10.1172/jci.insight.182103.

[45] A. Sebkhi, Julian W. Strange, Steven C. Phillips, John Wharton, and Martin R. Wilkins. Phosphodiesterase type 5 as a target for the treatment of hypoxia-induced pulmonary hypertension. *Circulation*, 107, 07 2003. doi:10.1161/01.cir.0000074226.20466.b1.

[46] B. Serrano-Parreño, E. Carretón, A. Caro-Vadillo, S. Falcón-Cordón, Y. Falcón-Cordón, and J.A. Montoya-Alonso. Pulmonary hypertension in dogs with heartworm before and after the adulticide protocol recommended by the american heartworm society. *Veterinary Parasitology*, 236, 03 2017. doi:10.1016/j.vetpar.2017.02.001.

[47] Catherine E Simpson, Anjira S Ambade, Robert Harlan, Aurelie Roux, Susan Aja, David Graham, Ami A Shah, Laura K Hummers, Anna R Hemnes, Jane A Leopold, Evelyn M Horn, Erika S Berman-Rosenzweig, Gabriele Grunig, Micheala A Aldred, John Barnard, Suzy A Comhair, W Wilson Tang, Megan Griffiths, Franz Rischard, Robert P Frantz, Serpil C Erzurum, Gerald J Beck, Nicholas S Hill, Stephen C Mathai, Paul M Hassoun, and Rachel L Damico. Kynurenine pathway metabolism evolves with development of preclinical and scleroderma-associated pulmonary arterial hypertension. *American journal of physiology. Lung cellular and molecular physiology*, pages L617–L627, 10 2023. URL: https://pubmed.ncbi.nlm.nih.gov/37786941/, doi:10.1152/ajplung.00177.2023.

[48] C T Sousa, T S Brito, F B Lima, R B Siqueira, P C Magalhaes, A M Lima, A A Santos, and A Havt. Sildenafil decreases rat tracheal hyperresponsiveness to carbachol and changes canonical transient receptor potential gene expression after antigen challenge. *Brazilian journal of medical and biological research = Revista brasileira de pesquisas medicas e biologicas*, pages 562–72, 05 2011. URL: https://pubmed.ncbi.nlm.nih.gov/21537608/, doi:10.1590/s0100-879x2011007500056.

[49] S.S. Tjostheim, H.B. Kellihan, K.A. Grint, and R.L. Stepien. Effect of sildenafil and pimobendan on intracardiac heartworm infections in four dogs. *Journal of Veterinary Cardiology*, 23:96–103, 2019. URL: https://www.sciencedirect.com/science/article/pii/S1760273418301383, doi:10.1016/j.jvc.2019.02.001.

[50] S.S. Tjostheim, H.B. Kellihan, K.A. Grint, and R.L. Stepien. Effect of sildenafil and pimobendan on intracardiac heartworm infections in four pdogs. *Journal of Veterinary Cardiology*, 23, 06 2019. doi:10.1016/j.jvc.2019.02.001.

[51] Weronika Topya-Putowska, Micha Tomaszewski, Andrzej Wysokiski, and Andrzej Tomaszewski. Echocardiography in pulmonary arterial hypertension: Comprehensive evaluation and technical considerations. *Journal of clinical medicine*, 07 2021. URL: https://pmc.ncbi.nlm.nih.gov/articles/PMC8348437/, doi:10.3390/jcm10153229.

[52] Erik Verbeken, Karin Sipido, Paul Herijgers, Kenneth D. Bloch, Stefan P. Janssens, Peter Pokreisz, Sara Vandenwijngaert, Virginie Bito, An Van den Bergh, Ilse Lenaerts, Cornelius Busch, Glenn Marsboom, Olivier Gheysens, Pieter Vermeersch, Liesbeth Biesmans, Xiaoshun Liu, Hilde Gillijns, Marijke Pellens, Alfons Van Lommel, Emmanuel Buys, Luc Schoonjans, and Johan Vanhaecke. Ventricular phosphodiesterase-5 expression is increased in patients with advanced heart failure and contributes to adverse ventricular remodeling after myocardial infarction in mice. *Circulation*, 119, 01 2009. doi:

10.1161/circulationaha.108.822072.

[53] Cong Wang, Jun Wang, Lan Zhao, Yuexiu Wang, Jie Liu, Luping Shi, Meng Xu, and Chen Wang. Sildenafil inhibits human pulmonary artery smooth muscle cell proliferation by decreasing capacitative ca2+ entry. *Journal of pharmacological sciences*, pages 71–8, Sep 2008. URL: https://pubmed.ncbi.nlm.nih.gov/18818482/, doi:10.1254/jphs.08069fp.

[54] Jian Wang, Kai Yang, Lei Xu, Yi Zhang, Ning Lai, Hua Jiang, Yajie Zhang, Nanshan Zhong, Pixin Ran, and Wenju Lu. Sildenafil inhibits hypoxia-induced transient receptor potential canonical protein expression in pulmonary arterial smooth muscle via cgmp-pkg-ppargamma axis. *American journal of respiratory cell and molecular biology*, pages 231–40, Aug 2013. URL: https://pubmed.ncbi.nlm.nih.gov/23526219/, doi:10.1165/rcmb.2012-0185OC.

[55] Jessica L Ward, Efrem Z Kussin, Melissa A Tropf, Sandra P Tou, Teresa C DeFrancesco, and Bruce W Keene. Retrospective evaluation of the safety and tolerability of pimobendan in cats with obstructive vs nonobstructive cardiomyopathy. *Journal of veterinary internal medicine*, pages 2211–2222, 10 2020. URL: https://pmc.ncbi.nlm.nih.gov/articles/PMC7694854/, doi:10.1111/jvim.15920.

[56] Mariko Yata, Teresa C. DeFrancesco, John D. Bonagura, and Mark G. Papich. Population pharmacokinetics of sildenafil in dogs with naturally occurring pulmonary hypertension. *Journal of Veterinary Pharmacology and Therapeutics*, 49, 05 2026. doi:10.1111/jvp.70057.

ACKNOWLEDGMENTS

1. Pubmed eutils facilities and the basic research it provides.

2. Free software including Linux, R, LaTex etc.

3. Thanks everyone who contributed incidental support.

Appendix A: Statement of Conflicts

No specific funding was used in this effort and there are no relationships with others that could create a conflict of interest. I would like to develop these ideas further and have obvious bias towards making them appear successful. Barbara Cade, the dog owner, has worked in the pet food industry but this does not likely create a conflict. We have no interest in the makers of any of the products named in this work.

Appendix B: About the Authors and Facility

This work was performed at a dog rescue run by Barbara Cade and housed in rural Georgia. The author of this report ,Mike Marchywka, has a background in electrical engineering and has done extensive research using free online literature sources. I hope to find additional people interested in critically examining the results and verify that they can be reproduced effectively to treat other dogs.

Appendix C: Symbols, Abbreviations and Colloquialisms

TERM definition and meaning

Appendix D: General caveats and disclaimer

This document was created in the hope it will be interesting to someone including me by providing information about some topic that may include personal experience or a literature review or description of a speculative theory or idea. There is no assurance that the content of this work will be useful for any paricular purpose.

All statements in this document were true to the best of my knowledge at the time they were made and every attempt is made to assure they are not misleading or confusing. However, information provided by others and observations that can be manipulated by unknown causes ("gaslighting") may be misleading. Any use of this information should be preceded by validation including replication where feasible. Errors may enter into the final work at every step from conception and research to final editing.

Documents labelled "NOTES" or "not public" contain substantial informal or speculative content that may be terse and poorly edited or even sarcastic or profane. Documents labelled as "public" have generally been edited to be more coherent but probably have not been reviewed or proof read.

Generally non-public documents are labelled as such to avoid confusion and embarassment and should be read with that understanding.

Appendix E: Citing this as a tech report or white paper

Note: This is mostly manually entered and not assured to be error free.

This is tech report MJM-2026-002.

Version	Date	Comments
0.01	2026-07-09	Create from empty.tex template
-	November 12, 2026	version 0.00 MJM-2026-002
1.0	20xx-xx-xx	First revision for distribution

Released versions,

build script needs to include empty releases.tex

Version	Date	URL

@techreport{marchywka-MJM-2026-002,
filename ={happypill} ,
run-date ={November 12, 2026} ,
title ={Sildenafil Seems Beneficial in Dog with Heartworm 8 years ago } ,
subtitle ={Ask Your Veterinanarian about Sildenafil to keep heart from beating like a big bass drum : The Happy Pill} ,
author ={Mike J Marchywka } ,
type ={techreport} ,
name ={marchywka-MJM-2026-002} ,
number ={MJM-2026-002} ,
version ={0.00} ,
institution ={not institutionalized, independent } ,
address ={ 157 Zachary Dr Talking Rock GA 30175 USA} ,
date ={November 12, 2026} ,
startdate ={2026-07-09} ,
day ={12} ,
month ={11} ,
year ={2026} ,
author1email ={marchywka@hotmail.com} ,
contact ={marchywka@hotmail.com} ,
author1id ={orcid.org/0000-0001-9237-455X} ,
pages ={ 15}
}

Supporting files. Note that some dates,sizes, and md5's will change as this is rebuilt.

This really needs to include the data analysis code but right now it is auto generated picking up things from prior build in many cases

```
2703 Nov 9 19:35 comment.cut f995244b5e95cab8bb975bbef4509f63
11991 Nov 9 19:35 happypill.aux cd0323e9cc1c07ee55b8d65b5cf81497
24973 Nov 9 19:35 happypill.bbl 1214d5e49e84d5447ecda3d0526ebdfd
230174 Nov 9 19:35 happypill.bib f3d786f13fb0e32f9804dd9f4d5a9960
1541 Nov 9 19:35 happypill.blg 025a319781167275dca6a8dd47f5d162
0 Nov 9 19:36 happypill.bundle_checksums d41d8cd98f00b204e9800998ecf8427e
25702 Nov 9 19:35 happypill.fls e6456bdb367df165da750755ebfe7542
3 Nov 9 19:35 happypill.last_page 367764329430db34be92fd14a7a770ee
51081 Nov 9 19:35 happypill.log 8c7d4e62d1fc39898b9e8591fe4146ce
0 Nov 9 19:35 happypillNotes.bib d41d8cd98f00b204e9800998ecf8427e
3439 Nov 9 19:35 happypill.out 6d5e829931e5b61b0498f89fca562e27
1593472 Nov 9 19:35 happypill.pdf d6c6ea1374437394a3e6a0c68f478296
36932 Nov 9 19:35 happypill.tex 9e0e779f884d4e70019505129138b3d4
1636 Nov 9 19:35 happypill.toc 50af2c959b61508dcde702927163655f
51024 Nov 2 08:34 /home/documents/latex/bib/mjm_tr.bib abfb7d823c19af3621a4ccd8acbc2dbf
50862 May 26 20:04 /home/documents/latex/bib/releases.bib 2991cd44851badc4c219b893cfe74e2c
7331 Jan 24 2019 /home/documents/latex/pkg/fltpage.sty 73b3a2493ca297ef0d59d6c1b921684b
7434 Oct 21 1999 /home/documents/latex/pkg/lgrind.sty ea74beead1aa2b711ec2669ba60562c3
1069 Oct 15 2021 /home/documents/latex/share/includes/disclaimer-gaslight.tex 94142
    bbe063984d082bff3b400abe0fb
425 Oct 11 2020 /home/documents/latex/share/includes/disclaimer-status.tex b276f09e06a3a9114f927e4199f379f7
3927 May 2 2024 /home/documents/latex/share/includes/mjmaddbib.tex d58183f98615737b38f9d6e03fc064de
117 Oct 16 2023 /home/documents/latex/share/includes/mjmlistings.tex c1c3bd564b7fb321b4d8f223c7d3cde3
4867 Jun 23 2025 /home/documents/latex/share/includes/mycommands.tex d78deef4710745e9b4b29511fd3b610d
1031 Nov 8 2025 /home/documents/latex/share/includes/myrevtexheaders.tex 79e40ba4aee901851cf9a06010aed8c2
2919 Jun 9 2024 /home/documents/latex/share/includes/myskeletonpackages.tex 08
    a01c33af793bfeb936c6684d2e792c
1538 Aug 14 2021 /home/documents/latex/share/includes/recent_template.tex 49763d2c29f74e4b54fa53b25c2cc439
7217 May 15 2023 /home/documents/latex/share/overrides/mol2chemfig.sty 5aa81c197d462c2153a794ccee9881ef
967684 Nov 9 11:56 keep/happy2020_12_16.jpg 4ddbc0fb0ba1dd9e229f355c9895f7fe
10796559 Nov 9 11:55 keep/happy2026_11_9.jpg c36f52853a4003722989961684d6c53f
6675 Nov 9 19:26 keep/happyclaireweght.pdf 06a9f242712edec68bc25b65591af216
```

```
2926 Jul 11 05:39 keep/Pimobendan.pdf a09d7df3f3dd813f1f9478ead8b9cc33
2680 Jul 11 05:33 keep/Sildenafil_structure.pdf 98aa83f1a3c43ae21d56e2ddadcc340d
197360 Oct 15 13:39 non_pmc_happypill.bib 10fab9720f9832552d2373bddabc1f2b
32398 Oct 15 13:16 pmc_happypill.bib 719adb30bb4cc2511756193139e907dd
413 Jul 9 04:57 releases.tex 56213b8bd7e164dd6e668b62f5acf868
33495 Jan 30 2023 /usr/share/texlive/texmf-dist/bibtex/bst/urlbst/plainurl.bst 46
    cfb45e24a877059f9f7e142c7fc61c
165211 Jul 10 2025 /var/lib/texmf/fonts/map/pdftex/updmap/pdftex.map 6b08d096f3d0fe5ff6b266061a2b45e0
5712750 Jul 10 2025 /var/lib/texmf/web2c/luahbtex/lualatex.fmt a41ebf2b4a8fce76020b8e7c277eca3a
1593472 Nov 9 19:35 happypill.pdf d6c6ea1374437394a3e6a0c68f478296
```