

Figure 1: Real Medical Images Across Modalities

CT (DICOM)
GE Medical, 128×128



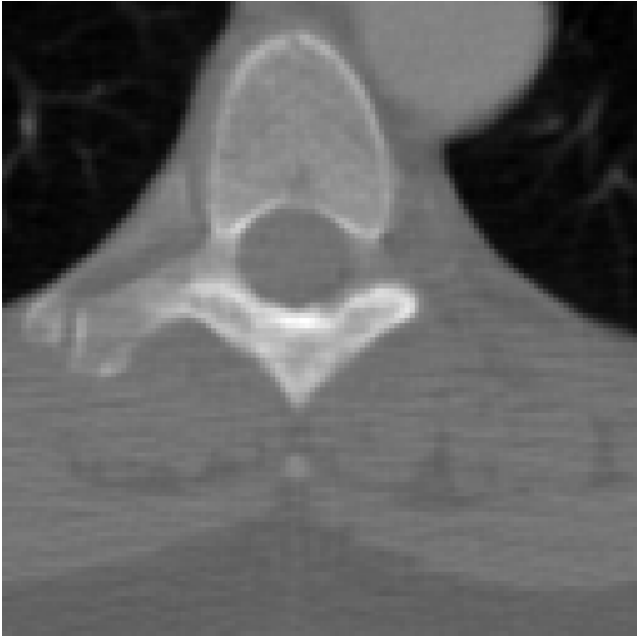

MRI (DICOM)
Toshiba, 64×64



Retinal Fundus
scikit-image, 1411×1411



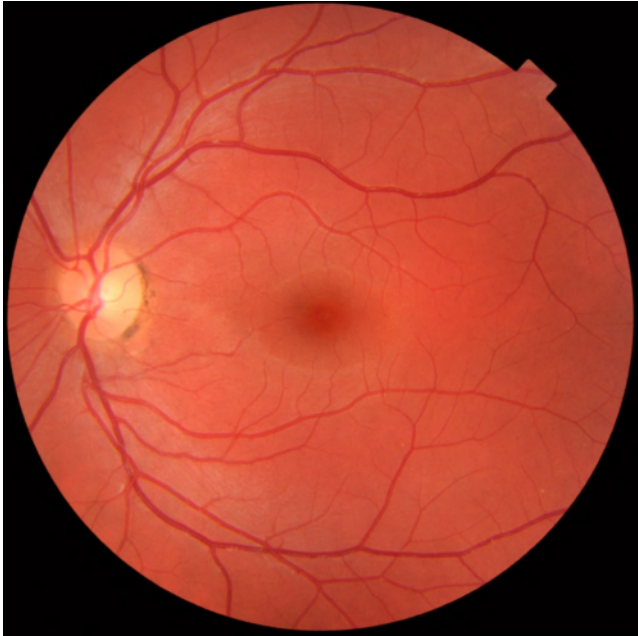

IHC Tissue
scikit-image, 512×512



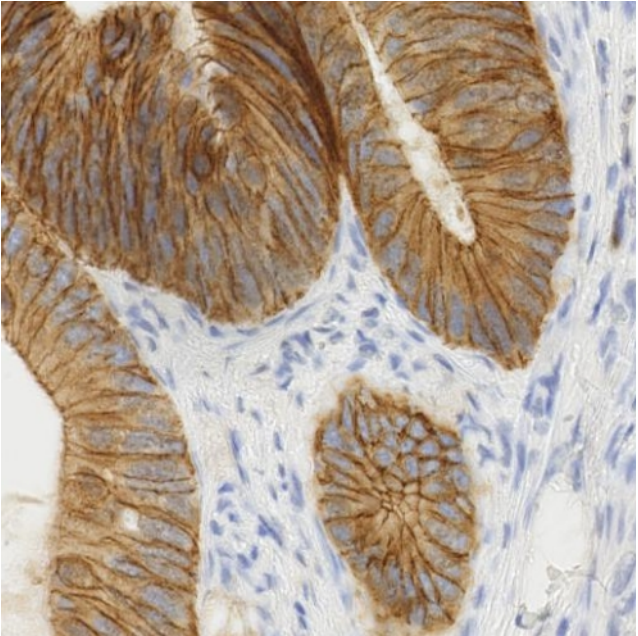

Cell Microscopy
Fluorescence, 660×550



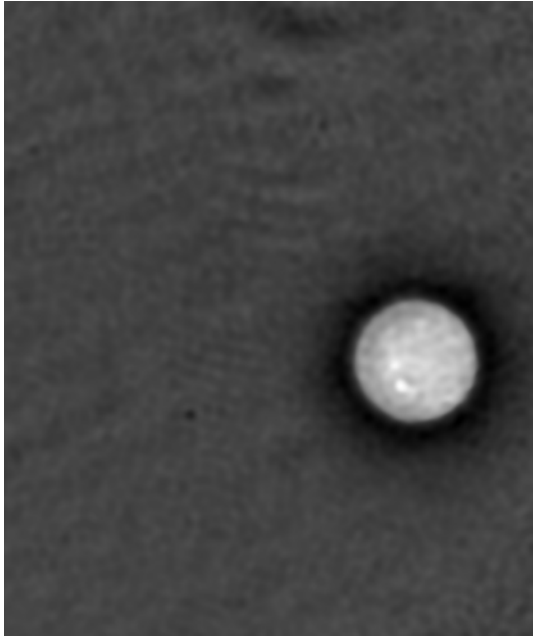

Shepp-Logan Phantom
(synthetic CT test image)



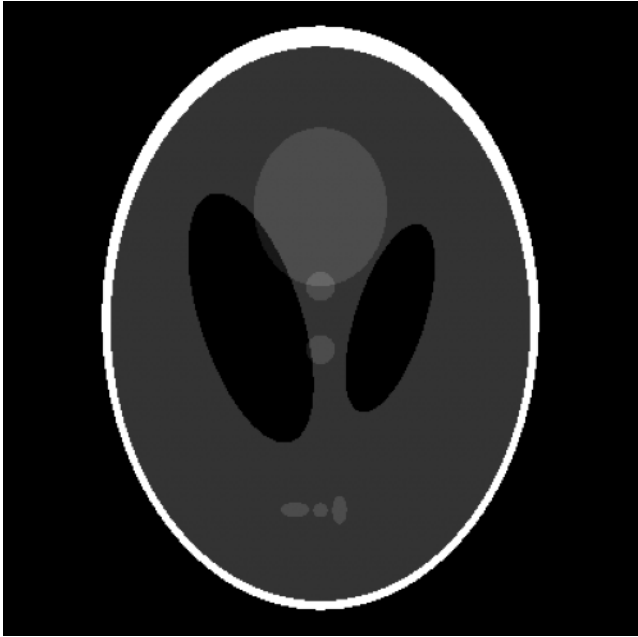

Natural: Astronaut
scikit-image, 512×512



Natural: Coffee
scikit-image, 400×600

