

Case 2 - True: SEK | Predicted: SEK (p=0.84) - CORRECT

Dermoscopic image



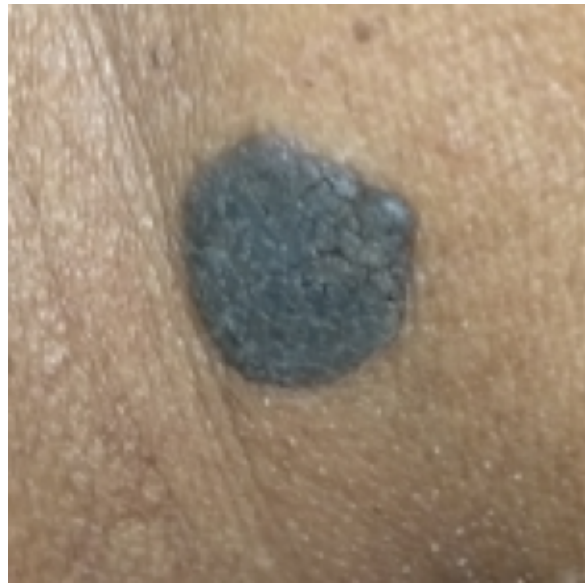

Grad-CAM (predicted class)

