Case 3 - True: ACK | Predicted: SEK (p=0.25) - INCORRECT

Dermoscopic image



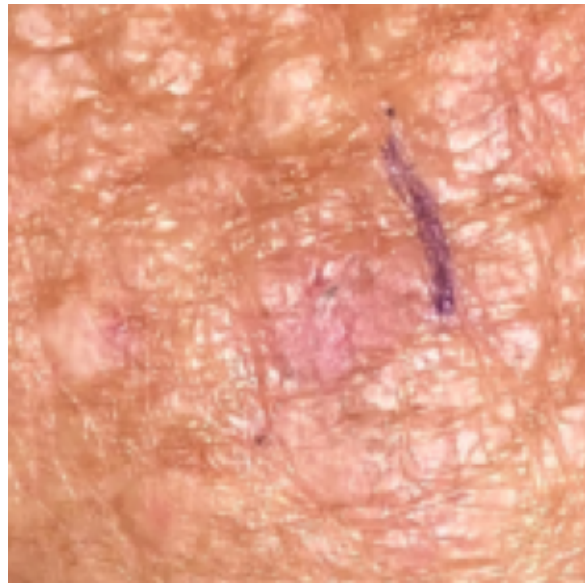

Grad-CAM (predicted class)

