

Undergraduate Dentistry

Oral Medicine & Pathology Study Pack

CharaNas Dentistry Bot — Specialty Notes

Expanded notes with original schematic figures for revision. These are educational drawings inspired by standard undergraduate teaching themes, not copied textbook plates. Always follow your faculty curriculum and latest guidelines.

Section	Focus
1	Core concepts in Oral Medicine & Pathology
2	Clinical presentation patterns
3	Investigations and decision-making
4	Treatment principles and complications
5	Ward/clinic checklist and book anchors
6	Quick pearls from the bot notes
7	Recommended book sources

1. Core concepts in Oral Medicine & Pathology

This pack summarizes high-yield undergraduate themes in oral medicine & pathology for clinic and exams.

Link anatomy and disease process to diagnosis, then to the safest first management step.

Always correlate history, exam, and special tests (vitality, probing, radiographs) before irreversible treatment.

Figure: Skin layers (schematic)



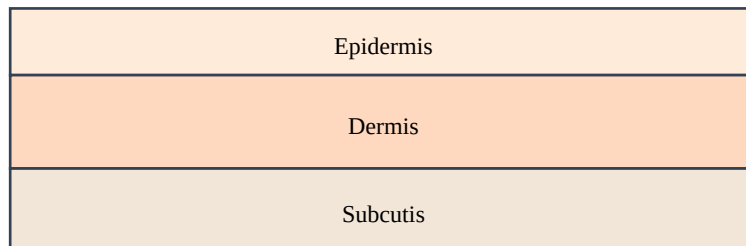

Depth matters: impetigo (epidermis) vs cellulitis (deeper soft tissue)

Schematic figure for learning — verify details in your recommended textbooks.

Revision prompts

- Explain this section aloud in 60 seconds as if teaching a junior student about oral medicine & pathology.
- List 3 red flags that would make you escalate care urgently.
- Name 2 investigations and 2 initial management steps you would consider first.

2. Clinical presentation patterns

Common presentations in oral medicine & pathology should be recognized early, including red-flag emergencies.

Use localized vs spreading infection signs, pain patterns, and systemic features to triage urgency.

Document findings clearly; consent discussions should include material risks for the procedure planned.

Revision prompts

- Explain this section aloud in 60 seconds as if teaching a junior student about oral medicine & pathology.
- List 3 red flags that would make you escalate care urgently.
- Name 2 investigations and 2 initial management steps you would consider first.

3. Investigations and decision-making

Choose tests that change management. Avoid unnecessary radiation (ALARA) and unnecessary invasive steps.

Vitality testing, periodontal charting, sensibility tests, and appropriate imaging are specialty-dependent tools.

Re-evaluate after initial therapy; many dental diseases need staged care rather than one-visit definitive treatment.

Figure: Imaging choice idea



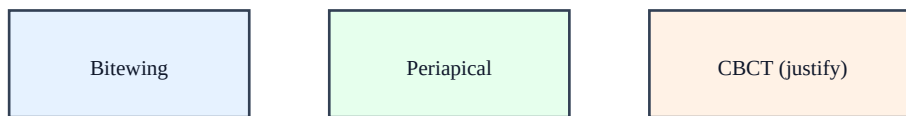

ALARA: start with lowest dose that answers the clinical question

Schematic figure for learning — verify details in your recommended textbooks.

Revision prompts

- Explain this section aloud in 60 seconds as if teaching a junior student about oral medicine & pathology.
- List 3 red flags that would make you escalate care urgently.
- Name 2 investigations and 2 initial management steps you would consider first.

4. Treatment principles and complications

Know common complications and how to prevent them: nerve injury, bleeding, pulp exposure, perio abscess, failed endodontics, ORN/MRONJ risk contexts.

Infection control, isolation (rubber dam), and atraumatic technique are cross-cutting safety skills.

Refer early when pathology, airway risk, or surgical complexity exceeds your setting.

Revision prompts

- Explain this section aloud in 60 seconds as if teaching a junior student about oral medicine & pathology.
- List 3 red flags that would make you escalate care urgently.
- Name 2 investigations and 2 initial management steps you would consider first.

5. Ward/clinic checklist and book anchors

Checklist: medical history (bleeding, bisphosphonates, radiotherapy, diabetes), allergies, vitals if unwell, focused exam, justified imaging, consent.

Prevention counseling (hygiene, diet, fluoride, tobacco/alcohol) belongs in almost every plan.

Primary references: Oral and Maxillofacial Pathology — Neville; Cawson's Essentials of Oral Pathology; Oral Medicine — Odell.

Revision prompts

- Explain this section aloud in 60 seconds as if teaching a junior student about oral medicine & pathology.
- List 3 red flags that would make you escalate care urgently.
- Name 2 investigations and 2 initial management steps you would consider first.

6. Quick pearls

High-yield reminders packaged with this specialty in the CharaNas bot:

1. Aphthae on non-keratinized mucosa; HSV often keratinized.
2. Leukoplakia: non-wipeable white patch — risk stratify/biopsy.
3. Tobacco + alcohol raise SCC risk.
4. Nonhealing ulcer >2 weeks needs biopsy.
5. Candida: look for risk factors and wipeable plaques.
 - Link symptoms → anatomy/physiology → investigation → first management step.
 - Write one OSCE-style explanation for a common presentation in this specialty.
 - After reading, do the bot Short MCQ and Case-based Question for active recall.

7. Recommended book sources

Standard undergraduate references commonly used internationally. Use the edition your college recommends. Figures in commercial textbooks are copyrighted; use library/licensed access for full plates and photographs.

#	Reference
1	Oral and Maxillofacial Pathology — Neville
2	Cawson's Essentials of Oral Pathology
3	Oral Medicine — Odell

How to study with this PDF: read one section → sketch the figure from memory → answer bot MCQs/cases → review mistakes → revisit the matching section.

Disclaimer: educational aid only; not a substitute for clinical guidelines, faculty teaching, or licensed textbooks.