

MEDICAL EXAMINATION REPORT

Control No.: 147

Name : GONZAGA, RAMON JR. NONO		Date : July 15, 2026	
Address :		Date of Birth : 06/22/1990	
Company : FINASTRA PHILIPPINES, INC.		Civil Status : Single	
Nature of Examination () Pre-Employment (✓) Annual Physical Examination () Others		Age : 36 Sex : Male	
Present Illness : NO SUBJECTIVE COMPLAINT			
Past Medical History : PNEUMONIA			
Family History : DIABETES MELLITUS; HYPERTENSION			
Personal & Social History : NON-SMOKER, NON-DRINKER OF ALCOHOLIC BEVERAGES			
Physical Examination		BP - 120/80 mmHg	Height - 164.5 cm.
		PR - 71 bpm	Weight - 75.4 kg.
		BMI - 27.8	Visual Acuity (Right) - 20/20 (Left) - 20/20
Findings	(-) (+)	Remarks	
A. General Appearance, Body Built		X RR 18; TEMP 36.2 DEGREES CELSIUS	
B. Skin	X		
C. Head and Eyes	X		
D. Ears, Nose and Throat	X		
E. Neck	X		
F. Lungs	X		
G. Breast	X		
H. Chest	X		
I. Heart	X		
J. Abdomen Liver Spleen	X		
K. Rectal		NOT DONE	
L. Genitals		NOT DONE	
M. Extremities	X		
N. Back	X		
O. Neurology	X		
Dental Remarks :			
Diagnostic Examination			
Laboratory	Laboratory No.	Remarks	
Complete Blood Count		NORMAL	
Urinalysis (Urine)		NORMAL	
Fecalysis (Stool)			
Blood Chem		FBS=NORMAL; CHOLESTEROL=228.00 MG/DL; BUN=NORMAL; CREA=NORMAL	
Chest X-Ray :		NORMAL CHEST STUDY.	
12-L ECG : SINUS BRADYCARDIA, INCOMPLETE RIGHT BUNDLE BRANCH BLOCK			
Others :			
Clinical Assessment 1.) OBESE CLASS I (BMI = 27.8) 2.) HYPERCHOLESTEROLEMIA			
Recommendation 1.) DECREASE BODY WEIGHT. ADVISE LOW CALORIE DIET. ENGAGE IN MODERATE EXERCISE FOR AT LEAST 30 MINUTES A DAY. LIFESTYLE CHANGE ENCOURAGED. CONSULT PRIMARY CARE / COMPANY PHYSICIAN FOR NUTRITIONAL / WEIGHT MANAGEMENT. 2.) ENCOURAGE LOW-FAT DIET. ENGAGE IN MODERATE EXERCISE FOR AT LEAST 30 MINUTES A DAY. FOLLOW-UP AFTER 6 WEEKS FOR REPEAT LIPID PROFILE DETERMINATION. CONSULT INTERNIST FOR CLINICAL CORRELATION. 3.) LIFESTYLE MODIFICATION AND REGULAR BLOOD PRESSURE MONITORING. 4.) CONSULT PRIMARY CARE/ COMPANY PHYSICIAN FOR CLINICAL CORRELATION OF ECG FINDINGS. FOR POSSIBLE CARDIOLOGY REFERRAL.			

Patient's Signature

JOHN REGINALD PIANO, M.D.
Medical Examiner

JENNICA MARIE A. MIGUEL, M.D.
Medical Evaluator



Sta. Rosa - 2nd Floor, Carvajal
Bldg. 2, National Highway
Balibago City of Sta. Rosa, Laguna

Alabang - 2F Sycamore
ARCS 1 Building Buencamino
St., Alabang Muntinlupa City

Ortigas - GF 16, 18, 19, 20
AIC Grande Tower, Sapphire Rd.,
Ortigas Center, Pasig City

Quezon City - 2F PCS Bldg.,
992 EDSA, Quezon City

Makati City - 6F Filomena Bldg.
#104 Amoroso St., Legaspi
Village, Makati City

Cebu City - Unit 203 TGU Tower,
Blk 1 Lot 6 & 7 Phase 1 Asiatown,
IT Park Apas, Cebu City

Manila - 5th Floor, Times Plaza
Bldg., Taft cor. U.N. Ave.,
Ermita, Manila

Calamba SQA - Unit 201-203
SQA Corp. Center Brgy 1, Nat'l
Highway Crossing, Calamba, Laguna

NAME: GONZAGA, RAMON JR. NONO

REQ. PHYSICIAN:

COMPANY: FINASTRA PHILIPPINES, INC.

LAB No: 147

DATE: 7/15/2026

AGE: 36

SEX: MALE

HEMATOLOGY

Hemoglobin	<u>147</u>	Male : 135 -180 g/l Female : 120 - 160 g/l	Differential Count :	
Hematocrit	<u>0.45</u>	Male : 0.40 - 0.54 Female : 0.36 - 0.47	Neutrophils	<u>0.43</u> 0.50 - 0.65
RBC Count	<u>4.85</u>	Male : 4.5 - 6.0 x 10 ¹² /L Female : 4.0 - 5.4 x 10 ¹² /L	Lymphocytes	<u>0.45</u> 0.20 - 0.40
WBC Count	<u>7.5</u>	5.0 - 10.0 x 10 ⁹ /L	Eosinophils	<u>0.02</u> 0.01 - 0.04
Platelet Count	<u>385</u>	150 - 450 x 10 ⁹ /L	Monocytes	<u>0.10</u> 0.02 - 0.06
ESR		Male : 0 - 10 mm/hr Female : 0 - 20 mm/hr	Basophils	0.00 - 0.01
			Stab Cells	0.00 - 0.01
			HBsAg	
			VDRL	
			Blood Type	
			Rh Type	

URINALYSIS

Color	<u>LIGHT YELLOW</u>	Specific Gravity	<u>1.005</u>
Appearance	<u>CLEAR</u>	Protein	<u>NEGATIVE</u>
Reaction (pH)	<u>5.0</u>	Sugar	<u>NEGATIVE</u>
Microscopic Examination			
Pus Cells	<u>0-2</u> /hpf	Bacteria	<u>RARE</u>
Red Cells	<u>0-2</u> /hpf	Casts	
Epithelial Cells	<u>RARE</u>		
Am. Urates/Phosphates	<u>RARE</u>	Crystals	
Mucus Threads	<u>RARE</u>	Others	

FECALYSIS

Color		Intestinal Parasite:	
Consistency		Others:	
Microscopic Examination			
Pus Cells	/hpf		
Red Cells	/hpf		

REMARKS : RESULT/S RECHECKED AND VERIFIED.

This laboratory result/report must be clinically correlated by your attending physician/specialist.

OLGA M. BAUSA, MD, DPSP

65747

Lic. No.

Pathologist

MA. SOFIA ISABELLE E. ESPINOSA

129974

Lic. No.

Medical Technologist



Sta. Rosa - 2nd Floor, Carvajal
Bldg. 2, National Highway
Balibago City of Sta. Rosa, Laguna

Alabang - 2F Sycamore
ARCS 1 Building Buencamino
St., Alabang Muntinlupa City

Ortigas - GF 16, 18, 19, 20
AIC Grande Tower, Sapphire Rd.,
Ortigas Center, Pasig City

Quezon City - 2F PCS Bldg.,
992 EDSA, Quezon City

Makati City - 6F Filomena Bldg.
#104 Amorsolo St., Legaspi
Village, Makati City

Cebu City - Unit 203 TGU Tower,
Blk 1 Lot 6 & 7 Phase 1 Asiatown,

Manila - 5th Floor, Times Plaza
Bldg., Taft cor. U.N. Ave.,
Ermita, Manila

Calamba SQA - Unit 201-203
SQA Corp. Center Brgy 1, Nat'l
Highway Crossing, Calamba, Laguna

NAME: GONZAGA, RAMON JR. NONO

AGE: 36

SEX: MALE

DATE: 7/15/2026

REQUESTING PHYSICIAN:

LAB. NO. 147

COMPANY NAME: FINASTRA PHILIPPINES, INC.

BLOOD CHEMISTRY

Test Description	RESULT	Reference Value	
Glucose- Fasting	83.34	mg/dl	70 - 105
RBS/HGT		mg/dl	
OGCT		mg/dl	94 - 156
OGTT - 30 min		mg/dl	105 - 165
OGTT - 1hr		mg/dl	94 - 156
OGTT - 2hr		mg/dl	79 - 120
OGTT - 3hr		mg/dl	74 - 106
2hr PPBS		mg/dl	79 - 120
Alkaline Phosphatase		U/L	Adult 100 - 290 Child 100 - 420
Total Bilirubin		mg/dl	0.0 - 1.0
Direct Bilirubin		mg/dl	0.0 - 0.3
Indirect Bilirubin		mg/dl	0.0 - 0.7
Cholesterol	228.00	mg/dl	0-200
Triglycerides		mg/dl	<200
HDL		mg/dl	Male 35.3 - 79.5 Female 42.0 - 88.0
LDL		mg/dl	66 - 178
VLDL		mg/dl	2-30
Cholesterol/HDL Ratio		mg/dl	Desirable: < 4.25
Blood Urea Nitrogen	14.92	mg/dl	6-20
Creatinine	1.16	mg/dl	0.40 - 1.40
Blood Uric Acid		mg/dl	Male : 3.5 - 7.2 Female : 2.6 - 6.0
SGOT		U/L	Male 0-37 Female 0-31
SGPT		U/L	Male 0-41 Female 0-31
Sodium		mmol/L	136 - 148
Potassium		mmol/L	3.5 - 5.1
Chloride		mmol/L	91 - 111
Calcium		mg/dl	8.8 - 10.2
Total Protein		g/dl	6.2 - 8.5
Albumin		g/dl	3.8 - 5.5
Globulin		g/dl	2.8 - 3.2
A/G Ratio		g/dl	1.4 - 1.6

REMARKS : RESULT/S RECHECKED AND VERIFIED.

This laboratory result/report must be clinically correlated by your attending physician/specialist.

OLGA M. BAUSA, MD, DPSP
Pathologist

65747
Lic. No.

KAYE B. DELOS SANTOS, RMT
Medical Technologist

76782
Lic. No.



AVENTUS
MEDICAL CARE INC.

ELECTROCARDIOGRAM

Date: 7-15 Branch: _____ APE: ☒ Consult: ☐ PPE: ☐
Name: Conzaga Jr. Ramon N. Age: 36 Sex: M BP: _____
Company: Finestra JO# 147

INTERPRETATION:

Sinus Bradycardia, Incomplete Mobitz Bundle Branch Block

The above descriptions are based on the ECG tracings and should be correlated with clinical findings and other ancillary procedures by your attending physicians.

- ☐ Advise consultation with an internist for clinical correlation of the above findings. ☒
☐ For immediate consultation with a cardiac specialist for further evaluation and management of the above findings.

Jenny Lyn D. Mangilabnan, MD

IM-Cardiologist

Lic No. 0119017

Interpreted by

License No.

LEADS:



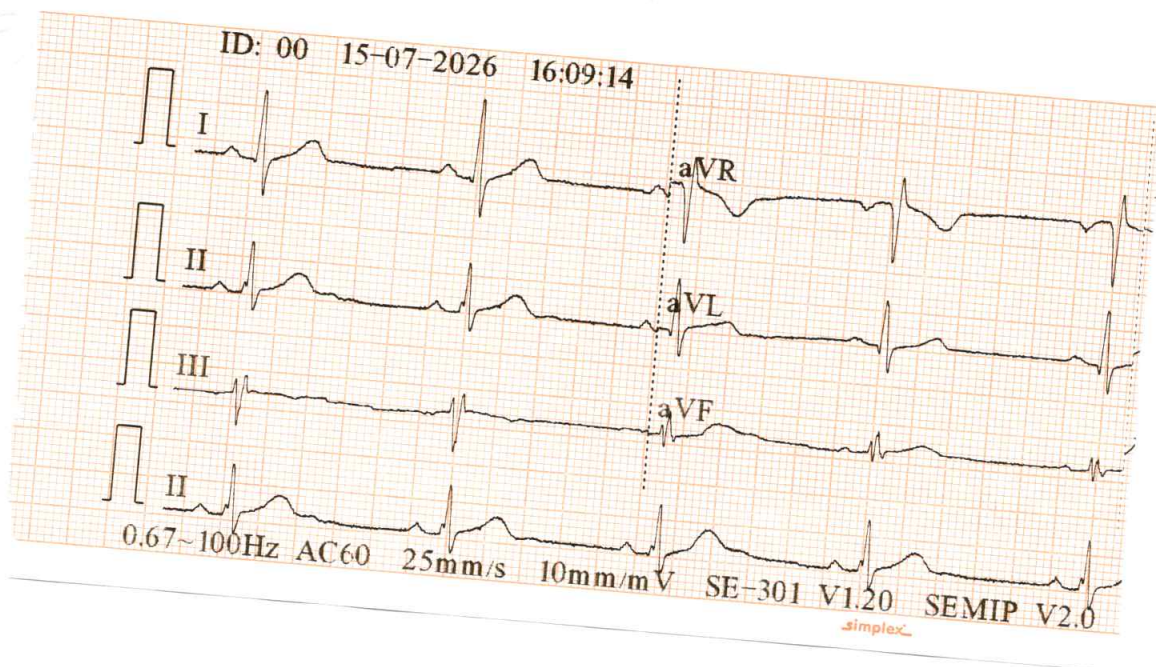

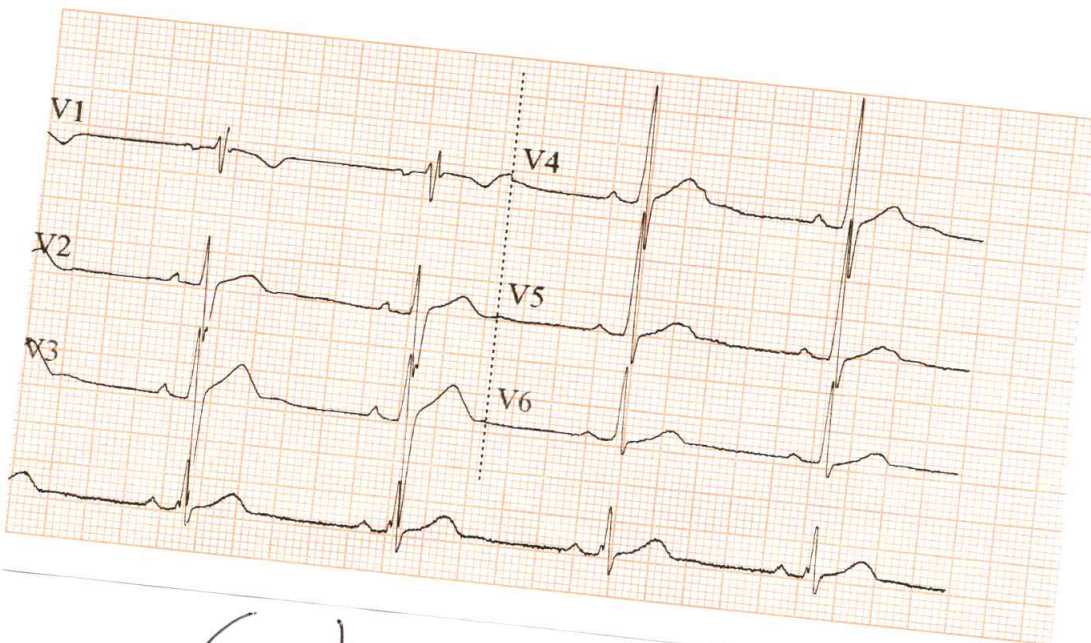

Ramon Conzaga Jr



Sta. Rosa - 2nd Floor, Carvajal
Bldg. 2, National Highway
Balibago City of Sta. Rosa, Laguna

Alabang - 2FSycamore
ARCS 1 Building Buencamino
St., Alabang Muntinlupa City

Ortigas - GF 16, 18, 19, 20
AIC Grande Tower, Sapphire Rd.,
Ortigas Center, Pasig City

Calamba kim-kat - Unit C
Kim-Kat Bldg., Old Highway,
Parian, Calamba Laguna

Quezon City - 2F PCS Bldg.,
992 EDSA, Quezon City

Makati City - 6F Filomena Bldg.
#104 Amorsolo St., Legaspi
Village, Makati City

Cebu City - Unit 203 TGU Tower,
Blk 1 Lot 6 & 7 Phase 1 Asiatown,
IT Park Apas, Cebu City

Manila - 5th Floor, Times Plaza
Bldg., Taft cor. U.N. Ave.,
Ermita, Manila

Calamba SQA - Unit 201-203
SQA Corp. Center Brgy 1, Nat'l
Highway Crossing, Calamba, Laguna

ID:

RADIOGRAPHIC REPORT

Reference No. **02-072602711**

Date: **7/15/2026**

Patient's Name: **GONZAGA, RAMON JR. N**

Film No: **147**

Company: **FINASTRA PHILIPPINES, INC.**

Sex: **M** Age: **36**

Account:

Status:

Address:

Type of Exam: **CHEST PA (ADULT)**

Interpretation

The lungs are clear.
Heart is normal in size and configuration.
Diaphragm and other chest structures are intact.

Impression

Normal chest study.

This radiologic interpretation is only a part of the overall assessment of a patient's condition. The report is best interpreted by your attending physician/specialist in correlation with your clinical, laboratory and other results.


KRISTA B. ISIDRO, RRT
Radiologic Technologist

28347
Lic. No.


HILDA DG BASAN, MD, FPCR
Radiologist

74490
Lic. No.



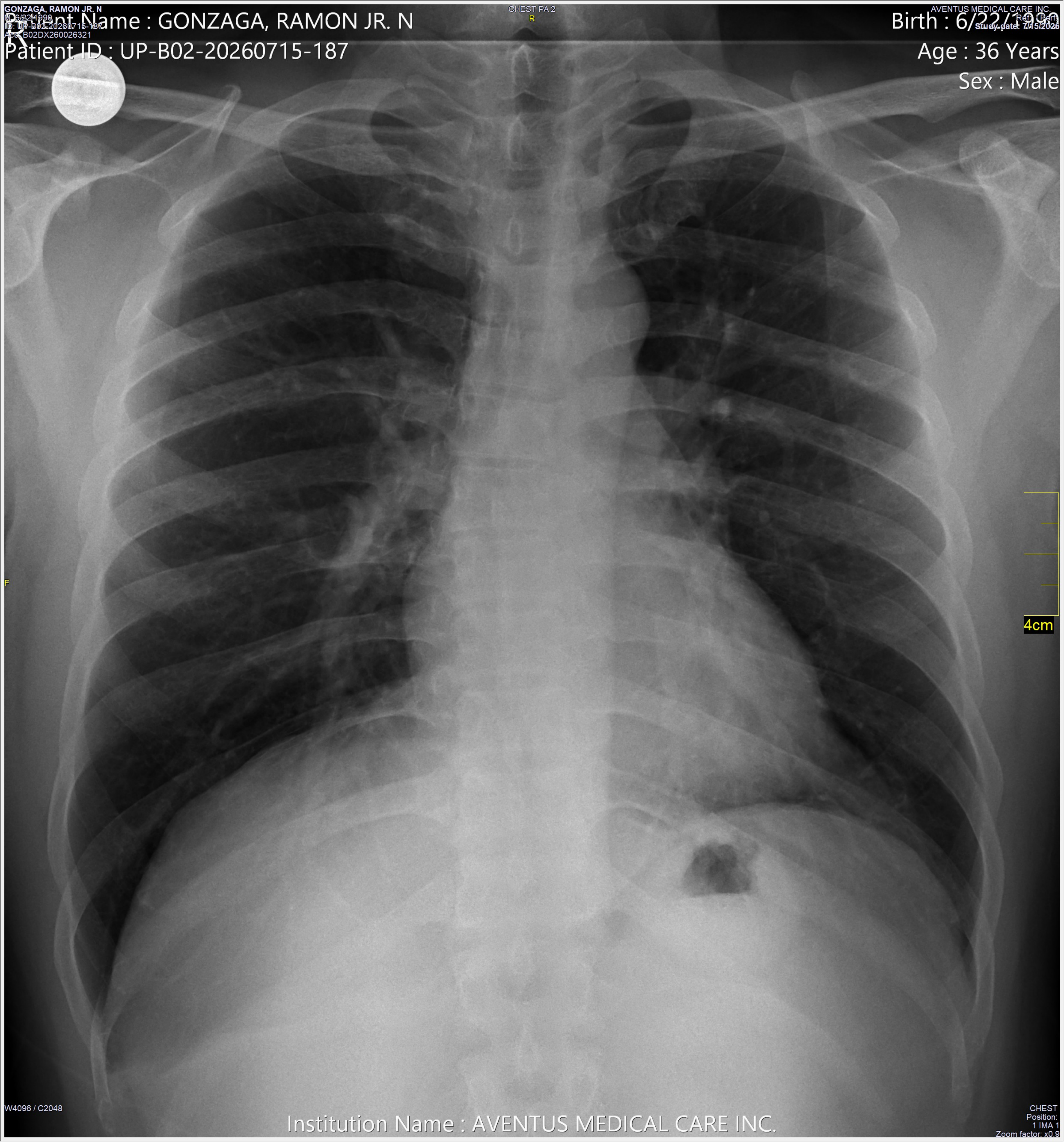

GONZAGA, RAMON JR. N
M: 6/22/1999
ID: UP-B02-20260715-187
Age: B02DX260026321
Patient Name : GONZAGA, RAMON JR. N
Patient ID : UP-B02-20260715-187

CHEST PA 2
R

AVENTUS MEDICAL CARE INC.
Ref: 7/15/2026
Birth : 6/22/1999
Age : 36 Years
Sex : Male

4cm