解體新書

序圖



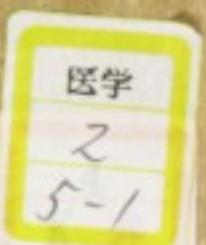

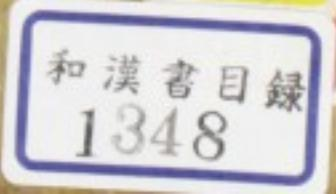

者 寄 名 贈	年 月 寄 贈	員 數	
記念部	年 月	共五	第三五二號

中華書局影印

圖書室

圖書室

五半曲豆  
肉圓



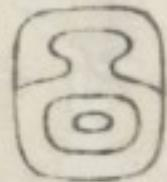

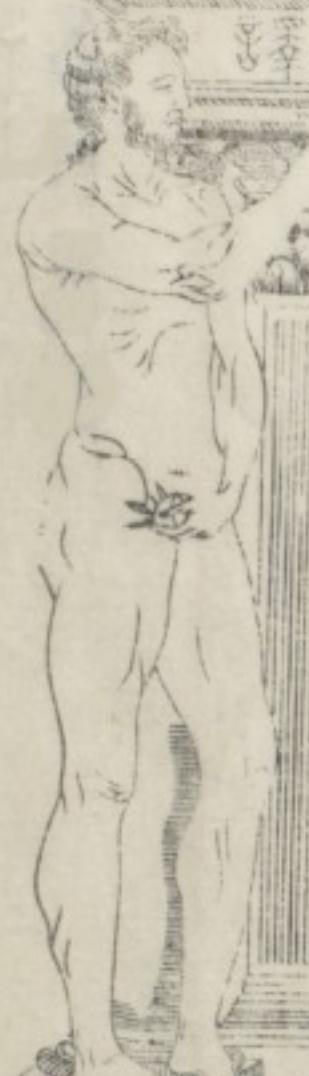

中華書局影印

形體名目篇圖

脊



向



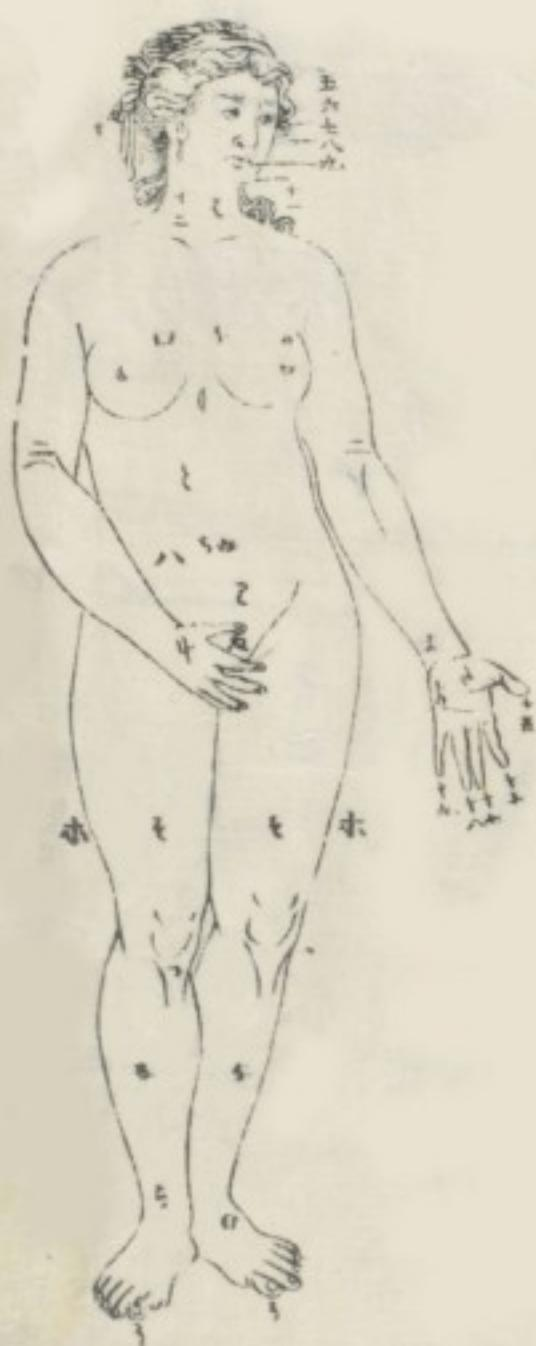

格致篇圖

此截斷  
集當格  
致者

示纏動  
血二脉者



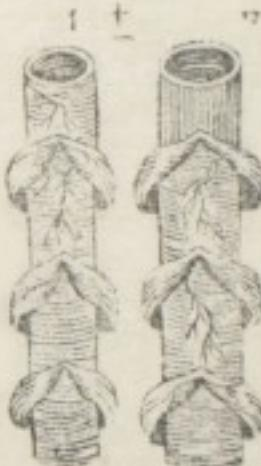

示剛骨  
軟骨連  
續



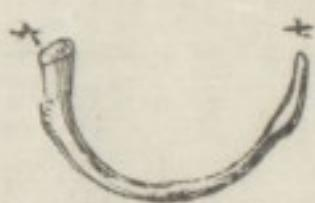

示動血  
二脈之  
連續



示筋及  
筋根連  
續



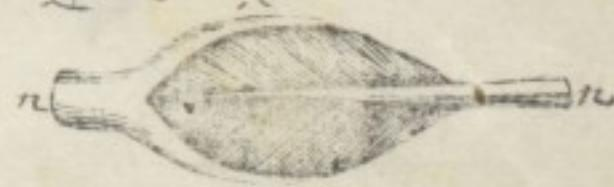

蠻度



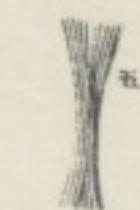

神經



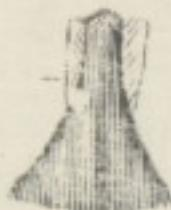

膜



三



鉢



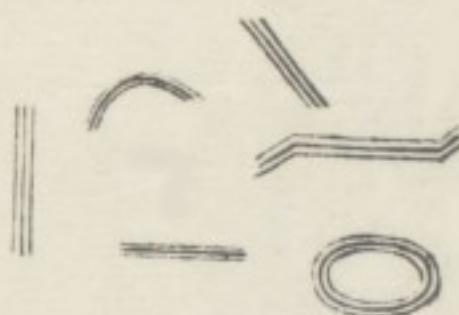

四



蠻度



開脉管  
見辨



# 骨節分類篇圖

示頭骨直縫及以膜包

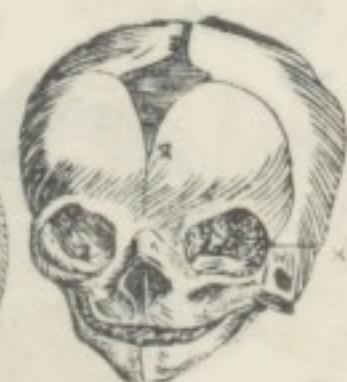

示膊臂以  
筋根連



示頭  
骨縫

示肋骨以筋繫



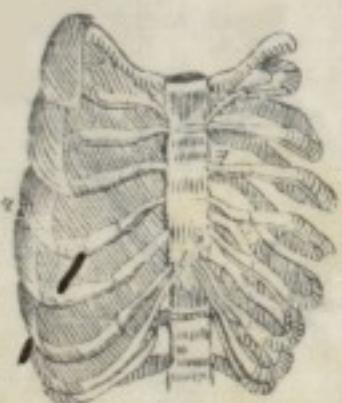

示臍骨相伸



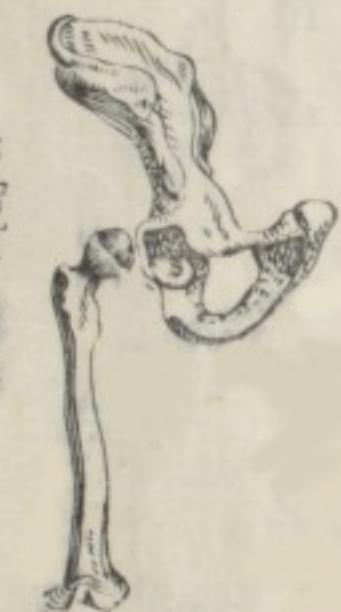

分別  
擡直  
二臂  
及膊  
骨示  
其機



剖  
脾骨頭  
見其裡



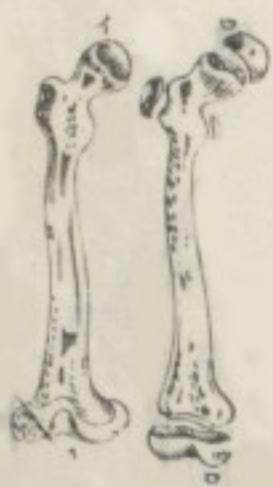

空  
見體  
剖骨



示下頸骨  
頭及骨空



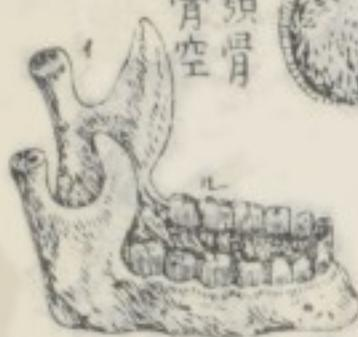

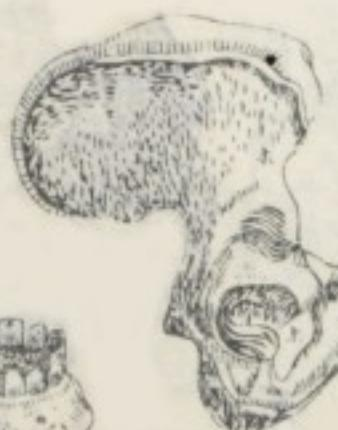

示臍骨陷所

示頭骨直縫及以膜包

骨節篇圖

此圖宜與  
分類篇圖  
照視

頭全  
骨側  
面

出



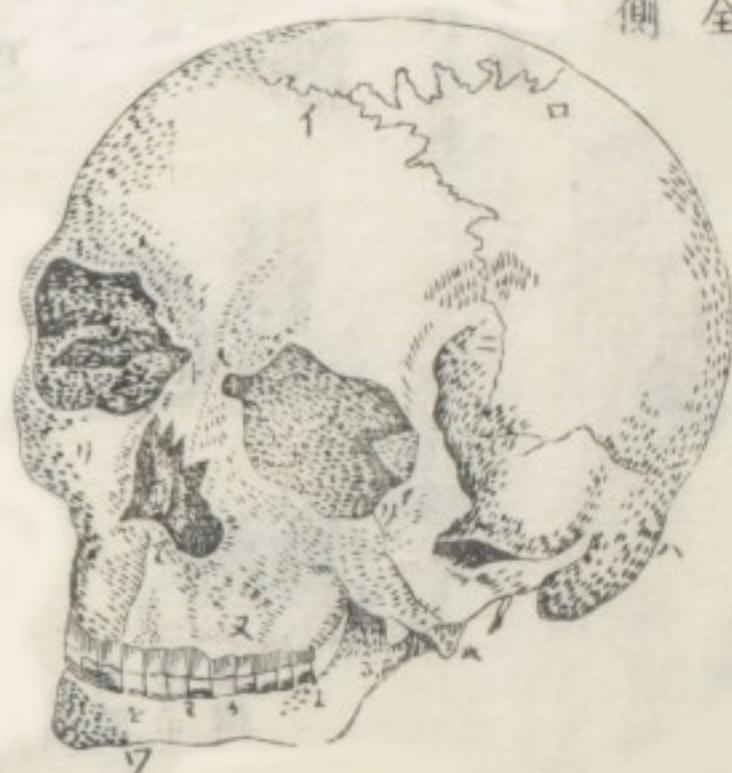

齒牙



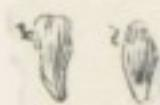

舌骨仰伏



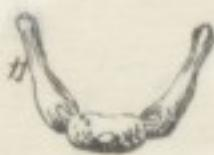

分聽骨



聽骨連續

巔頂



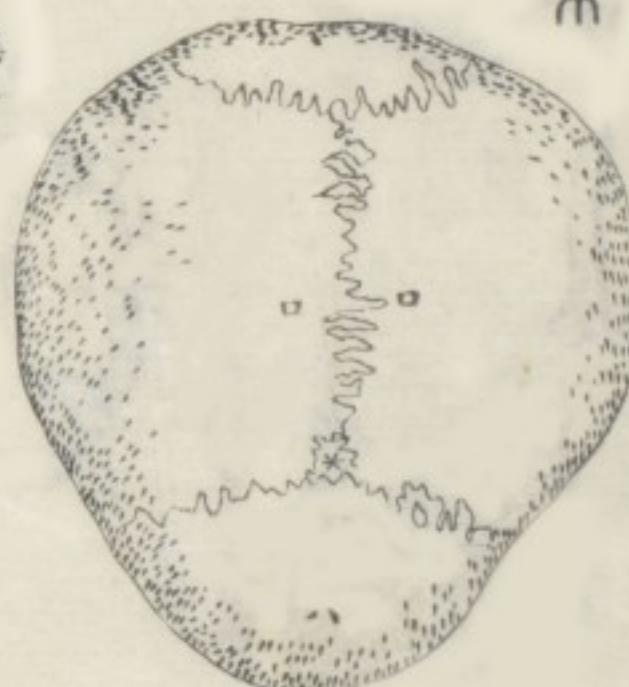

仰頭骨

出



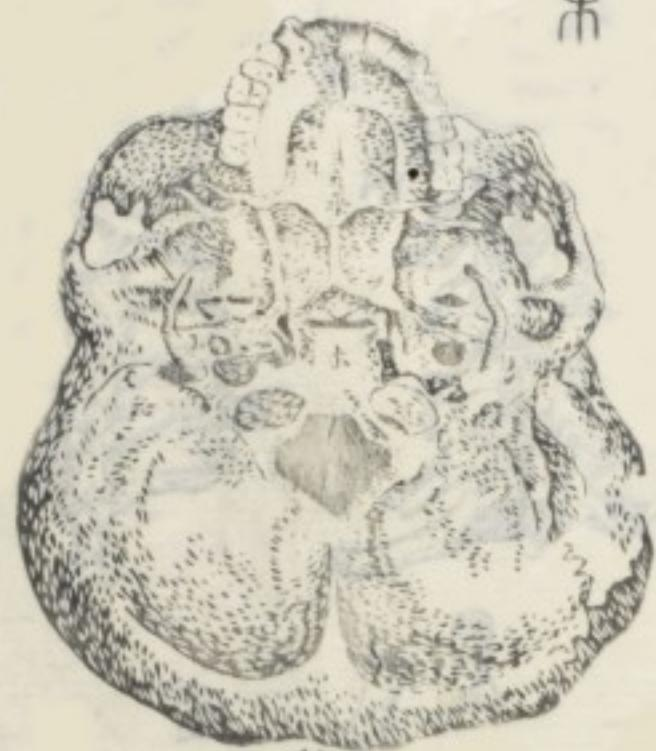

分椎骨

出



頭骨中斷  
見其裡

出



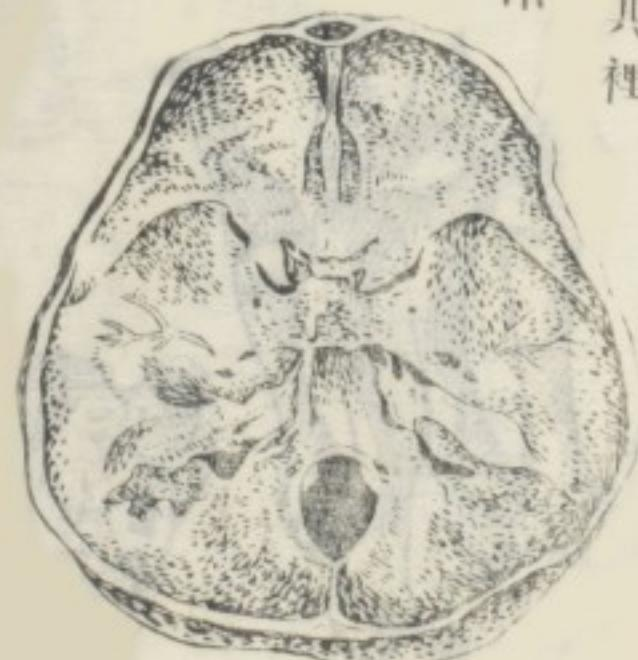

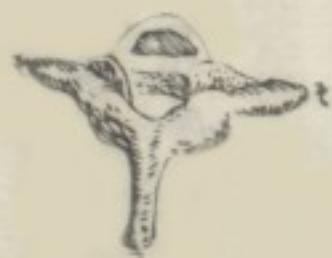

出

脊椎全形



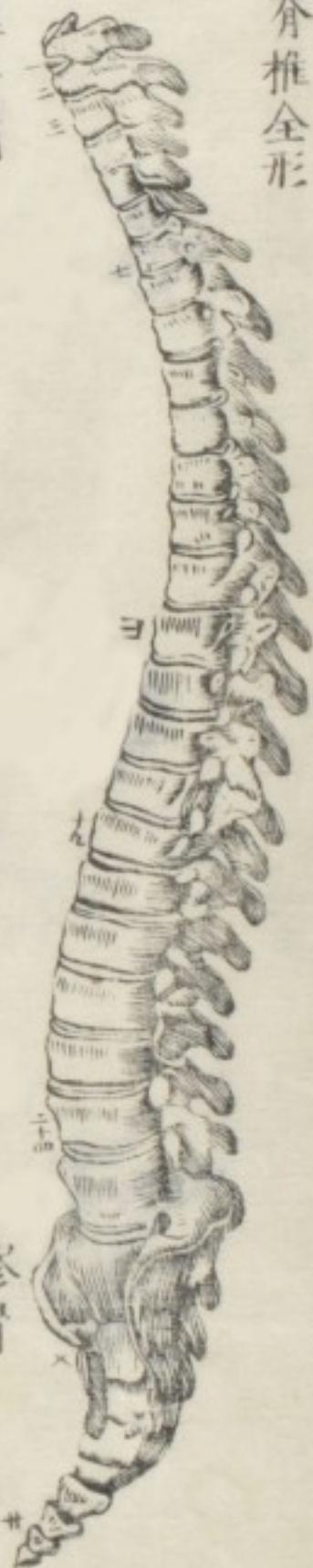

項椎背而



骶骨



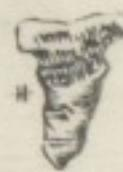

山

掌指骨



胫骨



項椎側面

山





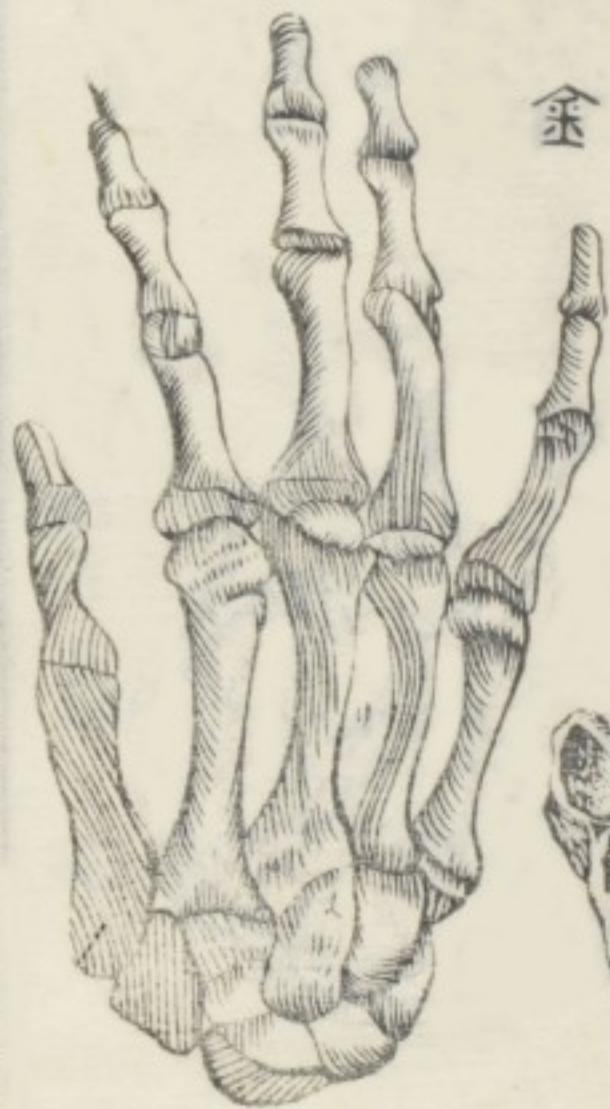

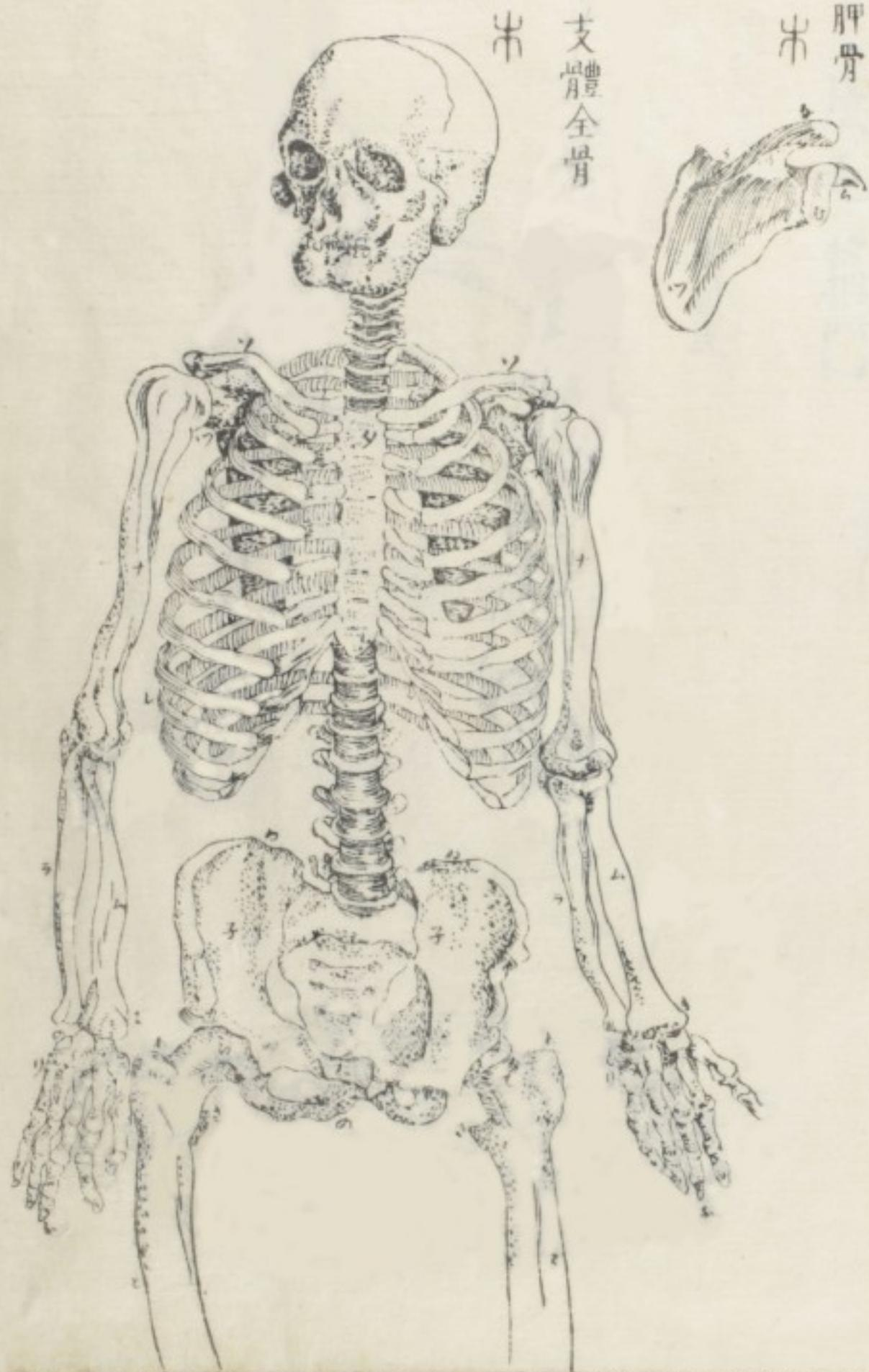

支體全骨

肝骨

出



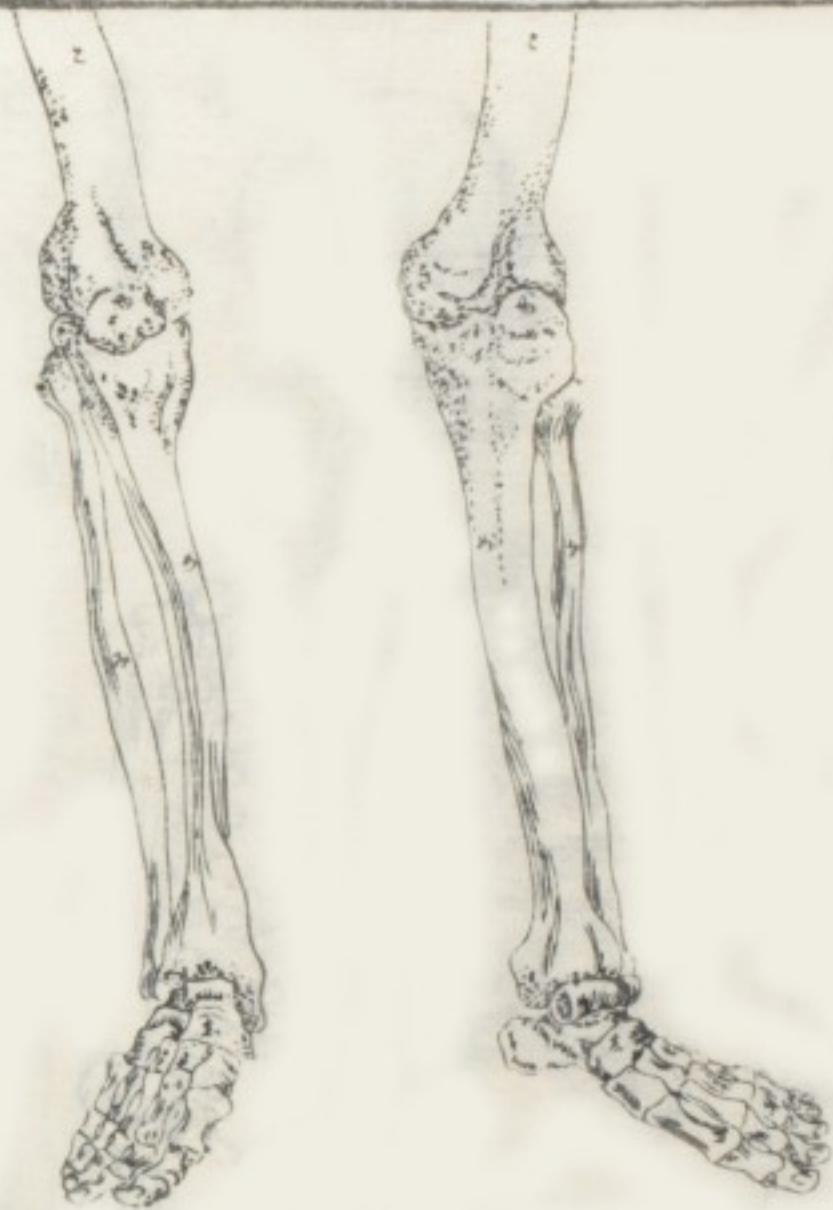

爪



余

足跗及跖骨



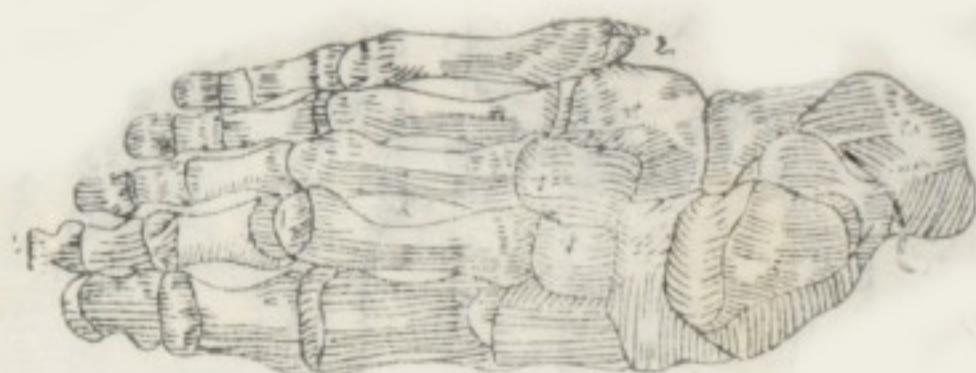

皮毛篇圖

剥膜皮



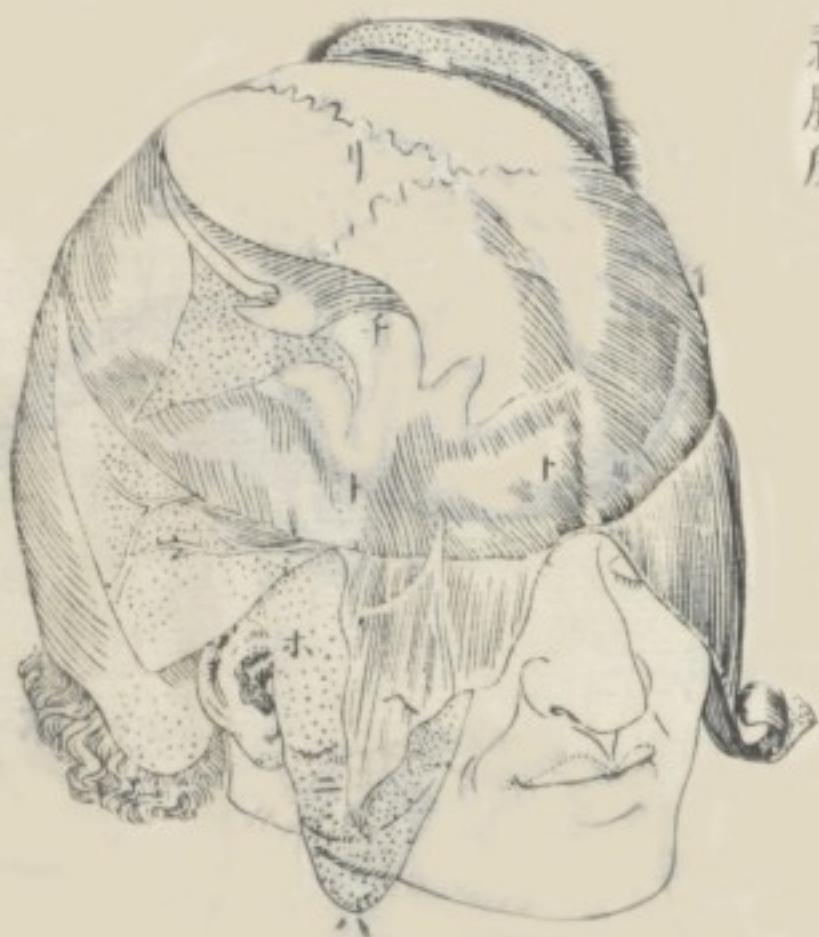

以顯微鏡視髮



唇口篇圖

仰頭開下頸



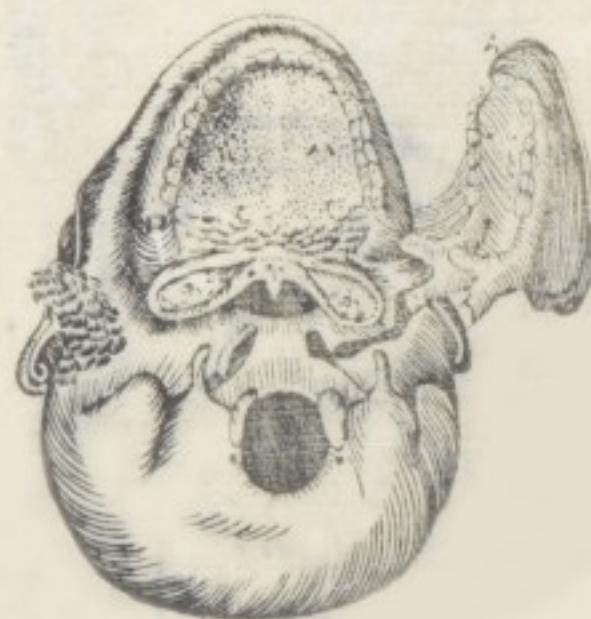

示唾管



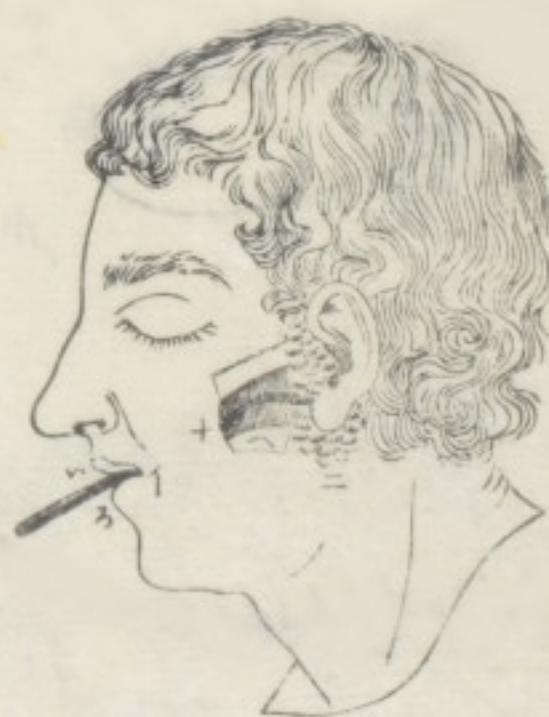

神經管圖

開鑿管見腦鈎

示神經  
從頭下  
脊髓



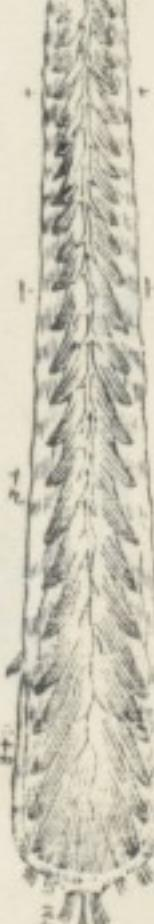

披腦上面  
見其內

四管連續



腦下面



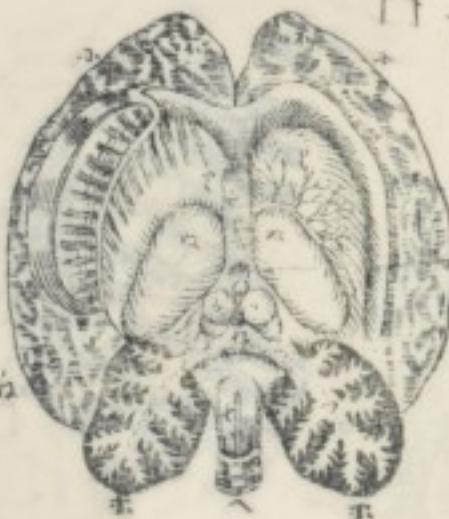

剥皮膜見血道



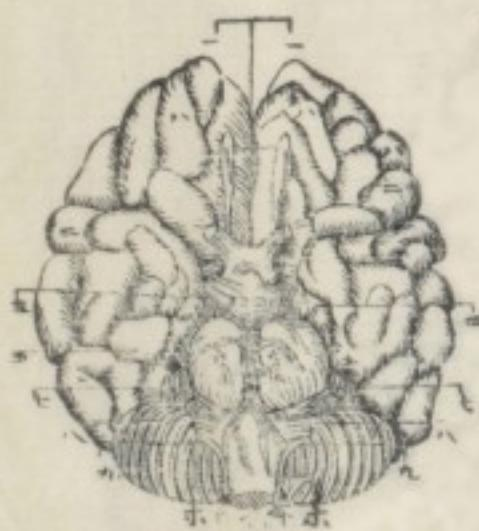

神經從脊椎出



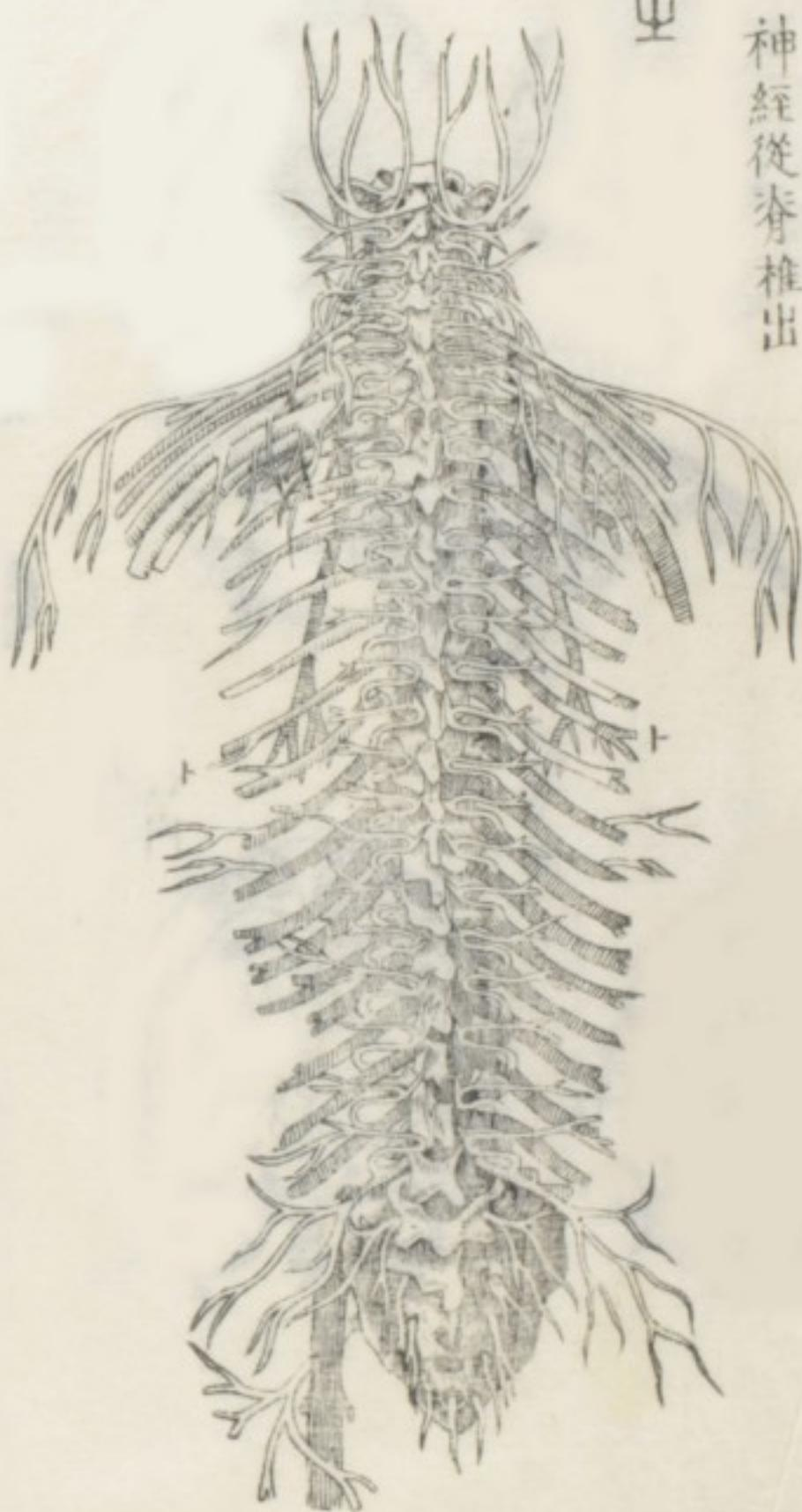

眼目篇圖

示眼胞筋



示淚管及機里爾



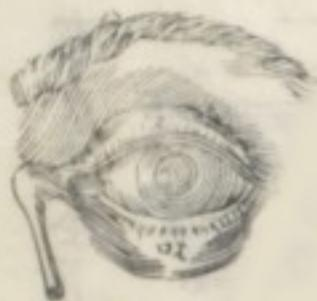

示諸目系



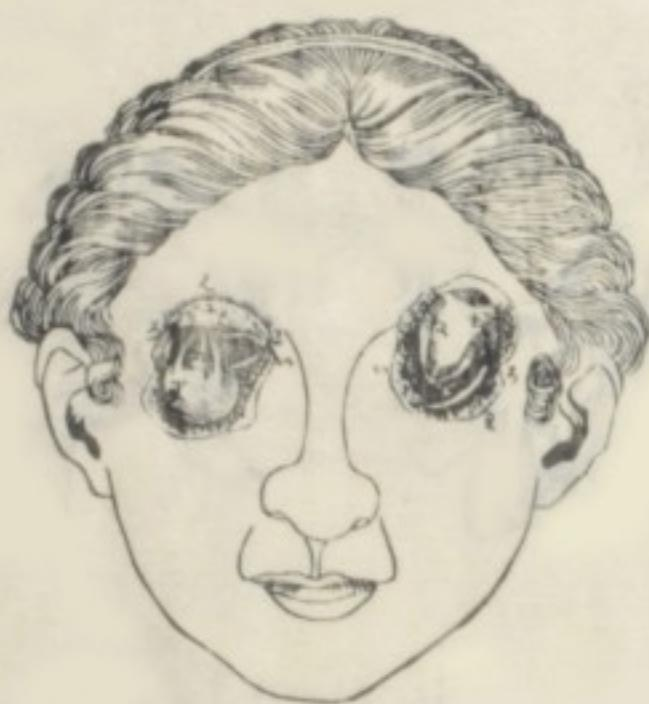

剖眼見諸液



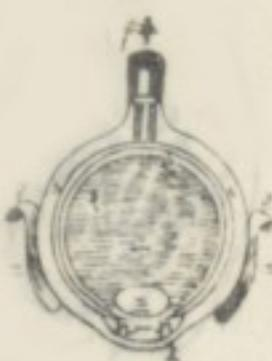

剥膜見血道

眼珠全形



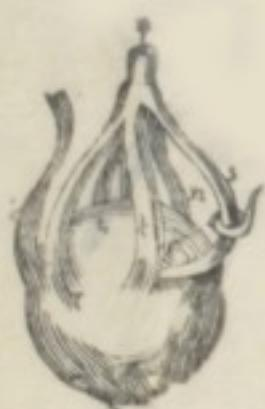

# 耳篇圖

竅底之全形



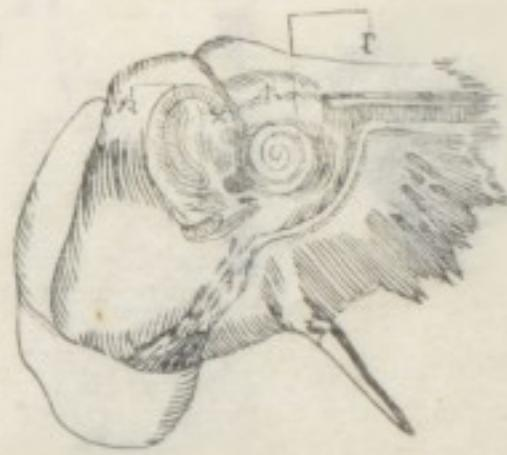

火



聽骨隔膜懸



火

聽骨膜後懸

出竅管見膜後



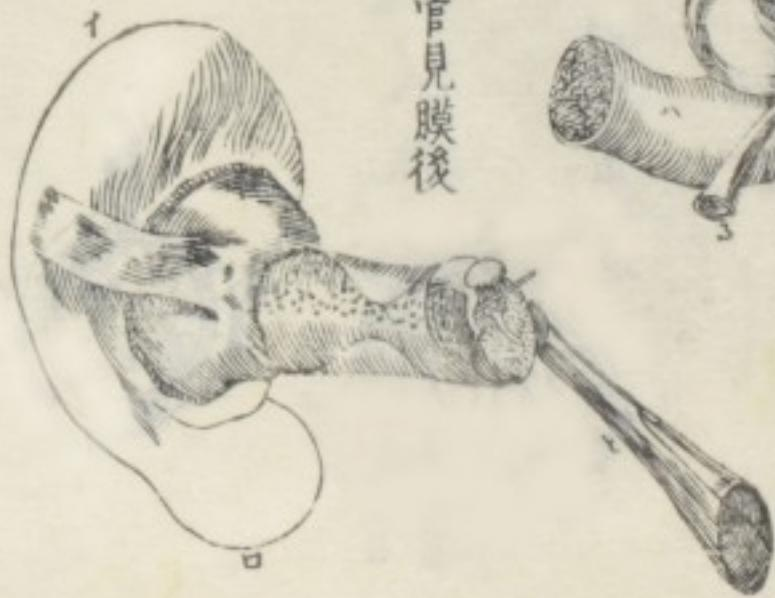

斷諸管見其竅

鼻篇圖

仰面



側面



軟骨連續



剖見諸骨



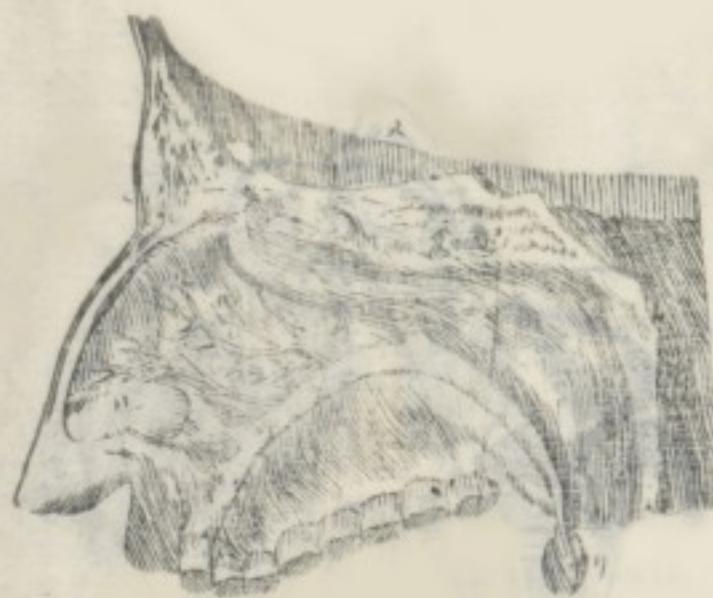

舌篇圖

示連續諸筋

全形



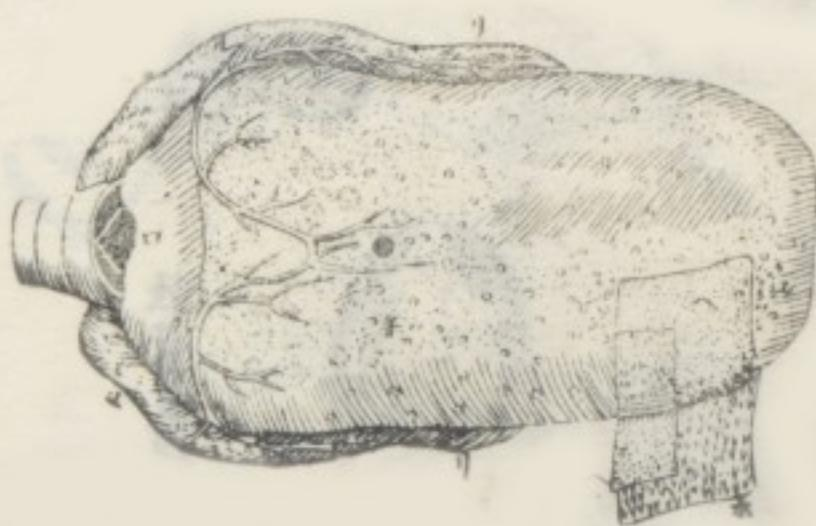

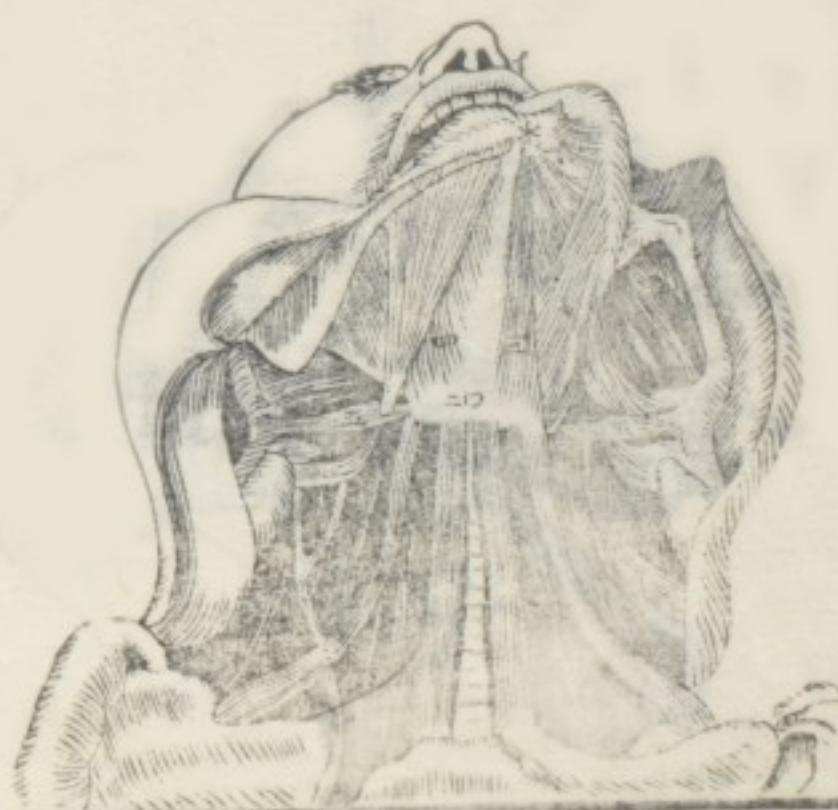

膈膜篇圖

示膈膜附續



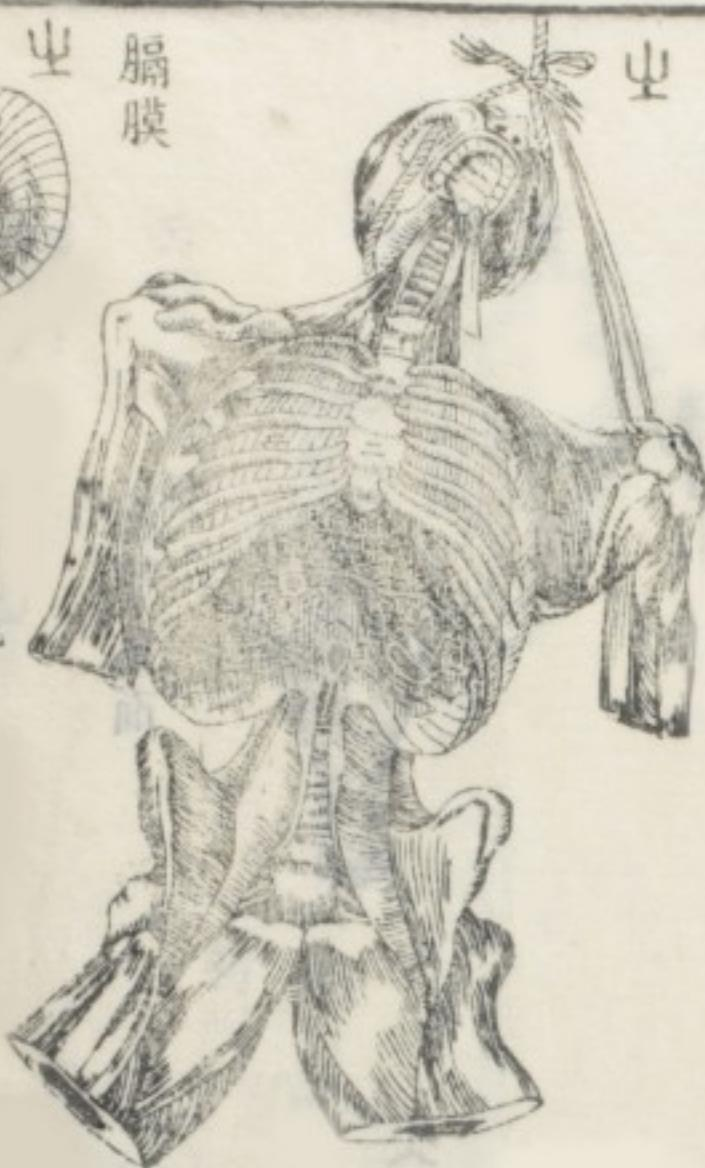

開胸見其內

示縱橫二膜



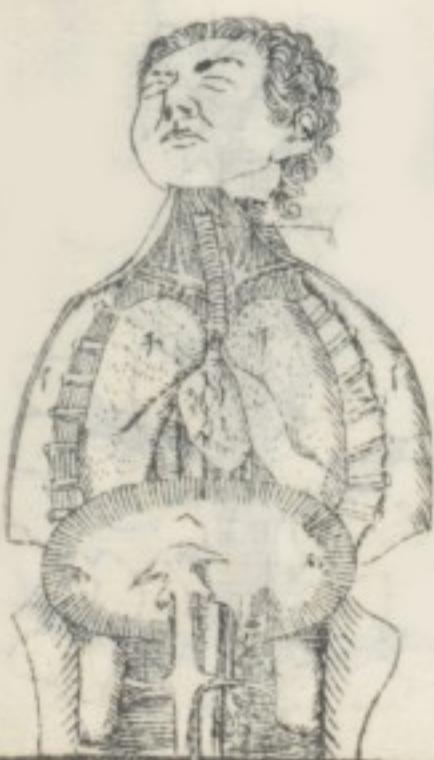

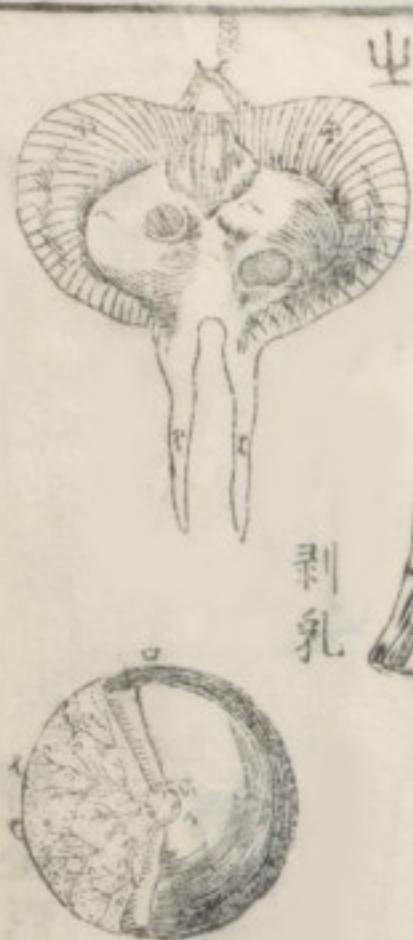

肺管扁圖

肺全形

氣管側面



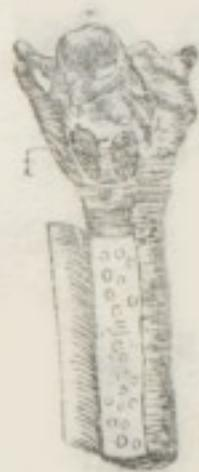

氣管前面



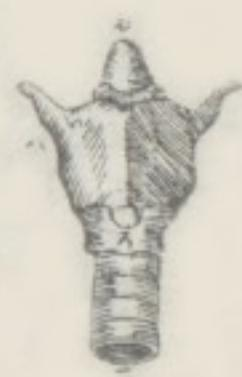

氣管背面



張肺管爲葡萄狀者

火



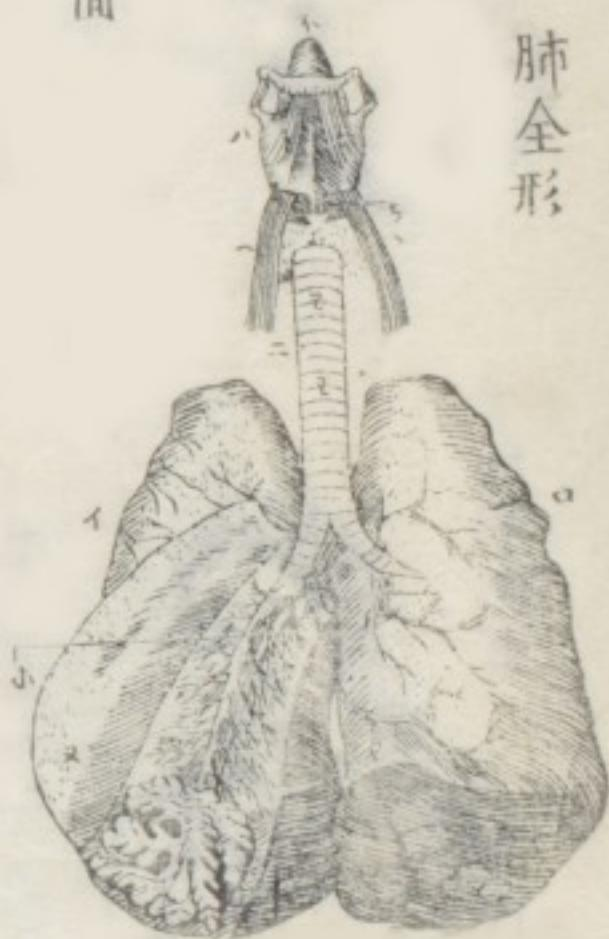

心篇圖

剥心包



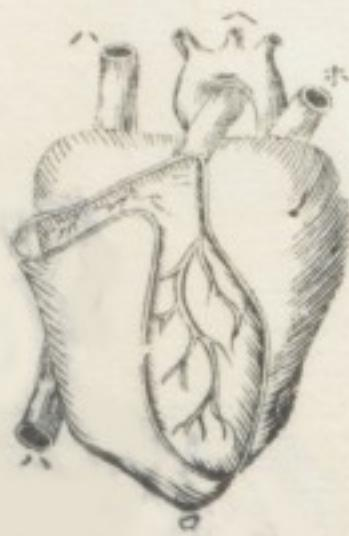

去心包見血道



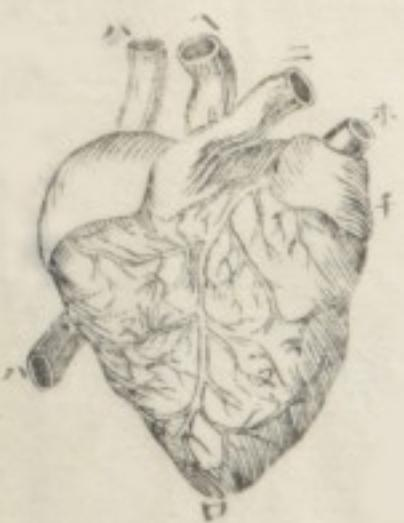

剖心



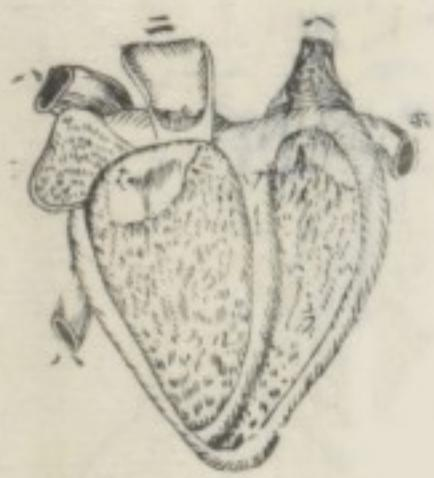

外面



示屬心肺辨



動脈  
血脈  
篇圖

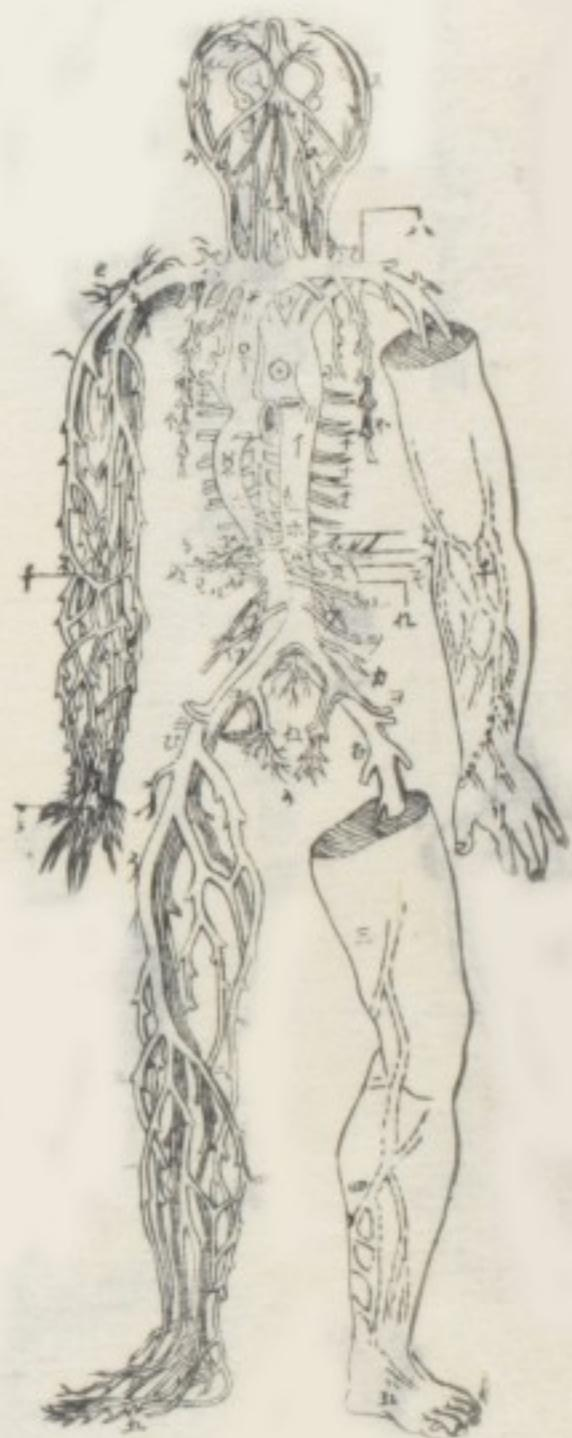

門脈篇圖

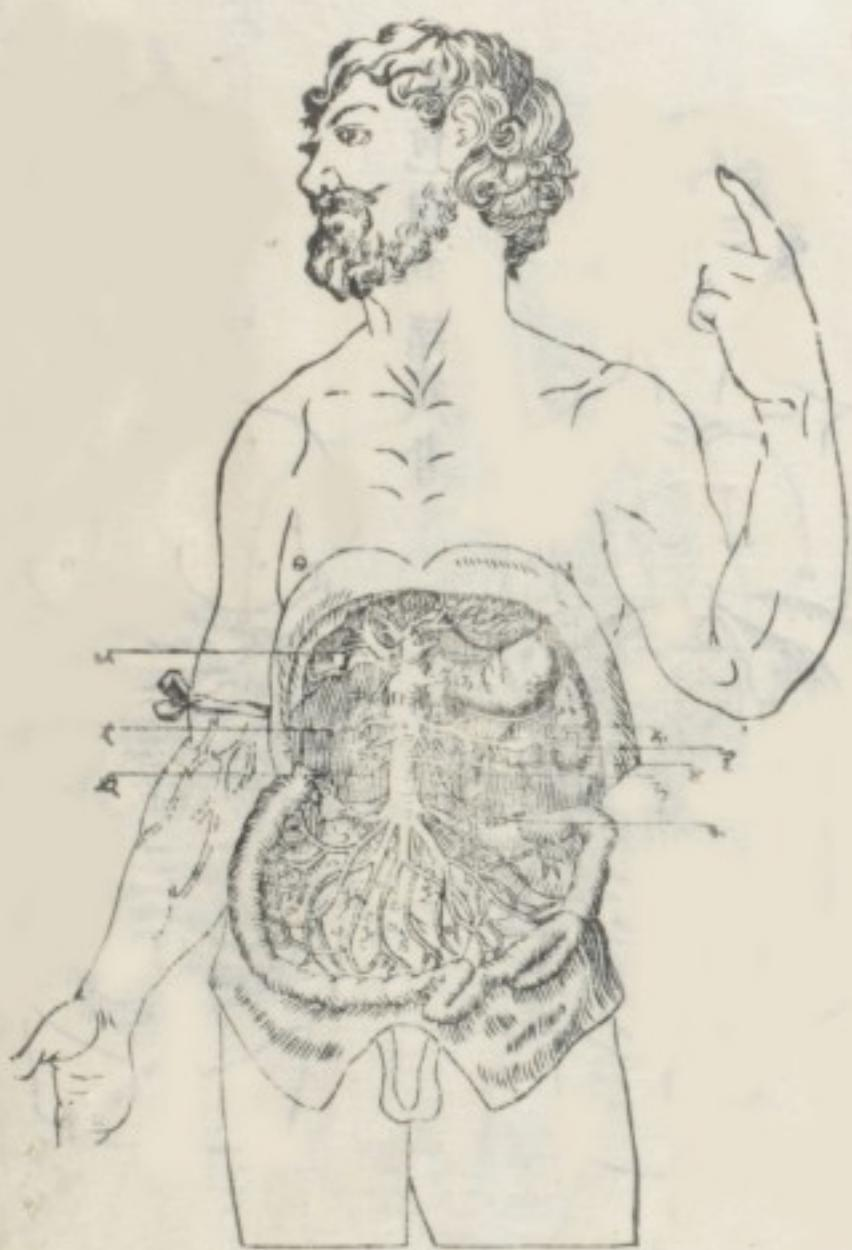

腹篇圖

開腹見下膈膜



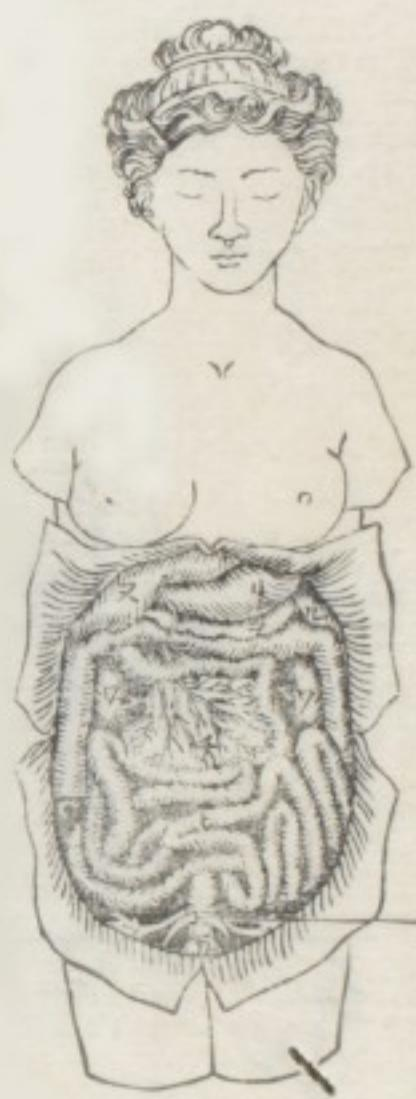

示包腹部諸藏者



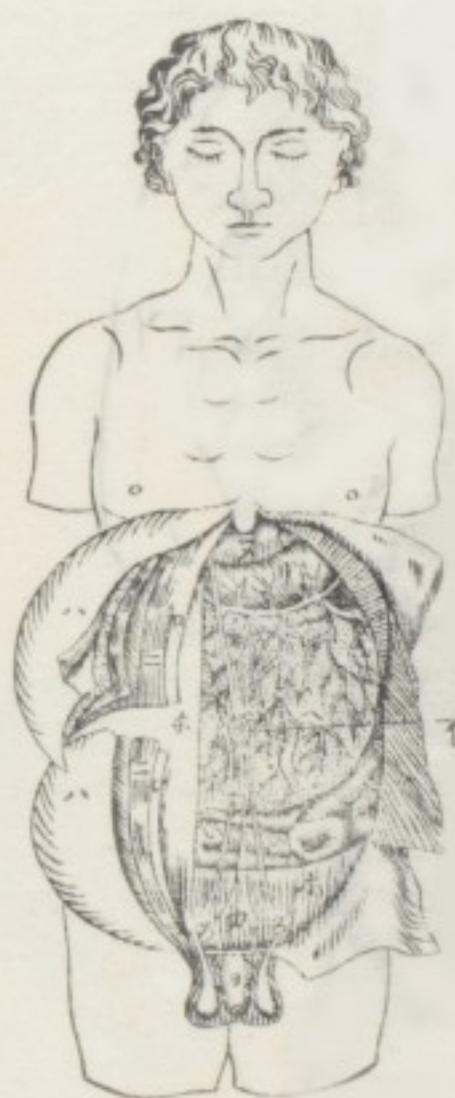

腸胃篇圖

剥胃



胃全形



開腹腸見其辨



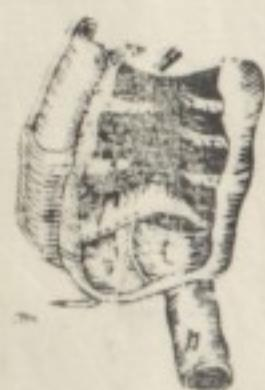

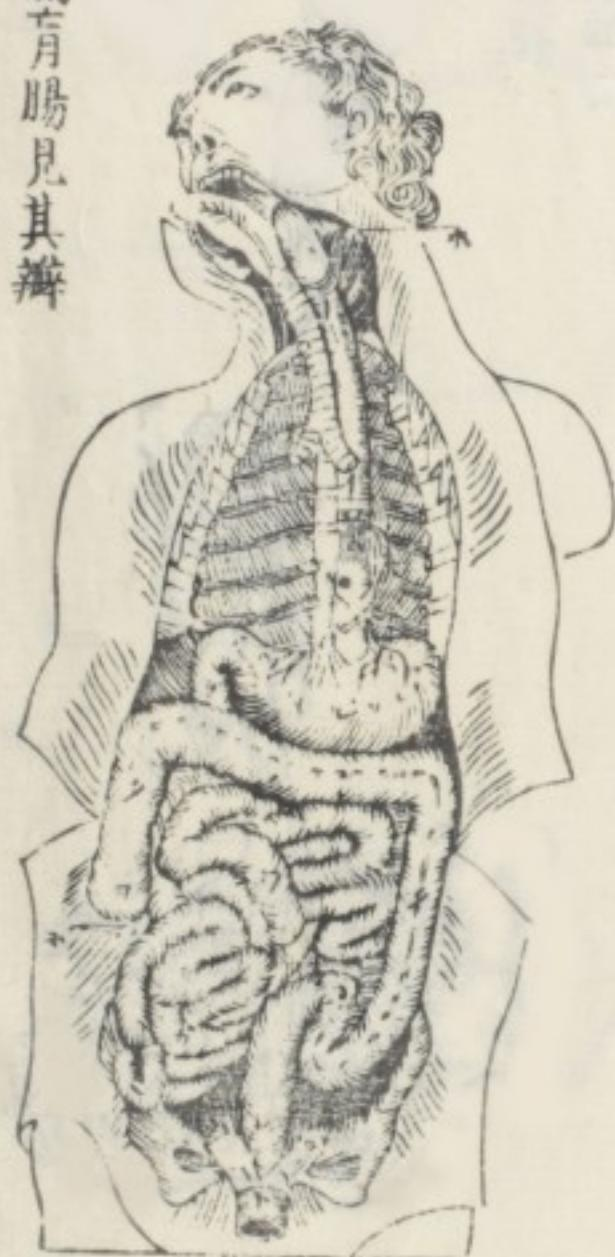

下膈膜篇圖

正誤屈曲之所



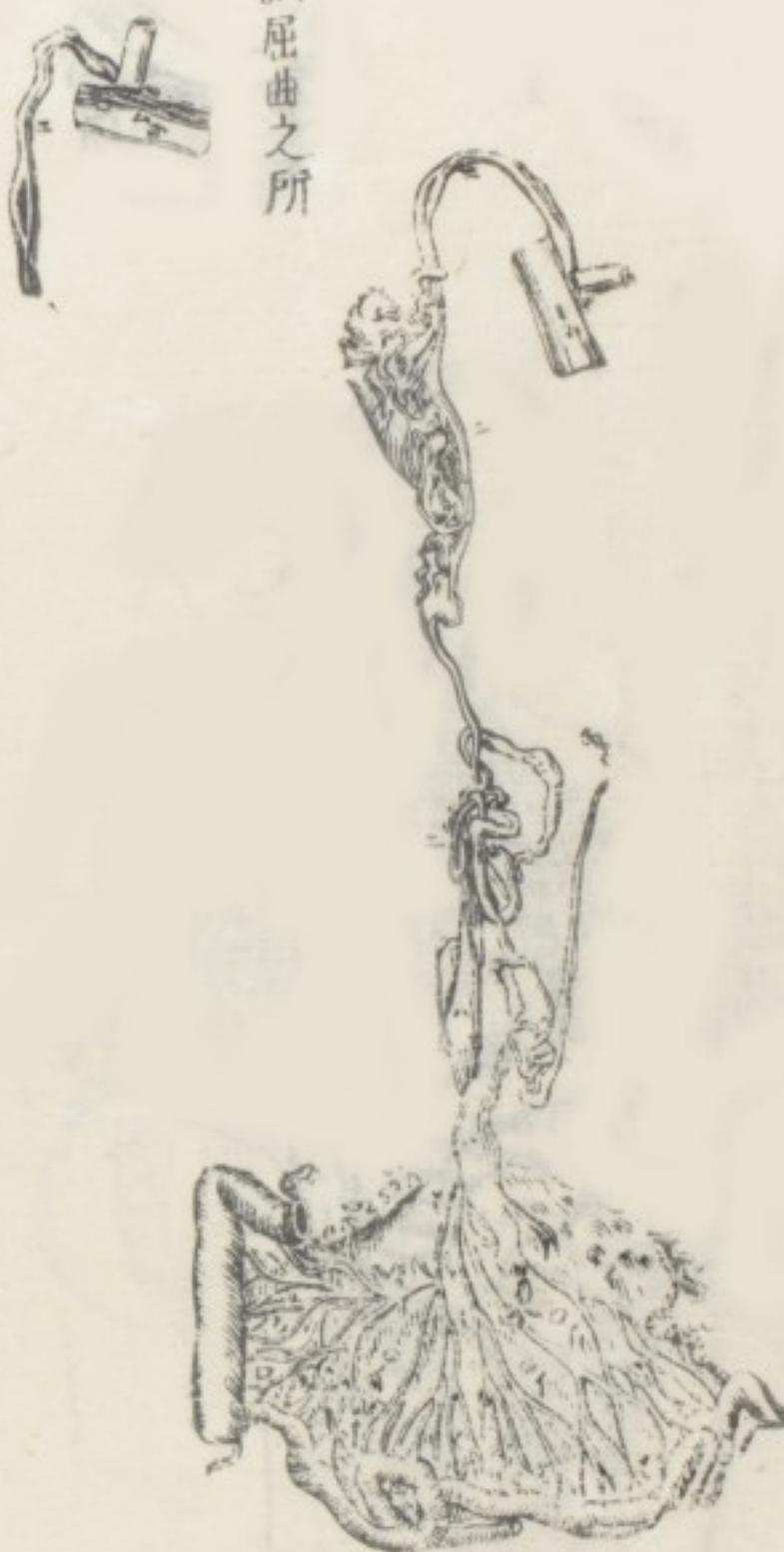

大機里爾

脾

篇圖

脾剥膜見血道

示大機里爾屬諸部與  
膽管連入十二指腸



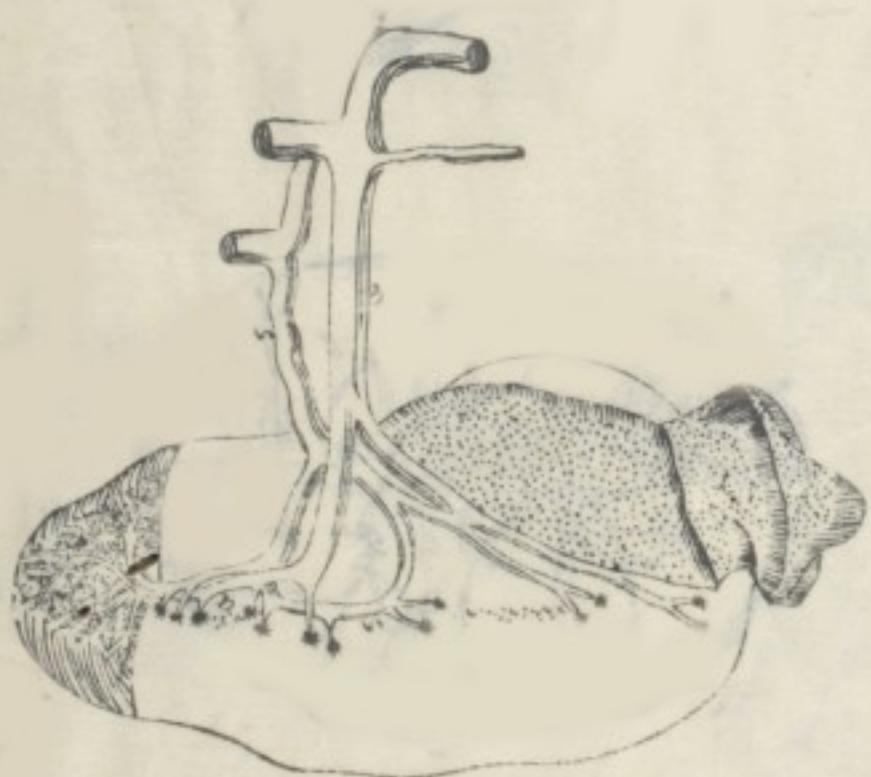

肝膽篇圖

肝全形



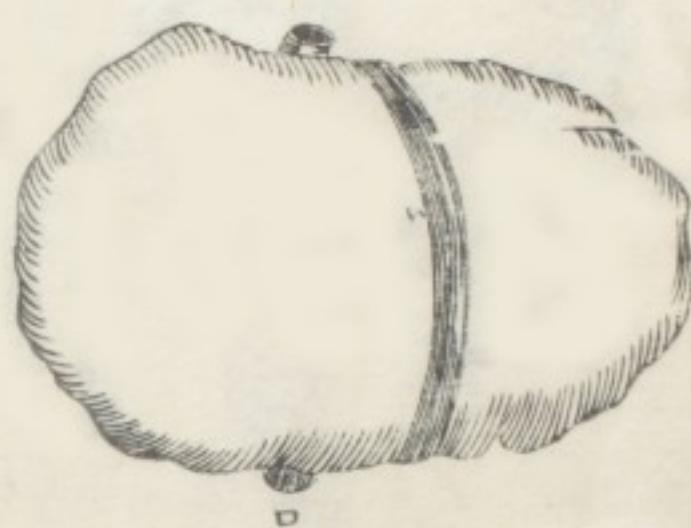

開膽分膜



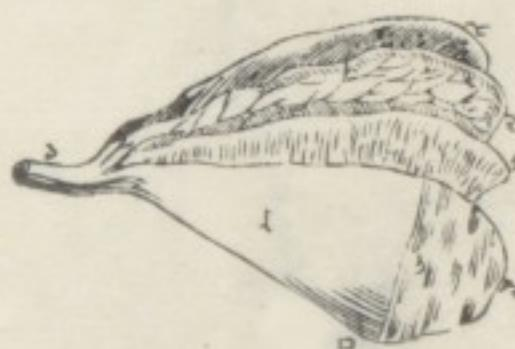

肝膽連續狀剥膜  
見血道無示水道



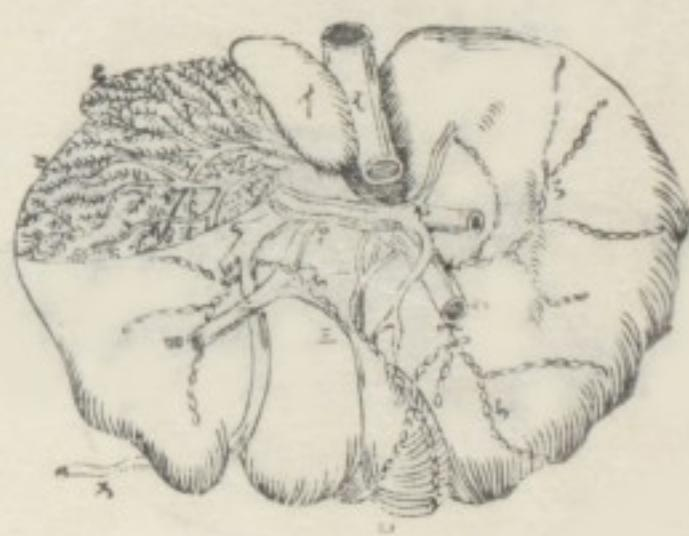

腎膀胱篇圖

腎全形



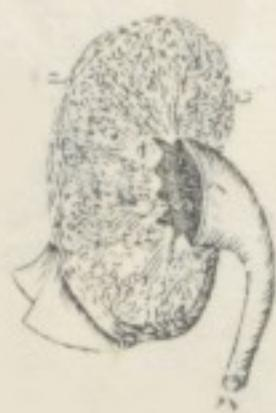

示膀胱子宮  
直腸連續



示腎膀胱連續



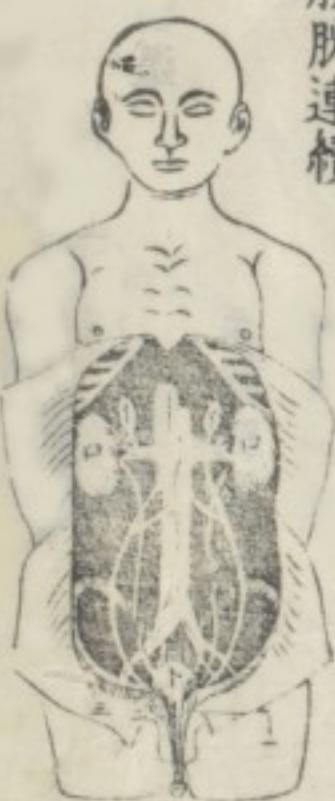

火

開陰莖  
見尿管



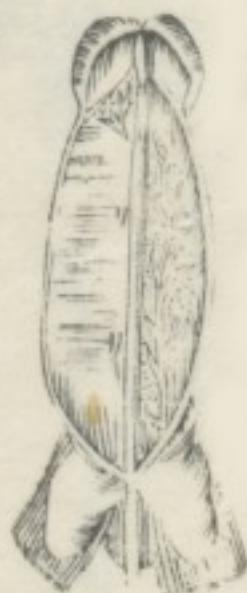

斷陰莖

火



解剖新書  
卷之二  
陰器篇圖

陰器篇圖

開陰門

出子宮



翻膀胱見後



男子精道



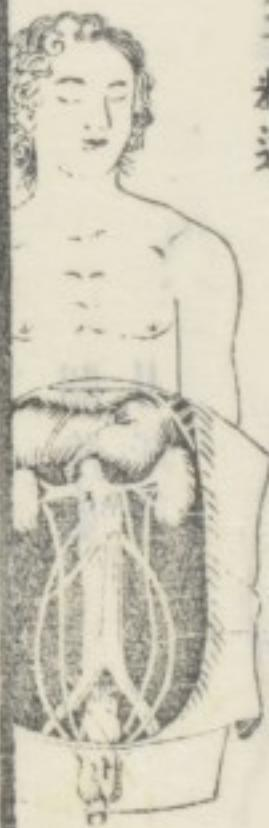

開陰莖



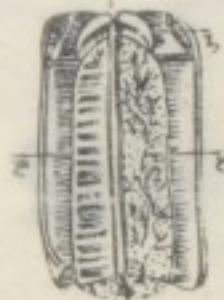

婦人精道



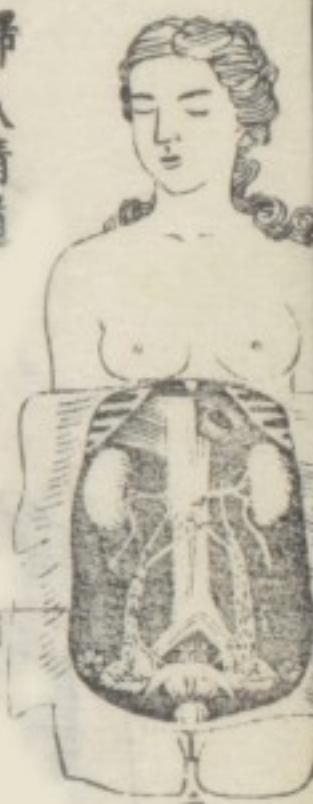

示膀胱翠九  
陰莖連續



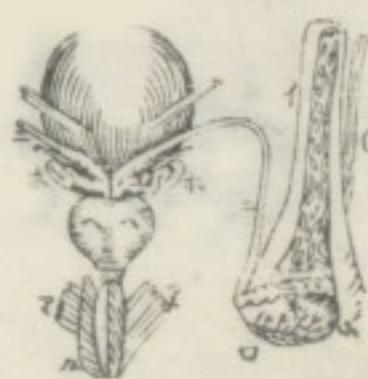

妊娠篇圖

項骨

火

腕骨

全骨

火



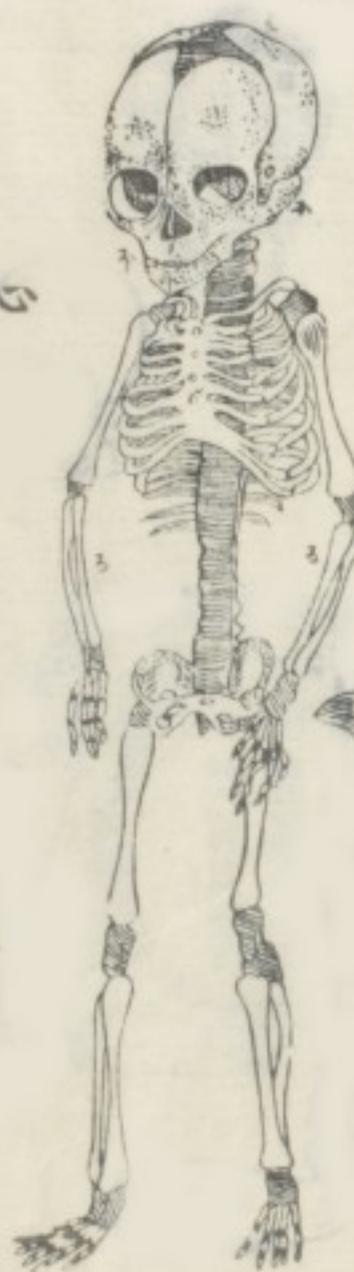

心



肝



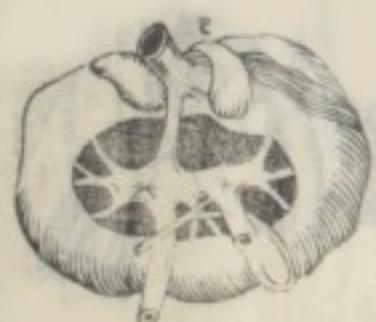

胎全形  
去子宮



示內景及  
胞衣連續



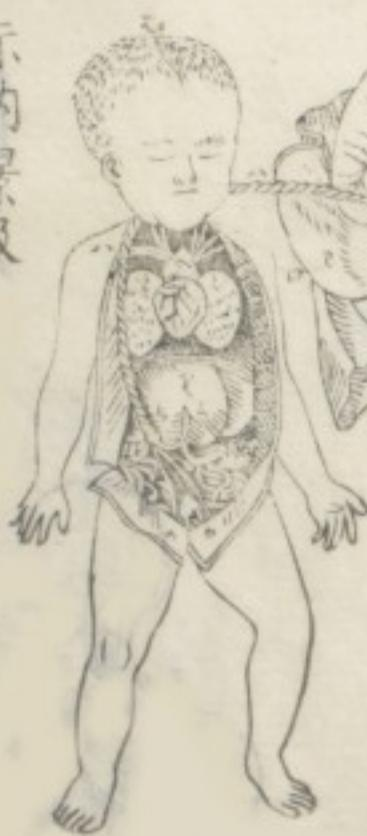

筋篇圖

解骨新書

卷



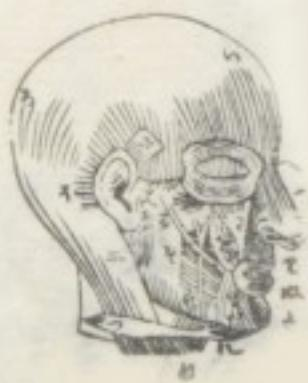

三



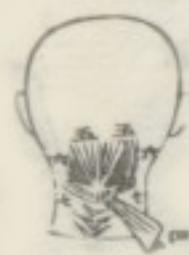

四



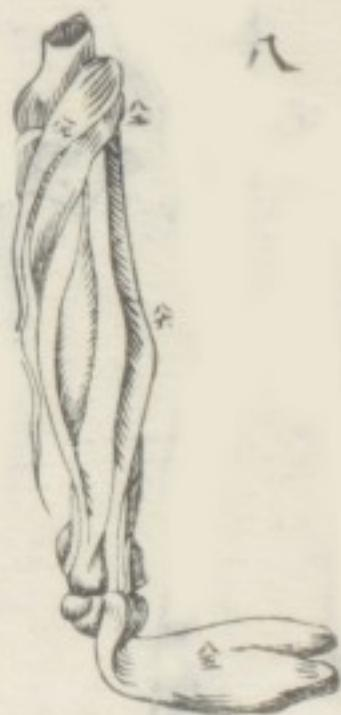

八



十一



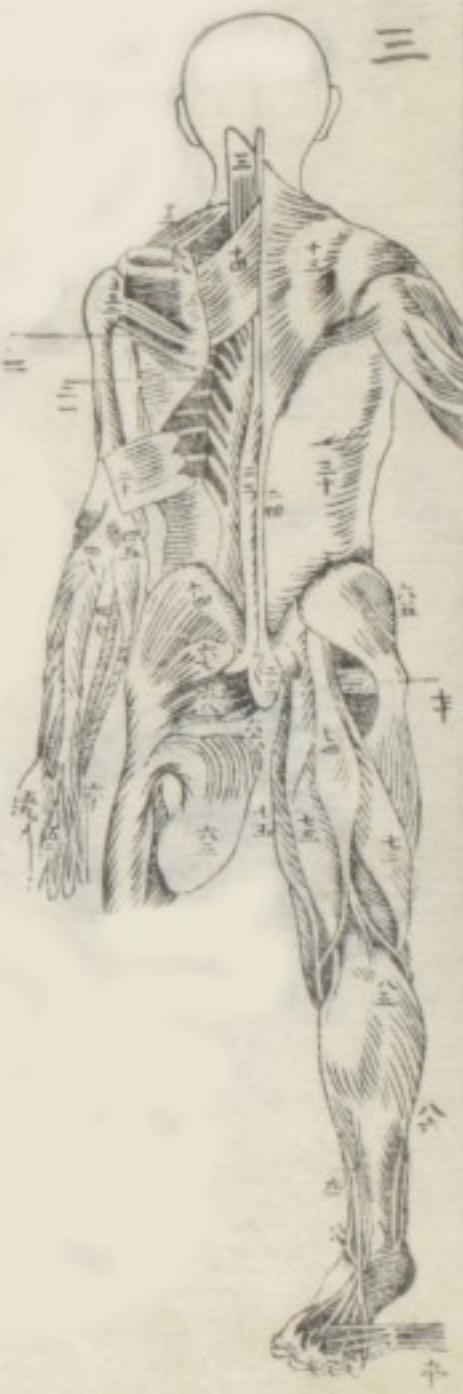

十六



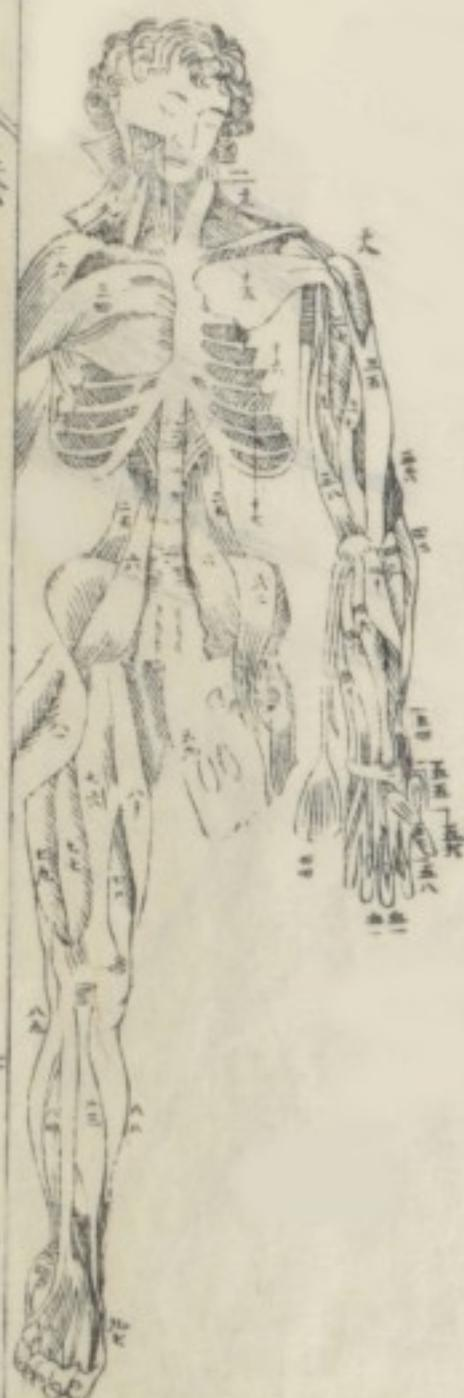

二



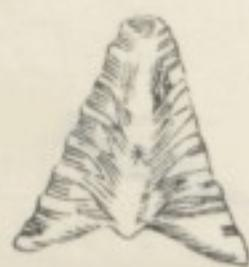

六



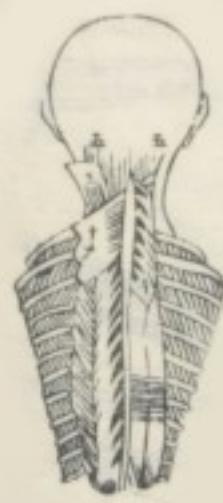

五



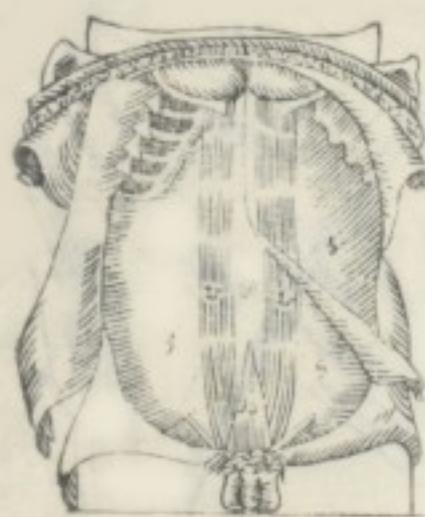

七

卷

五九

五二

六十

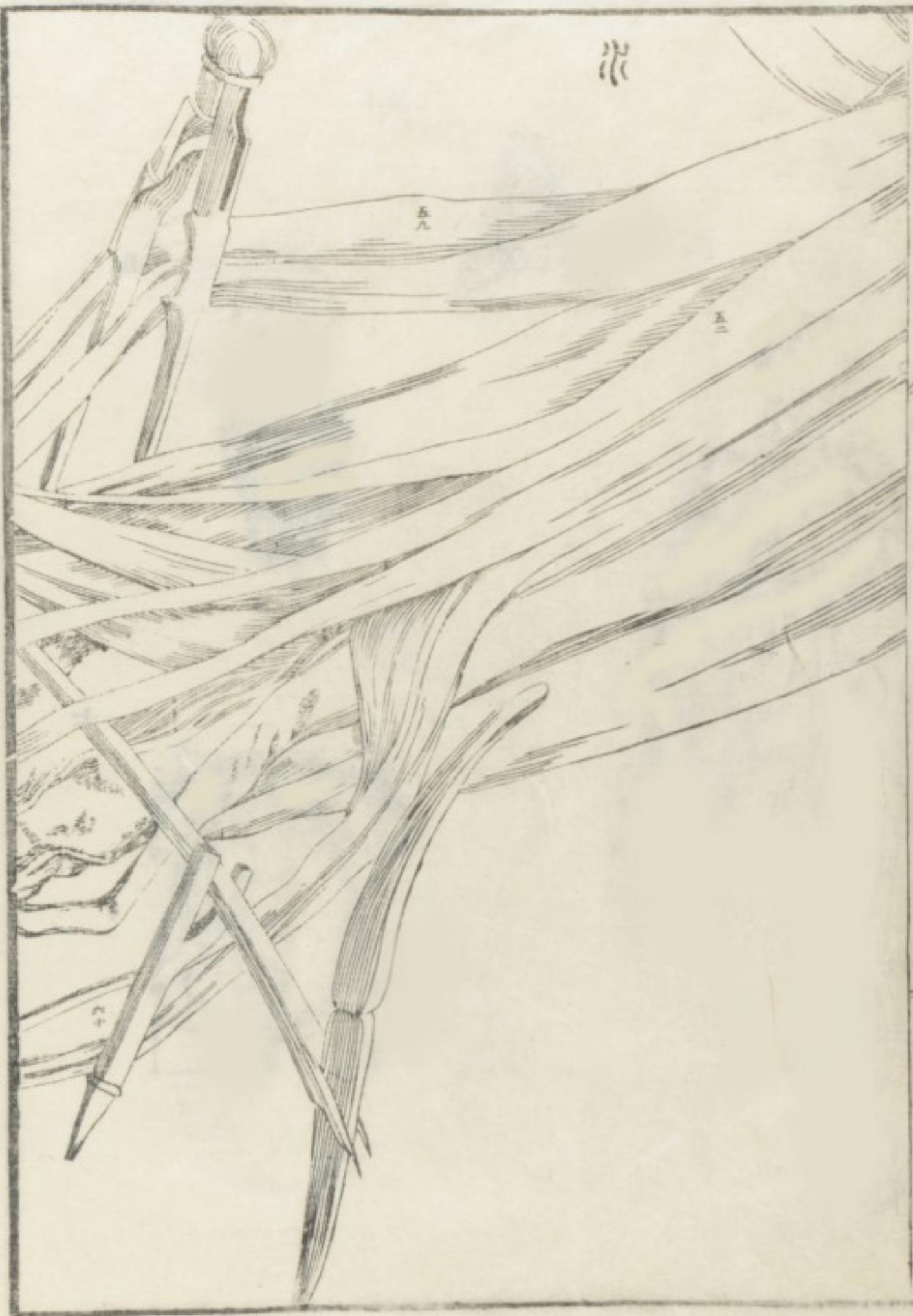

再示三圖手背





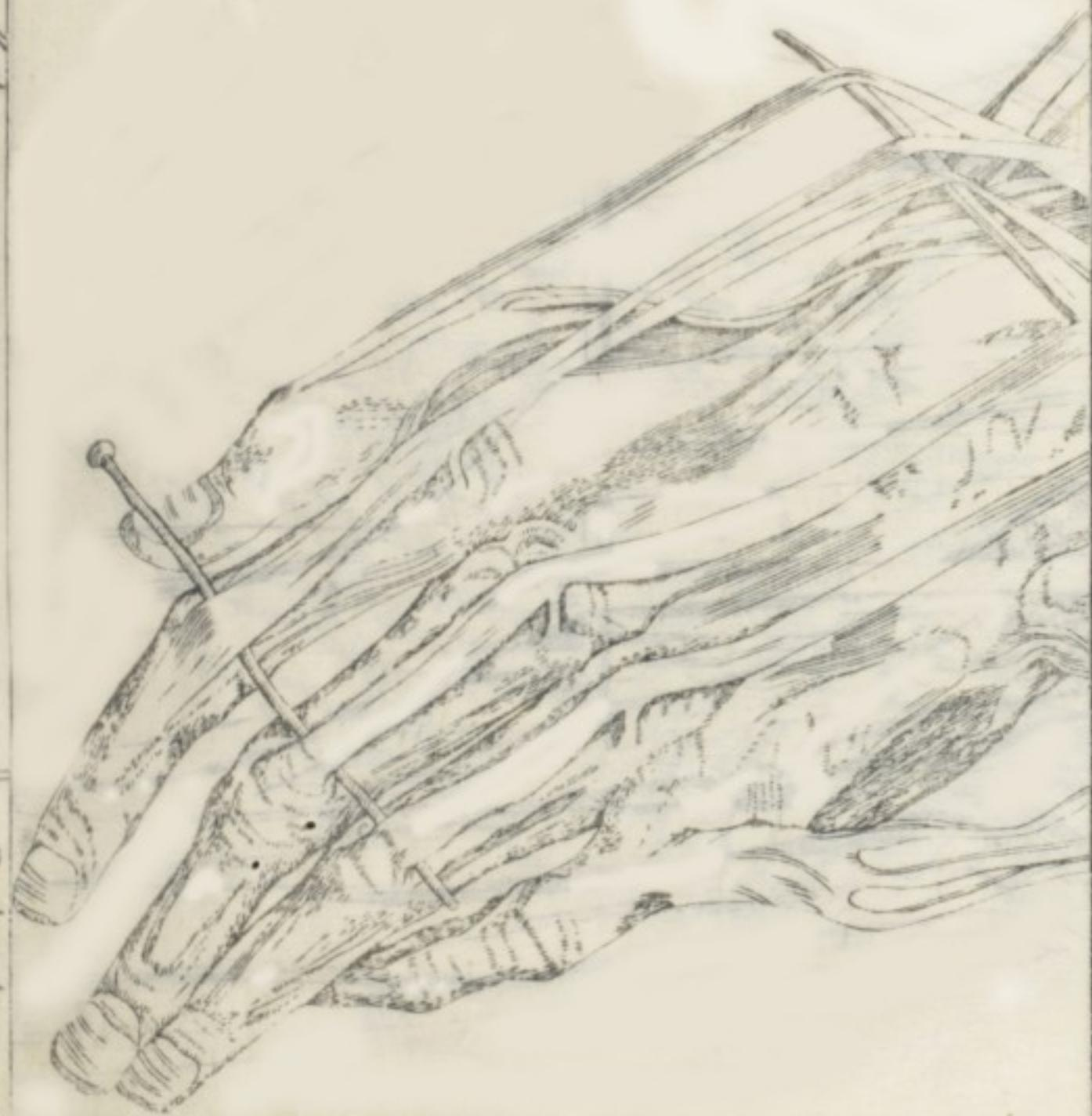

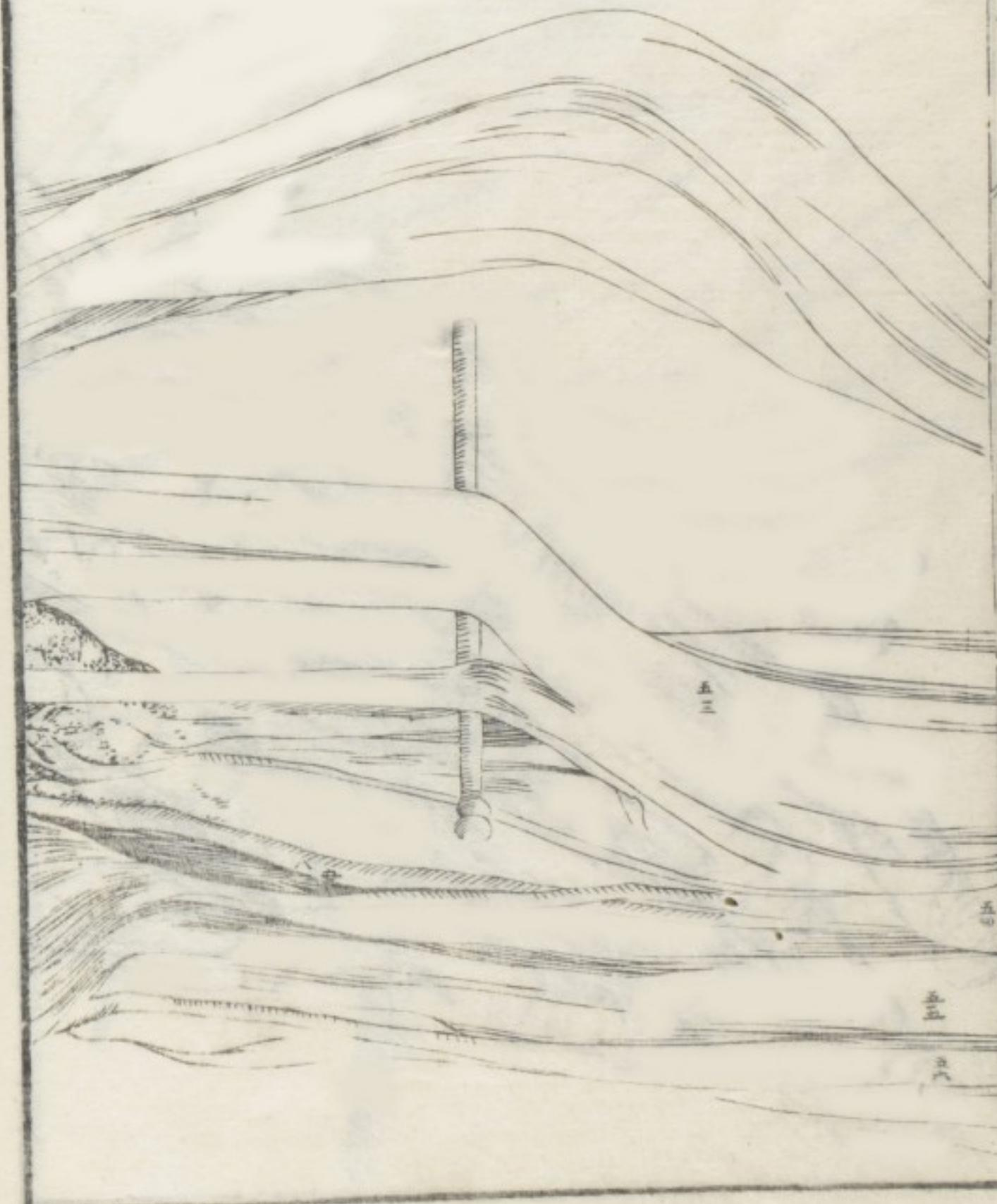

再示二圖手掌



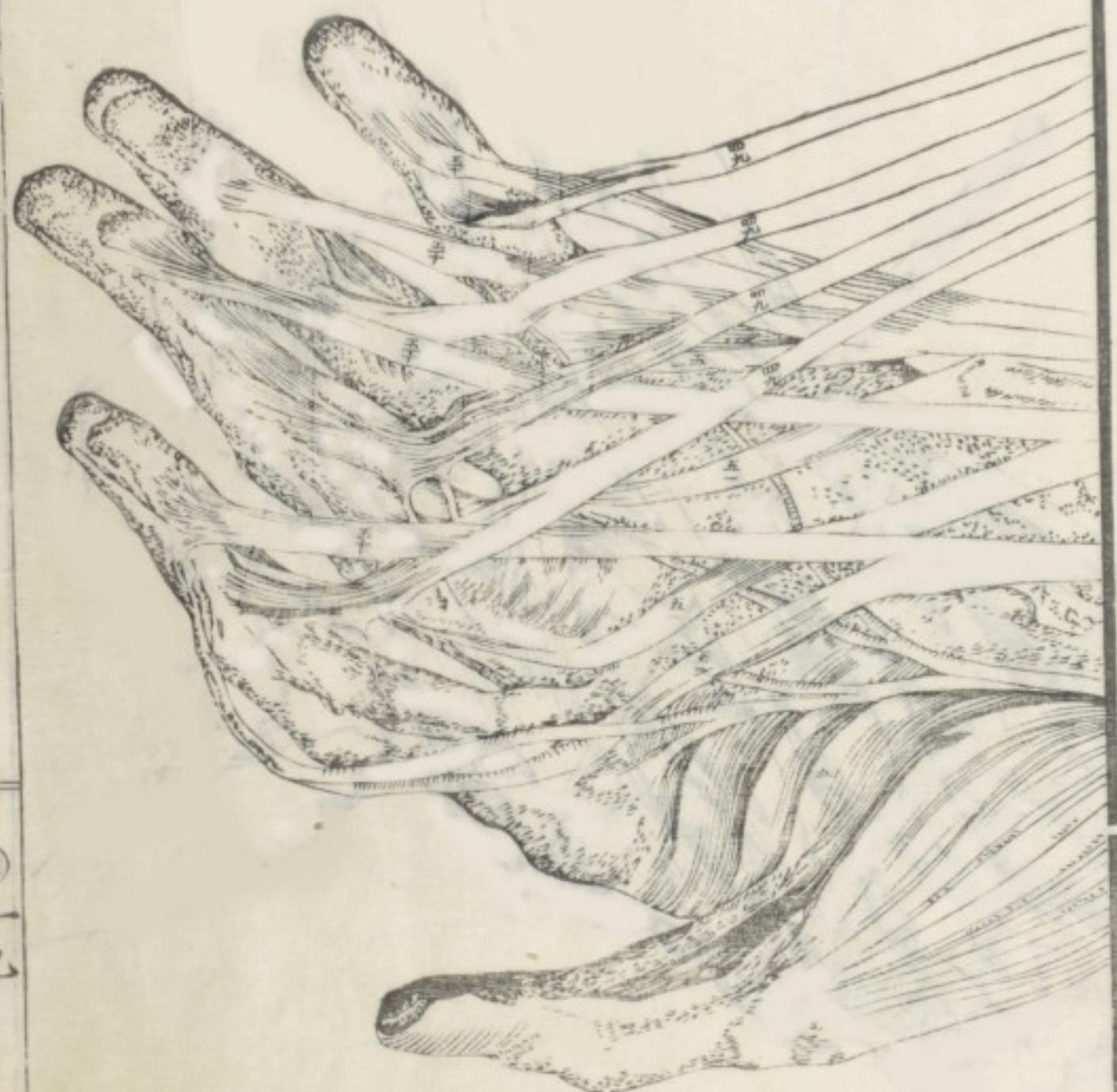

三

九二

九四



再示二圖足背



角骨著書  
卷  
再示三九圖足蹠

三





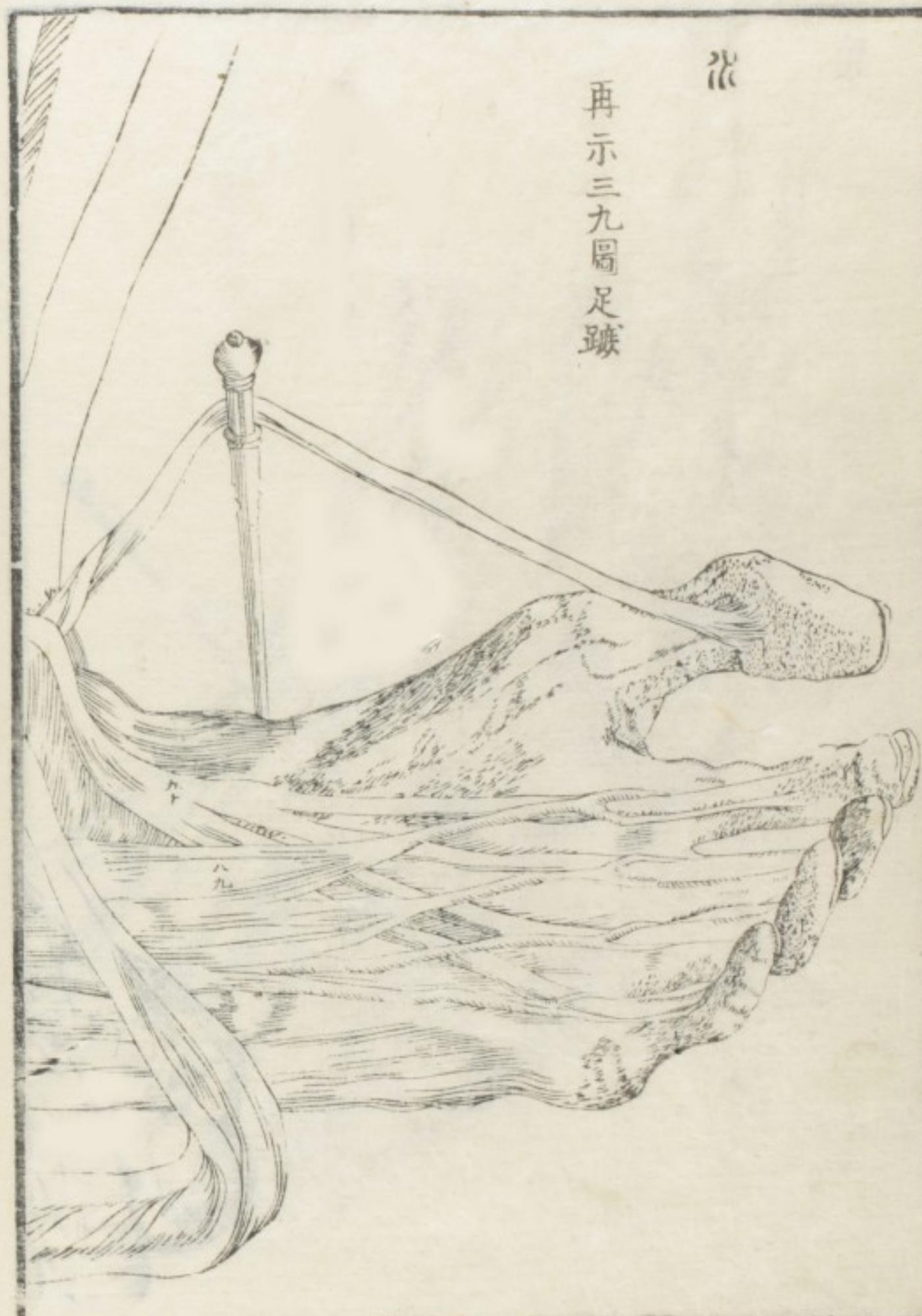

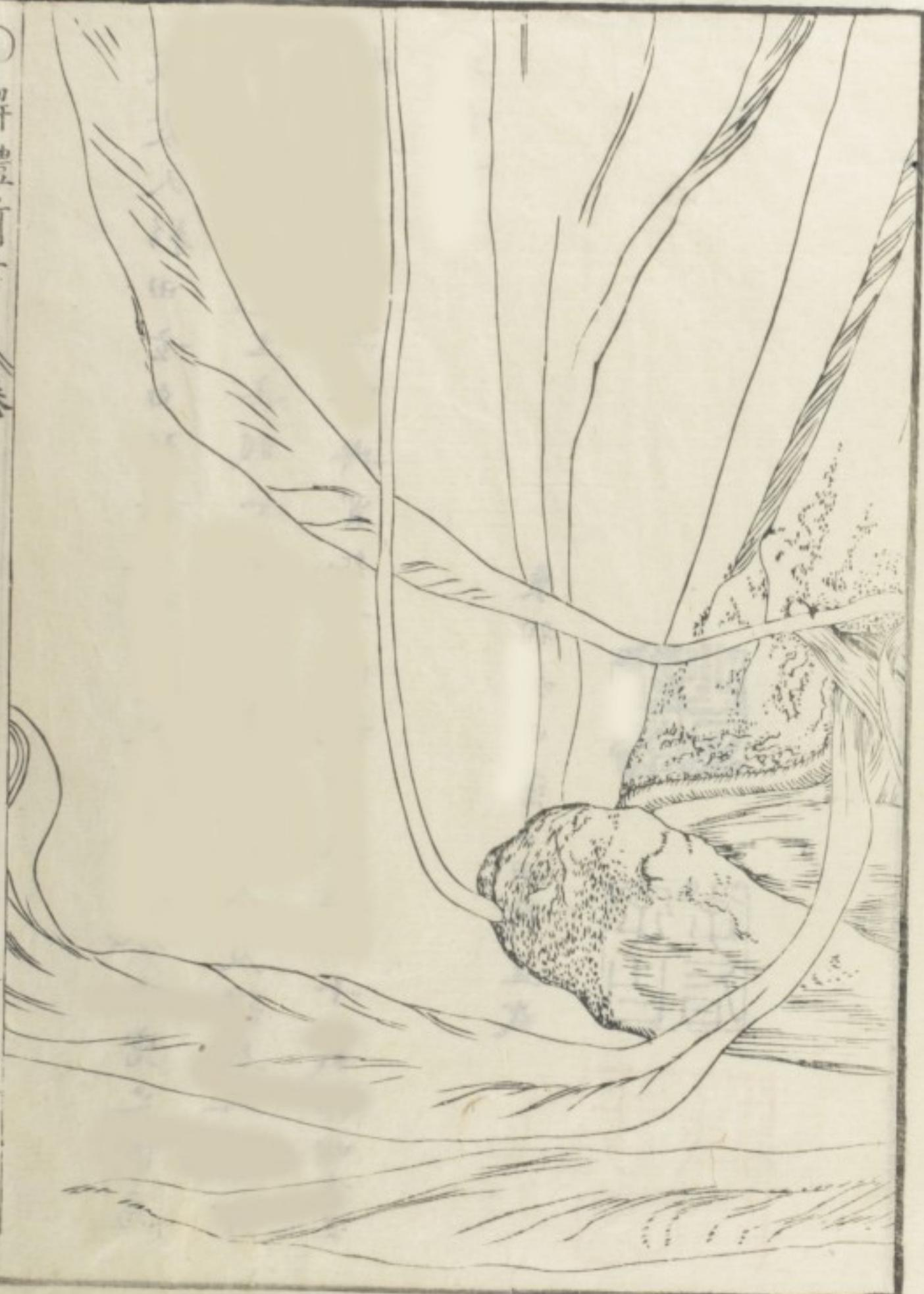

我友人杉田玄白所譯之解體新書成矣令予寫之圖焉  
夫紅毛之画也至矣哉如余不佞者非敢有所企及雖然又云不可  
圖怨及朋友嗚呼與買怨于同袍寧流臭於千載邪四方之  
子韋怒之

東羽秋田藩小田野直武



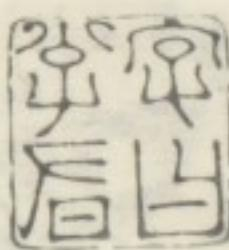

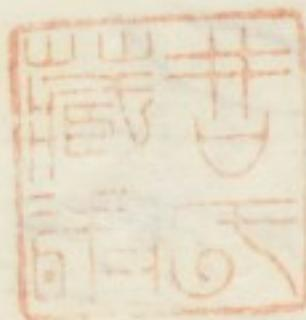

10  
10  
#1000

