

RAJSHEKAR

MULTI SPECIALITY HOSPITAL PVT LTD.

No. 21, 9th Cross, 1st Phase, (Saralku Layout),

J.P. Nagar, Bangalore - 560078

Ph: 080-42527555 / 26642164

2D-ECHOCARDIOGRAPHY REPORT

Patient Name: Mrs. Prema P

Age: 46YRS

Sex: Female

Ref Doctor: Dr. Lakshmikanth P

Date: 28-05-2025

Chambers

- Left Ventricle : Normal, No RWMA, Normal LV Function
- Left Atrium : Normal
- Right Ventricle: Normal, TAPSE=20MM
- Right Atrium : Normal

Septa

- IVS : Intact
- IAS : Intact

Valves

- Mitral valve : Normal, Trivial MR
- Tricuspid valve : Trivial TR, RVSP=25+10=35mm of Hg
- Aortic valve : Tricuspid, Normal
- Pulmonary valve: Normal

Great Arteries

- Aorta: Normal, no Echo Evidence of Dissection of Aorta/Co A, Good flow noted in abdominal aorta
- Pulmonary Artery: Normal
- Pericardium: No pericardial effusion

Doppler echocardiography

Mitral Valve	E	0.6	m/sec	A	0.5	m/sec	Trivial MR
Tricuspid valve	E	0.5	m/sec	A	0.4	m/sec	Trivial TR
Aortic valve	V max	1.1	m/sec	PG		mm	No AR
Pulmonary valve	V max	1.0	m/sec				No PR

INTENSIVE CARE UNIT WITH VENTILATORS, DIALYSIS,
24 HOURS PHARMACY, COMPUTERISED LAB, DIGITAL X-RAY, TMT,
AMBULANCE, C.T. SCAN, U/S SCAN, SPECIALIZED CENTRE WITH C-ARM FOR TRAUMA-CARE
OUTPATIENT AND ADMISSION FACILITIES AVAILABLE.

PRIVATE & EXCLUSIVE OBSTETRIC & GYNECOLOGY FLOOR

RAJSHEKAR

MULTI SPECIALITY HOSPITAL PVT LTD.

No. 21, 9th Cross, 1st Phase, (Sarakki Layout),
J.P. Nagar, Bangalore - 560078.
Ph: 080-42527555 / 26642164

M-MODE MEASUREMENTS

Parameter	Observed value	Normal range	
Aorta	2.9	2.6-3.6	cm
Left atrium	3.1	2.7-3.8	cm
IVS-Diastole	1.0	0.9-1.3	cm
Left ventricle-Diastole	4.5	4.2-5.9	cm
PW-Diastole	1.0	0.9-1.3	cm
IVS-Systole	1.3	1.3-1.5	cm
Left ventricle-Systole	2.9	2.5-4.0	cm
PW-Systole	1.3	1.3-1.5	cm
Ejection fraction	65%	->50	%
Right ventricle	2.3	2.0-3.3	cm

IMPRESSION :

- NORMAL VALVES AND CHAMBERS
- NO RWMA
- NORMAL LV & RV SYSTOLIC FUNCTION, EF=65%
- NORMAL LV DIASTOLIC FUNCTION
- NO VEGETATION, NO PERICARDIAL EFFUSION, NO CLOT
- TRIVIAL TR, TRIVIAL MR, NORMAL PA PRESSURE.


Dr. Lakshmikanth.P

M.D, D.M Cardiology

INTENSIVE CARE UNIT WITH VENTILATORS, DIALYSIS,
24 HOURS PHARMACY, COMPUTERISED LAB, DIGITAL X-RAY, TMT,
AMBULANCE, C.T. SCAN, U/S SCAN, SPECIALIZED CENTRE WITH C-ARM FOR TRAUMA-CARE
OUTPATIENT AND ADMISSION FACILITIES AVAILABLE.
EXCLUSIVE OBSTETRIC & GYNECOLOGY FLOOR

10.00423
PREMA P
Male 46 Years
Req. No. :

28-05-2025 10:43:22 AM
HR : 82 bpm
P : 104 ms
PR : 146 ms
QRS : 83 ms
QT/QTcBz : 387/454 ms
PQRS/T : 57/56/60 °
RV5/SV1 : 1.169/0.929 mV

Diagnosis Information:

Report Confirmed by:



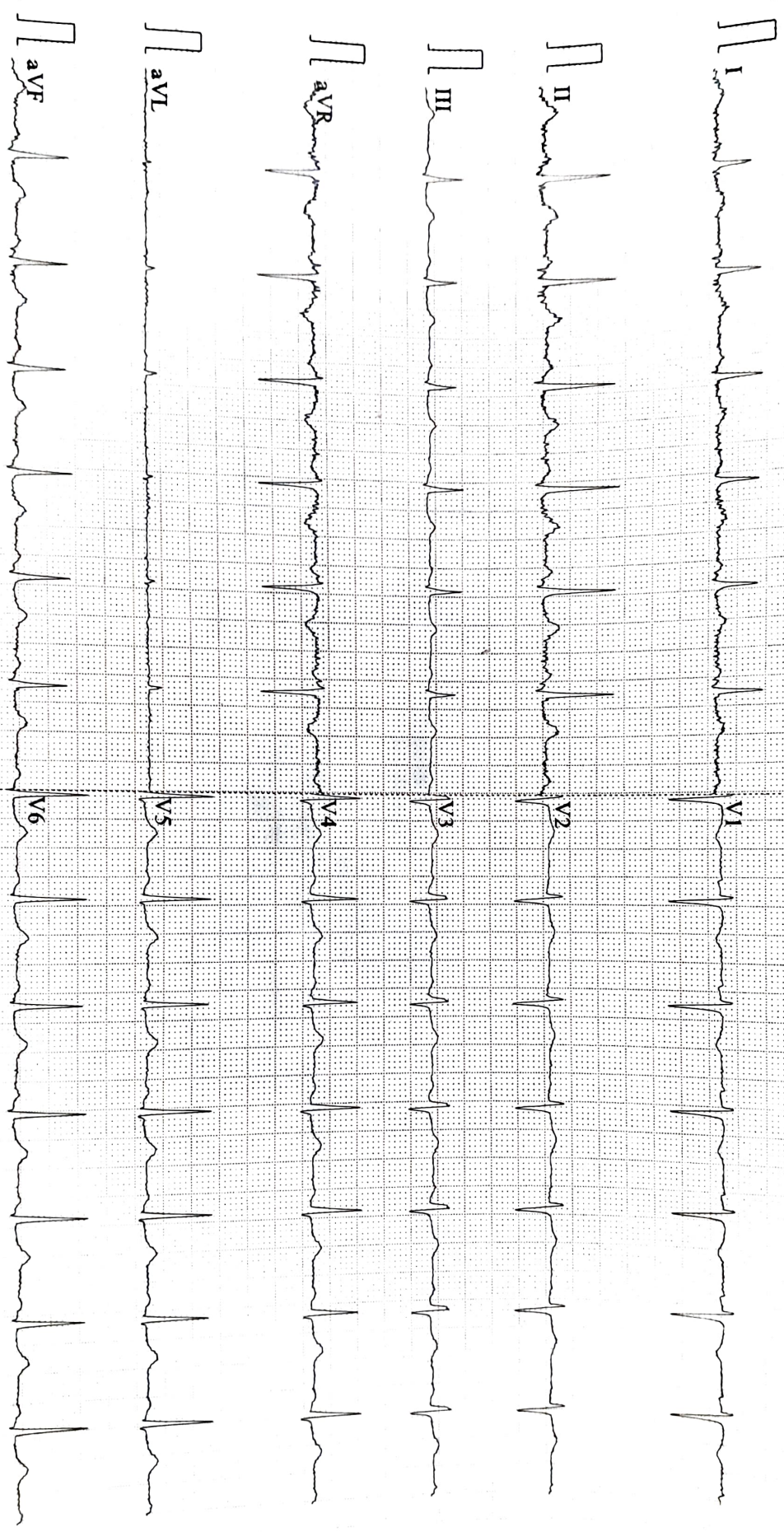

Done by:

0.67~35Hz AC50 25mm/s 10mm/mV 2*5.0s V2.21 SEMIP V1.92 RAJSHEKAR HOSPITAL