

**PROSTATE REPORT**

Patient Name: **MARK W WILSON**

Case #: **S19-02280**

Medical Record #: 2124770

Date of Collection: 8/12/2019

DOB: 5/29/1952 Age: 67 Sex: MALE

Date Received: 8/13/2019

Physician: EDWARDS, BROOKE, MD

Date Reported: 8/14/2019

**CLINICAL HISTORY/OPERATIVE DIAGNOSIS:** Elevated PSA

**CANCER CASE SUMMARY:**

**Highest Gleason score:** 9 (5+4), Grade Group 5

**# cores involved:** 1

**# cores submitted:** 12 (4 nonprostate)

**Longest length:** 7 mm

**Highest %:** 58%

**Bilateral:** No

**Perineural invasion:** Yes

**Extraprostatic extension:** Focal suspicious

**Stage used for Partin chart:** T2c (based on DRE - notify pathology if a different stage is more appropriate)

**NOTE:** This case has been submitted for **KNOW ERROR** testing (with patient consent).

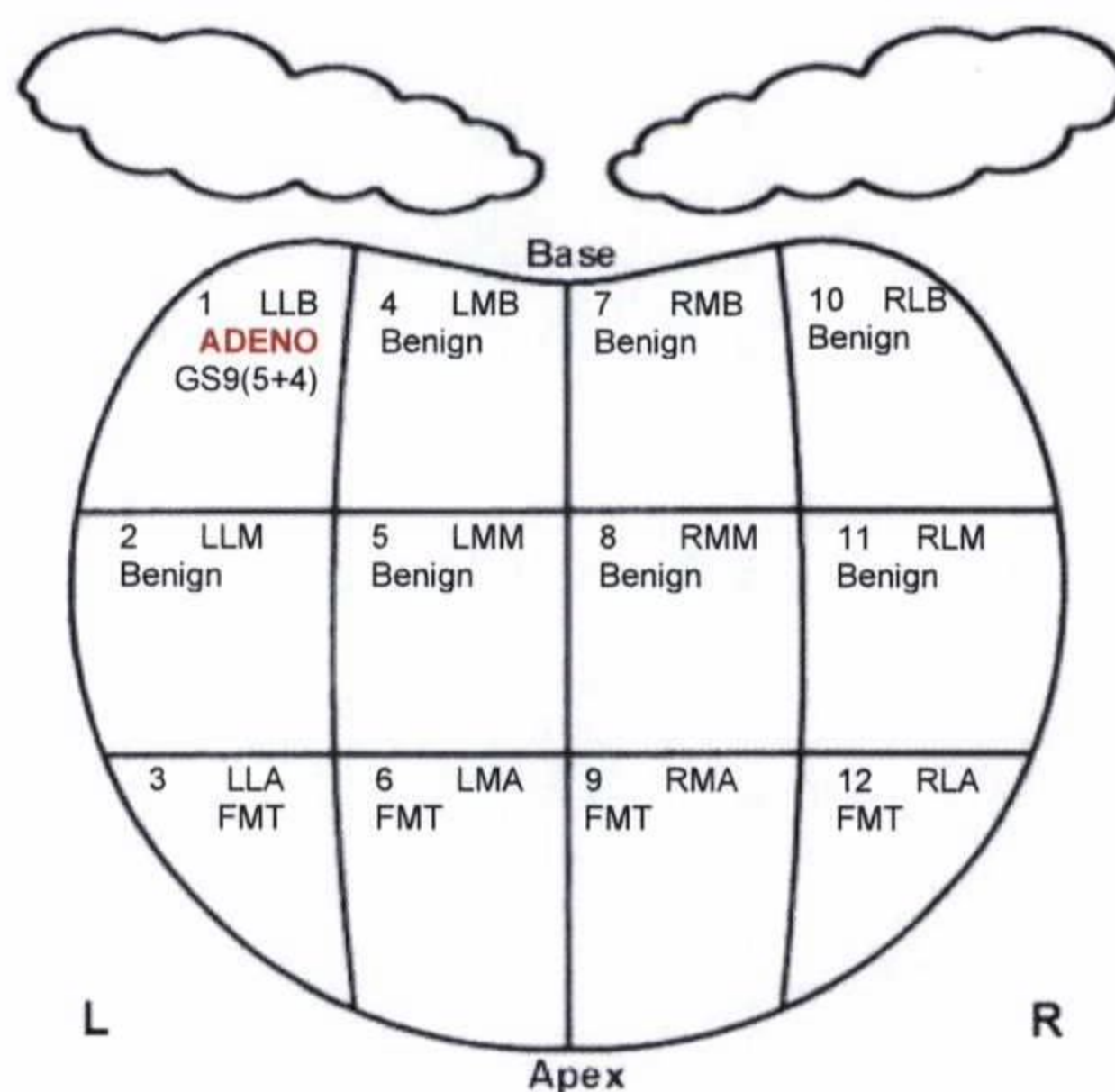

**FINAL DIAGNOSIS:**

1. Left Lateral Base x1:

**PROSTATIC ADENOCARCINOMA, GLEASON SCORE 9 (5+4).**

1 of 1 core and 58% (7mm of 12mm).

2. Left Lateral Mid x1:

**BENIGN PROSTATIC TISSUE.**

3. Left Lateral Apex x1:

Benign fibromuscular tissue, prostatic glandular tissue not included.

4. Left Medial Base x1:

**BENIGN PROSTATIC TISSUE.**

5. Left Medial Mid x1:

**BENIGN PROSTATIC TISSUE.**

6. Left Medial Apex x1:

Benign fibromuscular tissue, prostatic glandular tissue not included.

7. Right Medial Base x1:

**BENIGN PROSTATIC TISSUE.**

8. Right Medial Mid x1:

**BENIGN PROSTATIC TISSUE.**

9. Right Medial Apex x1:

Benign fibromuscular tissue, prostatic glandular tissue not included.

10. Right Lateral Base x1:

**BENIGN PROSTATIC TISSUE.**

11. Right Lateral Mid x1:

**BENIGN PROSTATIC TISSUE.**

12. Right Lateral Apex x1:

Benign fibromuscular tissue, prostatic glandular tissue not included.

*Cynthia D. Westermann MD*

Cynthia Westermann, MD

Electronically Signed (8/14/2019)





THE UROLOGY GROUP  
DEPARTMENT OF PATHOLOGY  
2000 Joseph E. Sanker Blvd.  
Cincinnati, OH 45212  
PHONE (513-841-7400) FAX (513-841-7661)

### PROSTATE REPORT

Patient Name: **MARK W WILSON**

Case #: **S19-02280**

Medical Record #: 2124770

Date of Collection: 8/12/2019

DOB: 5/29/1952 Age: 67 Sex: MALE

Date Received: 8/13/2019

Physician: EDWARDS, BROOKE, MD

Date Reported: 8/14/2019

#### Partin Probability Chart

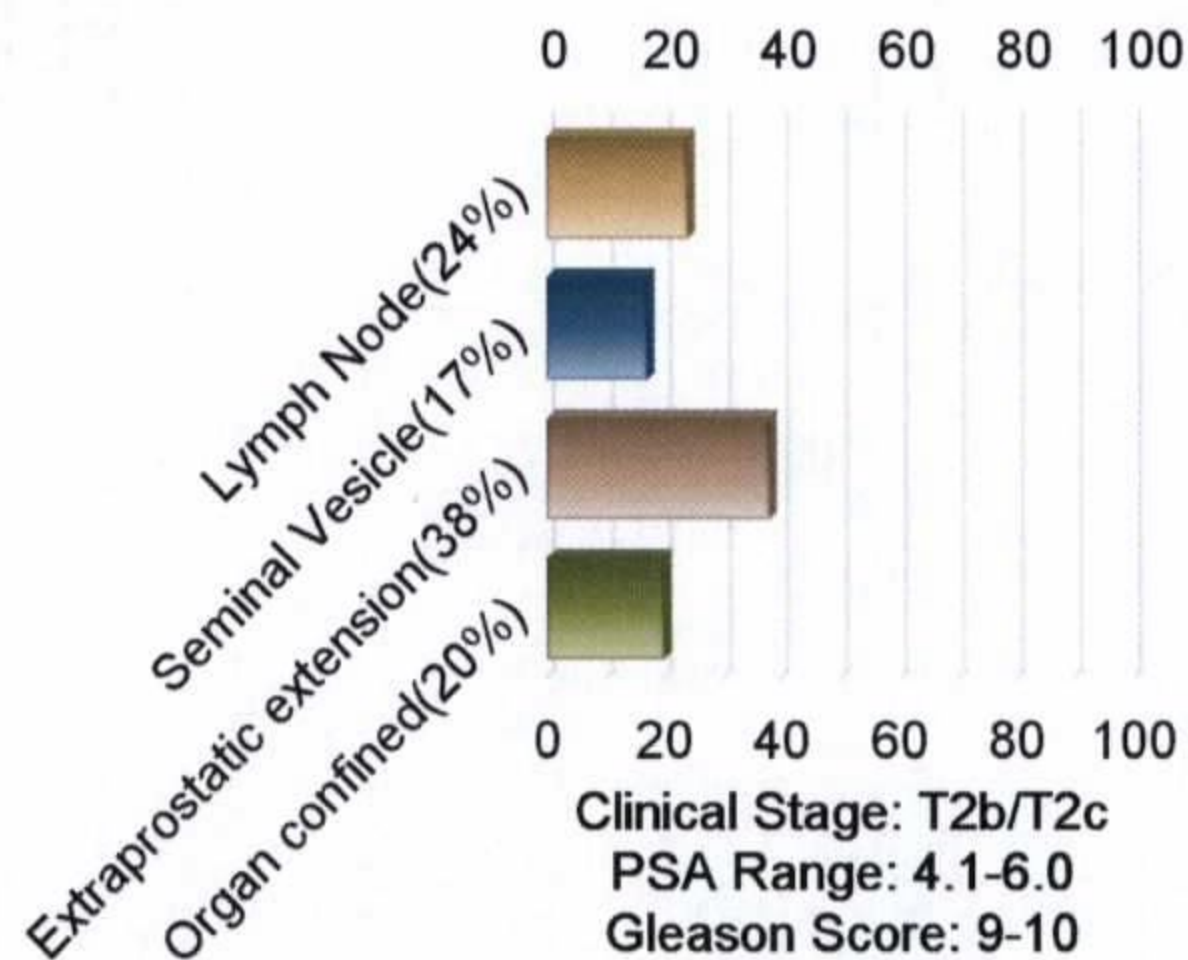

#### GROSS DESCRIPTION:

All specimens received in formalin labeled with the patient's name and site as listed and consist of gray white needle core biopsies. Specimens are submitted sequentially in 2 Lumea biopsy chips, 1-6 in cassette A and 7-12 in cassette B, with 1 and 7 closest to the arrow.

| Specimen Description     | # Pieces | Length (cm) |
|--------------------------|----------|-------------|
| 1 Left Lateral Base x1   | 1        | 1.3         |
| 2 Left Lateral Mid x1    | 1        | 1.2         |
| 3 Left Lateral Apex x1   | 1        | 0.5         |
| 4 Left Medial Base x1    | 1        | 1.5         |
| 5 Left Medial Mid x1     | 1        | 1.5         |
| 6 Left Medial Apex x1    | 1        | 1.2         |
| 7 Right Medial Base x1   | 1        | 1.5         |
| 8 Right Medial Mid x1    | 1        | 1.4         |
| 9 Right Medial Apex x1   | 1        | 0.6         |
| 10 Right Lateral Base x1 | 1        | 1.5         |
| 11 Right Lateral Mid x1  | 1        | 0.9         |
| 12 Right Lateral Apex x1 | 1        | 1.1         |

CPT CODES: 88305 x12, Medicare G0416