

Diagnostic Report

Report ID: RPT-1004 Generated: 2026-09-01 20:21:15

Patient & Specimen

Case ID: HX-2050
Patient ID: PT-1037-B
Patient Name: Nabil
Age / Gender: 25 / Male
Specimen Type: Unspecified
Date Added: Wed Sep 02 2026 00:54:05 GMT+0600 (Bangladesh Standard Time)
Assigned Pathologist: Unassigned

AI Inference Summary

Ki-67 Proliferation Index: 50.0 % [High]
p53 Mutation Score: 0.4 / 5.0 [Nominal]
VEGF Expression: 1.96 baseline rel. [Elevated]
CD34 Vascularity: 44 vessels/hpf [Elevated]
BRAF Mutation: Negative [Negative]
PD-L1 Status: TPS 50% (High Positive) [Positive]
Engine: AI-Path CV Engine v1.0 (heuristic pipeline)

Focal Point Image:



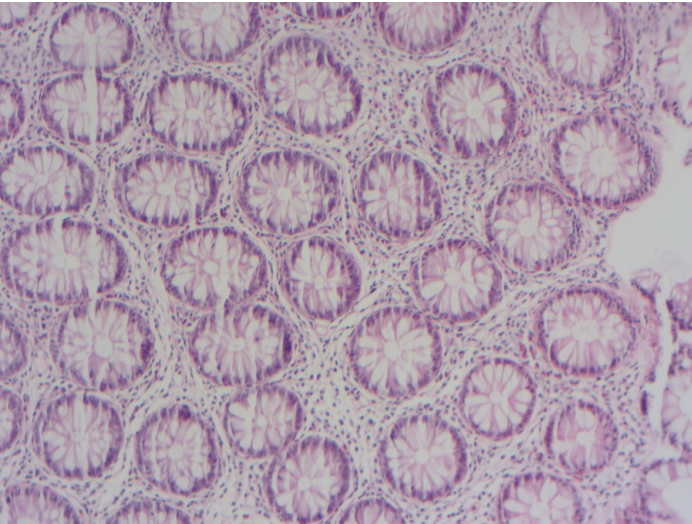

Clinical Notes

No clinical notes recorded.

Digitally signed by: Nabil Mohaimin
BUBT · 2026-09-01T20:21:15.097Z

This report was generated by AI-Path Assist. AI-derived metrics are decision-support only and require pathologist review.